

2013;227:175–9.

9. Robson A, Greene J, Ansari N, Kim B, Seed PT, McKee PH, et al. Eccrine porocarcinoma (malignant eccrine poroma): a clinicopathologic study of 69 cases. *Am J Surg Pathol.* 2001;25:710–20.
10. Belin E, Ezzedine K, Stanislas S, Lalanne N, Beylot-Barry M, Taieb A, et al. Factors in the surgical management of primary eccrine porocarcinoma: prognostic histological factors can guide the surgical procedure. *Br J Dermatol.* 2011;165:985–9.

C.C. Olmos Nieva,<sup>a,\*</sup> E. Samaniego González,<sup>a</sup>  
M.A. González Morán,<sup>b</sup> M.A. Rodríguez Prieto<sup>a</sup>

<sup>a</sup> Servicio de Dermatología, Hospital de León, León, Spain

<sup>b</sup> Servicio de Anatomía Patológica, Hospital de León, León, Spain

\* Corresponding author.

E-mail address: ccolmos@saludcastillayleon.es

(C.C. Olmos Nieva).

<https://doi.org/10.1016/j.adengl.2021.02.009>

1578-2190/ © 2020 AEDV. Published by Elsevier España, S.L.U. This is an open access article under the CC BY-NC-ND license (<http://creativecommons.org/licenses/by-nc-nd/4.0/>).

## An Efficacy of Cantharidin Treatment in Facial Molluscum Contagiosum in Younger Children: A Prospective Interventional Study in 67 Children<sup>☆</sup>



### Eficacia del tratamiento con cantaridina del molusco contagioso facial en niños pequeños: un estudio prospectivo intervencionista en 67 niños

Dear Editor:

Molluscum contagiosum (MC) is a cutaneous viral infection caused by the molluscum contagiosum virus which is commonly observed in children and immunocompromised patients. It presents as single or multiple, discrete white or flesh-colored papules of sizes 1-5 mm in diameter and with typical central umbilication.<sup>1</sup> Various treatment modalities available to treat MC include curettage, cryotherapy, extraction by a needle, and topical vesicants such as cantharidin, potassium hydroxide, salicylic acid, retinoids, silver nitrate and phenols. Immunotherapy with imiquimod, nitric oxide, and cimetidine have also been used with variable efficacy.<sup>1,2</sup>

Cantharidin is a terpenoid derived from the bodies of blister beetle which induces blistering through acantholysis and heals without scarring; hence its efficacy in MC lesions.<sup>2</sup> However, there is a paucity of data on its use for facial MC because current convention discourages use of cantharidin on the face.<sup>3</sup>

We performed a prospective open-labeled uncontrolled interventional study to evaluate the efficacy of cantharidin in treatment naive facial MC in children of  $\leq 10$  years. Patients with secondary bacterial infections, underlying immunodeficiencies and known hypersensitivity to cantharidin were excluded. Investigations performed in all patients included complete blood count, blood sugar, urine

analysis and HIV antibodies. Parents were counseled and written consent was obtained.

Each lesion was treated with cantharidin 0.7% solution (CANTHACUR<sup>®</sup> Paladin labs Inc.) with a cotton-tipped applicator. Patients were instructed to wash the treated areas only after 4 hours. Levocetirizine syrup and mupirocin ointment were prescribed for 5 days. Repeat application was performed every 2 weeks of interval for a maximum of 5 doses. Participants and/or their parents were advised about hand hygiene, avoidance of shared personal clothing or items and cessation of scratching.

At each visit, the clinical response and adverse events were assessed. The number of lesions at the beginning and at the end of the treatment was counted. The response at the end of the treatment was classified as complete (complete clearing-off lesion and appearance of no new lesions), moderate (clearing-off all treated lesions but persistence or occurrence of new lesions), mild (clearing of few but not all of the treated lesions and persistence of new lesions), and none (no response).

Differences between means of the lesions before and after the treatment were compared by student paired t test. Statistical analysis was done using Graphpad Prism 7 software.

During the six recruiting months, 71 patients attending our care fulfilled the inclusion criteria and did not exhibit any of the exclusion criteria. Sixty-seven patients consented to participate in the study, out of which four were lost to follow-up. Upon telephonic conversation with each of them, it was confirmed that their drop-outs from the study were unrelated to adverse events caused by a cantharidin. Therefore, the studied population comprised a total of 63 patients, 45 males and 18 (24%) females, with a median age of 6 years (range 1-10). The median duration of disease was 4 months (range 1-10 months). Sixty (95%) patients, showed a complete response. In these patients the lesions completely healed with the formation of crusts, which then shaded off within one week (Fig. 1 and 2). One patient each showed a moderate response, and a mild response; whereas 1 patient did not respond. The mean lesion count at a baseline was  $11.7 \pm 4.3$  and after 5 doses (5 weeks) was  $1.9 \pm 0.7$  ( $p < 0.001$ ).

As expected, 56 (90%) of the treated children experienced blistering in the treated areas which ruptured within 3-4 days and healed with uneventful recovery. Ten patients complained of mild to moderate degree of pain. Three patients developed secondary bacterial

<sup>☆</sup> Please cite this article as: Zawar V, Pawar M, Singh M. Eficacia del tratamiento con cantaridina del molusco contagioso facial en niños pequeños: un estudio prospectivo intervencionista en 67 niños. *Actas Dermosifiliogr.* 2021;112:481–483.



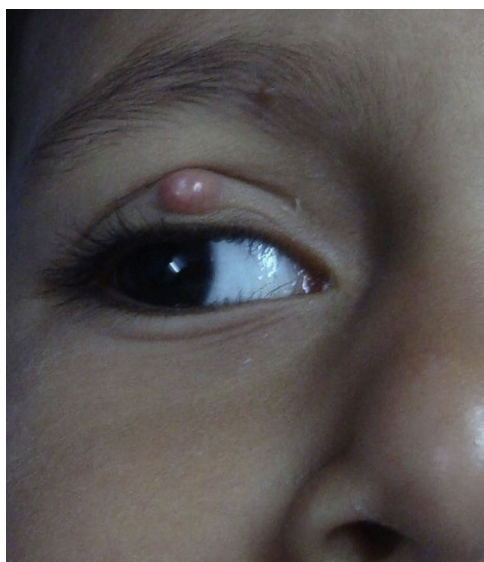

**Figure 1** Molluscum lesion at the 1<sup>st</sup> visit.



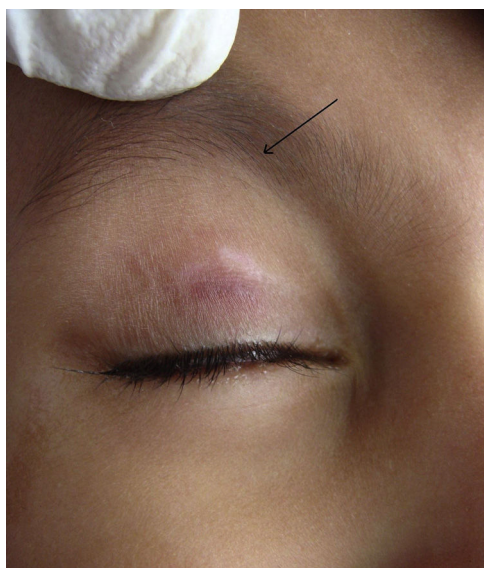

**Figure 2** Complete response observed after 4 applications of cantharidin with slight post-inflammatory hypopigmentation.

infection at the treated sites requiring systemic and topical antibiotic for short duration. Two patients developed hypo/depigmentation at the treated site which healed without any sequelae.

We found a good acceptance of cantharidin therapy and that patient's anxiety at follow-up visits was minimal. Interestingly, we did not observe any residual scars after treatment with cantharidin, which is the most fearful outcome of cantharidin use over face.

Due to its efficacy and tolerability due to painless nature, cantharidin has produced satisfaction with its use ranging from 60-90% in parents and 92% among the dermatologists.<sup>3</sup> There are many studies describing the efficacy of cantharidin in MC but of non-facial regions. Till date only one

**Table 1** A Summary of outcomes of different studies involving the use of cantharidin in molluscum contagiosum.

	Efficacy	Any Adverse Events (%)	Parental Satisfaction
Cathcart et al <sup>4</sup>	96%		
Silverberg et al <sup>5</sup>	90%		
Moye et al <sup>6</sup>		8	86.7%
Coloe et al <sup>7</sup>		79	92%
Guzaman AK et al <sup>8</sup>	36.2%		
Jahnke MN et al <sup>9</sup>	8.7/10		
Our study	95%		

retrospective study has been conducted to evaluate the efficacy of cantharidin in MC involving only face with good results (Table 1).

Advantages of cantharidin include quick action, lack of pain at the time of application, and since there is no trauma, the incidence of bleeding is nil. This merits the patient subsequent follow-up office visits and treatment. The limitations in our study include the small sample size, the absence of randomization, and lack of control.

In conclusion, cantharidin, when applied in a proper and controlled fashion combined with adequate patient and parents' education, is a safe and effective therapy for childhood MC involving the face.

### Conflicts of interest

The authors have nothing to disclose.

### References

- Forbat E, Al-Niaimi F, Ali FR. Molluscum Contagiosum: Review and Update on Management. *Pediatr Dermatol.* 2017;34: 504–15.
- Epstein E. Cantharidin therapy for molluscum contagiosum in children. *J Am Acad Dermatol.* 2001;45:638.
- Mathes EF, Frieden IJ. Treatment of molluscum contagiosum with cantharidin: a practical approach. *Pediatr Ann.* 2010;39:124–8.
- Cathcart S, Coloe J, Morrell DS. Parental satisfaction, efficacy, and adverse events in 54 patients treated with cantharidin for molluscum contagiosum infection. *Clin Pediatr (Phila).* 2009;48:161–5.
- Silverberg NB, Sidbury R, Mancini AJ. Childhood molluscum contagiosum: experience with cantharidin therapy in 300 patients. *J Am Acad Dermatol.* 2000;43:503–7.
- Moye VA, Cathcart S, Morrell DS. Safety of cantharidin: a retrospective review of cantharidin treatment in 405 children with molluscum contagiosum. *Pediatr Dermatol.* 2014;31: 450–4.
- Coloe J, Morrell DS. Cantharidin use among pediatric dermatologists in the treatment of molluscum contagiosum. *Pediatr Dermatol.* 2009;26:405–8.
- Guzman AK, Schairer DO, Garelik JL, Cohen SR. Safety and efficacy of topical cantharidin for the treatment of pediatric molluscum contagiosum: a prospective, randomized, double-blind, placebo-controlled pilot trial. *Int J Dermatol.* 2018;57: 1001–6.
- Jahnke MN, Hwang S, Griffith JL, Shwayder T. Cantharidin for treatment of facial molluscum contagiosum: A retrospective review. *J Am Acad Dermatol.* 2018;78:198–200.

V. Zawar,<sup>a</sup> M. Pawar,<sup>a,\*</sup> M. Singh<sup>b</sup>

<sup>a</sup> *Servicio de Dermatología, Escuela de Medicina de MVP Dr. Vasant Rao Pawar, Nashik, India*

<sup>b</sup> *Hospital y Escuela de Medicina de RKDF, Bhopal, India*

\* Corresponding author.

*E-mail address:* [manojpawar624@yahoo.com](mailto:manojpawar624@yahoo.com) (M. Pawar).

<https://doi.org/10.1016/j.adengl.2021.02.001>  
1578-2190/ © 2020 AEDV. Published by Elsevier España, S.L.U. on behalf of AEDV. This is an open access article under the CC BY-NC-ND license (<http://creativecommons.org/licenses/by-nc-nd/4.0/>).