

ACTASDermo-Sifiliográficas

Full English text available at www.actasdermo.org



ORIGINAL ARTICLE

Neonatal Dermatologic Findings in Uruguay: Epidemiology and Predisposing Factors[☆]



M.K. De María,^{a,*} K.M. Borda,^a V.N. Arretche,^b N. Gugelmeier,^b R. Mombelli,^a A.V. de los Santos,^a M.A. Acosta,^b M. Álvarez,^b G.L. Pose,^a D. Borbonet,^a M.A. Martínez^b

- ^a Cátedra de Neonatología, Centro Hospitalario Pereira Rossell, Montevideo, Uruguay
- ^b Cátedra de Dermatología Pediátrica, Centro Hospitalario Pereira Rossell, Montevideo, Uruguay

Received 23 March 2020; accepted 29 November 2020 Available online 3 February 2021

KEYWORDS

Skin diseases; Neonatal; Infant; Newborn; Skin lesions; Dermatologic findings

Abstract

Background: The skin is a fundamental organ in the transition from intrauterine to extrauterine life. The newborn infant experiences physiological changes and often presents benign, transient skin characteristics that vary according to maternal, gestational, and neonatal factors. Objectives: To estimate the frequency of various dermatologic findings during the first 72 hours of life and to identify their association with maternal, gestational, or neonatal factors. Methods: Descriptive, observational, cross-sectional study from April to July 2015 and July to November 2017 in the maternity ward of Centro Hospitalario Pereira Rossell. We examined the skin of neonates within 72 hours of birth. Proportions and 95% CIs were calculated for all findings. Associations between findings and factors were analyzed.

Results: A total of 2811 neonates were included. We observed at least 1 neonatal skin finding in all of the neonates and found a median (interquartile range) of 8 (6–9) findings (minimum–maximum, 1–16). We observed 42 of the 46 possible characteristics we looked for; 99.9% of the findings were benign and transient. Among the findings were lanugo (98%; 95% CI, 97.7%–98.7%), physiological scaling (79.7%; 95% CI, 78.2%–81.1%), and sebaceous hyperplasia (73.3%; 95% CI, 71.6%–74.9%). Lanugo (P = .001), physiological scaling (P < .001), and erythema toxicum (P = .001) were observed significantly more often in full- and late-term neonates. Sebaceous hyperplasia (P = .001) and transient hyperpigmentation (P < .001) were found more often in newborn males. Erythema toxicum was more common after vaginal births (P = .008). Transient hyperpigmentation (P < .001) and dermal melanocytosis (P < .001) were seen more often in neonates of African descent.

E-mail addresses: manudemaria12@gmail.com, chprneo@fmed.edu.uy (M.K. De María).

^{*} Please cite this article as: De María MK, Borda KM, Arretche VN, Gugelmeier N, Mombelli R, de los Santos AV, et al. Epidemiología y factores predisponentes de los hallazgos dermatológicos en neonatos de Uruguay. Actas Dermosifiliogr. 2020;112:414–424.

^{*} Corresponding author.

Conclusions: All neonates have skin characteristics that are part of their adaptation to extrauterine life. Most are benign and transient. Maternal age, type of delivery, and certain neonatal factors such as gestational age, birth weight, sex, and ethnicity are associated with specific findings.

© 2021 AEDV. Published by Elsevier España, S.L.U. This is an open access article under the CC BY-NC-ND license (http://creativecommons.org/licenses/by-nc-nd/4.0/).

PALABRAS CLAVE

Dermatosis neonatal; Recién nacido; Lesiones de piel; Hallazgos dermatológicos

Epidemiología y factores predisponentes de los hallazgos dermatológicos en neonatos de Uruguav

Resumen

Introducción: La piel es fundamental en la transición de la vida intrauterina a la extrauterina. El recién nacido presenta cambios fisiológicos, siendo frecuente observar hallazgos cutáneos benignos y transitorios que varían según las características maternas, neonatales y de la gestación.

Objetivos: Estimar la frecuencia de diferentes hallazgos dermatológicos en neonatos en las primeras 72 horas de vida e identificar la existencia de diferencias de proporciones estadísticamente significativas con factores neonatales, maternos y de la gestación.

Métodos: Se realizó un estudio descriptivo, observacional de corte transversal entre abril a julio 2015 y de julio a noviembre de 2017 en la maternidad del Centro Hospitalario Pereira Rossell. Se incluyeron neonatos de hasta 72 horas de vida, a los que se les practicó un examen dermatológico completo. Se presenta la proporción de cada uno de los hallazgos con el intervalo de confianza correspondiente. Se analiza la relación entre los hallazgos y determinados factores asociados.

Resultados: Se incluyeron 2811 neonatos. El 100% presentó al menos 1 hallazgo a nivel de la piel. La mediana fue de 8 lesiones por paciente (IIQ. 6 -9/Mn-Mx: 1-16). De los 46 hallazgos explorados clínicamente se encontraron 42. Las lesiones benignas y transitorias correspondieron a 99,9%. Entre ellas se observó: lanugo 98% (IC 97,7-98,7), descamación fisiológica 79,7% (IC 78,2-81,1) e hiperplasia sebácea 73,3% (IC 71,6-74,9). El lanugo (p=0,001), la descamación fisiológica (p < 0,001), el eritema tóxico neonatal (p 0,001) se observaron con más frecuencia en los neonatos de término y postérmino. La hiperplasia sebácea (p=0,001) y la hiperpigmentación transitoria neonatal (p < 0,001) se encontraron con mayor frecuencia en varones. El eritema tóxico neonatal aumentó en los nacimientos por parto vaginal (p 0,008). La hiperpigmentación neonatal transitoria (p < 0,001) y la melanocitosis dérmica (p < 0,001) se observaron en mayor proporción en afrodescendientes.

Conclusiones: El 100% de los neonatos presenta cambios a nivel de la piel, la mayoría benignos y transitorios como parte de la adaptación a la vida extrauterina. La edad materna, la vía de nacimiento, las características del neonato como la edad gestacional, el peso al nacer, el sexo, así como la etnia se asocian con la aparición de hallazgos específicos.

© 2021 AEDV. Publicado por Elsevier España, S.L.U. Este es un artículo Open Access bajo la licencia CC BY-NC-ND (http://creativecommons.org/licenses/by-nc-nd/4.0/).

Introduction

The skin plays a fundamental role during the transition between life inside and outside the womb. Skin anomalies at birth are common, but most are transient and benign, occurring as physiological responses to birth and limited to the first days or weeks of life. They are normally diagnosed clinically, but the signs vary according to ethnic, neonatal, maternal, and gestational factors as well as mode of delivery and culture. International studies have looked at the prevalence of various neonatal skin findings, thus no work has been published on skin conditions of neonates in Uruguay.

The Centro Hospitalario Pereira Rossell is a university referral hospital for all of Uruguay. The hospital attends approximately 7000 births every year. ¹² Our aims were to describe the skin conditions we see in this center,

report their frequency, and analyze significant associations between the findings and maternal, obstetric, and neonatal characteristics.

Material and Methods

This descriptive observational cross-sectional study was carried out by the pediatric neonatology and dermatology departments of the center. It was approved by the hospital's research ethics committee.

The sample size was calculated based on the annual number of births in the hospital and the following assumptions: analysis of findings with a minimum frequency of 3%, a 95% CI, and a design effect of 0.01 (1%). The sample size calculated to provide a level of precision of 0.5% was 2729 neonates.

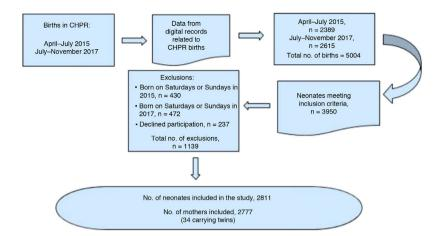

Figure 1 Flow diagram of the number of hospital births and patients included in the analysis. CHPR refers to Centro Hospitalario Pereira Rossell.

The neonates were recruited and examined consecutively Monday through Friday in the postnatal maternity ward within 72 hours of birth from April to July 2015 and July to November 2017. We excluded any neonates born on Saturday or Sunday or for whom consent to participate was not given (Fig. 1).

After the mothers gave their informed consent, a pediatric dermatologist and a neonatologist performed the dermatologic examination together. These specialists, trained to diagnose neonatal dermatoses, examined the skin, hair, nails, and mucosal surfaces to reach a clinical diagnosis. In case of doubt, they consulted a group of experts in the hospital's pediatric dermatology department. A standardized form was used to collect data, including the perinatal history (maternal, obstetric, and neonatal information) stored in the computerized patient file kept by attending staff. Additional information was obtained by questioning the parents.

We looked for 46 dermatologic conditions grouped in 6 categories based on Harper's classification of pediatric skin disorders² and the 2018 nomenclature of the International Society for the Study of Vascular Anomalies. ¹³ The examiners also noted the location, size, and number of lesions for some conditions on the list. The categories were as follows:

- Benign or transient findings: lanugo, physiological scaling, sebaceous hyperplasia, vernix caseosa, milium cysts, Epstein pearls, alveolar (Bohn) nodules or cysts, gland cysts, median raphe cysts, erythema toxicum neonatorum (ETN), transient neonatal pustular melanosis, miliaria crystallina or rubra, acral cyanosis, cutis marmorata, jaundice, rubor, sucking blister, pallor, teeth, neonatal acne, and harlequin coloring.
- 2) Pigmented lesions: transient neonatal hyperpigmentation, congenital melanocytic nevus, café au lait macule, and dermal melanocytosis.
- Traumatic lesions: ecchymotic mask, serous/blood-filled sac, cephalohematoma, erosions, cuts, ecchymosis, and petechiae.
- 4) Developmental abnormalities: affecting ears, digits, genitalia, the lips and/or mouth, or the sacral region; supernumerary nipples; hypospadias; and cutis aplasia.

- 5) Epidermal nevi: sebaceous nevus.
- 6) Vascular lesions: congenital hemangiomas, hemangioma precursors, capillary malformations (salmon patches), port wine stains, and arteriovenous anomalies.

We examined the associations between 7 variables mentioned in the literature¹⁻¹¹ and lesions with a prevalence of at least 5%. The first 2 variables were as follows:

- Maternal age according to the ranges specified by the American College of Obstetricians and Gynecologists, as follows: a) ≤18 years (adolescent mother), b) 19 to 34 years (ideal reproductive age range), and c) 35 years or older (older mother).
- 2) Delivery mode: vaginal birth, cesarean section.

The remaining 5 variables were neonatal characteristics, as follows: sex, ethnicity, postnatal age in days, gestational age, and weight. Gestational age and weight were classified as suggested by the World Health Organization as follows: preterm (less than 37 weeks), term (between 37 and 41 weeks and 6 days), and postterm (42 weeks or more). Low birth weight was defined as less than 2500 g, normal weight as 2500 to 4000 g, and fetal macrosomia as a birth weight over 4000 g.

The normal distribution of continuous variables was assessed graphically and with the Shapiro-Wilk test. When the distribution was normal, results were expressed as mean (SD). Nonnormally distributed results were expressed as median, interquartile range (IQR), and the maximum-minimum range.

Categorical variables were described by raw frequencies and proportions (percentages) and their respective 95% CIs.

We assessed the association between findings and the categorical variables with the Pearson or Fisher tests. A Pvalue less than .05 was considered statistically significant.

Data were processed with SPSS software, version 15.0.

Table 1 Characteristics of the Mothers and Newborn Infants in Centro Hospitalario Pereira Rossell Enrolled in the Study

Characteristics	No. (%)
Maternal characteristics Age	N = 2777 (100%)
≥ 35 y	180 (6.5%)
19-34 y	2172 (78.2%)
≤ 18 y	425 (15.3%)
Carrying twins	34 (1.2%)
Delivery mode	
Vaginal birth	2074 (74.7%)
Cesarean section	703 (25.3%)
Neonatal characteristics Sex	N = 2811 (100%)
Female	1380 (49.1%)
Male	1431 (50.9%)
Gestational age	
Preterm	122 (4.3%)
Term	2676 (95.2%)
Postterm	13 (0.5%)
Birth weight	
Low	92 (3.3%)
Normal	2535 (90.2%)
Fetal macrosomia	184 (6.5%)
Ethnicity	
White	2418 (86%)
Mixed-race	360 (12.8%)
African descent	33 (1.2%)
Day of life on physical examination	
1st d	2199 (78.2%)
2nd d	586 (20.8%)
3rd d	26 (1%)

Results

Neonatal Characteristics

A total of 2811 neonates entered the study, 1300 in the first period and 1511 in the second. Thirty-four were twins. The proportion of infants no more than 1 day old at the time of examination was 78.2%. Regarding sex, 50.9% were male and 49.1% were female. The mean gestational age at birth was 38.8 (1.33) weeks, and 95.2% were born at full term. The mean birth weight was 3252 (427) g; 90.2% of the infants weighed within the normal range.

Eighty-six percent of the infants were White, and 12.8% were mixed-race.

Maternal Characteristics

The median age of the 2777 mothers was 23 (IQR, 20–28; range, 13–48) years. Most infants (74.7%) were delivered vaginally (Table 1).

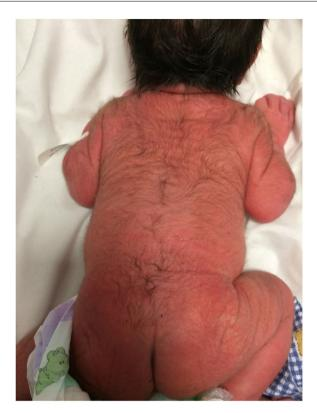

Figure 2 Lanugo.

Dermatologic Findings

Table 2 shows the skin conditions observed. Forty-two of the 46 findings anticipated were found.

All of the neonates presented at least 1 condition on examination. In 2795 (99.8%) more than a single type of finding was present. The median number was 8 per neonate (IQR, 6–9; range, 1–16).

The majority of findings were categorized as benign or transient (99.9%; 95% CI, 99.8%–100%), and 2810 had at least 1 finding of this type. The most common one, lanugo (Fig. 2), was observed in 2763 neonates (98.3%; 95% CI, 97.7%–98.7%), followed in order of frequency by physiological scaling in 2240 (79.7%; 95% CI, 78.2%–81.1%), sebaceous hyperplasia (Fig. 3) in 2080 (73.3%; 95% CI, 71.6%–74.9%), and Epstein pearls (Fig. 4) in 1864 (66.3%; 95% CI, 64.5%–68.0%). Fig. 5 shows ETN lesions, a finding in 1554 neonates (55.3%; 95% CI, 53.4%–57%). Among the less frequently observed dermatoses, transient neonatal pustular melanosis (0.9%; 95% CI, 0.6%–1.3%) was noteworthy.

Vascular lesions were observed in 55.8% of the neonates (95% CI, 54.0–57.6). Salmon patches (Fig. 6) accounted for most of the vascular lesions; they were present in 1563 infants (55.6%; 95% CI, 53.8%–57.4%) and were observed on the nape of the neck, the eyelids, glabella, nose, philtrum, and in the sacral region. Less common lesions in this group were hemangioma precursors (0.5%; 95% CI, 0.3%–0.8%) and congenital hemangiomas (0.1%; 95% CI, 0.02%–0.3%) (Fig. 7).

Pigmented lesions accounted for 50.9% of the observations (95% CI, 49.1%-52.8%). They were mainly dermal melanocytosis, observed in 1127 neonates (40.1%; 95% CI, 38.9%-41.9%) and located in the sacral region and on but-

Table 2 Dermatologic Findings in 2811 Neonates According to Category

Findings	No. of Neonates (%)	95% CI, %
Total	2811 (100)	
Transient and benign	2810 (99.9)	99.8-100
findings		
Lanugo	2763 (98.3)	97.7-98.7
Physiological scaling	2240 (79.7)	78.2-81.1
Sebaceous hyperplasia	2060 (73.3)	71.6-74.9
Epstein pearls	1864 (66.3)	64.5-68.0
Vernix caseosa	1779 (63.3)	61.5-65.0
Erythema toxicum	1554 (55.3)	53.4-57.0
neonatorum Acral cyanosis	1422 (50.6)	48.7-52.4
Milium cysts	1088 (38.7)	36.9-40.5
Bohn nodules	888 (31.6)	29.9-33.3
Miliaria crystallina	883 (31.4)	29.7-33.2
Jaundice	617 (21.9)	20.5-23.5
Cutis marmorata	228 (8.1)	7.2-9.2
Miliaria rubra	42 (1.5)	1.1-2.0
Rubor	40 (1.4)	1.0-1.9
Sucking blister	26 (0.9)	0.6-1.3
Pustular melanosis	25 (0.9)	0.6-1.3
Gland cyst	8 (0.3)	0.1-0.6
Pallor	3 (0.1)	0.0-0.3
Teeth	2 (0.1)	0.0-0.3
Vascular lesions	1569 (55.8)	54.0-57.6
Salmon patch	1563 (55.6)	53.8-57.4
Hemangioma	14 (0.5)	0.3-0.8
precursors		
Arteriovenous	5 (0.2)	0.08-0.4
malformations	- (2.2)	
Port wine stain	5 (0.2)	0.08-0.4
Congenital	2 (0.1)	0.02-0.3
hemangiomas	1422 (50.0)	40 1 E2 9
Pigmented lesions Dermal melanocytosis	1432 (50.9) 112 (40.1)	49.1-52.8 38.9 -41.9
Transient neonatal	675 (24.0)	22.5-25.6
hyperpigmentation	073 (24.0)	22.3-23.0
Congenital	48 (1.7)	1.3-2.3
melanocytic nevus	10 (1.7)	1.3 2.3
Café au lait macules	39 (1.4)	1.0-1.9
Traumatic lesions	361 (12.8)	11.7-14.1
Ecchymotic mask	194 (6.9)	6.0-7.9
Cephalohematoma	50 (1.8)	1.4 -2.3
Erosion	42 (1.5)	1.1-2.0
Ecchymosis	42 (1.5)	1.1-2.0
Petechiae	42 (1.5)	1.1-2.0
Serous/blood-filled sac	20 (0.7)	0.5-1.1
Cut	6 (0.3)	0.1-0.5
Congenital defects	99 (3.5)	2.9-4.3
Sacral region	50 (1.8)	1.4-2.3
abnormality		
Ear abnormality	31 (1.1)	0.8-1.6
Digital abnormality	5 (0.2)	0.1-0.4
Supernumerary nipple	5 (0.2)	0.1-0.4
Mouth and palate	5 (0.2)	0.1-0.4
abnormalities	2 (0 4	0.0.0.0
Hypospadias	3 (0.1	0.0-0.3
Epidermal nevi Sebaceous nevus	14 (0.5) 14 (0.5)	0.3-0.8 0.3-0.8
Senaceous nevus	14 (0.3)	0.3-0.6

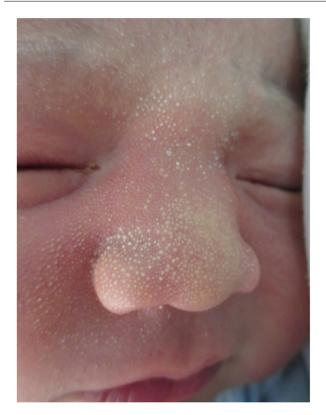

Figure 3 Sebaceous hyperplasia.

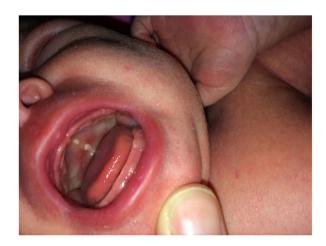

Figure 4 Epstein pearls.

tocks and limbs. One infant had an atypical form of dermal melanocytosis (Fig. 8). Transient neonatal hyperpigmentation (24%; 95% CI, 22.5%–25.6%) was found on genitals, in axillas, at the base of the umbilical cord, and on the proximal nail fold. Less common lesions in this category, such as congenital melanocytic nevi, were seen in 1.7% (95% CI, 1.3%–2.3%); 92% of these nevi were small. No giant congenital melanocytic nevi were found during the study. Café au lait macules, seen in 1.4% of the population (95% CI, 1%–1.9%), were usually solitary, but 5 of the infants had more than 1 macule (1 had 3 macules and 4 had 2).

Less common categories were traumatic lesions (in 12.8%; 95% CI, 11.7%–14.1%) and congenital anomaliies (in 3.5%, 95% CI, 2.9%–4.3%).

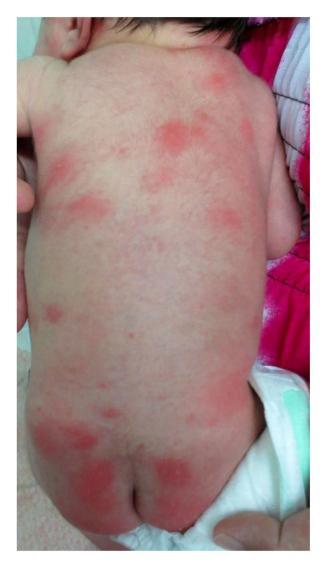

Figure 5 Erythema toxicum neonatorum.

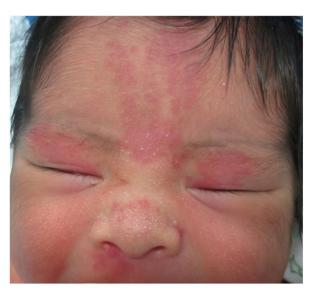

Figure 6 Salmon patches.

 Table 3
 Dermatologic Findings and Significantly Associated Variables

Findings and Related Variables	Presence		Absen	ce	Р	Findings and Related Variables	Preser	nce	Absen	ce	Р
	N	%	N	%			N	<u></u> %	N	<u></u> %	
Lanugo N 2765 (98.	3%)					Physiological scaling	g N 2240	(79.7%)			
Mother ≤ 18 y	429	99.0	4	1	.047ª	1st d	1782	81	417	19	.003ª
Mother 19 - 34 y	2110	98.4	34	1.6		2nd d	438	74.7	148	25.3	
Mother \geq 35 y	226	96.5	8	3.5		3rd d	20	76.9	6	23.1	
Term	2635	98.5	41	1.5	.015ª	Term	2157	80.6	519	19.4	< .001a
Preterm	116	95.1	6	4.9		Preterm	72	59	50	41	
Postterm	13	100	0	0		Postterm	11	84.6	2	15.4	
Low birth weight	86	94.5	5	5.5	.015ª	Low birth weight	63	69.2	28	30.8	.030a
Normal weight	2496	98.5	39	1.5		Normal weight	2028	80	507	20	
Fetal macrosomia	181	98.4	3	1.6		Fetal macrosomia	149	81	35	19	
Sebaceous hyperpla	isia N 20	60 (73.3	3%)			Transient neonatal I	hyperpig	mentat	ion N 67	75 (24%)	
Female	973	70.5	408	29.5	.001ª	Female sex	236	17.1	1145	82.9	<.001ª
Male	1087	76	743	24		Male sex	439	30.7	991	69.3	
1st d	1603	72.9	596	27.1	.030 ^a	Term	65	24.5	2021	75.5	.029ª
2nd d	743	75.6	143	24.4		Preterm	517	13.9	105	86.1	
3rd d	14	53.8	12	46.2		Postterm	3	23.1	10	76.9	
Low birth weight	65	70.7	27	29.3	.030a	African descent	22	66.7	11	33.3	<.001a
Normal weight	1845	72.8	690	27.2	.030	Mixed race	162	45	198	55.5	.501
Fetal macrosomia	150	81.5	34	18.5		White	491	20.3	1929	79.7	
Milium cysts: N 108						Dermal melanocytos					
Term	1055	39.4	162	60.6	.002ª	African descent	19	57.6	14	42.4	<.001 ^a
Preterm	30	24.6	90	75.4	.002	Mixed race	199	55.3	161	44.7	
Postterm	3	23.1	10	76.9		White	908	37.6	1510	62.4	
1st d	822	37.4	1377	62.6	.024 ^a	1st d	862	39.2	1337	60.8	.048ª
2nd d	255	43.5	331	56.5	.52 /	2nd d	257	43.9	329	56.1	.5 .5
3rd d	11	42.3	15	57.7		3rd d	7	26.9	19	73.1	
Low birth weight	26	28.3	66	71.7	.050a	Low birth weight	, 45	48.9	47	51.1	.035ª
Normal weight	982	38.7	1553	61.3	.030	Normal weight	1020	40.5	1515	59.5	.033
Fetal macrosomia	80	43.5	104	56.5		Fetal macrosomia	61	33.2	123	66.8	
Jaundice N 617 (21.						Erythema toximum					
Term	576	21.5	2100	78.5	.021ª	Term	1498	56	1178	44	.001ª
Preterm	39	32	83	68	. 32 1	Preterm	48	39.3	74	60.7	.501
Postterm	2	15.4	11	84.6		Postterm	8	61.5	5	38.5	
Low birth weight	32	34.8	60	65.2	.001ª	1st d	1161	52.8	1038	47.2	.001ª
Normal weight	547	20.7	1988	78.4	.001	2nd d	376	64.2	210	35.8	.001
Fetal macrosomia	38	21.6	146	79.3		3rd d	17	65.4	9	34.6	
1st d	334	15.2	1865	84.8	<.001a	Low birth weight	35	38.5	56	61.5	.002ª
2nd d	271	46.2	315	53.8		Normal weight	1407	55.5	1128	44.5	.002
3rd d	12	46.2	14	53.8		Fetal macrosomia	112	60.9	72	39.1	
African descent	6	18.2	27	81.8	.013ª	Cesarean section	362	50.9	348	49.1	.008ª
Mixed race	58	16.1	302	83.9	.013	Vaginal birth	1192	56.7	1192	43.2	.000
White	553	22.9	1865	77.1		vagillat bil til	1172	50.7	1174	43.2	
Salmon patches N 1						Cutis marmorata N	227 (R 1	%)			
Female	808	58.5	573	41.5	.003ª	Mother ≤18 y	30	∕∘) 7	400	93	.015ª
		52.9			.003 ^a				1976	93 92.3	.015
Male 1st d	756		674	47.1		Mother 19–34 y	166	7.7			
1st d	1248	56.8	951	43.2	.049 ^a	Mother \geq 35 y	30 455	12.9	202	87.1	0043
2nd d	305	52	281	48		1st d	155	7	2044	93	.001ª
3rd d	11	42.3	15	57.7		2nd d	69	11.8	517	88.2	
						3rd d	3	1.5	23	88.5	

Table 3 (Continued)

Findings and Related Variables	Presence		Absence		Р	P Findings and Related Variables	Preser	Presence		Absence	
	N	%	N	%			N	%	N	%	
Ecchymotic mask N	Epstein pearls N 1863 (66.3%)										
African descent	0	0	33	100	<.001a	African descent	16	48.5	17	51.5	.003ª
Mixed race	41	6.3	2265	93.7		Mixed race	217	60.3	143	39.7	
White	1530	11.4	319	88.6		White	1630	67.4	788	32.6	
Low birth weight	1	1.1	91	98.9	<.001a	1st d	1481	67.3	718	32.7	.015ª
Normal weight	168	6.6	2367	93.4		2nd d	370	63.1	216	36.9	
Fetal macrosomia	251	13.6	1599	86.4		3rd d	12	46.2	1471	53.8	
Vaginal birth	188	8.9	1913	91.1	<.001a						
Cesarean section	6	0.8	704	99.2		Miliaria crystallina N 883 (31.4%)					
Vernix N 1779 (63.3)	%)					Term	829	31	1847	69	.034ª
Female	940	68.1	483	31.9	<.001a	Preterm	51	41.8	71	58.2	
Male	839	58.7	465	32.5		Postterm	3	20.8	10	79.2	
1st d	1465	66.6	734	33.4		African descent	9	27.7	24	72.7	<.001 ^a
2nd d	305	52	281	48	<.001a	Mixed race	73	20.3	287	79.7	
3rd d	9	34.6	17	65.4		White	801	33.1	1617	66.9	

^a χ^2 test or Fisher exact test. Level of significance, P < .05.

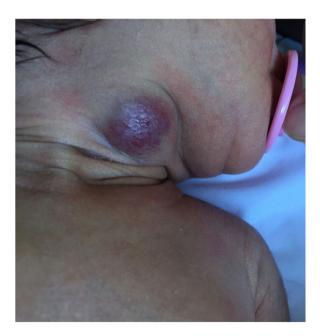

Figure 7 Congenital hemangioma.

Table 3 shows the statistically significant associations between dermatologic findings and patient factors. (See the supplementary material for a table with all data for conditions with a frequency greater than 5% and their relationships with the analyzed variables.) Lanugo (P=.015), physiological scaling (P<.001), ETN (P=.001), transient neonatal hyperpigmentation (P=.029), and milium cysts (P=0,002) were found more often in full-term and postterm neonates. However, jaundice (P=.021) and miliaria crystallina (P=.034) were found more often in preterm infants.

Lanugo (P=.015), physiological scaling, (P=.03), sebaceous hyperplasia (P=.03), ETN (P=.002), and milium cysts

(P = .058) were seen more often in normal-weight neonates or those with fetal macrosomia.

Sebaceous hyperplasia (P=.001) and transient neonatal hyperpigmentation (P<.001) were more frequent in male neonates. Vernix caseosa (P<.001) and salmon patches (P=.003), on the other hand, were more often seen in female neonates.

Pigmented lesions such as dermal melanocytosis (P < .001) and transient neonatal hyperpigmentation (P < .001) were more common in neonates of African descent.

Lanugo (P = .047) was associated with infants born of adolescent mothers and cutis marmorata was more common in those born to older mothers (P = .015).

ETN was more frequent after vaginal births (P = .008). Traumatic lesions such as ecchymotic mask also occurred more often during vaginal births (P < .001).

Vernix caseosa was seen most often on the first day of life (P < .001), whereas jaundice (P < .001) and ETN (P < .001) were reported more often in neonates examined on the second or third days.

Discussion

Dermatologic conditions in the early days of life are highly prevalent and overlap. Most are benign, transient, and diagnosed clinically. They resolve spontaneously and are part of adaptation to life outside the womb. They are also related to such neonatal factors as gestational age, birth weight, and ethnicity as well as to maternal and gestational factors. ^{1–11} It is important to be able to recognize these conditions and diagnose them clinically in order to avoid unnecessary testing and to reassure the infant's caregivers.

Studies in various countries have demonstrated the prevalence of dermatoses in neonates and their associa-

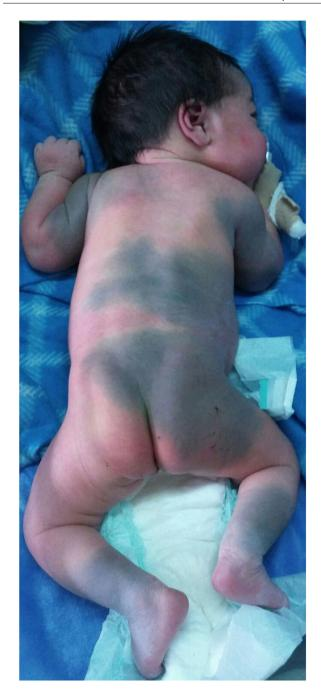

Figure 8 Unusual presentation of dermal melanocytosis.

tions with different factors, 3-11,14 but until now data have not been available for Uruguay.

The frequency of neonatal dermatologic conditions varies in the literature. In our study the overall prevalence was similar to the high rates described for Spain (99.2%),⁴ Brazil (99.2%),⁵ and Australia (99.3%).⁸ Several skin conditions may be present at the same time. Reginatto et al⁵ reported a mean of 3.23 findings per neonate; in our study the median number was 8 per neonate.

Benign, transient lesions were the most common ones in our study, consistent with previous reports.^{3–11} However, there is no consensus in the literature about which findings

predominate in each category: sebaceous hyperplasia has been reported to be the most common in Spain (75%),⁴ and Hungary (29%),³ whereas lanugo has been reported to be the most common in Brazil (38%)⁵ and northern Italy (68%).⁹ Lanugo was by far the most common finding in our study, at a prevalence of 98.3%, a rate that was even higher than reported in the international literature consulted.³⁻⁹

Transient neonatal pustular melanosis was among the less frequent of the benign, transient lesions found. It was diagnosed clinically by the presence of pustulous lesions on healthy skin from birth or more advanced lesions such as collarette scaling and residual hyperpigmentation. The global prevalence of this diagnosis is less than 1%, but it is considerably higher in neonates of African descent (5%). In our study with few neonates of African extraction, the frequency was 0.9% (95% CI, 0.6%–1.3%).

In the categories of vascular and pigmented lesions, the conditions observed most often were salmon patches and dermal melanocytosis, consistent with reports in the international literature. 4,10

The prevalence of salmon patches varies by country and ethnicity, from 20.7% in India⁷ to 83% in the United States.⁶ In our study the frequency was 55.3% (95% CI, 53.8%–57.4%). Hemangioma precursors, which may be present at birth as telangiectatic macules surrounded by pale halos, vary in frequency from 1.6% to 3.5% in the literature.^{2,3,15} The rate was much lower in our study (0.5%; 95% CI, 0.3%–0.8%), probably attributable to the small number of preterm infants we examined, since such infants are at risk for infantile hemangiomas.^{2,3,15}

Dermal melanocytosis, described as a slate-gray macule, also varies in frequency, from 20% of neonates in Egypt¹⁶ to 84.7% in India,⁷ suggesting that ethnicity exercises a significant influence over this condition, which is more prevalent in higher-phototype skin categories.

According to data from the National Statistics Institute of Uruguay and based on self-reported information, our national population is distributed ethnically as follows: 87.4% of the population are White, 2% are of African descent, and 10% are of mixed races (including African/White, Native American/White, and African/White/Native American individuals). ¹⁷ In our sample of neonates, with a similar ethnic distribution, the frequency of dermal melanocytosis was 40% (95% CI, 38.9%–41.9%).

Lesions such as lanugo, physiological scaling, ETN, and hyperpigmentation do not occur independently of gestational age and birth weight. We observed these findings in postterm, normal weight, and macrosomal neonates. These observations are consistent with reports in the literature^{1,2,18-21} as well as the fact that longer gestational age is related to greater thickness of the corneal layer and better functioning of the skin barrier and immune system.

Neonates of African descent more often presented pigmented lesions such as transient neonatal hyperpigmentation (P=.001) and dermal melanocytosis (P=.001). This association is consistent with the literature, 2,3,16,22,23 but our conclusions are limited by the small number of Africandescent infants in this study. A new design to include more such neonates would be required to be sure this observation holds. Higher incidence rates of pigmented lesions in darker-skinned individuals with more and larger

melanosomes containing more melanin would explain the association. 23

Some skin findings are related to delivery mode. Like Ábrahám et al³ and Monteagudo et al,⁴ we observed an association between the presence of traumatic lesions (eg, an ecchymotic mask) and vaginal birth (P = .001).

A possible relationship between ETN and delivery mode is still under debate. We saw a higher proportion of ETN in neonates delivered vaginally (P=.008), possibly because of rapid colonization of skin during the passage through the birth canal. Marchini et al²¹ speculated that as the number of postnatal hours increases so does colonization, triggering an immune-mediated response that manifests as ETN. This explanation could account for our observation of higher rates of ETN in 3-day-old infants (P<.001).

Further studies using logistic regression modeling are required to deepen our understanding of associations between dermatologic findings and the variables analyzed in this study.

A limitation of our study was the low percentage of neonates with gestational ages of less than 37 weeks (4%), which was not representative of the percentage of preterm infants delivered in our hospital (10%). Therefore, dermatologic findings in this group may have been underrepresented.

A strength of the study is the large number of infants examined. This population size allowed us to observe even lesions described as uncommon in the literature.

Conclusion

All neonates have skin characteristics that reflect their adaptation to extrauterine life. Most are benign and transient. Maternal age, delivery mode, and certain neonatal factors such as gestational age, birth weight, sex, and ethnicity are associated with specific conditions. This multidisciplinary study on dermatologic findings in neonates is the first of its kind in Uruguay. The sample was representative of the population born in a national referral hospital.

Conflicts of Interest

The authors declare that they have no conflicts of interest.

Appendix A. Supplementary data

Supplementary material related to this article can be found, in the online version, at doi:https://doi.org/10.1016/j.adengl.2021.01.041.

References

- Mancini A, Lawley L. Estructura y función de la piel del recién nacido. In: Eichenfield L, Frieden I, Esterly N, editors. Dermatología Neonatal. 2da edición España: Elsevier; 2009. p. 19–31.
- Irivine A, Hoeger P, Yan A. Harper's Textbook of Pediatric Dermatology. 3rd edition Oxford, UK: Blackwell Publishing Ltd; 2011. p. 101–12.

- Abraham R, Meszes A, Gyurkovits Z, Bakki J, Orvos H, Csoma ZR. Cutaneous lesions and disorders in healthy neonates and their relationships with maternal-neonatal factors: a cross-sectional study. World J Pediatr. 2017;13: 571-6.
- 4. Monteagudo B, Labandeira J, León-Muiños E, Carballeira I, Corrales A, Cabanillas M. Prevalence of birthmarks and transient skin lesions in 1000 Spanish newborns. Actas Dermosifiliogr. 2011;102:264–9.
- Reginatto FP, DeVilla D, Muller FM, Peruzzo J, Peres LP, Steglich RB, et al. Prevalence and characterization of neonatal skin disorders in the first 72h of life. J Pediatr (Rio J). 2017;93: 238-45.
- Kanada KN, Merin MR, Munden A, Friedlander SF. A prospective study of cutaneous findings in newborns in the United States: correlation with race, ethnicity, and gestational status using updated classification and nomenclature. J Pediatr. 2012;161:240-5.
- Haveri FT, Inamadar AC. A cross-sectional prospective study of cutaneous lesions in newborn. ISRN Dermatol. 2014;2014:360590.
- Rivers JK, Frederiksen PC, Dibdin C. A prevalence survey of dermatoses in the Australian neonate. J Am Acad Dermatol. 1990;23:81.
- Boccardi D, Menni S, Ferraroni M, Stival G, Bernardo L, la Vecchia C, et al. Birthmarks and Transient Skin Lesions in Newborns and Their Relationship to Maternal Factors: A Preliminary Report from Northern Italy. Dermatology. 2007;215: 53-8.
- 10. Pereira Reginatto F, Silva I. The main neonatal dermatological findings: a review. EMJ Dermatol. 2016;4:111-8.
- Lucky AW. Transient benign cutaneous lesions in the newborn. In: Eichenfield LF, Frieden IJ, Esterly NB, editors. Neonatal Dermatology. Philadelphia: Elsevier SL; 2008. p. 85–97.
- https://www.asse.com.uy/contenido/Maternidad-del-Pereira -Rossell-continua-mejorando-indicadores-11415. [cited 2020 Sept 26].
- 13. ISSVA Classification of vascular anomalies, 2018. International Society for the study of vascular anomalies. Available from: ISSVA.org/classification. [cited 2020 Feb 20].
- 14. Monteagudo B, Labandeira J, León-Muiños E, Romarís R, Ramírez-Santos A, González-Vilas D, et al. Influencia de los factores neonatales y maternos en la prevalencia de vérnix caseosa. Actas Dermosifiliogr. 2011;102:726–9.
- 15. Baselga Torres E, Bernabéu Wittel J, van Esso Asbolave DL, Febrer Bosch MI, Carrasco Sanz Á, de Lucas Laguna R, et al. Consenso Español Sobre El Hemangioma infantil. An Pediatr (Barc). 2016;85:256-65, 2011.
- Shehab MM, Youssef DM, Khalil MM. Prevalence of cutaneous skin lesions in neonatal intensive care unit: A single center study. J Clin Neonatol. 2015;4:169–72.
- Instituto Nacional de Estadística. Perfil demográfico y socioeconómico de la población Uruguaya según su ascendencia racial; 2011.
- **18.** Monteagudo B, Labandeira J, León-Muiños E, Romarís R, Cabanillas M, González Vilas D, et al. Physiological desquamation of the newborn: epidemiology and predisposing factors. Actas Dermosifiliogr. 2011;102:391–4.
- 19. Reginatto FP, Muller FM, Peruzzo J, Ferreira Cestari T. Epidemiology and Predisposing Factors for Erythema Toxicum Neonatorum and Transnt Neonatal Pustular: A Multicenter Study. Pediatr Dermatol. 2017;34:422–6.
- Monteagudo B, Labandeira J, Cabanillas M, Acevedo A, Toribio J. Prospective study of erythema toxicum neonatorum:epidemiology and predisposing factors. Pediatr Dermatol. 2012;29:166–8.

- 21. Marchini G, Hultenby K, Nelson A, Yektaei-Karin E, Ståbi B, Lonne-Rahm S, et al. Increased expression of HMGB-1 in the skin lesions of erythema toxicum. Pediatr Dermatol. 2007;24:474–82.
- 22. Gupta D, Thappa DM. Mongolian spots. Indian J Dermatol Venereol Leprol. 2013;79:469-78.
- 23. Moreno N. Características de las dermatosis propias de la piel oscura. Med Cutan Iber Lat Am. 2016;44:11-23.