# ACTAS Derma-Sifiliográficas

Full English text available at  
www.actasdermo.org



## E-CASE FOR DIAGNOSIS

### Recurrent Facial Edema<sup>☆</sup>



#### Edema facial recurrente

#### Medical History

A 77-year-old man sought care for recurrent episodes of swelling in the right malar region that in the previous 5 months had spread to the neck, the left malar region, both nasolabial folds, and the right infraorbital rim. The patient reported only a sensation of tautness in the affected areas.

#### Physical Examination

Physical examination revealed violaceous coloring and palpable infiltration in the aforementioned regions (Fig. 1). No macroglossia or lesions in the oral cavity were observed.



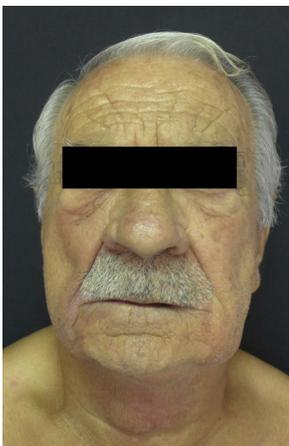

**Figure 1** Edema of the neck, left and right malar region, nasolabial folds, and the right infraorbital rim with violaceous coloring.



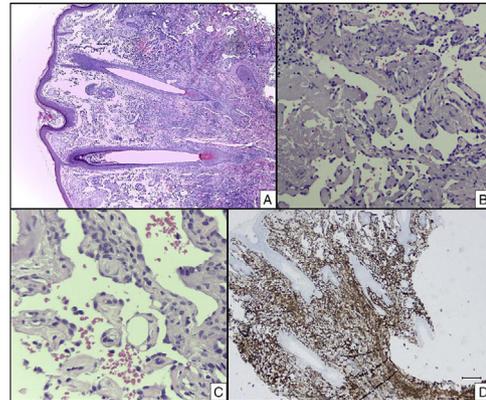

**Figure 2** A, Hematoxylin-eosin, original magnification  $\times 40$ . B, Hematoxylin-eosin, original magnification  $\times 200$ . C, Hematoxylin-eosin, original magnification  $\times 400$ . D, CD31, original magnification  $\times 40$ .

#### Additional Examinations

A 4-mm punch biopsy specimen was taken from one of the lesions and histopathologic examination revealed the presence of multiple irregular dilated vascular channels joined by anastomosis, some lined with mildly atypical endothelial cells, situated among the dermal collagen bundles and around the pilosebaceous follicles. Immunohistochemistry showed CD34+ and CD31+ cells lining the vascular channels (Fig. 2).

### What Is Your Diagnosis?

<sup>☆</sup> Please cite this article as: Sabater Abad J, Lloret Ruiz C, Queredo Estébanez E. Edema facial recurrente. Actas Dermosifiliogr. 2019;110:e3–e4.

## Diagnosis

Cutaneous angiosarcoma of the head and neck.

## Clinical Course

Computed tomography of the neck, chest, abdomen, and pelvis was carried out to determine the extent of disease; no distant metastases were detected. Histologic mapping of the affected regions confirmed that the angiosarcoma was locally advanced. Palliative treatment was started with paclitaxel and propranolol as adjuvant therapy. Based on the local progression of the lesions (Fig. 3) with mandibular involvement despite treatment, radiation therapy was initiated. At present, the patient is waiting to begin treatment with pazopanib.

## Discussion

Cutaneous angiosarcoma is a rare, aggressive, malignant vascular sarcoma that occurs most frequently in elderly men, affecting the head and neck. It can also appear on the limbs of patients with chronic lymphedema or in areas exposed to radiation therapy.<sup>1</sup>

Although cutaneous angiosarcoma tends to manifest as nodules, plaques, or erythematous or violaceous macules, its great clinical variability often leads to late diagnosis. Tay and Ong<sup>2</sup> reported a case similar to that of our patient. Their patient had an angiosarcoma of the head and neck that mimicked episodes of edema or facial swelling; diagnosis was delayed after the lesion responded partially to corticosteroid treatment. The head-tilt examination maneuver, in which the patient is asked to place his or her head below the level of the heart for 5-10 seconds, can be used to increase the congestion of the neoplastic vessels, thus making the lesion more clinically apparent.<sup>3</sup>



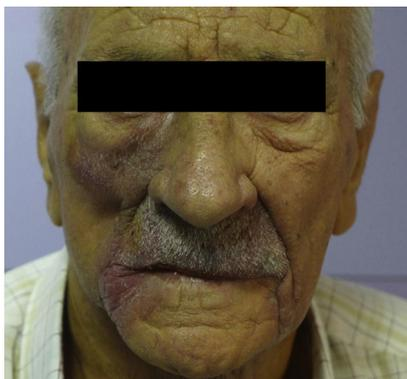

**Figure 3** Local progression of the skin lesions with mandibular involvement.

A pathologic examination like that described in our case, plus the detection of CD34+ and CD31+ neoplastic cells, allow this entity to be diagnosed. Clinical differential diagnosis should include hematomas, vascular tumors such as hemangioma and Kaposi sarcoma, cutaneous lymphomas and pseudolymphomas, cutaneous metastases, lupus pernio, and other skin tumors such as melanoma, Merkel cell carcinoma, and angiomatoid fibrous histiocytoma.<sup>4</sup>

The treatment of choice for localized disease is radical surgery, which, if performed early and followed by adjuvant radiation therapy, is the only potentially curative treatment. However, when the tumor is unresectable and/or metastatic disease is present, the prognosis worsens considerably; chemotherapy is the treatment of choice in such cases.<sup>1</sup> Radiation therapy can also be used to achieve good local tumor control in cases of metastatic or unresectable disease.<sup>5</sup> A recent case report suggests that treatment with oral propranolol is effective for reducing the size of angiosarcomas,<sup>6</sup> although in our case it was difficult to assess the response to this treatment because the patient had already started treatment with paclitaxel.

## Conflicts of Interest

The authors declare that they have no conflicts of interest.

## References

1. Penel N, Marréaud S, Robin YM, Hohenberger P. Angiosarcoma: State of the art and perspectives. *Crit Rev Oncol Hematol*. 2011;80:257-63.
2. Tay YK, Ong BH. Cutaneous angiosarcoma presenting as recurrent angio-oedema of the face. *Br J Dermatol*. 2000;143:1346-8.
3. Asgari MM, Cockerell CJ, Weitzul S. The Head-Tilt Maneuver. A clinical aid in recognizing head and neck angiosarcomas. *Arch Dermatol*. 2007;143:75-7.
4. Marini MA, Casas JG, de Baldrich MA. Angiosarcoma de la piel de la cabeza. *Arch Argent Dermatol*. 2003;53:207-12.
5. Ogawa K, Takahashi K, Asato Y, Yamamoto Y, Taira K, Matori S, et al. Treatment and prognosis of angiosarcoma of the scalp and face: A retrospective analysis of 48 patients. *Br J Radiol*. 2012;85:e1127-33.
6. Chow W, Amaya CN, Rains S, Chow M, Dickerson EB, Bryan BA. Growth Attenuation of Cutaneous Angiosarcoma With Propranolol-Mediated  $\beta$ -Blockade. *JAMA Dermatol*. 2015;151:1226-9.

J. Sabater Abad,\* C. Lloret Ruiz, E. Quecedo Estébanez

*Servicio de Dermatología, Hospital Arnau de Vilanova, Valencia, Spain*

\* Corresponding author.

*E-mail address: javiersabater999@gmail.com*

(J. Sabater Abad).