

ORIGINAL ARTICLE

Dermoscopic Findings of Jellyfish Stings Caused by *Pelagia noctiluca*



L.J. del Pozo^{a,*}, N. Knöpfel^a, A. Martín-Santiago^a, M.M. Escudero-Góngora^a, C. Saus^b, N. Izquierdo-Herce^a, A. Bauzà-Alonso^a

^a Servicio de Dermatología, Hospital Universitari Son Espases, Palma de Mallorca, Spain ^b Servicio de Anatomía Patológica, Hospital Universitari Son Espases, Palma de Mallorca, Spain

Received 27 October 2015; accepted 17 February 2016

KEYWORDS Jellyfish stings; *Pelagia noctiluca*; Dermoscopy

Abstract

Background and objectives: Jellyfish are free-living members of the phylum Cnidaria who share a specialized stinging cell, the cnidocyte. Pelagia noctiluca is the most frequent and toxic jellyfish species found in the Balearic beaches and cnidocytes are arranged in pigmented clusters called "warts". Dermoscopy continues to expand its use much beyond the pigmentary lesions and to date, there is no data regarding dermoscopic findings in jellyfish stings. The aim of the present work was to study the dermoscopic findings of jellyfish stings in the island of Mallorca. Patients and methods: We retrospectively reviewed the clinical and dermoscopic images of 25 episodes of jellyfish stings caused by *P. noctiluca* that occurred between 2009 and 2015. Results: Overall, the following dermoscopic features were found: brown dots (84%), pinkish hue (56%), pinpoint brown crusts (44%), scale-crust (40%), brown "Chinese characters pattern" (32%), ''serpentine'' ulceration (28%), linear purpura (20%), and whitish-yellow crusts (15%). Vessels were mainly dotted (36%) or reticular (16%). Scale-crust, serpentine ulceration and pinkish hue were significantly more frequent in lesions older than 2 days. Conclusions and limitations: Our study identifies 4 dermoscopic features that may represent the contact with P. noctiluca cnidocytes: brown dots, brown "Chinese characters pattern", pinpoint brown crusts and whitish-yellow crusts. A peculiar finding of "serpentine ulceration" with brown dots would be very suggestive of P. noctiluca sting. We believe dermoscopy is a valuable tool in the diagnosis of jellyfish stings when a clear history of contact is lacking. Further studies are needed to validate our findings in other jellyfish species. © 2016 AEDV. Published by Elsevier España, S.L.U. All rights reserved.

* Corresponding author.

1578-2190/© 2016 AEDV. Published by Elsevier España, S.L.U. All rights reserved.

E-mail addresses: luis.javier.del.pozo.hernando@gmail.com, lpozoh@gmail.com (L.J. del Pozo).

PALABRAS CLAVE Picadura de medusa; *Pelagia noctiluca*; Dermatoscopia

Dermatoscopia de las picaduras de medusa causadas por Pelagia noctiluca

Resumen

Introducción y objetivos: Las medusas son miembros del phylum Cnidaria que comparten una célula urticante especializada, el cnidiocito. En Baleares, *Pelagia noctiluca* es la medusa más frecuente y tóxica. En ella los cnidiocitos se encuentran en agrupaciones pigmentadas llamadas «verrugas». La dermatoscopia continúa ampliando su uso más allá de las lesiones pigmentadas, pero hasta la fecha no se ha utilizado en el diagnóstico de las picaduras de medusa. El objetivo del presente trabajo es estudiar los hallazgos dermatoscópicos en esta patología en la isla de Mallorca.

Pacientes y métodos: Revisamos retrospectivamente las imágenes clínicas y dermatoscópicas de 25 episodios de picaduras de medusa por *P. noctiluca* entre 2009 y 2015.

Resultados: Se encontraron las siguientes imágenes: puntos marrones (84%), tono rosado (56%), costras marrones puntiformes (44%), escamocostra (40%), patrón en «letras chinas» marrones (32%), ulceración «en serpentina» (28%), púrpura lineal (20%) y costras blancoamarillentas (15%). Los vasos fueron puntiformes (36%) o reticulares (16%). La escamocostra, la ulceración en serpentina y el tono rosado fueron significativamente más frecuentes en las lesiones de más de 2 días de duración.

Conclusiones y limitaciones: Nuestro estudio identificó 4 imágenes dermatoscópicas debidas al contacto con los cnidiocitos: puntos marrones, patrón en «letras chinas» marrones, costras marrones puntiformes y costras blancoamarillentas. La combinación de ulceración «en serpentina» y puntos marrones sería muy sugestiva de picadura por *P. noctiluca*. La dermatoscopia es una herramienta útil en el diagnóstico de las picaduras de medusas, en ausencia del antecedente de contacto con ellas. Se necesitan más estudios para validar estos hallazgos en picaduras por otras especies de medusa.

© 2016 AEDV. Publicado por Elsevier España, S.L.U. Todos los derechos reservados.

Introduction

Jellyfish are free-living members of the phylum Cnidaria with whom they share a highly specialized cell type of mechanoreceptor, the cnidocyte or cnidoblast, each containing an intracellular organelle, the nematocyst. Nematocysts are formed and used only by cnidarians to capture and immobilize preys and to defense against predators. Following an appropriate stimulus, either chemical or mechanical, the cnidocyte discharges its nematocysts and injects the venom into the victim.¹ The venom of jellyfish is composed of potent proteinaceous porins, neurotoxic peptides, bioactive lipids and other small molecules that are responsible for its cytotoxic, cytolytic, haemolytic and antigenic properties.² Jellyfish stings produce direct immediate toxicity, either local (pain, oedema, inflammation and necrosis) or systemic. In a small number of patients, they may also trigger an immune response such as anaphylaxis, pruritus, erythema nodosum,¹ lichen-planus like eruption³ and persistent or recurrent cutaneous reactions.⁴ Long-term complications including granulomatous reactions, keloids, retractile scars, pigmentary changes (hyper- or hypopigmentation) or fat atrophy may also occur.¹

The diagnosis of jellyfish stings is straightforward and is based on the clinical manifestations and personal history of contact with the Cnidarian. When a clear history of contact with jellyfish is lacking, the lesions may be confused with herpes, impetigo, phytophotodermatitis, stings from other marine animals or with other dermatosis

following a whiplash pattern.^{1,5-9} In these doubtful cases, the microscopic examination of a sticky tape applied to the sting site or the visualization of skin scrapings suspended in saline solution, may reveal the presence of nematocysts adhered to the corneal layer and should allow the identification of the species that caused the sting.¹ Also, nematocysts remain attached to the victim's skin from hours to days, and can be detected in a cutaneous biopsy.^{1,10} Dermoscopy is a rapid non-invasive technique that has been used for the diagnosis of infestations such as scabies, pediculosis, cutaneous larva migrans, ticks and *Trombicula* bites among others.¹¹ In a previous study, we evaluated the dermoscopic findings of jellyfish stings in 8 patients and only 3 patients were able to identify the jellyfish species, that corresponded to Pelagia noctiluca.¹² The aim of the present work is to study the dermoscopic findings of jellyfish stings in a larger group of patients in The Island of Majorca.

Patients and methods

We retrospectively reviewed the clinical and dermoscopic images of jellyfish stings evaluated in our department during the last seven years (from May 2009 to October 2015). To avoid misdiagnosis, only patients who had identified the jellyfish in close contact with the skin or in the vicinity were included. The identification of the jellyfish was made by the patient or his companions at the time of the sting and was confirmed at the time of consultation by means of a slideshow with pictures that included the

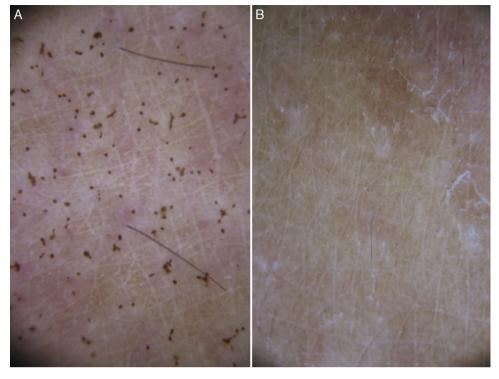

Figure 1 Dermoscopic findings in *Pelagia noctiluca* stings. Brown dots. (A) Brown dots of 0.1 mm diameter in a sting of 1-week duration. (B) The same lesion at 21 days showing complete disappearance of brown dots.

most frequent jellyfish found in the Mediterranean Sea.⁷ These pictures were downloaded from internet, mainly from "https://www.wikipedia.org".

The following data were collected for each episode: age and sex, location, morphology of the sting (lines, patch or both), date when the sting occurred and if biopsy was performed. Dermoscopic evaluation included the following features: pigmentation pattern, vascular pattern and presence of ulceration, crusting or scaling. To check if dermoscopic signs changed over time, we classified jellyfish stings in acute (up to 48 h) and subacute-chronic (between 48 h and 30 days), based on the course of experimental jellyfish stings where the erythema during the acute phase disappeared in 2–3 days.¹³

Statistical analysis was performed using SPSS version 21.0 (IBM Corporation). Pearson's chi square test was used to compare percentages. When indicated, Yates's correction of continuity was applied. *P*-value cutoff was set at 0.05.

Results

We included 25 episodes of jellyfish sting in 22 patients, 11 females and 11 males. Age ranged from 2 to 74 years (mean 42, median 46.5). All stings occurred between May and October and 63.7% between June and August. In our series, the only jellyfish species that our patients identified as responsible for the sting was *P. noctiluca*; so eventually only stings by this species were included. Three cases had already been included in our previous series.¹² Lesions were found in the upper limb (40.7%), lower limb (18.8%), trunk (31.3%) and head/neck (9.3%). Three patients presented two episodes of jellyfish sting. In 5 patients, lesions affected simultaneously

two body areas and in one patient, three body areas were affected. Eleven jellyfish stings (44%) presented with linear lesions (including the whiplash pattern), 9 (36%) as circular patches (single or multiple), and 5 (19%) presented a combination of both. In three of these 5 cases, the complete shape of the jellyfish was drawn on the skin. Jellyfish sting duration at time of consultation ranged from 1 h to 30 days (mean 4.9 days, median 2 days). Thirteen stings (52%) were classified as acute, and 12 stings (48%) as subacute-chronic.

We found the following dermoscopic features (Figs. 1-4): brown dots (84.0%), pinkish hue (56.0%), pinpoint brown crusts (44.0%), scale-crust (40.0%), brown ''Chinese character'' pattern (32.0%), ''serpentine'' ulceration (28.0%), linear purpura (20.0%), and whitish-yellow crusts (15.0%). When vascular pattern was present, vessels were mainly dotted (36.0%) or reticular (16.0%). In Table 1, the frequency of dermoscopic features is summarized according to the time since the sting occurred. Scale-crust, serpentine ulceration and pinkish hue were significantly more frequent in lesions older than 2 days. Circular milky-red areas were observed in only one case of persistent chronic reaction. Linear purpura and reticular telangiectasia were no longer observed after 7 days. Histopathological study was performed in a jellyfish sting 18 h duration, from a selected area containing brown dots dermoscopically (Fig. 5).

Discussion

Jellyfish stings are very common among sea bathers in the Balearic Islands. In the summer of 2014, sea lifeguards attended 12,860 swimmers in the Balearic beaches, and of these, 209 were treated for jellyfish stings.¹⁴

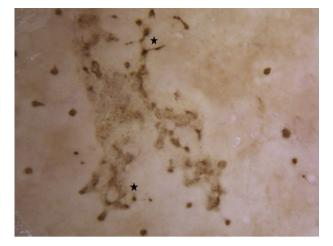

Figure 2 Dermoscopic findings in *Pelagia noctiluca* stings. Brown ''Chinese characters'' pattern. Brown dots appear connected by lines (*) composed of a fine light brown granular pigment, resembling Chinese letters. Clinical presentation corresponded to linear vesicles regularly spaced due to the contact with the ''warts'' contained in the oral arms of *Pelagia noctiluca*.

However, jellyfish stings are not a frequent cause of dermatologic consultation since most cutaneous lesions are mild and transient.^{2,15} Several species in the Mediterranean sea, including *P. noctiluca* (mauve stinger), *Rhizostoma pulmo* (barrel jellyfish), *Chrysaora hysoscella* (compass jellyfish), *Caribdaea marsupialis* (sea wasp), *Rhopilema nomadica* and possibly, *Aurelia aurita* (moon jellyfish) are considered potentially harmful to humans.^{7,16} According to reports from a network of observers, the only toxic jellyfish species found in the Balearic beaches are *P. noctiluca* and less frequently, *A. aurita.*¹⁷ *P. noctiluca* is by far the most common jellyfish found in the Mediterranean Sea^{7,16,18} and this could explain that it was the only identified species in our series.

P. noctiluca has four thick oral arms and a bell or exumbrella of 4–13 cm in diameter with eight thin tentacles hanging from it which can reach up to 3 or more metres in length.¹ Their nematocysts are arranged in characteristic clusters called ''warts'' distributed over its entire surface, which makes the whole body, including the bell, potentially toxic.^{2,15}

Contact with *P. noctiluca* causes immediate pain, burning and erythematous-edematous vesicular lesions, that follow a linear or whiplash distribution if the contact is established with its tentacles.^{2,15} Sometimes, it is possible to see the ''print'' of the bell on the skin, which appears as a circular patch; and less frequently the complete silhouette of the jellyfish is observed.^{15,19} Lesions usually resolve in 1–2 weeks and may leave a scar or pigmentary changes.^{15,20} Recurrent skin eruptions have been described,^{2,21} and in our series, only one patient developed a recurrent eruption. Dermoscopy in this case revealed the presence of circular, confluent, milky-red areas reminiscent of the jellyfish's warts (Fig. 4B).

Similar to other series, ^{15,16} lesions were located mainly on the extremities and in contrast to previous studies no male predilection was found. This finding may reflect an inclusion bias.

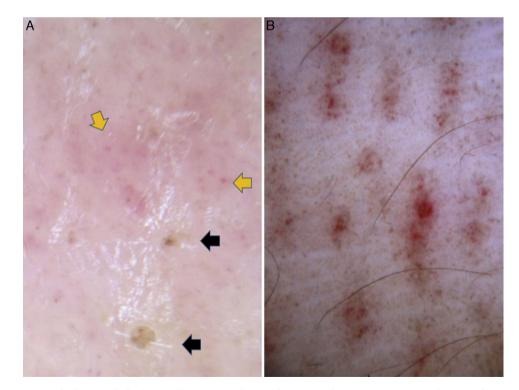

Figure 3 Dermoscopic findings in *Pelagia noctiluca* stings. Brownish crust and Linear purpura. (A) Pinpoint brownish crusts (black arrows) and red dots (orange arrows) in a pinkish hue background. (B) ''Linear purpura'': linear bands composed of red dots regularly spaced in a tabby pattern.

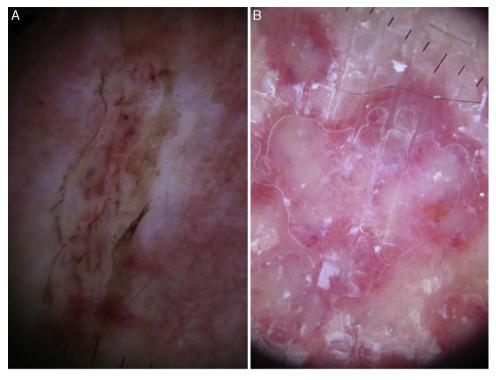

Figure 4 Dermoscopic findings in *Pelagia noctiluca* stings. Serpentine ulceration and circular milky-red areas. (A) Superficial linear ulceration presents as a winding road due to the contact with the tentacles of the jellyfish (''serpentine ulceration''). The edges of the ulcer are delimited by scales and contain brown dots. Linear purpura is shown inside the ulcer. (B) Distinctive ''circular milky-red areas'' on a recurrent, persistent, inflammatory reaction to jellyfish sting. The configuration of these circular milky-red areas match with the ''warts'' morphology of the jellyfish.

The results of our study reveal 4 dermoscopic features that may represent the contact with the nematocysts of *P. noctiluca*: brown dots, brown ''Chinese character pattern'', pinpoint brown crusts and whitish-yellow crusts. These features were observed in jellyfish stings from unidentified species,¹² suggesting that *P. noctiluca* may have been the causative species, although further studies are needed to support this assumption.

Histological examination of jellyfish stings reveal nematocysts above the stratum corneum and fine thread-like tubules penetrating the epidermis.¹⁰ We performed selected skin biopsy from dermoscopic brown dots in a sting of 18 h duration and observed dermoepidermal necrosis and fragments of fine refractile threads of the nematocysts in the epidermis (Fig. 5). Dermoscopic-pathological correlation of this single case suggests that "brown dots" may represent the entry point of the nematocyst into the skin (Fig. 1). We used the term "pinpoint brown crusts" (Fig. 3) in larger lesions that may correspond to deeper dermal penetration of the nematocyst, with more necrosis and central crusting.

Table 1	Dermoscopic	findings in 2	5 episodes of	f Pelagia noctiluca	stings.

Dermoscopic feature	Duration of the sting		Total N=25 (%)	P value
	Acute (to 48h) N=13 (%)	Subacute-chronic (>48 h) N = 12 (%)		
Brown dots	12 (92.3)	9 (75.0)	21 (84.0)	N.S
Brown ''Chinese characters'' pattern	5 (38.5)	3 (25.0)	8 (32.0)	N.S
Brown pinpoint crusts	5 (38.5)	6 (50.0)	11 (44.0)	N.S
Whitish-yellow crusts	3 (32.1)	1 (8.3)	4 (15.0)	N.S
Linear purpura	4 (30.8)	1 (8.3)	5 (20.0)	N.S
Scale-crust	2 (15.4)	8 (66.7)	10 (40.0)	0.02 [§]
Dotted vessels	5 (38.5)	4 (33.3)	9 (36.0)	N.S
Reticular telangiectasia	2 (15.4)	2 (16.7)	4 (16.0)	N.S
Pinkish hue	4 (30.8)	10 (83.3)	14 (56.0)	0.008
Serpentine ulceration	1 (7.7)	6 (50.0)	7 (28.0)	0.05§

[§] After applying the correction for continuity.

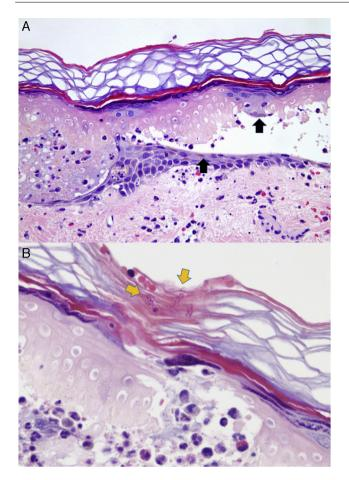

Figure 5 Dermoscopic-pathological correlation of brown dots. (A) Epidermal necrosis with vesicle formation. Melanin is found dispersed into the debris and remnants of pigmented keratinocytes (black arrows). Dermal inflammation with oedema, vasodilatation and erythrocyte extravasation is shown (H&E $100 \times$). (B) Fragments of the tubules of nematocysts are seen in the stratum corneum (yellow arrows) (H&E $200 \times$).

When no pigment was observed, the term ''whitish-yellow crusts'' was used.

The exumbrella and oral arms of *P. noctiluca* have brown pigment of melanic nature mainly located on the ''warts''.²² We could speculate that this exogenous pigment could penetrate the skin through the puncture²⁰ contributing to the brown colour observed on dermoscopy. However, the more probable explanation is that the brown colour is due to epidermal melanin dispersed in the necrotic content of the vesicles, as observed in the histology (Fig. 5A). When the vesicles observed histologically merge, the resulting dermoscopic image is a combination of dots and lines that do not follow the normal skin marks. Because are reminiscent of the Chinese alphabet letters, we termed this pattern brown "Chinese characters" (Fig. 2). Interestingly, at least one of the dermoscopic brown structures described was present in 23 episodes (88%) and these findings may be a characteristic dermoscopic feature of *P. noctiluca* stings. Although less common than the brown dots, the brown "Chinese characters' pattern, to our knowledge, has not been described in any other disease vet. All of these dermoscopic features disappeared over time, and were no longer perceptible after 4 weeks (Fig. 1B). These findings may help us in the differential diagnosis with post-inflammatory pigmentation due to the jellyfish sting,^{15,20} which shows blue or grey granules on dermoscopy, corresponding to melanin in the papillary dermis.²³

Histological analysis of jellyfish stings often show extravasation of erythrocytes¹⁰ (Fig. 5) and we believe that clinical visualization of linear purpura (Fig. 3B) is most probably caused by direct toxicity of the vascular endothelium from the *P. noctiluca* venom.² Dermoscopic vascular features such as pinkish hue and red dots (Fig. 3A) were more frequent in chronic lesions. The red dots may be due to toxic or immunologic damage of the venom to the vessels. Circular milky-red areas were observed in only one case of persistent chronic reaction (Fig. 4B). The dermoscopic image of serpentine ulceration (Fig. 4A) may be explained by the cytotoxic and dermonecrotic properties of the venom.² The feature of serpentine ulceration together with brown dots would be very suggestive of contact with the tentacles of *P. noctiluca*.

Although visual recognition of the jellyfish is the usual method to identify the jellyfish species in field studies, ^{17,18} this method may involve species misclassification. In our series, all patients were residents and had no difficulty in recognizing the jellyfish when the pictures were shown. The second most frequent jellyfish that regularly arrives at the Balearic beaches is *A. aurita*, ¹⁷ easily distinguishable from *P. noctiluca*. Misrecognition with *C. hysoscella* (compass jellyfish) or *Chrysaora quinquecirrha* (sea nettle) is possible, but both are much less common than *P. noctiluca* in our beaches. ^{16,17} Another limitation of our study is that our findings are limited to an unique jellyfish species. Further studies are needed to evaluate these dermoscopic features in jellyfish stings caused by species other than *P. noctiluca*.

In conclusion, this study of the dermoscopic spectrum of jellyfish stings identifies 4 dermoscopic features that may represent the penetration of *P. noctiluca* nematocysts: brown dots, brown "Chinese characters" pattern, pinpoint brown crusts and whitish-yellow crusts. We believe that our study provides further knowledge in an unexplored field of dermoscopy. The recognition of these dermoscopic findings in typical cases of *P. noctiluca* stings may help us to establish the diagnosis when a clear history of contact with the cnidarian is lacking.

Ethical disclosures

Protection of human and animal subjects. The authors declare that no experiments were performed on humans or animals for this investigation.

Right to privacy and informed consent. The authors declare that no patient data appears in this article.

Confidentiality of data. The authors declare that no patient data appears in this article.

Conflicts of interest

The authors declare no conflict of interest.

References

- Williamson JA, Fenner PJ, Burnett JW. Venomous and poisonous marine animals: a medical and biological handbook. 1st ed. Sydney: University of New South Wales Press; 1996.
- Mariottini GL, Giacco E, Pane L. The mauve stinger *Pelagia* noctiluca (forsskål, 1775). Distribution, ecology, toxicity and epidemiology of stings. A review. Mar Drugs. 2008;6:496–513.
- **3.** Ghosh SK, Bandyopadhyay D, Haldar S. Lichen planus-like eruption resulting from a jellyfish sting: a case report. J Med Case Rep. 2009;3:7421.
- Asztalos ML, Rubin AI, MacFarlane CG, Castelo-Soccio L. Recurrent dermatitis and dermal hypersensitivity following a jellyfish sting: a case report and review of literature. Pediatr Dermatol. 2014;31:217–9.
- Burnett JW, Horn TD, Mercado F, Niebyl PH. Phytophotodermatitis mimicking jellyfish envenomation. Acta Derm Venereol. 1988;68:168–71.
- Haddad V. Environmental dermatology: skin manifestations of injuries caused by invertebrate aquatic animals. An Bras Dermatol. 2013;88:496–506.
- Angelini G. Dermatitis caused by coelenterates. In: Aquatic dermatology. 1st ed. Milano: Springer-Verlag Ita; 2012. p. 13–58.
- 8. Cestari TF, Dantas LP, Boza JC. Acquired hyperpigmentations. Anais Brasileiros De Dermatologia. 2014;89:11–25.
- 9. Bhushan P, Manjul P, Baliyan V. Flagellate dermatoses. Indian J Dermatol Venereol Leprol. 2014;80:149–52.
- Rubin AI, Strutton G, Weedon D. Marine injuries. In: Weedon's skin pathology. 3rd. Ed. London: Elsevier; 2010. p. 642–3.
- 11. Nasca MR, Lacarrubba F, Micali G. Diagnosis of trombiculosis by videodermatoscopy. Emerg Infect Dis. 2014;20:1059-60.
- del Pozo Hernando LJ, Izquierdo Herce N, Martín Santiago A, Escalas Taberner J, Bauzá Alonso A. Dermatoscopic findings in jellyfish stings. Abstracts from the 3rd World Congress of Dermoscopy, May 17 to 19, 2012, Brisbane Australia. Dermatol Pract Concept. 2012;2:16.

- Ohtaki N, Oka K, Sugimoto A, Akizawa T, Yasuhara T, Azuma H. Cutaneous reactions caused by experimental exposure to jellyfish, *Carybdea rastonii*. J Dermatol. 1990;17:108–14.
- Govern De Les Illes Balears. Detección de medusas en el mar balear y su relación con las condiciones ambientales: hacia el desarrollo de un sistema de predicción pre-operacional; 2015. Retrieved from: http://www.caib.es/pidip/annexes/ 2015/3/11/1934310.pdf
- Maretic Z, Russell F, Ladavac J. Epidemic of stings by the jellyfish *Pelagia noctiluca* in the adriatic. In: Eaker D, Wadstrum T, editors. Natural toxins. Pergamon Press; 1980. p. 77–82.
- De Donno A, Idolo A, Bagordo F. Epidemiology of jellyfish stings reported to summer health centres in the Salento peninsula (Italy). Contact Dermatitis. 2009;60:330–5.
- 17. Dirección General de Sostenibilidad de la Costa y del Mar División para la Protección del Mar. Campaña medusas. Experiencias y resultados obtenidos. 1st ed. Madrid: Ministerio de Medio Ambiente y Medio Rural y Marino; 2011. Available from: http://www.magrama.gob.es/es/costas/campanas/campanamedusas/medusas_expe_resultados_tcm7-171333.pdf
- Canepa KA, Fuentes CH, Sabatés A, Piraino S, Boero F, Gili JM. *Pelagia noctiluca* in the Mediterranean Sea. In: Pitt KA, Lucas CH, editors. Jellyfish blooms. 1st ed. Dordrecht: Springer; 2014. p. 237–66.
- **19.** Junghanss T, Bodio M. Medically important venomous animals: biology, prevention, first aid, and clinical management. Clin Infect Dis. 2006;43:1309–17.
- **20.** Kokelj F, Burnett JW. Treatment of a pigmented lesion induced by a *Pelagia noctiluca* sting. Cutis. 1990;46:62–4.
- Shapo L, Saker L. A case of immediate and delayed reactions after contact with a venomous mauve-stinger jellyfish in a diabetic patient. IJCRI. 2013;4:388–91.
- 22. Fox DL, Millott N. The pigmentation of the jellyfish, *Pelagia noctiluca* (Forskål) var. panopyra Peron and Lesueur. Proc R Soc Lond B: Biol Sci. 1954;142:392–408.
- **23.** Bowling J. Diagnostic dermoscopy the illustrated guide. Chichester, U.K: John Wiley & Sons; 2012.