



Full English text available at www.actasdermo.org



CASE AND RESEARCH LETTERS

Pulmonary and Lymph Node Sarcoidosis Associated With Anti-Tumor Necrosis Factor Therapy in a Patient With Psoriasis: A New Case of This Paradoxical Phenomenon^{*}



Sarcoidosis pulmonar y ganglionar en un paciente con psoriasis durante terapia anti-TNF alfa: nuevo caso de fenómeno paradójico

To the Editor:

We present the case of a 43-year-old man with a history of mild perinatal anoxic encephalopathy, obesity since childhood, and severe plaque psoriasis diagnosed at 28 years of age, not controlled by topical treatments.

Prior to starting systemic treatment, the patient presented multiple infiltrated and desquamating erythematous plaques, particularly affecting the lumbosacral region and legs, with a psoriasis area severity index (PASI) > 15. However, there was no nail or joint involvement. Given the patient's degree of dependence and the lack of response to previous systemic treatments with acitretin and methotrexate, it was decided to start biological therapy, and additional tests were therefore requested, including complete blood count, biochemistry, urinary sediment, chest x-ray, and a tuberculin test, all of which were negative or normal. Treatment was then started with etanercept 50 mg administered subcutaneously once a week, after performing the induction course, obtaining a good clinical response and achieving a PASI of 75% at 10 weeks.

Despite normal laboratory results during the anti-tumor necrosis factor (TNF) therapy and for 2 years of follow-up, a persistent moderate leucopenia was later detected in serial blood tests, and a chest x-ray, serology, and evaluation by the hematology department were therefore requested. A detailed medical history did not detect associated systemic symptoms.

1578-2190/© 2014 Elsevier España, S.L.U. and AEDV. All rights reserved.

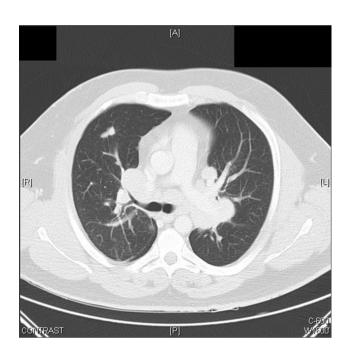

Figure 1 High resolution computed tomography, axial cuts: Multiple nodules forming masses were observed in the mediastinum, at both hila, and in the left supraclavicular fossa, in addition to nodular pulmonary involvement.

The chest x-ray revealed a parahilar mass consistent with the high-resolution computed tomography findings of multiple mediastinal, parahilar, and supraclavicular lymph nodes and multiple pulmonary nodules (Fig. 1). Given the possibility of a lymphoproliferative disease, mediastinoscopy was performed to take a lymph node biopsy. Histology showed chronic noncaseating granulomatous inflammation with a negative Ziehl-Neelsen stain and negative polymerase chain reaction test for *Mycobacterium tuberculosis* (Fig. 2).

Based on these findings, a diagnosis of pulmonary and lymph node sarcoidosis was made and the anti-TNF treatment was interrupted. Given the absence of respiratory symptoms, we took a conservative approach, with clinical and radiological follow-up of the patient.

Six months after withdrawing the anti-TNF treatment because of the diagnosis of sarcoidosis, we observed a radiological improvement (Fig. 3) with a marked decrease in the size of the lymphadenopathies, and a complete blood count within normal limits.

[☆] Please cite this article as: Padilla-España L, Habicheyn-Hiar S, de Troya M. Sarcoidosis pulmonar y ganglionar en un paciente con psoriasis durante terapia anti-TNF alfa: nuevo caso de fenómeno paradójico. Actas Dermosifiliogr. 2015;106:760-762.

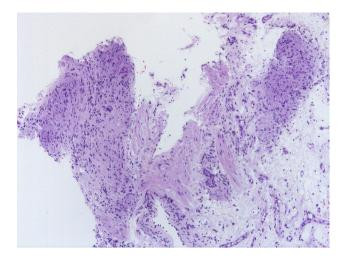

Figure 2 Noncaseating chronic granulomatous inflammation in the transbronchial biopsy. Hematoxylin-eosin, original magnification x200.

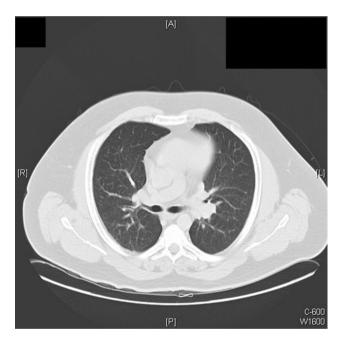

Figure 3 High resolution computed tomography showing a significant reduction in the pulmonary nodules and parahiliar lymph nodes 6 months after diagnosis and the interruption of anti-TNF treatment.

The ever wider off-label use of anti-TNF drugs in the fields of rheumatology and dermatology and in autoinflammatory diseases in other specialist fields explains the increase in the incidence of paradoxical phenomena in recent years.¹ These are exacerbations or the new appearance of inflammatory conditions that usually respond to the use of anti-TNF therapy,² such as psoriasiform rashes,³ uveitis, and the onset of other granulomatous diseases (Crohn disease and sarcoidosis). Controversy continues over the etiologic and pathogenic mechanisms underlying these phenomena, although it has been suggested that TNF inhibition may provoke a dysregulation of the compensatory proinflammatory cascade.⁴ Fewer than 50 cases of pulmonary sarcoidosis induced by anti-TNF treatment have been reported in the literature, and the disease was only confirmed histologically in 27.^{5,6} The majority of cases have developed in patients with rheumatic inflammatory diseases, particularly rheumatoid arthritis (15%), followed by the spondyloarthropathies (7%) and psoriatic arthritis (4%). The most widely used TNF inhibitor was etanercept (52%), folowed by infliximab (30%) and adalimumab (18%). The diagnosis of sarcoidosis was made after a mean treatment duration of 23 months.⁷ In all cases the treatment was interrupted and glucocorticoid therapy was administered in half of the patients; the clinical course of the sarcoidosis was satisfactory, with complete resolution in the majority of cases (89%).⁷

The development of pulmonary sarcoidosis in patients treated with TNF inhibitors for psoriasis without joint involvement is rarer or, at least, it has not been reported as frequently in the literature. Ours is the second reported case induced by etanercept.⁸

Differences in dosage and the follow-up of patients on TNF inhibitor treatment in rheumatology compared with those with exclusively cutaneous pathology could be the reason for this difference.

Although the etiological and pathogenic mechanisms remain unclear, it has been suggested that TNF inhibition could alter the expression of certain cytokines, such as interleukin (IL) 2, IL-18, and interferon- γ . Although all anti-TNF drugs act by blocking this proinflammatory cytokine, there are major differences both in their structure and in their pharmacokinetic and pharmacodynamic characteristics. The higher incidence of sarcoidosis with etanercept compared with other anti-TNF agents may be because this drug shows binding limited to transmembrane TNF, leaving the monomeric soluble form unbound, and it does not cause cell lysis, meaning that TNF inhibition would not be sufficient to prevent the formation of granulomas.⁹

Ever more dermatologic diseases may benefit from the use of anti-TNF agents; the disease that has typically been described is psoriasis,¹⁰ but the efficacy of this agent has recently been reported in other inflammatory diseases such as hidradenitis suppurativa and pyoderma gangrenosum. Paradoxical phenomena, in particular sarcoidosis, have been appearing with increasing frequency during treatment with anti-TNF agents, and dermatologists must therefore take this possible complication into account and ensure early recognition.

References

- Tong D, Manolios N, Howe G, Spencer D. New onset sarcoid-like granulomatosis developing during anti-TNF therapy: an underrecognised complication. Intern Med J. 2012;42:89–94.
- Lamrock E, Brown P. Development of cutaneous sarcoidosis during treatment with tumour necrosis alpha factor antagonists. Australas J Dermatol. 2012;53:87–90.
- Puig L, Morales-Múnera CE, López-Ferrer A, Geli C. Ustekinumab treatment of TNF antagonist-induced paradoxical psoriasis flare in a patient with psoriatic arthritis: case report and review. Dermatology. 2012;225:14–7.
- Burns AM, Green PJ, Pasternak S. Etanercept-induced cutaneous and pulmonary sarcoid-like granulomas resolving with adalimumab. J Cutan Pathol. 2012;39:289–93.

- Pink AE, Fonia A, Smith CH, Barker JN. The development of sarcoidosis on antitumour necrosis factor therapy: a paradox. Br J Dermatol. 2010;163:648–9.
- Gifre L, Ruiz-Esquide V, Xaubet A, Gómez-Puerta JA, Hernández MV, Sanmartí R. Lung sarcoidosis induced by TNF antagonists in rheumatoid arthritis: a case presentation and a literature review. Arch Bronconeumol. 2011;47:208–12.
- 7. Farah RE, Shay MD. Pulmonary sarcoidosis associated with etanercept therapy. Pharmacotherapy. 2007;27:1446-8.
- Cathcart S, Sami N, Elewski B. Sarcoidosis as an adverse effect of tumor necrosis factor inhibitors. J Drugs Dermatol. 2012;11:609–12.
- Wallis RS, Ehlers S. Tumor necrosis factor and granuloma biology: explaining the differential infection risk of etanercept and infliximab. Semin Arthritis Rheum. 2005;34:34–8.

Vitamin B12 Deficiency and its Numerous Skin Manifestations*



Déficit de vitamina B12 y sus diversas manifestaciones dermatológicas

To the Editor:

The patient was a 59-year-old woman with a history of type 2 diabetes mellitus, hypertension, and gout who was receiving treatment with metformin, valsartan, enalapril, and allopurinol. She consulted a dermatologist 1 month after developing hyperpigmented macules. While the lesions appeared initially on the palms of the hands and soles of the feet, the patient subsequently developed widespread cutaneous involvement, predominantly in intertriginous areas (Figs. 1 and 2). Of particular note were hyperpigmented macules on the lips and longitudinal melanonychia on the fingernails (Fig. 3). The differential diagnosis was lichen planus pigmentosus-inversus or an adverse drug reaction of the liquenoide type. Two skin biopsies showed a superficial spongiotic and psoriasiform perivascular dermatitis with eosinophils, consistent with an adverse drug reaction. On follow-up at 6 months, the patient presented mucocutaneous jaundice, asthenia, and dyspnea at rest. A series of tests were ordered and the results revealed severe megaloblastic anemia (Table 1). In the etiologic study, high titers of antibodies to parietal cells and intrinsic factor were found, and upper digestive tract endoscopy showed chronic atrophic inflammation of the gastric mucosa. The results of the following tests were normal: iron, folate, cortisol, thyroid-stimulating hormone, free thyroxine, rapid plasma reagin, and serological assays for human immunodeficiency virus, hepatitis B virus, and hepatitis C virus. Treatment with intravenous vitamin B12 was started. The patients progressed satisfactorily, with partial regression of the skin lesions and complete remission of hematologic abnormalities after 5 months of follow-up (Table 1).

 Ferrándiz C, Carrascosa JM, Toro M. Prevalence of psoriasis in Spain in the age of biologics. Actas Dermosifiliogr. 2014;105:504–9.

L. Padilla-España,* S. Habicheyn-Hiar, M. de Troya

Servicio de Dermatología, Hospital Costa del Sol, Marbella, Spain

* Corresponding author.

E-mail address: laupadesp@gmail.com (L. Padilla-España).

Vitamin B12 plays an important role in the synthesis of DNA and RNA, acting as an enzyme cofactor.¹ Onset of vitamin B12 deficiency is usually subacute, starting when the body's reserves are exhausted. The deficiency can be caused by a range of nutritional problems, including a lack of intrinsic factor, achlorhydria, ileal disease, malnutrition, and malabsorption syndromes.² Diagnosis and treatment are of great clinical importance, mainly because of the progressive hematologic and neurologic involvement.

The following cutaneous manifestations have been described: generalized hyperpigmentation, glossitis, nail abnormalities, and premature graying. Hyperpigmentation is often more pronounced on the limbs, primarily on the dorsum of the hands and feet, in flexural areas, and occasionally on the nails, tongue, and oral mucous membranes.³ Since hyperpigmentation is a nonspecific symptom, a broad range of differential diagnoses should be considered in such cases: diabetes mellitus, Addison disease, Cushing syndrome, post-inflammatory lesions, amyloidosis, melanosis of the skin, heavy metal deposition, thyroid disease, tumors, drug reactions, and porphyria cutanea tarda, among others.⁴

The pathophysiology of hyperpigmentation is still a matter of debate. The first hypothesis was proposed by Gilliam and Cox,⁵ who reported that patients with vitamin B12 deficiency had decreased levels of reduced glutathione (GSH). It is known that GSH inhibits tyrosinase activity and consequently melanogenesis. Low levels of GSH permit increased tyrosinase activity, and thereby favor an increase in melanogenesis. Griepp⁶ proposed a hypothesis involving biopterin, a substance essential to the hydroxylation of phenylalanine. Given the role of phenylalanine in the synthesis of melanin, high levels of this amino acid could explain hyperpigmentation. Marks³ hypothesized that a change in the location and distribution of melanin might be involved, observing that megaloblastic anemia is associated with a defect in the transport of melanin and its incorporation into keratinocytes.

Accurate recognition of the cutaneous manifestations and eventual systemic involvement is essential in establishing a diagnosis. Blood tests may reveal macrocytosis, immature nuclei, and hypersegmented granulocytes. There may be an increase in levels of serum bilirubin and lactate dehydrogenase, as occurred in the present case. The sensitivity of low serum vitamin B12 concentrations (< 200 (g/mL)

^{*} Please cite this article as: Vera-Kellet C, Andino-Navarrete R, Navajas-Galimany L. Déficit de vitamina B12 y sus diversas manifestaciones dermatológicas. Actas Dermosifiliogr. 2015;106: 762–764.