

ACTASDermo-Sifiliográficas

Full English text available at www.actasdermo.org



REVIEW

Update on Hidradenitis Suppurative (Part II): Treatment[☆]



A. Martorell,^{a,*} F.J. García,^b D. Jiménez-Gallo,^c J.C. Pascual,^d J. Pereyra-Rodríguez,^e L. Salgado,^f E. Vilarrasa^g

- ^a Servicio de Dermatología, Hospital de Manises, Valencia, Spain
- ^b Servicio de Dermatología, Hospital Universitario del Sureste, Arganda del Rey, Madrid, Spain
- ^c Unidad de Gestión Clínica de Dermatología, Hospital Universitario Puerta del Mar , Cádiz, Spain
- ^d Hospital General de Alicante, Alicante, Spain
- ^e Hospital Virgen del Rocío, Sevilla, Spain
- ^f Complejo Hospitalario de Pontevedra, Pontevedra, Spain
- ^g Hospital de Santa Creu i Sant Pau, Barcelona, Spain

Received 4 May 2015; accepted 30 June 2015 Available online 9 October 2015

KEYWORDS

Hidradenitis suppurativa; Acne inversa; Surgery; Biologic therapy; Systemic treatment; Adalimumab Abstract Although hidradenitis suppurativa is a common and serious skin condition, its treatment is not well established. It is now accepted that the moderate and severe forms of the disease are associated with marked systemic inflammation. The goal of treatment in hidradenitis suppurative is therefore to achieve systemic control of inflammation. In some cases, surgery may also be necessary to reduce the severity of the manifestations of cutaneous inflammation. Recent advances in our understanding of hidradenitis suppurativa have been accompanied by the emergence of novel approaches to its treatment, including the use of certain biologic drugs. Several clinical trials have been undertaken to test the effects of biologics (mainly adalimumab) in this setting. In this review, we analyze the different treatments available for hidradenitis suppurativa.

© 2015 Elsevier España, S.L.U. and AEDV. All rights reserved.

PALABRAS CLAVE

Hidradenitis supurativa; Acné inversa; Cirugía;

Actualización en hidradenitis supurativa (II): aspectos terapéuticos

Resumen A pesar de la importancia y de la gravedad de la hidradenitis supurativa, el tratamiento de esta enfermedad no se encuentra bien definido. Hoy en día, la hidradenitis es considerada una enfermedad cutánea que principalmente en las formas moderadas y severas

E-mail address: antmarto@hotmail.com (A. Martorell).

^{*} Please cite this article as: Martorell A, García FJ, Jiménez-Gallo D, Pascual JC, Pereyra-Rodríguez J, Salgado L, et al. Actualización en hidradenitis supurativa (II): aspectos terapéuticos. Actas Dermosifiliogr. 2015;106:716–724.

^{*} Corresponding author.

Terapia biológica; Terapia sistémica; Adalimumab se asocia a un marcado componente inflamatorio sistémico. Por lo tanto, el tratamiento de esta enfermedad irá enfocado hacia un manejo sistémico del control de la inflamación, que ocasionalmente irá acompañado de la intervención quirúrgica para reducir la carga de inflamación localizada en la piel.

Los recientes avances en el conocimiento de la enfermedad se han acompañado de novedades terapéuticas, especialmente representadas por el desarrollo de ensayos clínicos de determinadas terapias biológicas, principalmente adalimumab, orientados al tratamiento específico de esta enfermedad.

En la presente revisión se pretende analizar las diferentes alternativas terapéuticas existentes en el manejo de la hidradenitis supurativa.

© 2015 Elsevier España, S.L.U. y AEDV. Todos los derechos reservados.

Introduction

Hidradenitis suppurativa (HS) is currently considered an inflammatory disease of the pilosebaceous follicle with an underlying immune system imbalance that affects genetically predisposed individuals. The course of disease can be modified by exogenous triggers or aggravating factors.^{1,2}

The association between HS and autoimmune and autoinflammatory diseases, such as pyoderma gangrenosum and Crohn disease (Fig. 1),¹ together with clinical and laboratory findings, supports the existence of an immune system imbalance and consequently suggests inadequate control of the inflammatory response around hair follicles in intertriginous areas.

HS represents a true therapeutic challenge, with dermatologists responsible for taking decisions regarding patients' treatment needs.

General Measures

Numerous general measures can be taken to reduce situations that trigger flares, including tobacco cessation, weight reduction, control of cardiovascular risk factors, avoidance of the use of irritants in affected areas, and hair removal using lasers rather than razors. These measures should be complemented by adequate psychological support, which in some cases will need to be intensified.

Local Treatment

The main noninvasive local treatment for localized Hurley stage I or mild stage II lesions is topical clindamycin 0.1% applied every 12 hours. 1-3 In one clinical trial, oral tetracycline administered at 500 mg/12 h did not show superior results to topical treatment with clindamycin. 4 Topical resorcinol 15% has also proven to be effective in reducing the pain and duration of inflammatory lesions in patients with Hurley stage I or II lesions. 1-3 Intralesional corticosteroids are the most common invasive local treatment and the most widely used drug is slow-release triamcinolone acetonide (depot preparation 40 mg/mL). Triamcinolone acetonide injections result in the remission of inflammatory nodules within 48 to 72 hours in patients with acute local lesions. 1

First-Line Systemic/Biologic Therapies

First-line treatments for HS are treatments supported by high levels of evidence and favorable results.

Systemic Treatments

Combined Treatment With Oral Clindamycin and Oral Rifampicin

The combined use of clindamycin 300 mg/12 h and rifampicin 300 mg/12 h for 10 weeks is one of the most common treatments used to induce remission in patients with HS, regardless of disease severity (Hurley stage I, II, or III). The beneficial effects of this combination of antibiotics have been confirmed by all series published to date, including a report of 116 patients. The therapeutic effect is attributable to the anti-inflammatory properties of the 2 drugs and probably also to their ability to destroy the biofilm mentioned in the first part of this review article. The combination is well tolerated, as the most common adverse effects are gastrointestinal discomfort and diarrhea (generally mild). 1

Other antibiotics used to treat HS are doxycycline, minocycline, and rifampicin associated with moxifloxacin and/or metronidazole, with variable response.^{1–3}

Oral Acitretin

The use of acitretin in the treatment of HS is justified by the involvement of psoriasiform hyperplasia in the etiology and pathogenesis of the disease. In a recent study (2014), Matusiak et al.⁷ reported on the efficacy of acitretin (mean [SD] dose, 0.56 [0.08] mg/kg/d) in 17 patients with HS. Nine of the patients completed the 9 months of treatment, and 8 (47%) achieved a reduction of 50% from baseline in the Hidradenitis Suppurativa Severity Index. The authors concluded that acitretin appears to be a promising option for the management of HS, although they cautioned that its use might be limited by the high doses required.

Isotretinoin has not proven to be effective in HS, probably because it primarily causes atrophy of hypertrophic sebaceous glands, which are seen in juvenile acne, but not in HS.^{1,7}

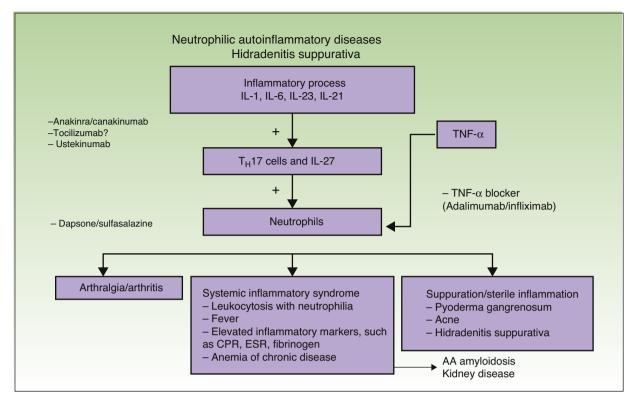

Figure 1 Immunology, clinical presentation, and therapeutic targets of neutrophilic autoinflammatory diseases. IL indicates interleukin; T_H17 , type 17 helper T cells; TNF, tumor necrosis factor; CRP, C-reactive protein; ESR, erythrocyte sedimentation rate.

Dapsone

Dapsone is a nonteratogenic sulfone antibiotic that has antibacterial and anti-inflammatory (mainly antineutrophilic) properties. In a study of 24 patients with Hurley stage I and II disease, treatment with dapsone at doses of between 50 and 200 mg/d resulted in significant clinical improvement in 38% of patients.^{8,9}

Biological Therapies

According to the available evidence, the most effective tumor necrosis factor α (TNF- α) blockers in HS are adalimumab and infliximab.¹⁰

Adalimumab

Adalimumab is supported by the highest levels of evidence (including data from randomized clinical trials) and is considered the most specific treatment for HS. ^{10–12} Based on the data available, it is currently the main drug for the treatment of refractory Hurley stage II disease or moderate to severe Hurley stage III disease.

Dermatologists are familiar with the use of biologic therapy in the setting of cutaneous and articular psoriasis. The standard doses of adalimumab in these cases are 80 mg at week 0, 40 mg at week 1, and 40 mg every other week thereafter. There are, however, clear differences between psoriasis and HS, mainly related to the level of inflammatory activity (Table 1). In the setting of TNF- α -dependent inflammatory disorders, gastroenterologists use adalimumab

administered at doses that are twice as high as those used in psoriasis to treat inflammatory bowel disease (IBD), and Crohn disease in particular, as this has a higher inflammatory burden. The standard regimen used in this setting is 160 mg at week 0 and 80 mg at week 2, followed by 40 mg administered every week or every 2 weeks, as appropriate. According to the latest data available, HS appears to be closer to the inflammatory spectrum of IBD than of psoriasis, and therefore requires treatment with higher doses of adalimumab than those typically used in dermatology; the response rates would be expected to be similar to those seen in IBD.

Results from the latest trials of adalimumab and HS have shown that, just as in IBD, higher induction and maintenance doses than those used in psoriasis are needed to achieve better disease control; the proposed regimen is 160 mg at week 0, 80 mg at week 2, and 40 mg a week from week 4 onwards. $^{12-15}$ These higher doses are justified by the higher levels of TNF- α found in lesional skin in HS compared with psoriasis (Fig. 2). 16

Reports on treatment efficacy for HS are also more similar to those published for IBD than for psoriasis. A retrospective Spanish study of the use of biologic therapy in HS reported complete, lasting remission in approximately 15% of patients and partial remission in approximately 50%. These data, however, should be interpreted with caution as most patients were administered lower doses than those recommended for HS and IBD.

In a double-blind, randomized, placebo-controlled trial of 154 patients with moderate to severe HS who did not

Table 1 Differences Between Cutaneous Psoriasis and Hidradenitis Suppurativa That Influence Treatment of the Latter.

Cutaneous psoriasis	Hidradenitis suppurativa
Less inflammation and easier to control	Greater inflammation and more difficult to control
Does not hurt but can cause itching	Painful and oozes pus (bad smell and stains clothes)
Not disabling (except for psoriatic arthritis) and does not cause scarring	Disabling and leaves permanent scars
Less impact on quality of life	Greater impact on quality of life
Cannot degenerate into cancer	Cancer can arise (chronic inflammation) in HS lesions, predominantly in the perianal and gluteal region
Classic and biologic therapies (with summary of product characteristics and supported by studies with higher levels of evidence)	Adalimumab, only treatment with recommended approval from the European Medicines Agency following completion of randomized clinical trials

respond to or tolerate tetracycline antibiotics, clinical response was achieved by week 16 in 17.6% of patients treated with adalimumab 40 mg weekly, 9.6% of patients treated with adalimumab 40 mg every 2 weeks (psoriasis regimen), and 3.9% of patients treated with placebo. 12

In a more recent phase 3 randomized, placebo-controlled trial (PIONEER II) involving 326 patients, patients were treated with an induction dose of 160 mg (week 0), followed by 80 mg at week 2, and 40 mg weekly starting at week 4. Response was evaluated using the Hidradenitis Suppurativa Clinical Response (HiSCR) measure, which is defined as a reduction of 50% or more in the count of inflammatory lesions (abscesses and inflammatory nodules) and no increase in abscesses or draining fistulas. At week 12,

		Psoriasis	vs	Hidradenitis supurativa
	IL-1	4		31
-	TNF-α	1		5

Figure 2 Comparative levels of proinflammatory cytokines (in number of times increased) in the skin of patients with hidradenitis suppurativa compared with psoriasis.

adalimumab proved to be significantly superior to placebo for the primary endpoint (HiSCR), with a satisfactory response observed in 50% of patients treated with this biologic. Efficacy was observed at week 2, and the adverse effects were similar to those seen in the placebo group and consistent with the safety profile of adalimumab.

Infliximab

Infliximab is the biologic with the longest tradition in the treatment of HS and its use is supported by high levels of evidence, second only to adalimumab. ¹⁷ As occurs with adalimumab, the best results are achieved with an intensified regimen of 5 mg/kg per month ¹⁷ (5 mg/kg at weeks 0, 2, and 6, and monthly thereafter). The main disadvantage of infliximab compared with adalimumab is the need to use an intensified regimen, as a majority of patients with HS are overweight or obese. Furthermore, infliximab infusions need to be administered at a day hospital. Formation of antidrug antibodies may be responsible for the reduction in efficacy observed in certain patients with HS treated with infliximab, but levels have not yet been analyzed in this setting.

Second-Line Systemic/Biologic Therapies

Treatments supported by a lower level of evidence or associated with less favorable results are considered second-line treatments for HS.

Systemic Therapy

Hormone Therapy

There have been isolated case reports of HS responding to contraceptive drugs, such as cyproterone, and antiandrogens, such as finasteride. Randhawa et al. Published a report on 3 pediatric patients with HS who responded favorably to finasteride.

In a report on possible medical treatments in 350 patients with HS, Scheinfeld considered that it would be interesting to investigate the use of dutasteride 0.5 mg/d, as it is a more potent blocker of 5α reductase isoenzyme than finasteride, and in addition, it blocks the type 1 isoenzyme, unlike finasteride. There are, however, no publications on its use in HS.

Systemic Corticosteroids

Patients with HS, like patients with other inflammatory diseases, experience clinical improvement with systemic corticosteroids. Treatment, however, is limited to short cycles due to the risk of long-term adverse effects. There are no standardized regimens for the use of systemic corticosteroids in HS. ^{6,18}

Ciclosporin

Ciclosporin, a calcineurin inhibitor, is a potent immunosuppressant that is very active in inflammatory skin diseases. Its targets include T lymphocytes, interleukin (IL) 2, and TNF- α . Contrasting with the situation in psoriasis, only a few isolated reports showing the efficacy of ciclosporin in severe

HS have been published. The potential of this immunosuppressant in HS should be studied in clinical trial settings.

Methotrexate

Methotrexate has been described as an ineffective drug when used in isolation in HS, 20 but it has not been widely studied. It is frequently used in association with TNF- α blockers, and this combination is therefore supported by robust safety data. It would be interesting to evaluate its synergic effect with adalimumab and its potential for lengthening the therapeutic effect of this drug, as it does in psoriasis.

Alitretinoin

Alitretinoin is a retinoid whose therapeutic potential in HS should be investigated for numerous reasons: it has lower teratogenic potential than acitretin due to its shorter half-life and is therefore suitable for use in women of child-bearing age. It also has greater immunomodulatory effects due to its rexinoid effect. While it is not cheap, it is not more expensive than biologics, and finally, it is not an immunosuppressant.

In an Italian study of 14 patients with HS, alitretinoin administered at 10 mg/d for 24 weeks resulted in clinical improvement in 78.5% of patients.²¹ It would also be interesting to investigate response rates for the 30-mg/d dose.

Other Treatments

Alternative treatments supported by lower levels of evidence for HS include metformin 500 mg/8 h, 1 sulfasalazine 1 g/12 h, 1 and tacrolimus. 22

Biologic Therapies

Anakinra/Canakinumab

Anakinra is an IL-1 receptor antagonist. Although it is indicated for use in rheumatoid arthritis, it is now largely used as an orphan drug for the treatment of autoinflammatory diseases. IL-1 is a proinflammatory cytokine that is very closely associated with sterile inflammation and neutrophils, 1,23 and hence neutropenia features among the drug's possible adverse effects. Response to anakinra has been reported in isolated cases of HS and in an open-label study of 6 patients. However, there have also been reports of treatment failures, possibly due to the high levels of IL-1 detected in HS lesions, i.e., the drug may lack the ability to elicit a response in certain patients (Fig. 2). Anakinra is normally administered subcutaneously at a dose of 100 mg/d, but there has been a report of a patient responding to a dose of 200 mg/d. Local reactions are the main problem associated with the use of anakinra, although these tend to improve after 4 weeks of treatment. Anakinra should not be used in association with TNF- α blockers.

Canakinumab is a fully human $IgG\kappa$ monoclonal antibody targeting IL-1 β . It selectively binds to IL-1 β with high affinity, neutralizing its biological activity by blocking interaction with IL-1 receptors and preventing the production of inflammatory mediators. It is indicated in autoinflammatory syndromes, systemic juvenile idiopathic arthritis, and arthritic gout. It has an advantage over anakinra is that it is administered subcutaneously every 4 or 8 weeks. There has

been a report of satisfactory response to canakinumab in a patient with HS and pyoderma gangrenosum.²³ However, its high cost is a deterrent for the conduct of larger studies in HS.

Ustekinumab

Ustekinumab is a biologic that targets the p40 subunit of IL-12/IL-23. It has proven effective in the treatment of isolated cases of HS.¹ Like adalimumab and infliximab, it is probably more effective when administered at an intensified regimen consisting of 90-mg doses every 2 months; this is supported by a report of treatment failure when administered at the lower dose used for psoriasis.²⁵

Surgical Treatment

Surgery is indicated for the treatment of nodules and isolated fistulas and for severe, extensive disease that does not respond to medical treatment. 1,26,27 Its effectiveness, however, has not yet been evaluated in clinical trials. 27 Additionally, while the literature shows that surgery appears to achieve good results in milder forms of HS, high recurrence rates have been observed in patients with moderate or severe disease and high levels of cutaneous and systemic inflammation treated with surgery only.

Several surgical techniques are indicated for HS:

- 1. Incision and drainage
- 2. Unroofing and marsupialization
- 3. Localized excision
- 4. Wide excision

The choice of surgery and size of margins are determined by the area affected and the degree of involvement.

Preoperative care. Prior reduction of inflammation is recommended in patients with high degrees of inflammation and unclear margins. A 10-to-12-week course of antibiotics is probably sufficient for mild and moderate cases, but a short cycle of oral corticosteroids can also be added. Patients with severe disease can be administered prednisone 40-60 mg/d for 2 to 3 days followed by a decreasing dose over an additional 10 to 12 days. Ciclosporin has also been used, as have TNF- α blockers. General hygiene and dietary measures are recommended in all cases.

Incision and Drainage

Incision with drainage is a simple technique that can be performed under local anesthesia on an outpatient basis. It tends to result in rapid relief of pain in the case of isolated nodules, but recurrence is common.^{28,29}

Punch debridement has also been proposed as a modification of this technique. ³⁰ This procedure involves centering a biopsy punch with a diameter of 5 to 7 mm over an inflamed pilosebaceous unit, which is then debrided by digital pressure followed by curettage. The goal is to remove the remains of the sebaceous gland and/or the follicle containing cells involved in the generation of fistulas and fibrous tracts. Preliminary data suggest that recurrences are relatively infrequent with this technique.

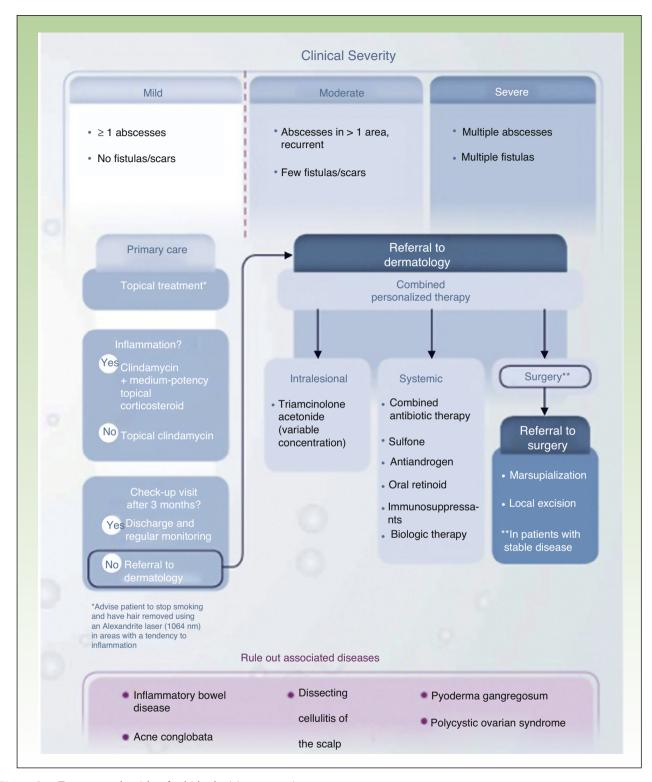

Figure 3 Treatment algorithm for hidradenitis suppurativa. Source: Martorell. 45

Unroofing

Unroofing (or deroofing) with marsupialization is a simple technique that can also be performed on an outpatient basis.³¹ In this technique, the fistulous tract or roof of a

nodule is transfixed using a probe or a mosquito forceps; the tissue is then removed with the aid of a scissors, electric scalpel, or radiofrequency ablation, thereby exposing the bed of the lesion, which is scraped with a curette. The lesions are left to heal by secondary intention. Unroofing is

suitable for recurrent painful stage I or II lesions, and results in acceptable cosmetic results. Approximately 17% of lesions treated using this technique have been found to recur within a mean of 4 to 6 months. ^{31,32}

Local Excision

Local excision has the same advantages and disadvantages as incision and drainage.

Wide Excision

Wide excision involves removing an entire affected area with margins extending beyond the visibly affected region. When used in combination with medical measures and treatments, wide excision is the technique that is most likely to achieve disease control in patients with chronic, extensive stage III disease. 1-29 The surgical defect can be reconstructed using simple local or free flaps, skin grafts, tissue expanders, or simply closure by secondary intention.³³ Assuming that adequate margins can be guaranteed, the reconstruction method does not influence recurrence rates and should therefore be chosen according to the site of excision and the size of the lesion. 34,35 Margins of between 0.5 cm (axillae) and 1.5 cm are recommended. Deep excision extending as far as the fascia or at least 5 mm of fat is important to ensure removal of the deep coils of the apocrine glands. Wide excision, however, does not protect against recurrence at distant apocrine sites.

Several authors advise against using primary closure techniques due to the high risk of recurrence (54%-69.9% vs 13% for grafts and 18% for local flaps), but these higher rates are attributable to the higher number of affected margins or to incomplete resection. ²⁶ Nonetheless, significant differences have been reported for recurrence rates associated with different reconstruction techniques, but it is difficult to compare modalities due to the nature of HS and the number of techniques that exist. Some studies that have assessed recurrence rates by location have reported lower rates in the axillae (3%) and perianal area (0%) than in the groin and perineal region (37%) and submammary area (50%), suggesting that recurrence is more common at sites with larger areas of apocrine glands. ²⁶

Vacuum-assisted closure involves the use of a device that delivers negative pressure to the wound and therefore promotes blood flow, increases the rate of granulation tissue formation, and facilitates wound drainage, thereby reducing bacterial load. This technique has been found to produce better results and lower rates of recurrence when used in larger wounds.³⁶

Lasers and Light

A range of laser and light systems have been used in HS, with varying results. Carbon dioxide laser therapy results in improvement by clinically vaporizing all the layers of tissue as far as the deep subcutaneous fat or fascia. Recurrence is low.³⁷ Hair removal lasers and intense-pulsed light systems also result in clinical improvement by reducing the number of hair follicles and associated inflammation.³⁸

Long-pulsed (1064 nm) Nd:YAG 1064 laser therapy has also been described as effective for the treatment of Hurley stage II and III disease.³⁹ Finally, reports describing the use of photodynamic therapy in series of patients with HS have increased,⁴⁰⁻⁴² but the results are varied and recurrence is high. A standardized photodynamic treatment regimen has not been described.

Other Treatments

Radiation therapy is no longer used to treat HS due to the risk of tumors and the existence of alternative treatments. ⁴³ However, classic studies of this technique show complete remission in 38% of cases and improvement in 40%. Cryotherapy has proven effective in the management of isolated cases of painful HS nodules, as has cryoinsufflation, which involves applying liquid nitrogen into small fistulous tracts using a needle that follows the path of the fistula, followed by 2 freeze cycles in the entire area. ^{43,44} Unfortunately, recovery time is long and the treatment is quite painful.

Conclusions: Towards a Treatment Algorithm

Our review of the different treatment options for HS shows that a) HS is a chronic skin disease with a significant systemic component (largely in moderate and severe forms of the disease) that needs to be controlled medically; b) HS is an inflammatory disease that needs to be treated with a combination of topical and systemic/biologic treatments and, occasionally, surgery of varying levels of complexity; and c) HS is a disabling disease whose management can be optimized by designing personalized therapies overseen by dermatologists with the involvement of primary care physicians, surgeons, and nursing staff, and occasional collaboration from other specialists, such as psychologists and gastroenterologists, among others (Fig. 3).45 Recent data regarding the efficacy of adalimumab in HS, combined with the recent approval of this drug by the European Medicines Agency as a primary specific treatment for HS, will help us to manage cases that require maintenance therapy to achieve optimal control of inflammation.

Conflicts of Interest

The authors declare that they have no conflicts of interest.

References

- 1. Fimmel S, Zouboulis CC. Comorbidities of hidradenitis suppurativa (acne inversa). Dermatoendocrinol. 2010:2:9–16.
- Zouboulis CC, Desai N, Emtestam L, Hunger RE, Ioannides D, Juhász I, et al. European S1 guideline for the treatment of hidradenitis suppurativa/acne inversa. J Eur Acad Dermatol Venereol. 2015;29:619–44.
- 3. Hughes R, Kelly G, Sweeny C, Lally A, Kirby B. The medical and laser management of hidradenitis suppurativa. Am J Clin Dermatol. 2015;16:111–23.
- Jemec GB, Wendelboe P. Topical clindamycin versus systemic tetracycline in the treatment of hidradenitis suppurativa. J Am Acad Dermatol. 1998;39:971–4.

- 5. Gener G, Canoui-Poitrine F, Revuz JE, Faye O, Poli F, Gabison G, et al. Combination therapy with clindamycin and rifampicin for hidradenitis suppurativa: A series of 116 consecutive patients. Dermatology. 2009;219:148–54.
- Rambhatla PV, Lim HW, Hamzavi I. A systematic review of treatments for hidradenitis suppurativa. Arch Dermatol. 2012;148:439–46.
- Matusiak L, Bieniek A, Szepietowski JC. Acitretin treatment for hidradenitis suppurativa: A prospective series of 17 patients. Br J Dermatol. 2014;171:170–4.
- 8. Yazdanyar S, Boer J, Ingvarsson G, Szepietowski JC, Jemec GB. Dapsone therapy for hidradenitis suppurativa: A series of 24 patients. Dermatology. 2011;222:342-6.
- Blok JL, van Hattem S, Jonkman MF, Horváth B. Systemic therapy with immunosuppressive agents and retinoids in hidradenitis suppurativa: A systematic review. Br J Dermatol. 2013;168:243-52.
- Samycia M, Brassard A. Adalimumab in treatment-resistant hidradenitis suppurativa following recurrence after extensive affected area excision: A review of biologics therapy. J Cutan Med Surg. 2013;17:S23-32.
- 11. Miller I, Lynggaard CD, Lophaven S, Zachariae C, Dufour DN, Jemec GB. A double-blind placebo-controlled randomized trial of adalimumab in the treatment of hidradenitis suppurativa. Br J Dermatol. 2011;165:391–8.
- 12. Kimball AB, Kerdel F, Adams D, Mrowietz U, Gelfand JM, Gniadecki R, et al. Adalimumab for the treatment of moderate to severe hidradenitis suppurativa: A parallel randomized trial. Ann Intern Med. 2012;157:846–55.
- Sotiriou E, Goussi C, Lallas A, Chovarda E, Apalla Z, Lazaridou E, et al. A prospective open-label clinical trial of efficacy of the every week administration of adalimumab in the treatment of hidradenitis suppurativa. J Drugs Dermatol. 2012;11: s15–20.
- Martin-Ezquerra G, Masferrer E, Masferrer-Niubò M, Ferran M, Sánchez-Regaña M, Collgros H, et al. Use of biological treatments in patients with hidradenitis suppurativa. J Eur Acad Dermatol Venereol. 2015;29:56–60.
- 15. Jemec GBE, Gottlieb A, Forman S, Mrowietz U, Gelfand JM, Gniadecki R, et al. Efficacy and safety of adalimumab in patients with moderate to severe hidradenitis suppurativa: Results from PIONEER II, a phase 3 randomized placebo-controlled trial. Abstract presented at: European Academy of Dermatology and Venereology; October 8-12, 2014; Amsterdam, Netherlands. Abstract FC08.3.
- 16. Van der Zee HH, de Ruiter L, van den Broecke DG, Dik WA, Laman JD, Prens EP. Elevated levels of tumour necrosis factor (TNF)- α , interleukin (IL)-1 β and IL-10 in hidradenitis suppurativa skin: A rationale for targeting TNF- α and IL-1 β . Br J Dermatol. 2011;164:1292–8.
- 17. Moriarty B, Jiyad Z, Creamer D. Four-weekly infliximab in the treatment of severe hidradenitis suppurativa. Br J Dermatol. 2014;170:986–7.
- Scheinfeld N. Hidradenitis suppurativa: A practical review of possible medical treatments based on over 350 hidradenitis patients. Dermatol Online J. 2013;19.
- 19. Randhawa HK, Hamilton J, Pope E. Finasteride for the treatment of hidradenitis suppurativa in children and adolescents. JAMA Dermatol. 2013;149:732–5.
- 20. Jemec GB. Methotrexate is of limited value in the treatment of hidradenitis suppurativa. Clin Exp Dermatol. 2002;27: 528-9.
- 21. Verdolini R, Simonacci F, Menon S, Pavlou P, Mannello B. Alitretinoin: A useful agent in the treatment of hidradenitis suppurativa, especially in women of child bearing age. G Ital Dermatol Venereol. 2015;150:55–62.
- 22. Ducroux E, Ocampo MA, Kanitakis J, Morelon E, Jullien D, Faure M, et al. Hidradenitis suppurativa after renal transplantation:

- Complete remission after switching from oral cyclosporine to oral tacrolimus. J Am Acad Dermatol. 2014;71:e210-1.
- 23. Jaeger T, Andres C, Grosber M, Zirbs M, Hein R, Ring J, et al. Pyoderma gangrenosum and concomitant hidradenitis suppurativa-rapid response to canakinumab (anti-IL-1 β). Eur J Dermatol. 2013;23:408–10.
- 24. Kono H, Onda A, Yanagida T. Molecular determinants of sterile inflammation. Curr Opin Immunol. 2014;26:147–56.
- 25. Sharon VR, Garcia MS, Bagheri S, Goodarzi H, Yang C, Ono Y, et al. Management of recalcitrant hidradenitis suppurativa with ustekinumab. Acta Derm Venereol. 2012;92: 320-1.
- 26. Ellis LZ. Hidradenitis suppurativa: Surgical and other management techniques. Dermatol Surg. 2012;38:517–36.
- 27. Alikhan A, Lynch PJ, Eisen DB. Hidradenitis suppurativa: A comprehensive review. J Am Acad Dermatol. 2009;60: 539–61.
- 28. Ather S, Chan DSY, Leaper DJ, Harding KG. Surgical treatment of hidradenitis suppurativa: Case series and review of the literature. Int Wound J. 2006;3:159–69.
- Menderes A, Sunay O, Vayvada H, Yilmaz M. Surgical management of hidradenitis suppurativa. Int J Med Sci. 2010;7: 240-7.
- 30. Margesson LJ, Danby FW. Hidradenitis suppurativa. Best Pract Res Clin Obstet Gynaecol. 2014;28:1013–27.
- Van Hattem S, Spoo JR, Horváth B, Jonkman MF, Leeman FWJ. Surgical treatment of sinuses by deroofing in hidradenitis suppurativa. Dermatol Surg. 2012;38:494–7.
- 32. Blok JL, Boersma M, Terra JB, Spoo JR, Leeman FWJ, van den Heuvel ER, et al. Surgery under general anaesthesia in severe hidradenitis suppurativa: A study of 363 primary operations in 113 patients. J Eur Acad Dermatol Venereol. 2015;29: 1590–7.
- 33. Bieniek A, Matusiak Ł, Chlebicka I, Szepietowski JC. Secondary intention healing in skin surgery: Our own experience and expanded indications in hidradenitis suppurativa, rhinophyma and non-melanoma skin cancers. J Eur Acad Dermatol Venereol. 2013;27:1015–21.
- Alharbi Z, Kauczok J, Pallua N. A review of wide surgical excision of hidradenitis suppurativa. BMC Dermatol [Internet]. 2012;12 [citado 29 Ene 2015].
- 35. Rompel R, Petres J. Long-term results of wide surgical excision in 106 patients with hidradenitis suppurativa. Dermatol Surg. 2000;26:638–43.
- 36. Chen YE, Gerstle T, Verma K, Treiser MD, Kimball AB, Orgill DP. Management of hidradenitis suppurativa wounds with an internal vacuum-assisted closure device. Plast Reconstr Surg. 2014;133:370e-7e.
- 37. Hazen PG, Hazen BP. Hidradenitis suppurativa: Successful treatment using carbon dioxide laser excision and marsupialization. Dermatol Surg. 2010;36:208–13.
- 38. Highton L, Chan W-Y, Khwaja N, Laitung JKG. Treatment of hidradenitis suppurativa with intense pulsed light: A prospective study. Plast Reconstr Surg. 2011;128:459–65.
- 39. Mahmoud BH, Tierney E, Hexsel CL, Pui J, Ozog DM, Hamzavi IH. Prospective controlled clinical and histopathologic study of hidradenitis suppurativa treated with the long-pulsed neodymium:yttrium-aluminium-garnet laser. J Am Acad Dermatol [Internet]. 2010;62:637–45.
- 40. Fadel MA, Tawfik AA. New topical photodynamic therapy for treatment of hidradenitis suppurativa using methylene blue niosomal gel: A single-blind, randomized, comparative study. Clin Exp Dermatol. 2015;40:116–22.
- 41. Scheinfeld N. The use of photodynamic therapy to treat hidradenitis suppurativa a review and critical analysis. Dermatol Online J. 2015;21.
- 42. Scheinfeld N, Sharma M, Sharma S, Dudipala RR, Blok JL, Boersma M, et al. Treatment of hidradenitis suppurativa with

intralesional photodynamic therapy using a laser diode attached to an optical cable: A promising new approach. Br J Dermatol [Internet]. 2014;105:370e-7e.

- 43. Fröhlich D, Baaske D, Glatzel M. Radiotherapy of hidradenitis suppurativa-still valid today? Strahlenther Onkol. 2000;176: 286-9.
- 44. Pagliarello C, Fabrizi G, Feliciani C, Di Nuzzo S. Cryoinsufflation for Hurley stage II hidradenitis suppurativa: A useful treatment option when systemic therapies should be avoided. JAMA Dermatol. 2014;150:765–6.
- 45. Martorell A. Acercamiento a la hidradenitis supurativa. 1. $^{\circ}$ ed. Madrid:Editorial Aula;2015 in press.