

ORIGINAL ARTICLE



J.M. Mir-Bonafé,^{a,*} A. Vilalta,^a I. Alarcón,^a C. Carrera,^a S. Puig,^a J. Malvehy,^a R. Rull,^b A. Bennàssar^a

^a Servicio de Dermatología, Unidad de Melanoma, Hospital Clínic, Universidad de Barcelona, Barcelona, Spain ^b Servicio de Cirugía General, Hospital Clínic, Universidad de Barcelona, Barcelona, Spain

Received 21 June 2014; accepted 18 October 2014 Available online 1 April 2015

KEYWORDS Electrochemotherapy; Metastasis; Melanoma; Bleomycin

Abstract

Introduction and objectives: Electrochemotherapy is indicated for the treatment of unresectable cutaneous and subcutaneous tumors. The technique involves the synergistic use of electroporation of cell membranes to increase the cytotoxicity of anticancer drugs delivered to the tumor cells. The aim of this study was to analyze the clinical effectiveness and safety of electrochemotherapy in the treatment of unresectable locoregional recurrent or metastatic melanomas.

Material and methods: We studied 31 patients treated between January 2007 and December 2012. The European Standard Operating Procedures of Electrochemotherapy (ESOPE) were applied in all cases. Treatment response was analyzed as overall patient response (mean response based on results for all lesions treated in a given patient).

Results: Response was classified as partial in 49% of patients and complete in 23%. At 1 year, the level of response achieved had been maintained in 17 patients. Disease progression was observed in 28% of the series. Immediate local complications (pain, swelling, erythema) were mild and resolved within 48 hours in most cases. Eight patients developed subsequent local complications, such as ulcers and secondary infections associated with necrosis of the lesions. These complications were brought under control with topical treatments.

Conclusions: Electrochemotherapy is a very effective, safe, and efficient treatment for advanced locoregional disease in patients with unresectable melanoma lesions.

 $\ensuremath{\mathbb{C}}$ 2014 Elsevier España, S.L.U. and AEDV. All rights reserved.

* Corresponding author.

1578-2190/© 2014 Elsevier España, S.L.U. and AEDV. All rights reserved.

^{*} Please cite this article as: Mir-Bonafé J, Vilalta A, Alarcón I, Carrera C, Puig S, Malvehy J, et al. Electroquimioterapia en metástasis cutáneas de melanoma: Experiencia en 31 casos. Actas Dermosifiliogr. 2015;106:285–291.

E-mail address: jmirbonafe@gmail.com (J.M. Mir-Bonafé).

PALABRAS CLAVE Electroquimioterapia; Metástasis; Melanoma; Bleomicina

Electroquimioterapia en metástasis cutáneas de melanoma: Experiencia en 31 casos

Resumen

Introducción y objetivos: La electroquimioterapia (EQT) es una técnica terapéutica indicada en tumores cutáneos y subcutáneos no resecables quirúrgicamente. La EQT se fundamenta en la acción sinérgica de un fármaco antineoplásico junto con la electroporación de las membranas celulares para aumentar su citotoxicidad. El objetivo del presente estudio es objetivar la eficacia clínica, así como el perfil de seguridad de la EQT como tratamiento en pacientes con recidivas o metástasis cutáneas locorregionales de melanoma no abordables quirúrgicamente. *Material y métodos*: Entre enero de 2007 y diciembre de 2012 se incluyeron 31 pacientes. Todos los tratamientos se realizaron siguiendo las guías de consenso *European Standard Operating Procedures of Electrochemotherapy* (ESOPE). La respuesta se calculó por paciente, obteniendo la media del conjunto de las lesiones.

Resultados: En el 49% de los casos se demostró una respuesta parcial y en el 23% se obtuvo una respuesta completa. Diecisiete pacientes mantuvieron la respuesta al año de seguimiento. En el 28% existió progresión de la enfermedad. Las complicaciones locales inmediatas (dolor, edema, eritema) fueron leves, y se resolvieron en las primeras 48 h en la mayoría de los casos. Ocho pacientes presentaron complicaciones locales posteriores, como ulceración y sobreinfección, secundarias a la necrosis de las lesiones y fueron controladas con tratamientos tópicos.

Conclusiones: La EQT presenta un excelente perfil de eficacia, eficiencia y seguridad, siendo de gran utilidad en el control de la enfermedad locorregional avanzada en el melanoma en lesiones no resecables quirúrgicamente.

© 2014 Elsevier España, S.L.U. y AEDV. Todos los derechos reservados.

286

Introduction

Electrochemotherapy (ECT) is a novel therapeutic option indicated for the treatment of unresectable cutaneous and subcutaneous tumors when, due to the site or extent of the disease, the initial treatment fails or no other treatment options are available.¹ This technique combines the electroporation of cell membranes with the administration of anticancer drugs for the treatment and locoregional control of solid tumors. Since its introduction in the early 1980s, electroporation has been used both in vitro and in vivo to deliver water-soluble substances such as nucleotides, peptides, and drugs to the cell interior.² Electroporation is a physical-chemical technique in which the cell membrane is subjected to a pulsed, high-intensity electrical field, which creates transmembrane channels, or pores, through which water-soluble molecules that under normal conditions are non-permeant can be delivered into the cell cytosol.³ This temporary, reversible permeabilization of the cell membrane makes it possible to achieve a higher intracellular drug concentration. In the case of cisplatin and bleomycin, electroporation increases cytotoxicity by a factor of 100 and 1000, respectively.⁴

In 2006, the European Standard Operating Procedures of Electrochemotherapy (ESOPE)⁵ project studied the efficacy, toxicity, dose, and mechanism of action of ECT and established standard procedures for the technique. The ESOPE study was conducted at 4 European cancer centers with patients who had cutaneous metastases of various etiologies. The local tumor control rate for ECT was 88% with intravenous bleomycin, 73% with intratumoral bleomycin, and 75% with intratumoral cisplatin.

The aims of this study were to analyze the response at 1 month and 1 year as well as the possible complications related to ECT as locoregional therapy in patients with unresectable recurrences or cutaneous metastases of melanoma.

Material and Methods

This was an observational study of a case series in which data were collected both prospectively and retrospectively between January 2007 and December 2012 at the Department of Dermatology of Hospital Clínic (Universitat de Barcelona). Patients were included in the study if they had unresectable recurrences or cutaneous metastases of melanoma or if no alternative treatment was available after the failure of previous therapies. Given the critical situation of these patients, no strict exclusion criteria were applied, with the exception of allergy to bleomycin or its derivatives. Patients who had previously received local or systemic therapies were not excluded. All treatments were carried out in accordance with the ESOPE consensus guidelines.⁵

The Cliniporator electroporation device (IGEA, Italy) was used. The electrodes used to treat cutaneous and subcutaneous lesions consisted of 6 needles of variable length (between 1 and 3 cm). Five of the electrode needles were arranged in the shape of a pentagon, with the sixth needle occupying its geometric center. The intensity and amplitude of the electric pulses were kept higher than 400 V/cm² and 1 A, respectively. Pulse length was 100 ms. Amplitude, frequency, and length of pulses were managed automatically using the console of the device, which controlled the power unit in accordance with the ESOPE guidelines. In each application, 8 electric pulses with the aforementioned characteristics and a frequency of 5000 Hz were produced.

In accordance with the ESOPE protocol,⁶ the electric pulses were started 8 minutes after intravenous injection of bleomycin. The dose of bleomycin administered was $15\,000\,IU/m^2$. ECT was applied under general anesthesia. Informed consent was obtained from all patients.

The lesions were photographed before and after each course of treatment. The following data were collected for each patient: site of lesions, stage of disease, histologic characteristics of primary tumor, presence or absence of distant disease (nodal disease or internal organ metastasis), previous treatments, number of courses of ECT, interval between courses of ECT, dose of bleomycin, number of pulses per session, and side effects. When necessary, patients received a new course of treatment after 4 to 6 weeks. Treatment response was assessed 4 weeks after the last cycle and 1 year after treatment using the following definitions: a) clinical progression (tumor size increase of > 25%); b) locoregional disease stabilization or partial response (tumor size increase of < 25% or decrease of < 50%); or c) complete response (reduction > 50%). Instead of determining the response of each lesion (as has been done in other studies), we determined the mean response of all lesions in each patient in order to obtain an overall result for each patient. (In patients with numerous lesions, it can be confusing to report results for each lesion.)

New lesions that subsequently appeared in untreated regions were considered to be new disease rather than recurrences of treated lesions; consequently, they were not considered in the determination of local response.

Results

Thirty-one patients (16 women and 15 men) were included in the study (Table 1). No patients were excluded. The mean age was 66 years (range, 28-89 years). The mean Breslow thickness of the primary tumor was 4.39 mm (range, 0.8-15 mm). The primary melanomas were of the following types: nodular (8 cases), superficial spreading (7 cases), acral (4 cases), desmoplastic (3 cases), and lentigo maligna (1 case). The type of primary melanoma could not be confirmed in 8 patients referred by other hospitals. The primary tumor was located on the lower limbs in 68% of cases. Other sites included the head and neck (19%), the trunk (10%), and the upper limbs (3%).

A total of 57 ECT sessions were carried out. All patients received at least 1 ECT session; 18 patients had 2 sessions and only 6 had 3 sessions. The number of pulses administered per lesion was determined as a function of lesion size: 2 pulses for lesions less than 5 mm in diameter and 3 to 5 pulses for larger lesions. Five patients developed solid organ metastases before or during the study. The previous treatments received by the patients were as follows: *a*) sentinel node biopsy, 16 cases (with subsequent lymphadenectomy in 10 cases); *b*) lymphadenectomy, 13 cases (without previous sentinel node biopsy in 3 cases); *c*) hyperthermic isolated limb perfusion, 7 cases; and *d*) systemic chemotherapy, 2 cases.

A positive response was observed in 22 patients (72%), with improvement or stabilization of the lesions for at least 12 months of follow-up (Figs. 1 and 2). Of the patients who had a positive response, clinical stabilization occurred in 15

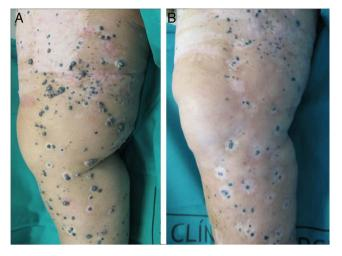

Figure 1 A, Explosive appearance of multiple cutaneous melanoma metastases on the lower limb. B, Clinical response 1 year after the application of electrochemotherapy. Note the halo nevus phenomenon, a frequent result of electrochemotherapy.

cases (49%) and a complete clinical response of the treated lesions was seen in the remaining 7 cases (23%). Disease progression occurred after the ECT cycle in 28% of cases. In 5 of the 15 patients with a partial response, disease progression occurred 8 to 12 months after treatment.

The treatment was well tolerated by most patients and no major complications occurred. The most common systemic side effects were nausea and vomiting, and these were well controlled with medical treatment. Immediate local complications were mild, occurred in all patients, and in most cases resolved within 48 hours. These complications included pain, edema, erythema, and oozing. Eight patients had subsequent local complications such as ulceration and superinfection secondary to necrosis of the lesions. These complications were controlled with topical treatments. One patient died of progressive respiratory failure in the first 7 days of follow-up; no relationship to the ECT was demonstrated.

Discussion

In-transit melanoma metastases are metastatic deposits that occur along the skin between the site of the primary tumor and the regional lymph node group. They have been reported in 5% of patients free of nodal disease and in as many as 20% of patients with lymphatic metastases.⁷ The management of multiple cutaneous recurrences is a therapeutic challenge that affects up to 80% of patients who have melanoma recurrences in the first 5 years of follow-up.8 Although surgical resection is the treatment of choice, this option is not feasible in many cases due to the site or the large number of lesions. Progression of advanced locoregional disease substantially worsens quality of life in these patients because of the torpid progression of the lesions, which cause pain and functional impairment in the affected region. Additionally, the lesions ulcerate, bleed, and increase in number and size, and secondary infection can occur; palliative

Patient	Sex/Age, y	Time From Diagnosis, y	Site	Breslow Thickness, mm	Type of Melanoma	Distant Metastases	Previous Treatments	Number of ECT Sessions	Response at 1 mo	Response at 1 y
1	M/28	5	LL	3.5	NK	Nodal + pulmonary	SNB + L,HP, CT	2	Partial	Progression
2	F/89	11	LL	NK	Acral	None	SNB	2	Progression	Died of local progression
3	F/85	3	LL	NK	NK	None	NK	2	Partial	Partial
4	F/76	15	LL	1.7	SSM	Nodal	SNB + L, HP	2	Partial	Partial
5	M/47	2	LL	3.4	Nodular	Nodal	SNB + L	1	Progression	Progression
6	F/78	9	LL	3	Nodular	Nodal	SNB + L, HP	2	Partial	Progression
7	M/74	3	Head	4	NK	Possibly pulmonary	NK	3	Complete	Complete
8	M/83	4	Head	NK	Desmoplastic	None	NK	1	Complete	Complete
9	F/47	2	Head	12.5	Nodular	Nodal + hepatic	SNB + L, HP, CT	2	Progression	Died of local progression
10	M/67	3	LL	4.7	Acral	None	NK	2	Partial	Partial
11	F/48	4	LL	0.8	SSM	Nodal	SNB + L	3	Partial	Progression
12	M/76	NK	Trunk	NK	NK	None	NK	2	Progression	Progression
13	M/37	NK	Trunk	NK	NK	None	NK	2	Partial	Partial
14	F/44	2	LL	15	Nodular	Nodal	L, HP	1	Progression	Progression
15	F/79	4	LL	2.1	SSM	Nodal	SNB + L	1	Progression	Progression
16	F/63	1	LL	6	Nodular	None	NK	2	Partial	Progression
17	F/66	NK	LL	NK	NK	Nodal + cerebral	L, HP	3	Progression	Progression
18	M/71	3	Trunk	6.7	Nodular	None	L	1	Progression	Died of
										pulmonary fibrosis
19	F/75	2	Head	1.1	SSM	None	NK	2	Partial	Partial
20	M/82	3	Head	1.5	LMM	None	SNB	2	Partial	Partial
21	F/53	12	LL	5	Desmoplastic	None	NK	2	Complete	Complete
22	F/77	2	LL	1.1	SSM	None	SNB	1	Complete	Complete
23	M/76	2	LL	9	Nodular	None	SNB	2	Partial	Partial
24	F/58	5	LL	NK	Acral	None	NK	2	Partial	Partial
25	M/72	5	LL	2.6	Desmoplastic	None	SNB	2	Partial	Partial
26	M/80	6	UL	2.8	SSM	None	SNB	1	Complete	Complete
27	M/55	2	LL	>7	Nodular	Nodal + cerebral	SNB+L, HP	3	Partial	Progression
28	F/61	3	LL	2	Acral	Nodal	SNB + L	2	Complete	Complete
29	M/68	7	LL	1.2	SSM	Nodal	SNB + L	2	Complete	Complete
30	M/71	8	LL	NK	NK	Pulmonary	NK	3	Partial	Partial
31	F/61	4	LL	NK	NK	None	NK	3	Progression	Progression

 Table 1
 Baseline and Response Characteristics of 31 Patients With Melanoma Skin Metastases Treated With Electrochemotherapy.

Abbreviations: CT, chemotherapy; ECT, electrochemotherapy; F, female; HP, hyperthermic perfusion; L, lymphadenectomy; LL, lower limbs; LMM: lentigo maligna melanoma; M, male; NK, not known; SNB, sentinel node biopsy; SSM, superficial spreading melanoma; UL, upper limbs.

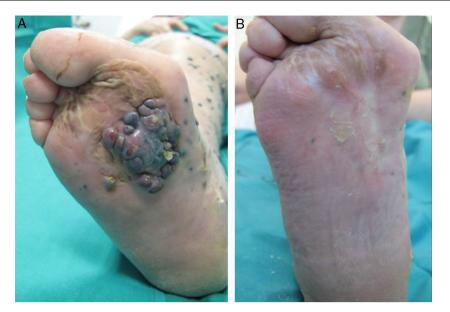

Figure 2 A, Large nodular plantar melanoma with multiple skin metastases along the leg. B, Resolution of the tumor 1 year after treatment with electrochemotherapy.

treatments are therefore necessary. Unfortunately, however, there is no consensus regarding the management of these cases because the available therapeutic options are limited, very expensive, and have variable results. As a result, the prognosis is poor and 5-year survival rates range from 12% to 37%.⁹ There are various treatment options: imiquimod,¹⁰ ECT, systemic chemotherapy,¹¹ radiotherapy,¹² intralesional interleukin-2,¹³ interferon alfa,¹⁴ intratumoral bacillus Calmette-Guérin,¹⁵ and hyperthermic isolated limb perfusion.^{16,17} These treatments have produced variable results.

ECT is a novel option for treating unresectable cutaneous and subcutaneous tumors of various etiologies when previous treatments have failed. The utility of ECT has been reported in melanoma,^{18,19} Kaposi sarcoma,²⁰ basal cell carcinoma,²¹ and squamous cell carcinoma.¹ In a recent study, 3 cases of primary cutaneous marginal zone B-cell lymphoma responded to ECT.²² Positive responses have also been reported in cutaneous and subcutaneous metastases of gastric cancer,²³ breast cancer,²⁴ and squamous cell carcinoma of the head and neck. The applicability of ECT with longer electrodes and other systems is currently being investigated in deeper-seated lesions such as bone metastases, soft-tissue sarcomas,²⁵ and colorectal liver metastases.²⁶

Very high overall response rates have been reported in cutaneous melanoma metastases. One study reported a partial response in 39% of cases and a complete response in 23% of cases (61% overall response rate).²⁷ Another study reported a complete response in 58% of cases and a partial response in 35% of cases (93% overall response rate).²⁸ In our study, partial response occurred in 49% of cases and complete response in 23% of cases (72% overall response rate). Disease progression occurred in 28% of cases. Some authors have observed better responses in nodules < 2 cm.²⁹ In melanoma, ECT is currently only used as palliative treatment because it does not alter the progression of metastases in internal organs and has not been shown to increase survival.³⁰ However, Caracò et al³¹ reported that 21.7% of patients had a long-lasting complete response after a mean follow-up of 27.5 months. Locoregional use of ECT could therefore play an important role in the medium term, in addition to controlling the disease and preventing complications in the short term. In addition, because the secondary effects associated with ECT are minimal, patients can be retreated until a better response is achieved.²⁸ In our case series, we also found that the positive results are maintained for at least 1 year in most cases.

The side effects of ECT tend to be mild and transient. In our experience, complications such as erythema, edema, and pain always appear immediately and resolve within a few days of the procedure. Nausea and vomiting require special attention because of the discomfort they cause. Myoclonias have been reported in some case series.³⁰ Late side effects and complications have rarely been reported. It is therefore interesting that 8 of our patients had late local complications such as ulceration and secondary infections associated with necrosis of the lesions; these complications were controlled with topical treatments. Moreover, bleomycin is known to induce a wide variety of respiratory and pulmonary dysfunctions, including pulmonary fibrosis.³² Systemic toxicity is low in ECT because the bleomycin doses administered systemically are relatively low (the very high intratumoral concentrations of cytostatic agents are a result of electroporation). Nevertheless, 1 patient in our study died from a worsening of underlying pulmonary fibrosis. We therefore suggest the use of cisplatin in patients with underlying pulmonary alterations.

Due to its high response rate, lower morbidity, and lower cost, ECT is starting to replace hyperthermic isolated limb perfusion as the first choice in the treatment of locoregional melanoma metastases in the limbs.³³ ECT also has a hemostatic effect. It reduces blood flow, which, in addition to having an antitumor effect, makes it possible to immediately control bleeding in advanced skin tumors,³⁴ a frequent complication that worsens quality of life considerably. Some researchers have successfully used ECT to stop bleeding in refractory melanoma metastases.³⁵

In conclusion, ECT is a palliative yet highly useful option for controlling recurrent melanoma or multiple unresectable cutaneous melanoma metastases when the initial treatment fails or when no other treatment options exist due to the site or extent of the disease. In the near future, however, ECT may become the therapy of choice in advanced locoregional disease due to its excellent profile of efficacy, efficiency, and safety.

Ethical Disclosures

Protection of human and animal subjects. The authors declare that no experiments were performed on humans or animals for the purpose of this study.

Data confidentiality. The authors declare that no private patient data are disclosed in this article.

Right to privacy and informed consent. The authors declare that no private patient data are disclosed in this article.

Conflicts of Interest

The authors declare that they have no conflict of interest.

References

- Testori A, Tosti G, Martinoli C, Spadola G, Cataldo F, Verrecchia F, et al. Electrochemotherapy for cutaneous and subcutaneous tumor lesions: A novel therapeutic approach. Dermatol Ther. 2010;23:651–61.
- Heller LC, Heller R. Electroporation gene therapy preclinical and clinical trials for melanoma. Curr Gene Ther. 2010;10:312–7.
- Queirolo P, Marincola F, Spagnolo F. Electrochemotherapy for the management of melanoma skin metastasis: A review of the literature and possible combinations with immunotherapy. Arch Dermatol Res. 2014.
- Gimbel MI, Delman KA, Zager JS. Therapy for unresectable recurrent and in-transit extremity melanoma. Cancer Control. 2008;15:225–32.
- 5. Marty M, Sersa G, Garbay JR, Gehl J, Collins CG, Snoj M, et al. Electrochemotherapy an easy, highly effective and safe treatment of cutaneous and subcutaneous metastases: results of ESOPE (European Standard Operating Procedures of Electrochemotherapy) study. Eur J Cancer. 2006;4:3–13.
- 6. Mir LM, Gehl FJ., Sersa G, Collins CG, Garbay JR, Billard V, et al. Standard operating procedures of the electrochemotherapy: instructions for the use of bleomycin or cisplatin administered either systemically or locally and electric pulses delivered by the Cliniporator by means of invasive or non-invasive electrodes. Eur J Cancer. 2006;4:14–25.
- Kretschmer L, Beckmann I, Thoms KM, Mitteldorf C, Bertsch HP, Neumann C. Factors predicting the risk of in-transit recurrence after sentinel lymphonodectomy in patients with cutaneous malignant melanoma. Ann Surg Oncol. 2006;13:1105–12.
- Leon P, Daly JM, Synnestvedt M, Schultz DJ, Elder DE, Clark WHJJr. The prognostic implications of microscopic satellites

in patients with clinical stage 1 melanoma. Arch Surg. 1991;126:1461–8.

- Pawlik TM, Ross MI, Thompson JF, Eggermont AM, Gershenwald JE. The risk of in-transit melanoma metastasis depends on tumor biology and not the surgical approach to regional lymph nodes. J Clin Oncol. 2005;23:4588–90.
- Siguenza M, Pizarro A, Mayor M, Vidaurrazaga C, Miralles L, Gonzalez-Beato M, et al. Topical treatment of melanoma skin metastases with imiquimod. Actas Dermosifiliogr. 2005;96:111-5.
- Luke JJ, Schwartz GK. Chemotherapy in the management of advanced cutaneous malignant melanoma. Clin Dermatol. 2013;31:290-7.
- 12. Barker CA, Lee NY. Radiation therapy for cutaneous melanoma. Dermatol Clin. 2012;30:525-33.
- Dehesa LA, Vilar-Alejo J, Valeron-Almazan P, Carretero G. Experience in the treatment of cutaneous in-transit melanoma metastases and satellitosis with intralesional interleukin-2. Actas Dermosifiliogr. 2009;100:571–85.
- 14. Hansson J, Aamdal S, Bastholt L, Brandberg Y, Hernberg M, Nilsson B, et al. Two different durations of adjuvant therapy with intermediate-dose interferon alfa-2b in patients with high-risk melanoma (Nordic IFN trial): A randomised phase 3 trial. Lancet Oncol. 2011;12:144–52.
- Morton DL, Eilber FR, Holmes EC, Hunt JS, Ketcham AS, Silverstein MJ, et al. BCG immunotherapy of malignant melanoma: summary of a seven-year experience. Ann Surg. 1974;180:635–43.
- 16. Alegre JF, Duarte M, Sureda Gonzalez M, Bretcha Boix P, Dussan C, Ballester A, et al. Tumor necrosis factor alpha and melfalan-based hyperthermic isolated limb perfusion in locally advanced extremity soft tissue sarcomas and melanomas. Cir Esp. 2012;90:114–20.
- Moreno-Ramirez D, de la Cruz L, Ferrandiz L, Camacho FM. Study and treatment of locally advanced melanoma. Actas Dermosifiliogr. 2009;100:767–79.
- Bennàssar AVN, Malvehy J, Vilalta A. Electroquimioterapia en el tratamiento de las metástasis cutáneas de melanoma. Piel. 2013;28:362-5.
- Carrera C, Bennassar A, Ishioka P, Dalle S, Vilalta A, Fuertes I, et al. Desmoplastic melanoma on the nose: electrochemotherapy as an alternative treatment to local advanced disease. J Eur Acad Dermatol Venereol. 2014;28:424–32.
- 20. Curatolo P, Quaglino P, Marenco F, Mancini M, Nardo T, Mortera C, et al. Electrochemotherapy in the treatment of Kaposi sarcoma cutaneous lesions: A two-center prospective phase II trial. Ann Surg Oncol. 2012;19:192–8.
- 21. Kis E, Baltas E, Kinyo A, Varga E, Nagy N, Gyulai R, et al. Successful treatment of multiple basaliomas with bleomycinbased electrochemotherapy: A case series of three patients with Gorlin-Goltz syndrome. Acta Derm Venereol. 2012;92: 648–51.
- 22. Gatti A, Stinco G, Trevisini S, di Meo N, Signoretto D, Leonardo E, et al. Electrochemotherapy as a novel treatment for primary cutaneous marginal zone B-cell lymphomas. Dermatol Ther. 2014.
- 23. Campana LG, Bertino G, Rossi CR, Occhini A, Rossi M, Valpione S, et al. The value of electrochemotherapy in the treatment of peristomal tumors. Eur J Surg Oncol. 2014;40:260–2.
- 24. Campana LG, Galuppo S, Valpione S, Brunello A, Ghiotto C, Ongaro A, et al. Bleomycin electrochemotherapy in elderly metastatic breast cancer patients: Clinical outcome and management considerations. J Cancer Res Clin Oncol. 2014;140:1557–65.
- 25. Campana LG, Bianchi G, Mocellin S, Valpione S, Campanacci L, Brunello A, et al. Electrochemotherapy treatment of locally advanced and metastatic soft tissue sarcomas: results of a non-comparative phase II study. World J Surg. 2014;38:813–22.

- Edhemovic I, Brecelj E, Gasljevic G, Marolt Music M, Gorjup V, Mali B, et al. Intraoperative electrochemotherapy of colorectal liver metastases. J Surg Oncol. 2014;110:320–7.
- 27. Kis E, Olah J, Ocsai H, Baltas E, Gyulai R, Kemeny L, et al. Electrochemotherapy of cutaneous metastases of melanoma—a case series study and systematic review of the evidence. Dermatol Surg. 2011;37:816-24.
- Quaglino P, Mortera C, Osella-Abate S, Barberis M, Illengo M, Rissone M, et al. Electrochemotherapy with intravenous bleomycin in the local treatment of skin melanoma metastases. Ann Surg Oncol. 2008;15:2215–22.
- 29. Solari N, Spagnolo F, Ponte E, Quaglia A, Lillini R, Battista M, et al. Electrochemotherapy for the management of cutaneous and subcutaneous metastasis: A series of 39 patients treated with palliative intent. J Surg Oncol. 2014;109: 270-4.
- 30. Gaudy C, Richard MA, Folchetti G, Bonerandi JJ, Grob JJ. Randomized controlled study of electrochemotherapy in the local

treatment of skin metastases of melanoma. J Cutan Med Surg. 2006;10:115-21.

- Caraco C, Mozzillo N, Marone U, Simeone E, Benedetto L, Di Monta G, et al. Long-lasting response to electrochemotherapy in melanoma patients with cutaneous metastasis. BMC Cancer. 2013;13:564.
- De A, Guryev I, Lariviere A, Kato R, Wee CP, Mascarenhas L, et al. Pulmonary function abnormalities in childhood cancer survivors treated with bleomycin. Pediatr Blood Cancer. 2014;61:1679–84.
- 33. Hampton T. Electric pulses help with chemotherapy, may open new paths for other agents. JAMA. 2011;305:549–51.
- Jarm T, Cemazar M, Miklavcic D, Sersa G. Antivascular effects of electrochemotherapy: Implications in treatment of bleeding metastases. Expert Rev Anticancer Ther. 2010;10:729–46.
- 35. Snoj M, Cemazar M, Srnovrsnik T, Kosir SP, Sersa G. Limb sparing treatment of bleeding melanoma recurrence by electrochemotherapy. Tumori. 2009;95:398-402.