

REVIEW

Lymphangiogenesis: Implications for Diagnosis, Treatment, and Prognosis in Patients With Melanoma st



I. Pastushenko,^{a,*} C. Conejero,^a F.J. Carapeto^b

^a Servicio de Dermatología, Hospital Clínico Universitario Lozano Blesa, Zaragoza, Spain ^b Facultad de Medicina, Universidad de Zaragoza, Zaragoza, Spain

Received 22 September 2013; accepted 14 February 2014 Available online 3 December 2014

KEYWORDS

Melanoma; Lymphangiogenesis; Sentinel lymph node; Prognosis Abstract Disease course in melanoma often cannot be accurately predicted by means of the prognostic factors usually considered in patients with melanoma; therefore, new factors are clearly needed. Increasingly robust scientific evidence shows that tumor lymph vessels play a key role in melanoma that metastasizes by lymphatic and hematogenous pathways. We review current knowledge and examine the implications of lymphangiogenesis in the diagnosis, treatment, and prognosis of patients with melanoma.

© 2013 Elsevier España, S.L.U. and AEDV. All rights reserved.

PALABRAS CLAVE Melanoma; Linfangiogénesis; Ganglio centinela; Pronóstico

La linfangiogénesis. Sus implicaciones en el diagnóstico, tratamiento y pronóstico del melanoma

Resumen En pacientes con melanoma los factores pronósticos utilizados en muchas ocasiones no permiten una predicción precisa de la evolución de la enfermedad, lo que hace evidente la necesidad de búsqueda de nuevos factores pronósticos. Existe una evidencia científica cada vez más sólida de que los vasos linfáticos tumorales desempeñam un papel importante en la producción de metástasis linfáticas y también hematógenas en pacientes con melanoma. En este trabajo expondremos el estado actual del conocimiento y las implicaciones del proceso de linfangiogénesis en el diagnóstico, tratamiento y pronóstico de los pacientes con melanoma. © 2013 Elsevier España, S.L.U. y AEDV. Todos los derechos reservados.

* Please cite this article as: Pastushenko I, Conejero C, Carapeto FJ. La linfangiogénesis. Sus implicaciones en el diagnóstico, tratamiento y pronóstico del melanoma. Actas Dermosifiliogr. 2014;106:7–16.

* Corresponding author.

E-mail address: jane.pastushenko@gmail.com (I. Pastushenko).

1578-2190/© 2013 Elsevier España, S.L.U. and AEDV. All rights reserved.

Introduction

Melanoma accounts for less than 10% of all skin cancers, but it is responsible for more than 90% of skin-cancer-related deaths.¹ The statistics from recent years are alarming, with a persistent increase in the incidence of melanoma in most countries, particularly in the younger population; such a situation obliges us to consider this tumor as a growing public health problem.² The treatment of choice for melanoma is surgical excision, which achieves a high cure rate if performed early. However, once the tumor has spread beyond the possibility of locoregional surgical control, the prognosis worsens considerably. Fortunately, we now have drugs that have an impact on survival in patients with melanoma.³⁻⁶

The prognostic factors used in daily clinical practice in patients with melanoma are the Breslow thickness, the presence of ulceration, the mitotic index, and the state of the sentinel lymph node.⁷⁻¹² However, evaluation of these parameters does not enable us to accurately predict the disease course in a substantial proportion of patients. More than 15% of patients with a Breslow thickness less than 1 mm develop metastatic disease,¹³ while a large proportion of patients with tumors with a Breslow thickness over 4 mm present a relatively long disease-free survival (58% more than 5 years).¹⁴

Angiogenesis is considered to be 1 of the key processes in the progression and spread of malignant tumors. Angiogenesis is the formation of new capillary blood vessels arising from preexisting vessels; this facilitates tumor spread and, thus, the formation of metastases. Parameters that reflect the degree of tumor angiogenesis have been investigated as prognostic factors in various types of tumors, 15-18 including melanoma.¹⁹⁻²² However, the lack of homogeneous results from those studies means no overall conclusion can be drawn.²³⁻²⁷ For example, the results of the meta-analysis recently published by our group suggest that blood vessel density is very similar between patients who have developed metastases and those with no evidence of metastatic disease.²⁸ In contrast, those 2 groups did appear to show a significant difference in the density and frequency of invasion of the lymph vessels.

It should be noted that, in contrast to angiogenesis, indepth study of the process of lymphangiogenesis has only become possible relatively recently because of the lack of specific markers for the lymphatic endothelium. In order to clarify the role of lymph vessels in the progression and spread of melanoma, we believe it interesting to review the current state of knowledge, evaluating the possible implications of the process of lymphangiogenesis in the diagnosis and treatment of this type of tumor. We also consider it important to describe the more technical aspects, and we therefore provide details of the different methods used to quantify the process of lymphangiogenesis in solid tumors and outline the main characteristics of the markers of the lymphatic endothelium.

Mechanisms of Lymphangiogenesis

In the last decade, research into the field of tumor lymphangiogenesis has identified many of the factors implicated in the growth, proliferation, migration, and survival of lymphatic endothelial cells. The first factors to be defined as responsible for lymphangiogenesis were vascular endothelial growth factor (VEGF)-C and -D, and their receptor, VEGF-receptor (VEGFR)- $3.^{29-32}$ In addition, VEGF-A, considered to be 1 of the most important proangiogenic factors, has also been shown to be able to induce lymph vessel proliferation.³³

VEGF-A, -C and -D act through specific receptors on the lymphatic endothelium (VEGFR). However, they are also able to bind to neuropilin (Nrp)-2, a semaphorin receptor whose expression was first detected in the nervous system, and subsequently in lymphatic endothelial cells. It is thought that Nrp-2 acts as a coreceptor for VEGFR- $3.^{34}$ Further new inducers of the growth and proliferation of lymph vessels have recently been identified, including hepatocyte growth factor,³⁵ fibroblast growth factor,³⁸ and epidermal growth factor³⁹ (Fig. 1). Both tumor cells and macrophages are able to secrete factors that induce lymphangiogenesis.⁴⁰

The discovery and application of specific markers now makes it possible to differentiate blood vessels from lymph vessels; this represents a very important step forward in research into the field of tumor lymphangiogenesis. The most widely used markers are lymph vessel endothelial receptor (LYVE)-1, a membrane protein of unknown function expressed on lymphatic endothelial cells and on activated macrophages,⁴¹ and D2-40, an antibody that recognizes a transmembrane glycoprotein of the lymphatic endothelium called podoplanin.^{42,43} The main characteristics of commercially available antibodies are summarized in Table 1, and the process of lymphangiogenesis and the sites of the markers on the lymphatic endothelial cells are shown diagrammatically in Figure 2.

Lymphangiogenesis and Metastases in Melanoma

As with other types of cancer, the ability to provoke lymph node metastases forms part of the clinical characteristics and natural course of melanoma. In a study by Essner et al.,⁴⁴ the prevalence of lymph node metastases in a cohort of 431 patients with melanoma was 21% at the time of diagnosis. The presence of tumor cells in the sentinel lymph node is one of the most important negative prognostic factors,⁴⁵ but up to 22% of patients with a negative sentinel lymph node study develop disease recurrence with a 5-year mortality of 15%.⁴⁶

In 1997, de Waal et al.⁴⁷ developed a technique for the selective detection of lymph vessels in order to evaluate lymphangiogenesis in melanoma. Their method was based on a double stain of histologic samples using CD31, an antibody that reacts with all types of microvessels, and PAL-E, a specific marker of blood vessel endothelium. Those authors considered that vessels that stained positive for CD31 and negative for PAL-E were lymphatic.⁴⁷ However, although they were able to demonstrate a marked difference in the density of blood vessels in melanomas in a horizontal growth phase versus those with vertical growth, they detected no change in the number of lymph vessels and concluded that melanoma cells were not able to induce lymphangiogenesis.

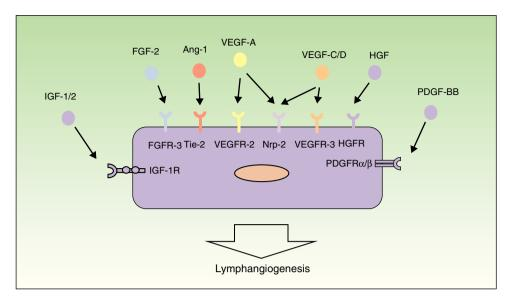

Figure 1 Molecular control of the process of lymphangiogenesis. The diagram shows the principal growth factors involved in the process of lymphangiogenesis and their receptors on the lymphatic endothelium. Ang-1 indicates angiopoietin 1; FGF, fibroblast growth factor; FGFR, FGF receptor; HGF, hepatocyte growth factor; HGFR, HGF receptor; IGF, insulin-like growth factor; IGF-1R, IGF-1 receptor; NRP, neuropilin; PDGF, platelet derived growth factor; PDGFR, PDGF receptor; VEGF, vascular endothelial growth factor; and VEGFR, VEGF receptor.

For 5 years after the publication of that first study on lymphangiogenesis in melanoma there were no further attempts to quantify lymph vessels in this type of tumor until the appearance of commercially available specific antibodies. Using those markers, the majority of authors were able to confirm the presence of intra- and peritumoral lymph vessels in melanoma preparations. However, there has been no consensus regarding interpretation of the results based on

Protein	Antibody	Sensitivity	Specificity	Rea	Reactivity	
				FFT	PET	
VEGFR-3	Anti-VEGF3 (FTL-4)	Lymphatic endothelial cells and fenestrated bone marrow capillaries, liver and pancreatic sinusoids, renal glomerulus, and endocrine glands	No	+	+	
Desmoplakin	Anti-desmoplakin	Intercellular union of the lymphatic endothelium, epithelium, urothelium, hepatocytes	No	+	+	
β -chemokine receptor D6	Anti-β-chemokine receptor D6	Lymphatic endothelial cells of the skin, mucosa and submucosa, intestine, and appendix	Yes?	+	+	
Prox-1	Anti-Prox-1	Lymphatic endothelial cells, heart, liver, pancreas, nervous system	No	+	+	
LYVE-1	Anti-LYVE-1	Lymphatic endothelial cells, endothelium, sinusoidal vessels of liver and pancreas	Yes	+	+	
Podoplanin	D2-40	This is a monoclonal antibody that specifically recognizes human podoplanin	Yes	+	+	

 Table 1
 Summary of the Main Characteristics of the Lymphatic Endothelium Markers.

Abbreviations: FFT, fresh frozen tissue; LYVE, lymphatic vessel endothelial receptor; PET paraffin-embedded tissue; and VEGF, vascular endothelial growth factor; VEGFR, VEGF receptor.

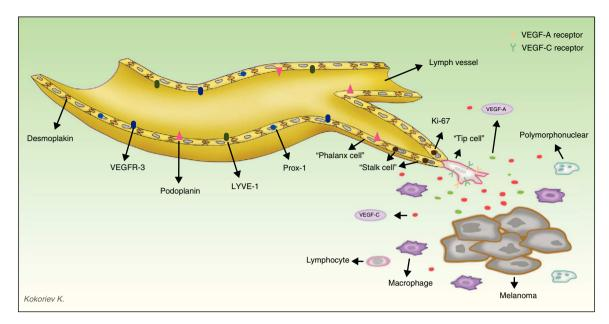

Figure 2 Diagram of the process of tumor lymphangiogenesis and lymph vessel markers. The melanoma cells and tumor macrophages secrete various factors capable of activating the process of lymphangiogenesis. Three types of cell are involved in lymph vessels proliferation. The tip cells express numerous prolymphangiogenic factor receptors on their surface, including vascular endothelial growth factor (VEGF)-A and VEGF-C, and through their pseudopodia they scan the environment and guide the lymphatic sprout in the direction of the highest concentration of those factors. The stalk cells, located behind the tip cells, have no pseudopodia nor do they express high concentrations of prolymphangiogenic factor receptors on their surface. These cells proliferate at a high rate (observe in the diagram that these cells are positive for Ki-67, a proliferation marker); they initiate the process of formation of the vessel lumen and participate in the elaboration of the basement membrane. During the maturation process, the stalk cells transform into phalanx cells, so-named because they arrange themselves to form a single, ordered layer of lymphatic endothelial cells, similar to the organization of soldiers in ancient Greece (*phalanx*). The phalanx cells share morphological characteristics with dormant endothelial cells, but unlike endothelial cells they continue to participate in basement membrane formation. LYVE indicates lymphatic vessel endothelial receptor.

published data. For the majority of authors, the presence of metastases in patients with melanoma correlated significantly with a lower survival, but for some, this expected hypothesis was not satisfied, giving rise to a variety of interpretations, such as the possibility that lymph vessels at the periphery of the tumor and within its parenchyma were nonfunctional.⁴⁸

The main features of the studies that have evaluated the role of lymph vessels in patients with melanoma are summarized in Table 2. The search was performed in the PubMed database using the following MeSH keywords: melanoma and (lymphangiogenesis OR ''lymphatic vessels''). This search identified 226 articles. We selected those studies that used immunohistochemistry techniques to evaluated the density or presence of invasion of lymph vessels in histological preparations of human melanomas. We also reviewed the literature references of the selected papers to identify studies not detected in the search.

The fact that prior to 2006 not all authors were able to demonstrate the prognostic value of lymph vessel density (LVD) and of the presence of lymph vessel invasion (LVI) in patients with melanoma, may be due partly to a lack of agreement on the methods; in 2006, the first international consensus on the methodology of lymphangiogenesis quantification in solid tumors was published.⁶² That paper provided a review of the most relevant aspects of the process of tumor lymph vessel quantification and provided a series of recommendations to be followed in order to achieve homogeneous results that could be compared between different studies.

A number of experimental studies in animals have confirmed the active role of tumor lymphangiogenesis, as well as of growth factors VEGF-C and VEGF-D in the spread of a tumor to the lymph nodes.⁶³ The persistent overexpression of these factors by tumor cells leads to a marked increase in the growth of lymph vessels in the tumor parenchyma, favoring metastatic spread.^{64,65} In an animal model of melanoma, VEGF-C overexpression led to an increase in the number of lymph vessels within the tumor and to an increase in the diameter of the peritumoral vessels.⁶⁶ Similarly, the levels of VEGF-C in melanoma samples from humans have correlated both with the density of lymph vessels within the primary tumor²⁷ and with lymph node metastases in these patients.^{21,67,68}

Importance of Lymphangiogenesis in the Sentinel Lymph Node

The majority of publications on the role of lymphangiogenesis in the progression and spread of melanoma have focused on the morphology and functionality of lymph vessels associated with the primary tumor in the skin. However, the group led by Michael Detmar³³ described a new concept that

No.	Author	Year	No. of Patients	Antibody	Parameter	Result ^a
1	de Waal et al. ⁴⁷	1997	27	CD31/PAL-E, CD34, Anti-Col-ıv	LVD	Negative
2	Dadras et al. ²⁷	2003	37	LYVE-1	LVD, LVI	Positive
3	Straume et al. ⁴⁹	2003	202	LYVE-1	LVD	Positive
4	Shields et al. ⁵⁰	2004	21	LYVE-1	LVD, LVI	Positive
5	Valencak et al. ²⁰	2004	120	D2-40	LVD	Positive
6	Dadras et al. ¹²	2005	45	LYVE-1, D2-40	LVD, LVI	Positive
7	Sahni et al. ⁵¹	2005	36	LYVE-1	LVD	Negative
8	Massi et al. ⁵²	2006	45	D2-40	LVD	Positive
9	Niakosari et al. ⁵³	2008	96	D2-40	LVI	Positive
10	Xu et al. ⁵⁴	2008	106	D2-40	LVD, LVI	Positive
11	Petitt et al. ⁵⁵	2009	27	D2-40	LVI	Negative
12	Doeden et al. ⁵⁶	2009	36	LYVE-1, D2-40	LVI	Positive
13	Petersson et al. ⁵⁷	2009	36	D2-40	LVI	Positive
14	Emmett et al. ¹³	2010	102	LYVE-1	LVD (102), LVI (18) ^b	Positive
15	Fohnet al. ⁵⁸	2011	64	D2-40	LVI	Positive
16	Storr et al. ⁵⁹	2012	202	D2-40	LVD (202), LVI (186) ^b	Negative
17	Shayan et al. ⁶⁰	2012	22	D2-40	LVD	Positive
18	Xu et al. ⁶¹	2012	251	D2-40	LVI	Positive

Table 2 Summary of Published Studies on the Prognostic Value of Lymph Vessel Density or Invasion in Patients With Melanoma.

Abbreviations: LVD, lymph vessels density; LVI, lymph vessel invasion; and LYVE, lymph vessel endothelial receptor.

^a Negative, no statistically significant association; Positive, statistically significant association.

^b Number of patients included in each parameter.

we consider to be very important both in clinical practice and for future research. In an animal model of skin cancer, those investigators demonstrated that the process of lymphangiogenesis was activated in the sentinel lymph node even before metastasis occurred. In other words, the findings reported by Detmar et al. suggest that the tumor cells are able to "prepare" the site to which they are going to metastasize. Those results are intriguing and change our long-standing static image of cancer, as they hint at the ability of malignant tumors to induce a number of effects at a distance from the primary tumor, before any spread of malignant cells through the body occurs.

Another surprising finding by the same group was that lymphangiogenesis in the sentinel lymph node was associated with a higher frequency of metastases in distant lymph nodes, as well as a higher incidence of blood-borne metastases.⁶⁹ This again is a finding of great importance, as it shows that hematogenous and lymphatic spread are not 2 independent processes, but rather that they are very closely related. The mechanism thought to be responsible for this phenomenon is shown diagrammatically in Figure 3.

The interpretive hypothesis would allow us to argue that tumor cells apparently release VEGF-A³³ and VEGF-C,⁶⁹ which are transported to the sentinel lymph node where they induce lymphangiogenesis, creating a premetastatic niche for the tumor cells. When the tumor cells arrive at the first lymph node, the concentrations of VEGF-A and VEGF-C increase and, once again, these factors are transported through the lymph vessels to distant nodes, leading to an expansion of their lymph vessel network; these findings have also been demonstrated in melanoma.⁷⁰ It must be remembered that VEGF-A is a potent angiogenesis-inducing factor, which may explain the increase in the incidence of distant metastases observed in tumors with activation of lymphangiogenesis in the sentinel lymph node.

Methods for the Quantification of Lymph Vessels in Solid Tumors

Lymphangiogenesis quantification was held back for years by a lack of specific markers for the lymphatic endothelium. Fortunately, in the last decade a number of markers that selectively bind lymphatic endothelial cells have been identified and made available on the market, enabling lymph vessels to be differentiated from blood vessels in samples of tumor tissue.

Quantification of the process of lymphangiogenesis, as occurs with angiogenesis, is complex because vessel formation is a dynamic process. By analogy with angiogenesis, the majority of studies that have evaluated the prognostic value of lymphangiogenesis in patients with different types of cancer have focused on the final result of lymphangiogenesis, the LVD. A number of methods have been developed for the quantification of tumor vessels; these methods were initially described for the quantification of blood vessels, but could subsequently also be applied to lymphangiogenesis. Below we describe the most important methods.

The Weidner Technique

The Weidner technique consists of quantifying the lymph vessels at ''hot spots'', defined as areas of increased vessel density.⁷¹ It is thought that the formation of these hot spots is due to local changes in oxygen levels (hypoxia) that induce the focal release of prolymphangiogenic factors.⁶² Hot spots

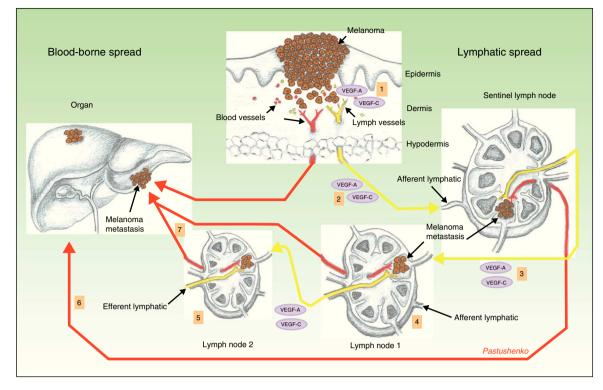

Figure 3 Role of lymphangiogenesis in the distant spread of neoplastic cells. Diagram of the role of lymphangiogenesis in the development of lymphatic and blood-borne metastases. Tumor cells release vascular endothelial growth factor (VEGF)-A and VEGF-C, inducing lymph vessels proliferation in the peritumoral connective tissue (1). Simultaneously, VEGF-A and -C are transported to the sentinel lymph node (2), where they induce blood and lymph vessel proliferation (premetastatic niche). When the tumor cells reach the first node, the levels of VEGF-A and -C increase, and these factors are then transported to distant nodes (3), facilitating the appearance of metastases in those nodes (4 and 5), as well as distant blood-borne metastases via the thoracic duct or systemic blood vessels (6 and 7).

are considered to be areas of biological importance, as they arise from tumor cells with a high angiogenic potential, and these cells have a greater ability to enter the blood or lymphatic circulation and thus to produce metastases via these routes.⁷²

Based on Weidner's description (1991), histological preparations of the tumors are first examined at low power (\times 10) to identify hot spots. Magnification is then increased (\times 40) in order to quantify the number of microvessels in those hot spots, considering any clearly separated antibody-stained cell or group of cells as a microvessel. Identification of a vascular lumen is not required to establish the presence of a microvessel. In several studies, a significant association has been found between the number of lymph vessels in the primary melanoma and a poor prognosis.¹⁹

The Chalkley Method

The Chalkley method is based on the use of a Chalkley eyepiece graticule with 25 randomly distributed points.⁷³ After selecting the hot spots (in a similar way to the Weidner method), the graticule is introduced into the microscope eyepiece and is rotated until the largest possible number of points are positioned over the antibody-stained cells or over the lumens of the vessels whose walls are clearly stained with the endothelial marker (Fig. 4A). Instead of quantifying the number of vessels, as Weidner did, this method counts the number of points of the graticule overlying the vascular structures described. The score obtained is an indicator of the relative area occupied by lymph vessels.⁶² This method is considered more objective and reproducible, as it avoids one of the most subjective steps in the vessel count, which is how to decide if 2 adjacent structures should be counted as 2 independent microvessels or if they are part of the same vascular structure.⁷²

Computerized Counting Systems

Automated analysis using computer systems obviously offers a more objective and reproducible evaluation of the tumor vascular network. In addition, the majority of programs designed for this purpose provide important additional information, such as the area and the circumference of the vessel lumens. However, the more widespread use of these systems is hindered by the need for costly specialized equipment. A further limitation of the technique is the observation that some antibodies nonspecifically stain other structures, easily distinguished from vessels by an experienced pathologist but which can confound automated systems that detect the luminic signals, without taking into account structure and morphology.⁶²

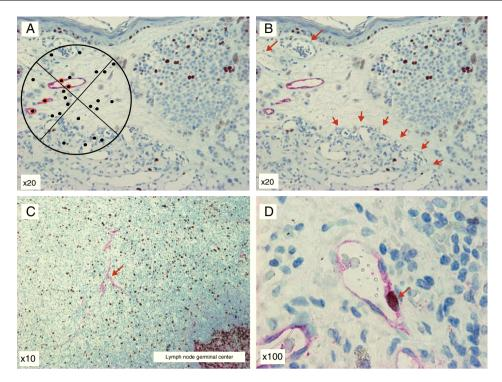

Figure 4 D2-40/Ki-67 double stain of melanoma preparations and of a lymph node metastasis. A, Chalkley graticule. The points marked with red circles are considered positive. B, D2-40-positive lymph vessels in the primary tumor and numerous D2-40-negative blood vessels occurring in a hot spot in the lower part of the image (arrows). C, Melanoma sentinel lymph node metastasis with D2-40-positive lymph vessels (arrow). D, Melanoma sentinel lymph node metastasis at higher magnification. Proliferating lymph vessels can be seen. The walls of the vessels are clearly positive for D2-40 (cytoplasmic pattern, fast red chromogen, Dako) and the nucleus is positive for Ki-67 (nuclear pattern, DAB chromogen, Dako [arrow]).

Calculation of the Fraction of Lymphatic Endothelial Cells in Proliferation

Calculation of the fraction of lymphatic endothelial cells in proliferation is performed by double stain of the tumor tissue with antibodies against lymphatic endothelium (antipodoplanin and anti-LYVE-1) and a marker of cells in proliferation (Ki-67 or anti-PCNA). Lymph vessels with proliferating nuclei have been found in melanoma,^{27,49} which would suggest that active tumor lymphangiogenesis occurs in this type of tumor. Some images of the D2-40/Ki-67 double stain are shown in Figure 4B and 4C.

Future Prospects

There is ever stronger and more specific scientific evidence of the importance of lymphangiogenesis in the progression and spread of malignant tumors in general, and of cutaneous melanoma in particular. The main reason why it has not been possible to include parameters related to tumor lymphangiogenesis in the routine analysis of melanoma preparations has probably been the lack of consensus in the methodology employed in the studies published to date, and it is therefore very important for future research to follow the recommendations of international experts.⁶²

A hypothetical issue of great relevance for future research in this area is whether serum markers can be used to measure lymphangiogenesis in patients with this neoplastic disease. For example, the serum levels of VEGF-C could be monitored. A recently published study appears to suggest that this is possible as lower levels of VEGF-C were found in the serum of patients with satellitosis or subcutaneous metastases close to the primary melanoma lesion than in patients with distant metastases.⁶⁸ This hypothetical research option is difficult to evaluate, as the circulating levels of VEGF-C differ widely between individuals,⁷⁴ and thus there are still no conclusive data that enable VEGF-C or other serum prolymphangiogenic factors to be used as prognostic indicators with any degree of reliability in patients with melanoma.

These hypotheses for future research almost inevitably lead to the question of whether inhibition of VEGF-C, VEGF-D or their receptor VEGFR-3 could achieve a therapeutic effect in patients with melanoma. Experimental studies in different types of tumor (gastric carcinoma, breast carcinoma) appear to suggest that neutralizing antibodies against VEGF-D⁷⁵ and VEGFR-3⁷⁶⁻⁷⁸ are able to inhibit tumor lymphangiogenesis and metastasis in animal models. The process of tumor lymphangiogenesis thus warrants consideration both as a prognostic marker and as a possible future therapeutic target.

Finally, the importance of tumor lymphangiogenesis in the sentinel lymph node, even prior to the appearance of metastases, would suggest that its evaluation using imaging techniques in patients who have undergone excision of a melanoma could be of value for the early diagnosis of metastases or even for their prevention.⁷⁹

In this paper, based on a review of data in the literature and on personal experience of the use of certain parameters, we have described a series of hypotheses and reasonable doubts concerning the current state of understanding of tumor lymphangiogenesis as it relates to melanoma. We hope that, in the short to medium term, this will enable us to achieve results of wide interest in the field of dermatology.

Conflicts of Interest

The authors declare that they have no conflicts of interest.

Acknowledgments

The authors of this review would like to thank K. Kokoriev and Y. Pastushenko for their invaluable help in the preparation of the diagrams.

References

- Forsea AM, del Marmol V, de Vries E, Bailey EE, Geller AC. Melanoma incidence and mortality in Europe: New estimates, persistent disparities. Br J Dermatol. 2012;167:1124-30.
- MacKie RM, Hauschild A, Eggermont AM. Epidemiology of invasive cutaneous melanoma. Ann Oncol. 2009;20 Suppl 6:vi1-7.
- Bhatia S, Thompson JA. Systemic therapy for metastatic melanoma in 2012: Dawn of a new era. J Natl Compr Canc Netw. 2012;10:403-12.
- Wolchok JF, Kluger H, Callahan MK, Postow MA, Rizvi NA, Lesokhin AM, et al. Nivolumab plus ipilimumab in advanced melanoma. N Engl J Med. 2013;369:122–33.
- Hamid O, Robert C, Daud A, Hodi FS, Hwu WJ, Kefford R, et al. Safety and tumor responses with lambrolizumab (anti-PD-1) in melanoma. N Engl J Med. 2013;369:134–44.
- Young K, Minchom A, Larkin J. BRIM-1, -2 and -3 trials: Improved survival with vemurafenib in metastatic melanoma patients with BRAF (V600E) mutation. Future Oncol. 2012;8:499-507.
- Mangas C, Paradelo C, Puig S, Gallardo F, Marcoval J, Azon A, et al. Initial evaluation, diagnosis, staging, treatment, and follow-up of patients with primary cutaneous malignant melanoma. Consensus statement of the Network of Catalan and Balearic Melanoma Centers. Actas Dermosifiliogr. 2010;101:129–42.
- Balch CM, Gershenwald JE, Soong SJ, Thompson JF, Atkins MB, Byrd DR, et al. Final version of 2009 AJCC melanoma staging and classification. J Clin Oncol. 2009;27:6199–206.
- Coit DG, Andtbacka R, Anker CJ, Bichakjian CK, Carson WE 3rd, Daud A, et al. Melanoma, version 2.2013: Featured updates to the NCCN guidelines. J Natl Compr Cancer Netw. 2013;11:395–407.
- Dummer R, Hauschild A, Guggenheim M, Keilholz U, Pentheroudakis G, ESMO Guidelines Working Group. Cutaneous melanoma: ESMO clinical practice guidelines for diagnosis, treatment and follow-up. Ann Oncol. 2012;23 Suppl 7:vii86–91.
- Australian cancer network melanoma guidelines revision working party. Clinical practice guidelines for the management of melanoma in Australia and New Zealand. Wellington: Cancer Council Australia and Australian Cancer Network, Sydney and New Zealand Guidelines Group; 2008.
- Fong ZV, Tanabe KK. Comparison of melanoma guidelines in the United States, Canada, Europe, Australia and New Zealand. A critical appraisal and comprehensive review. Br J Dermatol. 2014;170:20–30.

- Emmett MS, Symonds KE, Rigby H, Cook MG, Price R, Metcalfe C, et al. Prediction of melanoma metastasis by shields index based on lymphatic vessel density. BMC Cancer. 2010;210: 208.
- Criscione VD, Weinstock MA. Melanoma thickness trends in the United States, 1988-2006. J Invest Dermatol. 2010;130:793–7.
- Uzzan B, Nicolas P, Cucherat M, Perret GY. Microvessel density as a prognostic factor in women with breast cancer: A systematic review of the literature and meta-analysis. Cancer Res. 2004;64:2941–55.
- Trivella M, Pezzella F, Pastorino U, Harris AL, Altman DG. Microvessel density as a prognostic factor in non-small-cell lung carcinoma: A meta-analysis of individual patient data. Lancet Oncol. 2007;8:488–99.
- 17. Meert AP, Peasmans M, Martin B, Delmotte P, Berghmans T, Verdebout JM, et al. The role of microvessel density on the survival of patients with lung cancer: A systematic review of the literature with meta-analysis. Br J Cancer. 2002;87:694–701.
- Des Guetz G, Uzzan B, Nicolas P, Cucherat M, Morere JF, Benamouzig R, et al. Microvessel density and VEGF expression are prognostic factors in colorectal cancer. Meta-analysis of the literature. Br J Cancer. 2006;94:1823–32.
- Straume O, Salvesen HB, Akslen LA. Angiogenesis is prognostically important in vertical growth phase melanomas. Int J Oncol. 1999;15:595–9.
- Valencak J, Heere-Ress E, Kopp T, Schoppmann SF, Kittler H, Pehamberger H. Selective immunohistochemical staining shows significant prognostic influence of lymphatic and blood vessels in patients with malignant melanoma. Eur J Cancer. 2004;40:358-64.
- Dadras SS, Lange-Asschenfeldt B, Velasco P, Nguyen L, Vora A, Muzikansky A, et al. Tumor lymphangiogenesis predicts melanoma metastasis to sentinel lymph nodes. Mod Pathol. 2005;18:1232–42.
- 22. Demirkessen C, BüyükpinarbasiliN, Ramazanoglu R, Oguz O, Mandel NM, Kaner G. The correlation of angiogenesis with metastasis in primary cutaneous melanoma: A comparative analysis of microvessel density, expression of vascular endothelial growth factor and basic fibroblastic growth factor. Pathology. 2006;38:132–7.
- Carnochan P, Briggs JC, Westbury G, Davies AJ. The vascularity of cutaneous melanoma: A quantitative histological study of lesions 0.85-1.25 mm in thickness. Br J Cancer. 1991;64:102–7.
- Barnhill RL, Busam KJ, Berwick M, Blessing K, Cochran AJ, Elder DE, et al. Tumor vascularity is not a prognostic factor for cutaneous melanoma. Lancet. 1994;344:1237–8.
- Graham CH, Rivers J, Kerbel RS, Stankiewicz KS, White WL. Extent of vascularization as a prognostic indicator in thin (<0.76 mm) malignant melanomas. Am J Pathol. 1994;145:510-4.
- 26. Busam KJ, Berwick M, Blessing K, Fandrey K, Kang S, Karaoli T, et al. Tumor vascularity is not a prognostic factor for malignant melanoma of the skin. Am J Pathol. 1995;147:1049–56.
- Dadras SS, Paul T, Bertoncini J, Brown LF, Muzikansky A, Jackson DG, et al. Tumor lymphangiogenesis: A novel prognostic indicator for cutaneous melanoma metastasis and survival. Am J Pathol. 2003;162:1951–60.
- Pastushenko I, Vermeulen PB, Carapeto FJ, Van den Eynden GG, Rutten A, Ara M, et al. Blood microvessel density, lymphatic microvessel density and lymphatic invasion in predicting melanoma metastases: Systematic review and meta-analysis. Br J Dermatol. 2014;170:66-77.
- 29. Orlandini M, Marcocini L, Ferruzzi R, Oliviero S. Identification of a c-fos-induced gene that is related to the platelet-derived growth factor/vascular endothelial growth factor family. Proc Natl Acad Sci USA. 1996;93:11675–80.
- Joukov V, Pajusola K, Kaipainen A, Chilov D, Lathtinen I, Kukk E, et al. A novel vascular endothelial growth factor. VEGF-C,

is a ligand for the Flt4 (VEGFR-3) and KDR (VEGFR-2) receptor tyrosine kinases. EMBO J. 1996;15:1751.

- Yamada Y, Nezu J, Shimane M, Hirata Y. Molecular cloning of a novel vascular endotelial growth factor, VEGF-D. Genomics. 1997;42:483–8.
- Achen MG, Jeltsch M, Kukk E, Minen T, Vitali A, Wilks AF, et al. Vascular endothelial growth factor D (VEGF-D) is a ligand for the tyrosine kinases VEGF receptor 2 (Flk1) and VEGF receptor 3 (Ftl4). Proc Natl Acad Sci USA. 1998;95:548–53.
- Hirakawa S, Kodama S, Kunstfeld R, Kajiya K, Brown LF, Detmar M. VEGF-A induces tumor and sentinel lymph node lymphangiogenesis and promotes lymphatic metastasis. J Exp Med. 2005;201:1089–99.
- Karkkainen MJ, Saaristo A, Jussila L, Karila KA, Lawrence EC, Pajusola K, et al. A model of gene therapy of human hereditary lymphedema. Proc Natl Acad Sci USA. 2001;98:12677–82.
- Kajiya K, Hirakawa S, Ma B, Drinnenberg I, Detmar M. Hepatocyte growth factor promotes lymphatic vessel formation and function. EMBO J. 2005;24:1885–95.
- 36. Shin JW, Min M, Larrieu-Lahargue F, Canron X, Kunstfeld R, Nguyen L, et al. Prox1 promotes lineage-specific expression of fibroblast growth factor (FGF) receptor-3 in lymphatic endothelium: A role for FGF signaling in lymphangiogenesis. Mol Biol Cell. 2006;17:576–84.
- Cao R, Bjorndahl MA, Religa P, Clasper S, Garvin S, Galter D, et al. PDGF-BB induces intratumoral lymphangiogenesis and promotes lymphatic metastasis. Cancer Cell. 2004;6: 333–45.
- Bjorndahl M, Cao R, Nissen LJ, Clasper S, Johnson LA, Xue Y, et al. Insulin-like growth factors 1 and 2 induce lymphangiogenesis in vivo. Proc Natl Acad Sci USA. 2005;102:15593–8.
- Bracher A, Cardona AS, Tauber S, Fink AM, Steiner A, Pehamberger H, et al. Epidermal growth factor facilitates melanoma lymph node metastasis by influencing tumor lymphangiogenesis. J Invest Dermatol. 2013;133:230–8.
- 40. Alitalo K, Tammela T, Petrova TV. Lymphangiogenesis development and human disease. Nature. 2005;438:946-53.
- Banerji S, Ni J, Wang SX, Clasper S, Su J, Tammi R, et al. LYVE-1, a new homologue of the CD44 glycoprotein, is a lymph-specific receptor for hyaluronan. J Cell Biol. 1999;144:789–801.
- 42. Schacht V, Dadras SS, Johnson LA, Jackson DG, Hong YK, Detmar M. Up-regulation of the lymphatic marker podoplanin, a mucin-type transmembrane glycoprotein, in human squamous cell carcinomas and germ cell tumors. Am J Pathol. 2005;166:913-21.
- 43. Kahn HJ, Bailey D, Marks A. Monoclonal antibody D2-40, a new marker of lymphatic endothelium, reacts with Kaposi's sarcoma and a subset of angiosarcomas. Mod Pathol. 2002;15:434–40.
- 44. Essner R, Scheri R, Kavanagh M, Torisu-Itakura H, Wanek LA, Morton DL. Surgical management of the groin lymph nodes in melanoma in the era of sentinel lymph node dissection. Arch Surg. 2006;141:877–82.
- 45. Balch CM, Buzaid AC, Soong SJ, Atkins MB, Cascinelli N, Coit DG, et al. Final version of the American Joint Committee on Cancer staging system for cutaneous melanoma. J Clin Oncol. 2001;19:3635–48.
- Cuchet E, Pinel N, Corcella D, Vuillez JP, Lebeau J, Moutet F, et al. Sentinel lymph node biopsy in cutaneous melanoma: Outcome after 5-years follow-up. Eur J Dermatol. 2007;15:387–91.
- 47. De Waal RM, van Altena MC, Erhard H, Weidle UH, Nooijen PT, Ruiter DJ. Lack of lymphangiogenesis in human primary cutaneous melanoma. Consequences for the mechanism of lymphatic dissemination. Am J Pathol. 1997;150:1951–7.
- Padera TP, Kadambi A, di Tomaso E, Carreira CM, Brown EB, Boucher Y, et al. Lymphatic metastasis in absence of functional intratumor lymphatics. Science. 2002;296:1883–6.
- 49. Straume O, Jackson DG, Akslen LA. Independent prognostic impact of lymphatic vessel density and presence of low-grade

lymphangiogenesis in cutaneous melanoma. Clin Cancer Res. 2003;9:250-6.

- Shields JD, Borsetti M, Rigby H, Harper SJ, Mortimer PS, Levick JR, et al. Lymphatic density and metastatic spread in human malignant melanoma. Br J Cancer. 2004;90:693–700.
- Sahni D, Robson A, Orchard G, Szydio R, Evans AV, Russell-Jones R. The use of LYVE-1 antibody for detecting lymphatic involvement in patients with malignant melanoma of known sentinel node status. J Clin Pathol. 2005;58:715–21.
- Massi D, Puig S, Franchi A, Malvehy J, Vidal-Sicart S, González-Cao M, et al. Tumor lymphangiogenesis is a posible predictor of sentinel lymph node status in cutaneous melanoma: A casecontrol study. J Clin Pathol. 2006;59:166–73.
- Niakosari F, Kahn HJ, McCready D, Ghazarian D, Rotstein LE, Marks A, et al. Lymphatic invasion identified by monoclonal antibody D2-40, younger age, and ulceration: Predictors of sentinel lymph node involvement in primary cutaneous melanoma. Arch Dermatol. 2008;144:462–7.
- 54. Xu X, Gimotty PA, Guerry D, Karakousis G, Van Belle P, Liang H, et al. Lymphatic invasion revealed by multispectral imaging is common in primary melanomas and associates with prognosis. Hum Pathol. 2008;39:901–9.
- 55. Petitt M, Allison A, Shimoni T, Uchida T, Raimer S, Kelly B. Lymphatic invasion detected by D2-40/S-100 dual immunohistochemistry does not predict sentinel lymph node status in melanoma. J Am Acad Dermatol. 2009;61:819–28.
- Doeden K, Ma Z, Narasimhan B, Sweetter SM, Detmar M, Dadras SS. Lymphatic invasion in cutaneous melanoma is associated with sentinel lymph node metastasis. J Cutan Pathol. 2009;36:772–80.
- Petersson F, Diwan AH, Ivan D, Gershenwald JE, Johnson MM, Harrell R, et al. Immunohistochemical detection of lymphovascular invasion with D2-40 in melanoma correlates with sentinel lymph node status, metastasis and survival. J Cutan Pathol. 2009;36:1157–63.
- 58. Fohn LE, Rodriguez A, Kelley MC, Ye F, Shyr Y, Strickin G, et al. D2-40 lymphatic marker for detecting lymphatic invasion in thin to intermediate thickness melanomas: Association with sentinel lymph node status and prognostic value- a retrospective case study. J Am Acad Dermatol. 2011;64:336–45.
- 59. Storr SJ, Safuan S, Mitra A, Elliott F, Walker C, Vasko MJ, et al. Objective assessment of blood and lymphatic vessel invasion and association with macrophage filtration in cutaneous melanoma. Mod Pathol. 2012;25:493–504.
- Shayan R, Karnezis T, Murali R, Wilmott JS, Ashton MW, Taylor GI, et al. Lymphatic vessel density in primary melanomas predicts sentinel lymph node status and risk of metastasis. Histopathology. 2012;61:702–10.
- Xu X, Chen L, Guerry D, Dawson PR, Hwang WT, VanBelle P, et al. Lymphatic invasion is independently prognostic of metastasis in primary cutaneous melanoma. Clin Cancer Res. 2012;18:229–37.
- 62. Van der Auwera I, Cao Y, Tille JC, Pepper MS, Jackson DG, Fox SB, et al. First international consensus on the methodology of lymphangiogenesis quantification in solid human tumors. Br J Cancer. 2006;95:1611–25.
- Tobler NE, Detmar M. Tumor and lymph node lymphangiogenesis-impact on cancer metastasis. J Leukoc Biol. 2006;80:691–6.
- Skobe M, Hawighorts T, Jackson DG, Prevo R, Janes L, Velasco P, et al. Induction of tumour lymphangiogenesis by VEGF-C promotes breast cancer metastasis. Nat Med. 2001;7:192–8.
- 65. Von Marshall Z, Scholz A, Stacker SA, Achen MG, Jackson DG, Alves S, et al. Vascular endothelial growth factor-D induces lymphangiogenesis and lymphatic metastasis in models of ductal pancreatic cancer. Int J Oncol. 2005;27:669–79.
- 66. Skobe M, Hamberg LM, Hawighorst T, Schirner M, Wolf GL, Alitalo K, et al. Concurrent induction of lymphangiogenesis,

angiogenesis and macrophage recruitment by vascular endothelial growth factor-C in melanoma. Am J Pathol. 2001;159:893-903.

- 67. Schietroma C, Cianfarani F, Lacal PM, Odorisio T, Orecchia A, Kanitakis J, et al. Vascular endothelial growth factor-C expression correlates with lymph node localization of human melanoma metastases. Cancer. 2003;98:789–97.
- Vihinnen PP, Hilli J, Vuoristo MS, Syrjänen KJ, Kähäri VM, Pyrhönen SO. Serum VEGF-C is associated with metastatic site in patients with malignant melanoma. Acta Oncol. 2007;46:678–84.
- Hirakawa S, Brown LF, Kodama S, Paavonen K, Alitalo K, Detmar M. VEGF-C-induced lymphangiogenesis in sentinel lymph nodes promotes tumor metastasis to distant sites. Blood. 2007;109:101–17.
- Harrell MI, Iritani BM, Ruddell A. Tumour-induced sentinel lymph node lymphangiogenesis and increased lymph flow precede melanoma metastasis. Am J Pathol. 2007;170:774–86.
- Weidner N, Semple JP, Welch WR, Folkman J. Tumor angiogenesis and metastasis-correlation in invasive breast carcinoma. N Engl J Med. 1991;324:1–8.
- 72. Vermeulen PB, Gasparini G, Fox SB, Colpaert C, Marson LP, Gion M, et al. Second international consensus on the methodology and criteria of evaluation of angiogenesis quantification in solid human tumours. Eur J Cancer. 2002;38:1564–79.

- Fox SB, Leek RD, Weekes MP, Whitehouse RM, Gatter KC, Harris AL. Quantitation and prognostic value of breast cancer angiogenesis: comparison of microvessel density. Chalkley count and computer image analysis. J Pathol. 1995;177:275–83.
- 74. Tamura M, Ohta Y. Serum vascular endothelial growth factor-C level in patients with primary nonsmall cell lung carcinoma: A possible diagnostic tool for lymph node metastasis. Cancer. 2003;98:1217–22.
- 75. Stacker SA, Caesar C, Baldwin ME, Thornton GE, Williams RA, Prevo R, et al. VEGF-D promotes the metastatic spread of tumor cells via the lymphatics. Nat Med. 2001;7:186–91.
- 76. Shimizu K, Kubo H, Yamaguchi K, Kawashima K, Ueda Y, Matsuo K, et al. Suppression of VEGFR-3 signaling inhibits lymph node metastasis in gastric cancer. Cancer Sci. 2004;95:328–33.
- 77. Roberts N, Kloos B, Cassella M, Podgrabinska S, Persaud K, Wu Y, et al. Inhibition of VEGFR-3 activation with the antagonistic antibody more potently suppresses lymph node and distant metastases than inactivation of VEGFR-2. Cancer Res. 2006;66:2650–7.
- 78. Karpanen T, Egeblad M, Karkkainen MJ, Kubo H, Yl Herttuala S, Jäättelä M, et al. Vascular endothelial growth factor C promotes tumor lymphangiogenesis and intralymphatic tumor growth. Cancer Res. 2001;61:1786–90.
- 79. Rinderknecht M, Detmar M. Tumor lymphangiogenesis and melanoma metastasis. J Cell Physiol. 2008;216:347–54.