CASE AND RESEARCH LETTERS 557

- 3. Thatayatikom A, White AJ. Rituximab: A promising therapy in systemic lupus erythematosus. Autoimmun Rev. 2006;5:18–24.
- Boye J, Elter T, Engert A. An overview of the current clinical use of the anti-CD20 monoclonal antibody rituximab. Ann Oncol. 2003;14:520-35.
- 5. Cohen SB. Targeting the B cell in rheumatoid arthritis. Best Pract Res Clin Rheumatol. 2010;24:553–63.
- Fatourechi MM, el-Azhary RA, Gibson LE. Safety and efficacy of rituximab in systemic lupus erythematosus: results from 136 patients from the French AutoImmunity and Rituximab registry. Int J Dermatol. 2006:45:1143–55.
- 7. Terrier B, Amoura Z, Ravaud P, Hachulla E, Jouenne R, Combe B, et al. Safety and Efficacy of Rituximab in Systemic Lupus Erythematosus. Arthritis Rheum. 2010;62:2458–66.
- Risselada AP, Kallenberg CGM. Therapy-resistent lupus skin disease successfully treated with rituximab. Rheumatology (Oxford). 2006;45:915-6.
- 9. Uthman I, Taher A, Abbas O, Menassa J, Ghosn S. Successful treatment of refractory skin manifestation of systemic lupus

- erythematosus with rituximab: Report of a case. Dermatology. 2008:216:257–9.
- Kieu V, O'Brien T, Yap LM, Baker C, Foley P, Mason G, et al. Refractory subacute cutaneous lupus erythematosus successfully treated with rituximab. Australas J Dermatol. 2009;50:202-6.

D.E. Cieza-Díaz,* J.A. Avilés-Izquierdo, C. Ceballos-Rodríguez, R. Suárez-Fernández

Servicio de Dermatología, Hospital General Universitario Gregorio Marañón, Madrid, Spain

* Corresponding author.

E-mail address: deysycieza@gmail.com (D.E. Cieza-Díaz).

Angiosarcoma of the Skin After Breast Cancer Radiotherapy*

Angiosarcoma cutáneo tras radioterapia por cáncer de mama

To the Editor:

In recent years, there has been a trend towards conservative management of breast cancer, which involves the use of adjuvant radiotherapy. This approach carries a risk of radiation-induced secondary malignancy.

We present the case of a 70-year-old woman who underwent quadrantectomy combined with adjuvant radiotherapy to treat invasive ductal carcinoma in her right breast in 2007. She was referred to our center 3 years later with a 1-month history of skin lesions. Examination revealed several red-violaceous nodules and papules, with multifocal involvement of the treated breast (Fig. 1).

Histopathology of 1 of the nodules revealed a poorly defined dermal tumor infiltrating the subcutaneous layer, which was formed by a proliferation of vascular structures alternating with undifferentiated solid areas (Fig. 2). The vascular structures were covered by endothelial cells with atypia, whereas the solid areas contained highly proliferative pleomorphic epithelioid cells (6 mitoses per 10 high-power fields) and interstitial hemorrhaging. The tumor cells proved to be immunoreactive to vascular markers (CD31 and CD34) and negative to epithelial markers (epithelial membrane antigen and pancytokeratin). Immunostaining for herpes simplex virus type 8 was negative.

These findings confirmed the diagnosis of angiosarcoma, and the patient underwent simple mastectomy. Pathological examination of the surgical specimen showed the presence of several dermal nodules (the largest measuring 4×3 cm) and foci in the breast parenchyma (2-5 mm). Histopathology confirmed the diagnosis of high-grade angiosarcoma, with disease-free margins. The results of the staging study (computed tomography of the thorax, abdomen, and pelvis and positron emission tomography) were negative. After a 9-month follow-up period, the patient remains disease-free.

Angiosarcoma is a very uncommon endothelial cell tumor.¹ It accounts for less than 1% of cases of sarcoma and most frequently affects the skin.^{2,3} Cutaneous angiosarcoma can be divided into 3 main types: the classic or idiopathic type, the chronic lymphedema–associated type, and the radiation-induced type. Classic idiopathic angiosarcoma affects the skin of the head and neck in elderly patients^{3,4} and is the most frequent variety (50%-60%).⁵ Chronic lymphedema–associated angiosarcoma

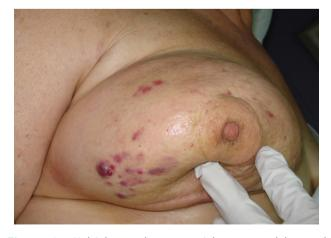

Figure 1 Multiple erythematous-violaceous nodules and papules on the irradiated breast.

^{*} Please cite this article as: M. Armengot-Carbó, M.J. Roca-Estellés, E. Quecedo-Estébanez, E. Gimeno-Carpio. Angiosarcoma cutáneo tras radioterapia por cáncer de mama. Actas Dermosifiliogr. 2012;103:557-9.

558 CASE AND RESEARCH LETTERS

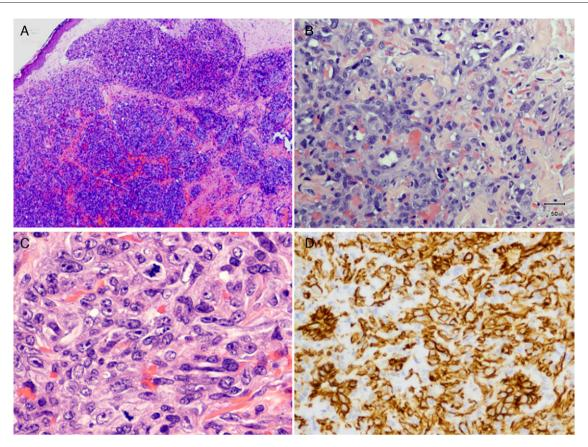

Figure 2 A, Cell proliferation affecting the entire dermis, in which interstitial hemorrhage and vascular lumens are visible (hematoxylin-eosin [H&E], original magnification $\times 40$). B, Vascular channels lined by endothelial cells with atypia infiltrating the collagen bundles (H&E, original magnification $\times 200$). C, Pleomorphic epithelioid cells, between which several atypical mitoses are visible (H&E, original magnification $\times 400$). D, Immunohistochemical staining with anti-CD31 antibody was positive for proliferating cells (H&E, original magnification $\times 200$).

appears after a period ranging from 4 to 27 years⁴ and almost always (>90% of cases) develops in a limb with chronic lymphedema following radical mastectomy with axillary lymph node dissection (Stewart-Treves syndrome). Radiation-induced angiosarcoma appears in an irradiated field after a latency period.² In previous decades, this variety mostly affected the abdomen after radiotherapy for abdominopelvic tumors.^{2,3} Today, however, angiosarcoma is detected mainly on the skin of the breast in women aged more than 60 years who have undergone adjuvant radiotherapy after conservative surgery for breast cancer. The latency period is 3 to 5 years in most cases.² In any case, angiosarcoma remains a very uncommon complication (0.05%-0.16% of patients^{2,3,6}).

Clinically, angiosarcoma is characterized by the onset of erythematous-violaceous nodules or plaques that are typically multifocal. Histopathology findings correspond to those reported in our case. Growth is explosive in high-grade tumors and more insidious in low-grade tumors. 1,2 Its appearance may be similar to that of cutaneous metastases and of erysipelatoid carcinoma (cutaneous metastasis whose symptoms are similar to those of erysipelas). The differential diagnosis should include atypical vascular lesions (AVLs), which are cutaneous vascular proliferations that appear after radiotherapy for breast cancer with a latency period of 3 to 6 years. Unlike angiosarcoma, AVLs are

not characterized by multiple layers of endothelial cells, prominent nucleoli, mitosis, atypia, destruction of skin appendages, areas of solid growth, invasion of the subcutis, or hemorrhage. Furthermore, AVLs are circumscribed lesions with frequent chronic inflammation and stromal projections in the lumen, which are not found in angiosarcoma.^{1,7} Radiation-induced angiosarcoma was recently shown to involve an amplification of the v-myc myelocytomatosis viral oncogene homolog (avian) gene (MYC), which is not found in AVLs. The presence of this gene could be used to confirm a diagnosis in complex cases or when the available tissue is limited.⁸ It is therefore important to remember that sufficient sample material must be obtained, since punch biopsy findings can lead to an erroneous diagnosis.¹

Treatment involves aggressive surgical excision.³ Hyperfractionated accelerated adjuvant radiotherapy has been reported to achieve better control of the disease.⁹ Prognosis is poor, with high recurrence rates and a strong tendency to metastasize.² Overall survival at 5 years is 12% to 20%, and mean survival is 18 to 28 months.⁵ Some data suggest that radiation-induced angiosarcoma could have a poorer prognosis than sporadic angiosarcoma.¹⁰

In conclusion, we present a case of multifocal angiosarcoma of the skin of the breast. This condition is a very uncommon yet very aggressive complication of radiotherapy CASE AND RESEARCH LETTERS 559

that should be suspected in patients with erythematousviolaceous nodules on a previously irradiated breast. Given the recent trend towards conservative management of breast cancer, we should be on the alert for possible increases in the incidence of this tumor.

References

- Peramiquel L, Barnadas MA, Sancho J, Curell R, Alonso MC, Fuentes MJ, et al. Angiosarcoma en mama irradiada: descripción de un caso. Actas Dermosifiliogr. 2005;96:602-6.
- 2. Weiss SW, Goldblum JR, editors. Tumores de partes blandas. $5^{\underline{a}}$ ed. Barcelona: Elsevier España SL; 2009.
- 3. Lindford A, Böhling T, Vaalavirta L, Tenhunen M, Jahkola T, Tukiainen E. Surgical management of radiation-associated cutaneous breast angiosarcoma. J Plast Reconstr Aesthet Surg. 2011;64:1036–42.
- North PE, Hull C, Kincannon J. Neoplasias y proliferaciones seudoneoplásicas vasculares. In: Bolognia J, Jorizzo J, Rapini R, editors. Dermatología. Madrid: Elsevier España S.A.; 2004. p. 1817–41.
- Donghi D, Kerl K, Dummer R, Schoenewolf N, Cozzio A. Cutaneous angiosarcoma: own experience over 13 years. Clinical features, disease course and immunohistochemical profile. J Eur Acad Dermatol Venereol. 2010;24:1230–4.
- Fodor J, Orosz Z, Szabó E, Sulyok Z, Polgár C, Zaka Z, et al. Angiosarcoma after conservation treatment for breast carcinoma: our experience and a review of the literature. J Am Acad Dermatol. 2006;54:499–504.

- Mandrell J, Mehta S, McClure S. Atypical vascular lesion of the breast. J Am Acad Dermatol. 2010;63:337–40.
- Guo T, Zhang L, Chang NE, Singer S, Maki RG, Antonescu CR. Consistent MYC and FLT4 gene amplification in radiationinduced angiosarcoma but not in other radiation-associated atypical vascular lesions. Genes Chromosomes Cancer. 2011;50: 25–33
- Palta M, Morris CG, Grobmyer SR, Copeland 3rd EM, Mendenhall NP. Angiosarcoma after breast-conserving therapy: longterm outcomes with hyperfractionated radiotherapy. Cancer. 2010;116:1872-8.
- Gladdy RA, Qin LX, Moraco N, Edgar MA, Antonescu CR, Alektiar KM, et al. Do radiation-associated soft tissue sarcomas have the same prognosis as sporadic soft tissue sarcomas. J Clin Oncol. 2010;28:2064–9.
- M. Armengot-Carbó, a,* M.J. Roca-Estellés, b E. Quecedo-Estébanez, E. Gimeno-Carpio
- ^a Servicio de Dermatología, Hospital Arnau de Vilanova, Valencia, Spain
- ^b Servicio de Anatomía Patológica, Hospital Arnau de Vilanova, Valencia, Spain
- * Corresponding author.

 E-mail address: miquelarmengot@gmail.com
 (M. Armengot-Carbó).

Erythema Ab Igne Caused by Laptop Computer Use[☆]

Eritema *ab igne* provocado por el ordenador portátil

To the Editor:

Erythema ab igne results from the repeated exposure of skin to heat levels below the threshold required to cause a thermal burn. It is characterized by the appearance of a transient reticulated erythematous macule progressing to a persistent hyperpigmented macule with the same pattern. The extent and morphology of the lesions are usually determined by the shape of the heat source; the lesions tend to be asymptomatic or involve a burning sensation. This skin condition was once common in the elderly and was related to the use of braziers and other heating appliances. The pretibial area of the legs and the lower back were the more commonly reported locations. Currently, it is associated with the use of electrical devices that provide heat for therapeutic use (electric blankets, heating pads, heaters, electric seats) and recently has also been associated with the long-term use of laptop computers. 2-8

We describe 2 cases and illustrate their similarities. The characteristics of this disorder, both in its location and the age of the patients, make it easily recognizable and differentiate it from classic cases of erythema *ab igne*. We draw attention to the possible long-term complications caused by the increasingly common practice of positioning laptop computers on the thighs.

The first patient was a 24-year-old male computer science student with a 4-month history of a reticulated

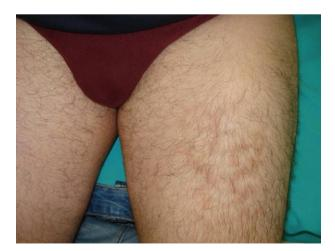

Figure 1 Reticulated hyperpigmented macules with ill-defined borders on the anterior aspect of the left thigh of the first patient.

^{*} Please cite this article as: T. Fernández-Portilla, B. Escutia-Muñoz, M. Navarro-Mira, C. Pujol-Marco. Eritema *ag igne* provocado por el ordenador portátil. Actas Dermosifiliogr. 2012;103:559-60.