References

- 1. Castro LA, Lundell RB, Krause PK, Gibson LE. Clinical experience in pemphigoid gestationis: report of 10 cases. J Am Acad Dermatol. 2006;55:823-8.
- 2. Juárez Fernández R, Medina Montalvo S, Trasobares Marugán L, García Rodríguez M. Herpes gestationis tratado con ciclosporina y corticosteroides. Actas Dermosifiliogr. 2001;92:302–4.
- 3. Jolles S. A review of high-dose intravenous immunoglobulin (hdl-Vlg) in the treatment of the autoimmune blistering disorders. Clin Exp Dermatol. 2001;26:127–31.
- Jolles S, Hughes J, Whittaker S. Dermatological uses of highdose intravenous immunoglobulin. Arch Dermatol. 1998;134: 80-6.
- Doiron P, Pratt M. Antepartum intravenous immunoglobulin therapy in refractory pemphigoid gestationis: case report and literature review. J Cutan Med Surg. 2010;14:189–92.
- Rodrigues Cdos S, Filipe P, Solana Mdel M, Soares de Almeida L, Cirne de Castro J, Gomes MM. Persistent herpes gestationis treated with high-dose intravenous immunoglobulin. Acta Derm Venereol. 2007;87:184–6.

- Kreuter A, Harati A, Breuckmann F, Appelhans C, Altmeyer P. Intravenous immunoglobulin in the treatment of persistent pemphigoid gestationis. J Am Acad Dermatol. 2004;51: 1027–8.
- Hern S, Harman K, Bhogal BS, Black MM. A severe persistent case of pemphigoid gestationis treated with intravenous immunoglobulins and cyclosporin. Clin Exp Dermatol. 1998;23: 185–8.

R. Ruiz-Villaverde,^{a,*} D. Sánchez-Cano,^a C.L. Ramirez-Tortosa^b

^a Unidad de Dermatología, Complejo Hospitalario Ciudad de Jaén, Jaén, Spain

^b UGC Anatomía Patológica, Complejo Hospitalario Ciudad de Jaén, Jaén, Spain

* Corresponding author.

E-mail address: ismenios@hotmail.com (R. Ruiz-Villaverde).

doi:10.1016/j.adengl.2011.11.004

Myeloid Sarcoma in the Area of a Skin Flap $\!\!\!\!^{\bigstar}$

Sarcoma mieloide en un área de plastia

To the Editor:

Leukemia cutis, which is the infiltration of leukocytes into the skin, is rare and accounts for just 3.1% of all types of leukemia. The subtypes that most commonly affect the skin are monocytic acute myeloid leukemia (AML-M5 [French-American-British classification]) and acute myelomonocytic leukemia (AML-M4), with a respective prevalence of 33% and 13% to 18%). Myeloid sarcoma, formerly known as granulocytic sarcoma, is an extramedullary tumor composed of immature myeloid cells.¹ Although the skin is among the organs most frequently affected by myeloid sarcoma, this tumor is still a rare variant of leukemia cutis. We report the case of a patient with myeloid sarcoma in the area of a skin flap.

The patient, an 86-year-old man, had been diagnosed with myelodysplastic syndrome 2 years earlier. He had consulted for 2 basal cell carcinomas, one on the left temple and the other on the right ala nasi. Both tumors were excised. The surgical defect was repaired by direct closure in the first case and with a nasolabial fold flap in the second. A few hours after surgery, the patient presented at the emergency department with diffuse hemorrhage from both surgical wounds and a large hematoma in the area of the skin flap. Laboratory tests showed a leukocyte count of $12200/\mu$ L (upper limit of normal, $10000/\mu$ L; neutrophils, 31.2%; lymphocytes, 21.3%; monocytes, 43.6%); a hemoglobin level of 11.7 g/dL (lower limit of normal, 13 g/dL), a platelet count of $65000/\mu$ L (lower limit

of normal, 150 000/ μ L), and a creatinine level of 1.5 mg/dL (upper limit of normal, 1.3 mg/dL). The other tests (coagulation studies, liver function tests, and lactate dehydrogenase) were normal. One month after surgery, a fast-growing asymptomatic nodule appeared in the area of the skin flap, accompanied by progressive infiltration of the lower part of the flap (which had healed perfectly) and ulceration (Fig. 1). Biopsy of the nodule and the infiltrated scar revealed a diffuse neoplastic proliferation of medium-sized, round/oval mononuclear cells with eosinophilic cytoplasm and basophilic nuclei in the dermis and adipose tissue (Fig. 2). Immunohistochemical staining showed diffuse positivity for myeloperoxidase (MPO), CD68, and CD43, and focal positivity for CD34, leading to a diagnosis of myeloid sarcoma (Fig. 3). During this time, the patient's myelodysplastic syndrome progressed to AML-M4. Palliative treatment was initiated with thioguanine, but the patient died 3 weeks later.

Myeloid sarcoma presents as one or more tumor masses composed of immature myeloid cells. While the tumors can affect any part of the body except the bone marrow, the most common sites of involvement are bone, periosteum, skin, gums, and lymph nodes. Multifocal disease is seen in less than 10% of cases. Myeloid sarcoma can precede, coincide with, or indicate recurrence of AML. It can also indicate blastic transformation of a myelodysplastic syndrome, chronic myeloid leukemia, or other myeloproliferative disorders. It is slightly more common in men than in women (male to female ratio, 1.42:1) and in advanced ages (mean age at diagnosis, 56 years). Myeloid sarcoma of the skin presents as a solitary tumor that grows in a matter of days or weeks and typically affects the face, the scalp, or the trunk. There have also been reports of multiple and even disseminated lesions.¹⁻⁴ The literature contains approximately 20 reports of myeloid sarcoma in leukemia cutis, arising at sites of previous skin lesions or trauma, mainly at central venous catheterization sites (11 cases)⁴ and puncture sites for venous and arterial sampling and bone marrow aspiration (4 cases).⁵ There have also been isolated reports of myeloid sarcoma at sites of extravasation of chemotherapy agents,⁶ traumatic scars and excoriations,⁸ Mantoux test injection

^{*} Please cite this article as: García-Arpa M, et al. Sarcoma mieloide en un área de plastia. Actas Dermosifiliogr.2011;102:737-739.

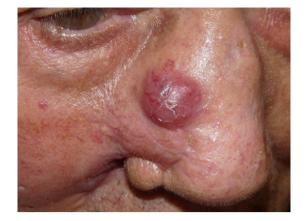

Figure 1 Nodule of firm consistency measuring 1 cm, with multiple telangiectases in the upper part of the skin flap and infiltration in the lower part of the scar.

sites,³ decubitus ulcer, Sister Mary Joseph's nodule, pyoderma gangrenosum,⁹ tetanus booster injection sites,¹⁰ and within a basal cell carcinoma.¹¹ We reexamined the surgical specimens from the basal cell carcinomas removed from the patient's temple and nose but found no evidence of leukemic infiltration. Myeloid sarcoma in a patient with AML is normally a marker of recurrence and rapid disease progression. Of 4 such cases described in the literature, it was aleukemic in just 1 case⁷; in the other 3, its appearance coincided with transformation of a myelodysplastic syndrome into AML. Prognosis is generally very poor. It is noteworthy that while text books state that leukemia cutis can occur at the site of surgical scars, we found no such cases reported in the literature.

Histologic diagnosis of myeloid sarcoma requires a high level of clinical suspicion and diagnosis might be missed if there is no previous history of AML. Histologic findings include dense neoplastic infiltration of the dermis and adipose tissue, typically most intense around vessels and adnexa, without epidermotropism. The papillary dermis is usually spared (Grenz zone). Cytology varies greatly according to the origin of the tumor and the degree of cell maturation. Immunohistochemical studies are essential for diagnosis, with CD68, MPO, CD43, CD3, CD20, and chloroacetate esterase staining recommended.^{2,3}

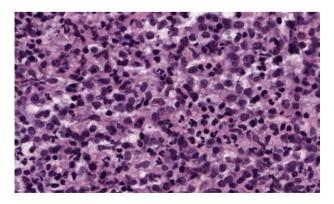

Figure 2 Cytology: diffuse neoplastic proliferation formed of round/oval medium-sized mononuclear cells with eosinophilic cytoplasm and basophilic nuclei, several of which had indentations (hematoxylin-eosin, original magnification ×40).

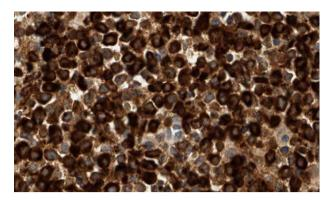

Figure 3 Immunohistochemical staining: diffuse cytoplasmic positivity for myeloperoxidase.

The pathogenesis of leukemia cutis and myeloid sarcoma is not clear, but it appears to be influenced by both the type of leukemia and local factors. Infiltration would appear to be more common in monocytic variants because neoplastic monocytes have a greater capacity to adhere to vessel walls and invade extravascular spaces, forming skin tumors.^{4,8} Nevertheless, local skin trauma of any type can activate keratinocytes or fibroblasts in old lesions, releasing chemotactic factors for leukocytes and inflammatory cells that would lead to the recruitment of leukemic cells.^{8,9} Of particular interest in the case presented is the fact that the leukemic infiltration was confined to the area of the skin flap, ie, it did not affect the surgical defect repaired by direct closure. This might be because skin flap surgery causes greater tissue damage than direct closure, and this damage, combined with the profuse hemorrhage and subsequent hematoma (related to the patient's underlying disease), would have caused greater local inflammation, which, in turn, would have promoted the recruitment of leukemic cells in a process that coincided with the transformation of myelodysplastic syndrome to AML.

References

- Pileri SA, Orazi A, Falini B. Myeloid Sarcoma. In: WHO classification of tumours of haematopoietic and lymphoid tissues. Switzerland: WHO; 2008. p. 140–1.
- Cibull TL, Thomas AB, O'Malley DP, Billings SD. Myeloid leucemia cutis: a histologic and immunohistochemical review. J Cutan Pathol. 2008;35:180–5.
- Kaddu S, Zenahlik P, Beham-Schmid C, Kerl H, Cerroni L. Specific cutaneous infiltrates in patients with myelogenous leukemia: a clinicopathologic study of 26 patients with assessment of diagnostic criteria. J Am Acad Dermatol. 1999;40:966–78.
- 4. Baden TJ, Gammon WR. Leukemia cutis in acute myelomonocytic leukemia. Arch Dermatol. 1987;123:88–90.
- Sanz MA, Larrea L, Sanz GF, Martín G, Sempere A, Gomis F, et al. Cutaneous promyelocytic sarcoma sites at sites of vascular access and marrow aspiration. A characteristic localization of chloromas in acute promyelocytic leukemia? Haematologica. 2000;85:758–62.
- Miyakura T, Yamamoto T, Kurashige Y, Nagal A, Iguchi T, Aota Y, et al. Leukaemia cutis originating in the extravasation site of iv gabexate mesilate infusion. J Dermatol. 2008;35:29–32.
- Deruelle R, Catteau B, Segard M, Martin De Lassalle E, Fenaux P, Piette F. Cutaneous granulocytic sarcoma arising at the site of radiotherapy for breast carcinoma. Eur J Dermatol. 2001;11:254–6.

- Koizumi H, Kumakiri M, Ishizuka M, Ohkawara A, Okabe S. Leukaemia cutis in acute myelomonocytic leukaemia: infiltration of minor traumas and scars. J Dermatol. 1991;18:281–5.
- Kristensen IB, Moller H, Kjaershov MW, Yderstraede K, Moller MB, Bergmann OJ. Myeloid sarcoma developing in pre-existing pyoderma gangrenoso. Acta Derm Venereol. 2009;89:175–7.
- Guinovart RM, Carrascosa JM, Ferrándiz C. Leucemia cutis desarrollada en la zona de inoculación de una dosis de recuerdo de la vacuna del tétanos. Actas Dermosifiliogr. 2010;101:727–9.
- Youssef AH, Zanetto U, Kaur MR, Chan SY. Granulocytic sarcoma (leukaemia cutis) in association with basal cell carcinoma. Br J Dermatol. 2005;154:201–2.
- M. García-Arpa,^{a,*} M. Rodríguez-Vázquez,^b
- C. Murillo Lázaro,^c C. Calle Primo^d

^b Servicio de Dermatología, Hospital General de Albacete, Spain

^c Servicio de Anatomía Patológica, Hospital General de Ciudad Real, Spain

^d Servicio de Hematología, Hospital General de Ciudad Real, Spain

* Corresponding author.

E-mail address: mgarciaa73@yahoo.es (M. García-Arpa).

doi:10.1016/j.adengl.2011.11.009

Pigmentación de las papilas fungiformes linguales. A propósito de dos casos

To the Editor:

Pigmented fungiform papillae of the tongue was first described over a century ago.¹ Although it seems fairly common in black individuals,²⁻⁴ few textbooks of dermatology and oral pathology refer to it.⁵ Some cases have been described in Japanese and Indian populations,⁵ but it is considered rare in oriental races and very rare in white individuals.

We present 2 patients in Spain recently diagnosed with pigmented fungiform papillae of the tongue. The first patient was a 35-year-old black woman. Her medical history included positive human immunodeficiency virus serology detected in 2006 and a cerebral tuberculoma treated with antituberculous drugs in 2007; she is currently on treatment with tenofovir, emtricitabine and nevirapine. The patient attended for pigmentation on the dorsum of the tongue that she had noticed a few months earlier. Examination of the oral mucosa showed that the patient had pigmentation limited to the fungiform papillae on some areas of the dorsum of the tongue. The pigmented papillae were in groups of 15 to 20 papillae, giving the dorsum of the tongue a mottled appearance (fig. 1). The second patient was a 43year-old indigenous South American woman who had undergone cesarean section 22 years earlier. She was not taking any medication on a regular basis. The patient had noticed pigmentation on the dorsum of the tongue a few months earlier. Examination of the oral mucosa showed pigmentation limited to the fungiform papillae of the dorsum of the tongue. The majority of the fungiform papillae were pigmented and were present in a diffuse, symmetrical pattern, predominantly on the tip and lateral aspects of the dorsum of the tongue (fig. 2). The fungiform papillae in the central area were not pigmented. She had no accompanying symptoms.

Pigmented fungiform papillae of the tongue was described in 1905 and was initially thought to be associated with hookworm

infestation.¹ Other authors have reported associations with dermatological disorders such as linear circumflex ichthyosis⁵ and lichen planus⁶; an association with systemic diseases such as hemochromatosis, scleroderma, pernicious anemia, and

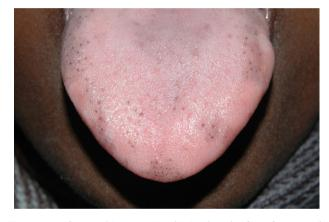

Figure 1 Case 1. Pigmentation limited to the fungiform papillae of the tongue, with irregularly distributed macules on the dorsum and lateral surfaces of the tongue in an indigenous African woman.

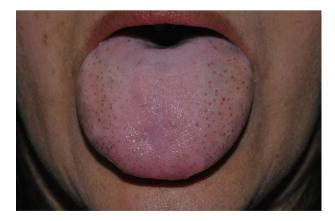

Figure 2 Case 2. Pigmented fungiform papillae of the tongue with a diffuse symmetrical pattern, predominantly affecting the lateral surfaces of the tongue in an indigenous South American woman.

^{*} Please cite this article as: Marcoval J, et al. Pigmentación de las papilas fungiformes linguales. A propósito de dos casos. Actas Dermosifiliogr.2011;102:739-740.