

ACTAS Dermo-Sifiliográficas

www.actasdermo.org

IMAGES IN DERMATOLOGY

[Translated article] Melanocytic Nevus in Subacute Lupus Erythematosus: An Unexpected Association



Nevus melanocítico en lupus eritematoso subagudo: una asociación inesperada

J. Machuca-Aguado^a, T. Benítez Fernández^b, J.J. Ríos-Martín^{a,*}

^a Departamento de Anatomía Patológica, Hospital Universitario Virgen Macarena, Sevilla, Spain

^b Departamento de Dermatología, Hospital Universitario Virgen Macarena, Sevilla, Spain

A 61-year-old woman with no remarkable past history presented with slightly raised, annular erythematous macules of approximately 3 months' duration on the neckline and dorsal surface of the arms.

Skin biopsy of 1 of the lesions revealed 2 findings: interface dermatitis and an intradermal melanocytic nevus (Fig. 1A). The interface dermatitis was characterized by vacuolar changes, a perivascular lymphocytic inflammatory infiltrate, and interstitial mucin deposition (Fig. 1B). The intradermal nevus was composed of amelanotic epithelioid melanocytes accompanied by a focal lymphocytic inflammatory infiltrate. The melanocytes had abundant eosinophilic cytoplasm with well-defined borders and mild nuclear pleomorphism (Fig. 1C).

The histologic diagnosis was an intradermal melanocytic nevus co-occurring with subacute lupus erythematosus.

Although melanocytic nevi are known to co-occur with inflammatory disorders such as eczema (Meyerson nevus), psoriasis, and lichen sclerosus, few cases have been described, and this is the first report of co-occurrence with lupus erythematosus.

DOI of original article:

https://doi.org/10.1016/j.ad.2022.09.013 * Corresponding author. *E-mail address*: jjrios@us.es (J.J. Ríos-Martín).

https://doi.org/10.1016/j.ad.2022.09.027

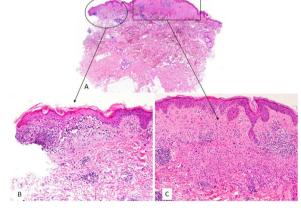



This finding is important as it may indicate that inflammatory conditions can lead to morphologic changes in a benign proliferation that simulate melanoma. In the present case, observation of epithelioid melanocytes accompanied by an inflammatory infiltrate (probably from the lupus) suggested a nevus with a loss of BAP-1 expression (not confirmed by immunohistochemistry).

0001-7310/© 2022 AEDV. Published by Elsevier España, S.L.U. This is an open access article under the CC BY-NC-ND license (http://creativecommons.org/licenses/by-nc-nd/4.0/).