

ACTAS Dermo-Sifiliográficas

Full English text available at www.actasdermo.org



CASE AND RESEARCH LETTER

[Translated article] Disseminated Bacillus Calmette-Guérin Infection in a Young Girl Leading to a Diagnosis of Immunodeficiency

Infección diseminada por BCG en paciente pediátrica como expresión de enfermedad inmunológica

To the Editor,

The Bacillus Calmette-Guérin (BCG) tuberculosis vaccine contains live, attenuated strains of *Mycobacterium bovis* and helps prevent serious disseminated *Mycobacterium tuberculosis* infection.^{1–6} The World Health Organization recommends its use in countries endemic for tuberculosis, such as Argentina, where it is part of the national vaccination program, and, with the exception of special cases, is administered in the first month of life.^{1,7} Although the BCG vaccine is considered safe,^{2,3,5,6} there have been isolated reports of local and/or systemic manifestations.^{1,3,5,8,9} Immune studies are mandatory in patients with systemic manifestations, and it is particularly important to check for genetic diseases with Mendelian susceptibility to mycobacterial disease (MSMD).^{2,10}

This article describes a case of disseminated BCG infection (BCGosis) that led to a diagnosis of MSMD with a *STAT1* mutation.

A 5-year-old girl was evaluated for a 20-day history of swelling and limited mobility of the 4th finger of the left hand accompanied by a local increase in temperature (Fig. 1). The girl, who had a twin sister, had been born at term with a low weight for her gestational age (1915g, 38 weeks). She was fully vaccinated according to the national vaccination program. At 2 years of age, she was diagnosed with lumbar scoliosis that required surgical correction at the age of 4 years. She also experienced swelling of the left elbow when 4 years old (this was interpreted and treated as cellulitis) and was hospitalized on multiple occasions for

DOI of original article: https://doi.org/10.1016/j.ad.2021.11.006

https://doi.org/10.1016/j.ad.2022.10.031

Figure 1 Photograph of the left hand showing swelling of the left finger with erythema and functional impairment.

broncho-obstructive symptoms. Her twin sister and other family members had no remarkable history.

The finger lesion was diagnosed as cellulitis and treated with the oral antibiotic cephalexin. The patient, however, did not progress well and was brought in on day 4 of treatment. She was hospitalized for further investigation and intravenous antibiotic treatment. On admission, she was found to have an erythematous, crusted plaque on the right external ear, a similar lesion at the site of BCG vaccination, and a tumor consistent with a palatal torus on the hard palate.

Blood tests showed a normal complete blood count and phosphocalcic profile, elevated acute-phase reactants, and negative serology for HIV and syphilis (VDRL). Two blood cultures were negative for common pathogens. Lymphocyte populations were within normal ranges for the patient's age, with hypergammaglobulinemia of all isotypes, which was interpreted as the result of the reactive process to the infectious inflammatory condition (Table 1).

Radiography of the hands, spine, and elbows showed osteolytic lesions in the phalanx of the fourth finger of the

0001-7310/© 2021 AEDV. Published by Elsevier España, S.L.U. This is an open access article under the CC BY-NC-ND license (http://creativecommons.org/licenses/by-nc-nd/4.0/).



Table 1 Laboratory Results.

White blood cells	8100/mm ³ (neutrophils 73%/lymphocytes 22%/monocytes 44%)
Hemoglobin	10.3g/d
Hematocrit	31%
Platelets	463 000 μL
C-reactive protein	29 mg/mL
Erythrocyte	105 mm/h
sedimentation rate	
Alkaline phosphatase	215U/L
Blood cultures $\times 2$	Negative for common pathogens
Lymphocyte	CD3 65%, CD4 43%, CD8
subpopulations	21%, CD16/56 6%, CD19 29%
Serology	Negative for HIV and syphilis (VDRL)
lgG	1880 mg/dL
IgA	367 mg/dL
lgM	210 mg/dL
IgE	502 IU/mL

Abbreviation: Ig, immunoglobulin.

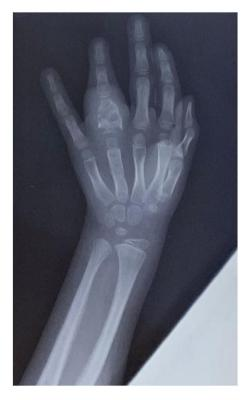

Figure 2 Radiograph of the left hand showing osteolytic lesions in the phalanx of the fourth finger.

left hand (Fig. 2) and the left elbow. Abdominal ultrasound and chest radiography showed no abnormalities. A wholebody bone scan showed increased uptake at the fourth finger of the left hand, the proximal epiphysis of the left humerus and ulna, and the right ankle.

Samples were obtained from the skin lesion on the right external ear and the fourth finger of the left hand for his-

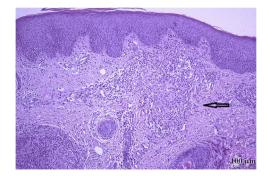

Figure 3 Histologic examination of skin biopsy specimen showing irregular acanthosis and orthokeratotic hyperkeratosis in the epidermis. Note the epithelioid granuloma in the superficial and mid dermis (arrow) (hematoxylin-eosin, original magnification $\times 100$).

tologic examination and culture for common and atypical pathogens, respectively.

Histology showed Langhans-type multinucleated giant cells; Ziehl-Neelsen staining was negative (Fig. 3). The culture was positive for *Mycobacterium*, which was characterized as BCG by polymerase chain reaction analysis. The patient is currently adhering and responding well to antituberculous treatment.

Given the high clinical suspicion of an underlying immunodeficiency, it was decided to expand the immune study, with a focus on MSMD. In collaboration with the Molecular Biology and Immunology Laboratory at Hospital de Pediatría S.A.M.I.C. Juan P. Garrahan, we performed next-generation sequencing (Illumina MiSeq platform, Agilent Technologies) with a customized panel of 122 genes associated with primary immunodeficiency, including genes involved in MSMD. Sequencing detected a variant of interest in heterozygosity in STAT1 (c.469G>C, p.Glu157Gln) that was not reported in relevant databases (dbSNP [Single Nucleotide Polymorphism database], ExAC [Exome Aggregation Consortium], Ensembl [https://www.ensembl.org], Clinvar [Clinical Variant], OMIM [Online Mendelian Inheritance in Man], and HGMD [Human Gene Mutation Database]. The mutation was predicted as probably pathogenic by in silico prediction programs (SIFT, Polyphen, Mutation Taster). Other heterozygous loss-of-function variants in this gene have been implicated in MSMD.

To assess the functional impact of the variant, in collaboration with the Immunology Cell Biology Laboratory at Hospital de Pediatría S.A.M.I.C. Juan P. Garrahan, we performed a phosphorylation assay of the STAT1 protein, which showed a significant decrease in phosphorylation capacity, confirming the diagnosis of MSMD due to heterozygous *STAT1* deficiency.

BCG vaccination is safe for most individuals^{1,3} and helps prevent disseminated tuberculosis infection.¹ It can, however, cause serious, life-threatening infections (disseminated BCG infection) in immunosuppressed individuals.³ A high index of suspicion is therefore important for the early diagnosis of MSMD.

Numerous reports of disseminated BCG infection have been published,^{1,9,11} but few have described serious bone involvement associated with skin manifestations.^{3-6,9,12} The

first manifestation in our patient was bone involvement, with scoliosis diagnosed at around 2 years of life that required surgical correction.

Because multiple primary and secondary immunodeficiencies can cause disseminated BCG infection, 2,5,8,10,11 a full immune study is crucial in affected patients. In our case, and in collaboration with other hospital departments, suspicion of an underlying immunodeficiency led to a diagnosis of MSMD with a previously undescribed mutation in the *STAT1* gene. 2,8,10,11

We would like to stress the importance of multidisciplinary and interhospital collaboration, which in our case led to an accurate diagnosis of BCG infection and MSMD, enabling appropriate treatment and follow-up, improved quality of life for the patient, and appropriate genetic counseling for the patient and her family.

Conflicts of Interest

The authors declare that they have no conflicts of interest.

References

- Shrot S, Barkai G, Ben-Shlush A, Soudack M. BCGitis and BCGosis in children with primary immunodeficiency—imaging characteristics. Pediatr Radiol. 2015;46:237–45, http://dx.doi.org/ 10.1007/s00247-015-3464-z.
- Boisson-Dupuis S, Bustamante J, El-Baghdadi J, Camcioglu Y, Parvaneh N, El Azbaoui S, et al. Inherited and acquired immunodeficiencies underlying tuberculosis in childhood. Immunol Rev. 2015;264:103–20, http://dx.doi.org/10.1111/imr.12272.
- Franco-Paredes C, Marcos LA, Henao-Martínez AF, Rodríguez-Morales AJ, Villamil-Gómez WE, Gotuzzo E, et al. Cutaneous mycobacterial infections. Clin Microbiol Rev. 2018;32, http://dx.doi.org/10.1128/cmr.00069-18.
- Chen Q, Chen W, Hao F. Cutaneous tuberculosis: a great imitator. Clin Dermatol. 2019;37:192–9, http://dx.doi.org/10. 1016/j.clindermatol.2019.01.008.
- Hassanzad M, Valinejadi A, Darougar S, Hashemitari SK, Velayati AA. Disseminated Bacille Calmette-Guérin infection at a glance: a mini review of the literature. Adv Respir Med. 2019;87:239–42, http://dx.doi.org/10.5603/ARM.2019.0040.
- De A, Sarkar S, Sharma N, Ansari A, Reja AHH, Sarda A. BCGinduced disseminated mycobacterial infection of skin and bone in an otherwise immunocompetent child. Indian J Dermatol. 2017;62:519-23, http://dx.doi.org/10.4103/ijd.IJD_55_17.

- 7. Calendario Nacional de Vacunación de la Nación Argentina. 2021. Available from: https://www.argentina. gob.ar/salud/vacunas [cited 2021 Sept 21].
- Orphanet. Susceptibilidad Mendeliana a Micobacterias. Dra Jacinta Bustamante – Pr Jean-Laurent Casanova. Available from: https://www.orpha.net/consor/cgi-bin/OC_Exp.php?lng=ES& Expert=319547 [last update Feb 2013; cited 2021 Apr 19].
- Lamb RC, Dawn G. Cutaneous non-tuberculous mycobacterial infections. Int J Dermatol. 2014;53:1197–204, http://dx.doi.org/10.1111/ijd.12528.
- Rosain J, Kong XF, Martinez-Barricarte R, Oleaga-Quintas C, Ramirez-Alejo N, Markle J et al. Mendelian susceptibility to mycobacterial disease: 2014–2018 update. Immunol Cell Biol. 2019;97:360–7, http://dx.doi.org/10.1111/imcb.12210.
- Pedraza S, et al. Infecciones por Mycobacterium y Salmonella en pacientes con inmunodeficiencias asociadas al circuito IL-12/IL-23-IFN-G: aspectos biológicos y clínicos. Enf Inf Microbiol. 2007;27:88–99.
- Xu CC, Chen H, Sun JF. Image gallery: severe combined immunodeficiency presenting with disseminated bacille Calmette-Guérin. Br J Dermatol. 2018;179, http://dx.doi. org/10.1111/bjd.16996, e194.

M.C. Fontana^{a,*}, P. Bosch^b, M. Yarza^c, M.L. Rueda^c, J. Laffargue^c, G. Cao^d, S. Denielian^e, S.A. Grees^f

 ^a Medica Pediátra, 3er año de la Carrera de Especialista en Dermatología Infantil, Hospital General de Niños Dr. Pedro de Elizalde, CABA, Buenos Aires, Argentina
^b Instructora de Residentes en Dermatología Infantil, Servicio de Dermatología Infantil, Hospital General de Niños Dr. Pedro de Elizalde, CABA, Buenos Aires, Argentina
^c Medico de Planta Permanente Servicio de Dermatología Infantil, Hospital General de Niños Dr. Pedro de Elizalde, CABA, Buenos Aires, Argentina

^d Jefe del Servicio de Anatomía Patológica, Hospital General de Niños Dr. Pedro de Elizalde, CABA, Buenos Aires, Argentina

 ^e Jefa del Laboratorio de Biología Molecular Inmunología, Hospital de Pediatría SAMIC ''Prof. Dr. Juan Pedro Garrahan'' CABA, Buenos Aires, Argentina
^f Jefa del Servicio de Dermatología Infantil, Hospital General de Niños Dr. Pedro de Elizalde, CABA, Buenos Aires, Argentina

* Corresponding author.

E-mail address: mariaceciliafontana@gmail.com (M.C. Fontana).