

# **ACTAS**Dermo-Sifiliográficas

Full English text available at www.actasdermo.org



#### CASES FOR DIAGNOSIS

## [Translated article] White Facial Papules in a Boy



### Pápulas blancas faciales en un paciente pediátrico

#### **Medical History**

An 11-year-old boy of Algerian origin with no pathological history of interest was referred for the presence of asymptomatic facial lesions that had appeared 12 months earlier. He reported an increase in lesion number and size, but had not undergone any treatment. Neither his parents nor his siblings had a history of similar lesions.

Physical examination revealed small (3–4 mm in diameter), whitish, markedly indurated papules without central umbilication located on the chin and periocular area (Fig. 1). Polarized light dermoscopy showed rounded, whitish, shiny homogeneous structures, with no visible signs of vascularization (Fig. 2). Histological examination

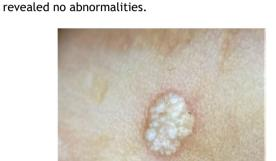

(hematoxylin-eosin) of a shave biopsy of one of the lesions

confirmed the presence of extensive basophilic deposition

in the mid-dermis surrounded by collagen fibers and accompanied by epidermal hyperplasia and parakeratosis (Fig. 3).

Blood tests, including a metabolic and hormonal profile,

Figure 2 Polarized light dermoscopy reveals bright white structures.

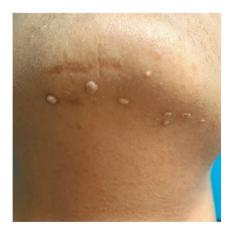

Figure 1 Indurated whitish papules on the chin.

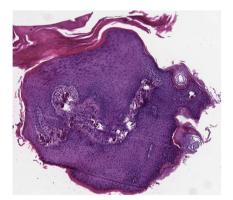

Figure 3 Hematoxylin-eosin, original magnification ×4.

What Is Your Diagnosis?

DOI of original article:

https://doi.org/10.1016/j.ad.2021.02.027

#### **Diagnosis**

Milia-like idiopathic calcinosis cutis

#### Diagnostic Process, Clinical Course, and Treatment

Histology revealed an amorphous crystalline basophilic deposit in the mid dermis, surrounded by collagen fibers. The surrounding tissue was unaffected. Calcium deposition was suspected and von Kossa staining was performed, revealing a blackish tone, which confirmed diagnosis of calcinosis cutis. Calcinosis cutis is defined as the deposition of calcium salts in the skin and subcutaneous tissue. Laboratory tests revealed normal serum levels of calcium, phosphorus, vitamin D, and parathyroid hormone. In the absence of any other underlying cutaneous or systemic disease, a definitive diagnosis of idiopathic calcinosis cutis was established. The patient underwent clinical observation and remains stable, with a similar number of lesions after 1 year of follow-up.

#### Comment

Calcinosis cutis is classified into 5 categories according to pathophysiology: dystrophic, metastatic, idiopathic, iatrogenic and mixed. To confirm the idiopathic form, it is necessary to rule out underlying tissue lesions, which distinguish it from dystrophic calcification, as well as alterations in calcium and phosphorus metabolism typical of metastatic calcification.

Milia-like idiopathic calcinosis cutis is a benign and infrequent subtype (with only 32 cases reported in the literature) that was defined in 1978 and is described mainly in pediatric patients of both sexes (mean age, 12 y) with Down syndrome (62.5% of cases).<sup>2</sup> However, isolated cases have also been described in adults<sup>3</sup> and in patients without Down syndrome.<sup>4</sup>

The cause is unknown, although various hypotheses have been proposed, including persistent localized trauma, 5 calcium precipitation in the acrosyringium secondary to increased sweat calcium levels, and calcium deposition in persistently inflamed epidermal cysts.

The clinical presentation is characterized by multiple, small, whitish, round firm papules, which usually appear on the hands and feet but can also affect other areas, and can infrequently develop on the face. Clinically, this condition can be easily confused with other entities, including molluscum contagiosum, viral warts, epidermal inclusion cysts, and syringomas. Although the definitive diagnosis is histolog-

ical, a petaloid appearance on dermoscopy may be helpful, but this is not pathognomonic.

The condition is characterized by clustered white formations that lack vasculature, in contrast to molluscum contagiosum and viral warts.

These lesions tend to disappear spontaneously in adulthood without leaving scars, and therefore the most appropriate approach appears to be follow-up and observation. Other treatment alternatives include curettage and topical retinoids. Recognition and differentiation from other clinically similar entities is essential to avoid traumatic treatments that can exacerbate the lesions and promote their recurrence.

#### **Conflicts of Interest**

The authors declare that they have no conflicts of interest.

#### References

- 1. Jiménez-Gallo D, Ossorio-García L, Linares-Barrios M. Calcinosis cutis and calciphylaxis. Actas Dermosifiliogr. 2015;106:785–94.
- 2. Solak B, Kara RO, Vargol E. Milia-like calcinosis cutis in a girl with Down syndrome. An Bras Dermatol. 2016;91:655–7.
- Houtappel M, Leguit R, Sigurdsson V. Milia-like idiopathic calcinosis cutis in an adult without Down's syndrome. J Dermatol Case Rep. 2007;1:16–9.
- Cho E, Jun HJ, Cho SH, Lee JD. Subcorneal milia-like idiopathic calcinosis cutis: a rare presentation. Ann Dermatol. 2013;25:249–50.
- Kim DH, Kang H, Cho SH, Park YM. Solitary milia-like idiopathic calcinosis cutis unassociated with Down's syndrome: two case reports. Acta Derm Venereol. 2000;80:151–2.
- Fox GN, Mehregan DA, Jablonowski MN. Acral milia-like idiopathic calcinosis cutis in a child with down syndrome: report of a case, review of the literature, and description of dermoscopic findings. Pediatr Dermatol. 2013;30:263–4.
- I. Martínez Pallás<sup>a,\*</sup>, A. Martínez García<sup>b</sup>,
- S. de la Fuente Meiraª
- <sup>a</sup> Servicio de Dermatología, Hospital Clínico Lozano Blesa. Zaragoza, Spain
- <sup>b</sup> Servicio de Anatomía Patológica, Hospital Clínico Lozano Blesa, Zaragoza, Spain
- \* Corresponding author.

E-mail address: imartinezp@salud.aragon.es

(I. Martínez Pallás).