

IMAGES IN DERMATOLOGY

## An Unusual Cause of Eumycetoma – *Fusarium Solani Keratoplasticum*

### Una causa inusual de eumycetoma – *Fusarium solani keratoplasticum*

C. Correia<sup>a,\*</sup>, J. Ferreira<sup>a,b</sup>, L. Soares-de-Almeida<sup>a,b,c</sup>, P. Filipe<sup>a,b,c</sup>

<sup>a</sup> Dermatology Department, Centro Hospitalar Universitário Lisboa Norte, Lisbon, Portugal

<sup>b</sup> Dermatology Research Unit, Instituto de Medicina Molecular, Universidade de Lisboa, Lisbon, Portugal

<sup>c</sup> Dermatology University Clinic, Faculdade de Medicina, Universidade de Lisboa, Lisbon, Portugal

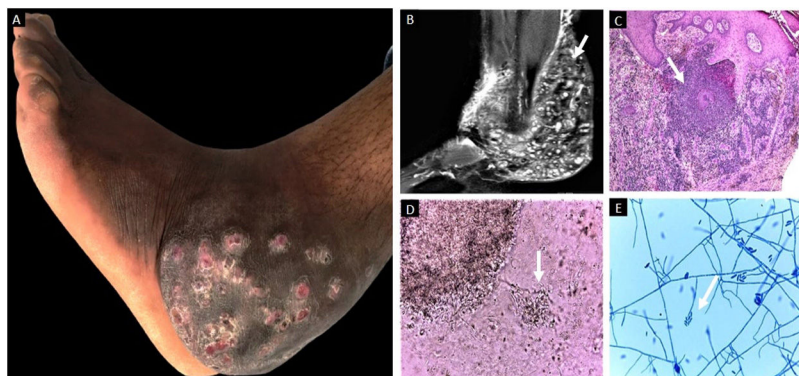

Figure 1

A 35-year-old man from São Tomé e Príncipe presented with a 12-year history of a slowly progressive left foot mass. Physical examination displayed an extensive unpainful and well-defined mass in his left ankle's posterolateral side. The lesion had multiple red, subcutaneous nodules with draining sinus tracts and grain discharge (Fig. 1A). Magnetic resonance imaging did not reveal osteomyelitis (Fig. 1B). A skin biopsy revealed granules in suppuration areas surrounded by eosinophilic material (Splendore-Hoeppli phenomenon) (Fig. 1C). Direct examination of the sinuses discharge showed multiple white grains with thin, septate hyphae

(Fig. 1D). Microscopic examination of cultures revealed short conidiophores with macro- and microconidia (Fig. 1E). These findings support the diagnosis of white grain eumycetoma. The causative agent identified by polymerase chain reaction and DNA sequencing was *Fusarium solani* var *keratoplasticum*. The patient was treated with 400 mg daily oral itraconazole for 24 months, with no response. Therapy was changed to 400 mg daily oral voriconazole for 12 months, and he was referred to concomitant surgical excision. Eumycetoma, a neglected tropical disease, is a chronic and slowly progressive subcutaneous infection caused by several hyaline and dematiaceous fungi types. However, the genus *Fusarium* is a rare cause of mycetoma. Early recognition and treatment of this entity are essential.

\* Corresponding author.

E-mail address: [catarinacorreia03@gmail.com](mailto:catarinacorreia03@gmail.com) (C. Correia).

<https://doi.org/10.1016/j.ad.2021.04.013>

0001-7310/© 2022 AEDV. Published by Elsevier España, S.L.U. This is an open access article under the CC BY-NC-ND license (<http://creativecommons.org/licenses/by-nc-nd/4.0/>).

Please cite this article as: C. Correia, J. Ferreira, L. Soares-de-Almeida et al., An Unusual Cause of Eumycetoma – *Fusarium Solani Keratoplasticum*, ACTAS Dermo-Sifiliográficas, <https://doi.org/10.1016/j.ad.2021.04.013>