



CASE AND RESEARCH LETTER

[Translated article] Methotrexate Toxicity in Dermatological Patients

Intoxicación por metotrexato en pacientes dermatológicos

To the Editor:

Methotrexate is one of the most widely used immunosuppressive drugs by dermatologists. Specialists are familiar with both its prescription and recognition of its adverse effects, including drug toxicity. Below, two cases of methotrexate toxicity with different outcomes are described.

An 86-year-old man, hypertensive and hypothyroid, started on a 10 mg/week regimen with oral methotrexate for atopic dermatitis. The patient mistakenly took the prescribed dose for 5 consecutive days. This led to a progressive worsening of skin lesions, which became purplish in color. Additionally, epidermal detachment was observed in previously eczematous lesions. There was no involvement of mucous membranes. Lab test results confirmed acute renal failure associated with bone marrow failure. Plasma levels of methotrexate were within normal parameters ($<0.05 \mu\text{M}$). The patient was admitted to reverse isolation and treated with IV folinic acid 15 mg every 6 hours, urine alkalization with bicarbonate, and filgrastim (Neupogen®, G-CSF) 480 mcg every 24 h. Impetiginization of the lesions was treated with piperacillin 4 g/tazobactam 500 mg every 8 h. Ninety-six hours after admission, the patient died due to severe pancytopenia and systemic multiple organ failure (Fig. 1).

A 69-year-old man with chronic kidney disease on hemodialysis started on a 10 mg/week regimen of subcutaneous methotrexate due to an 8-year history of plaque psoriasis. Two weeks into treatment, he started experiencing worsening of lesions, with increased pain and itching. The purplish coloration of the plaques and

the extension of scaling beyond the boundaries of the lesions suggested drug toxicity-related lesions. No signs of ulceration or necrosis were observed. Mucous membranes remained untouched. Additional tests showed normal levels of methotrexate ($<0.05 \mu\text{M}$) and thrombocytopenia of $104 \times 10^3/\mu\text{L}$ (normal values at $120\text{--}450 \times 10^3/\mu\text{L}$). Treatment with folinic acid 15 mg orally every 6 h was administered. At 1 week, the patient showed mild worsening of thrombocytopenia, associated with leukopenia of $2.8 \times 10^3/\mu\text{L}$ ($3.6\text{--}10.5 \times 10^3/\mu\text{L}$) and anemia with hemoglobin levels of 12 g/dL ($13.2\text{--}16.6 \text{g/dL}$). Two weeks after symptom onset, complete resolution of all analytical parameters was achieved, allowing hospital discharge without complications.

Methotrexate is a folate antagonist that irreversibly inhibits the enzymes dihydrofolate reductase and thymidylate synthetase, interfering with DNA and RNA synthesis and, eventually, with cell proliferation.^{1,2} The doses most widely used in dermatology range from 7.5 mg up to 17.5 mg weekly. Despite the low incidence of methotrexate toxicity cases, there are certain risk factors that dermatologists should quickly recognize³ (Table 1).

Methotrexate toxicity usually results from therapeutic errors due to overdosage (daily instead of weekly intake of the drug), mainly if the prescription comes in tablets as it occurred in case #1, or by initiating or continuing the drug in the presence of pre-existing renal, hepatic, or bone marrow dysfunction as it occurred in the case #2.⁴ Clinical signs are heterogeneous. We should mention that the development of erosions and/or ulcers on the lesions of the previous dermatosis (dermatitis or psoriasis) are considered an early cutaneous sign of pancytopenia, along with mucositis. In patients with psoriasis, pain on the plaques is usually disproportionate, especially in lesions of acral location. As it occurred in case #1, depression of the bone marrow increases the risk of neutropenia, sepsis, and multiple organ failure followed by hemorrhages, heart, respiratory, renal, and hepatic failure.⁵

Monitoring plasma levels of methotrexate is controversial and seems to be of little use, as its half-life in healthy individuals is approximately 6–8 h, with concentrations usually $<0.01 \mu\text{M}$ 24 h after the last administration.⁶ Multiple drugs can impact the bioavailability of the drug (Table 1). Hospitalization is mandatory. The initiation of IV folinic

DOI of original article:
<https://doi.org/10.1016/j.ad.2023.10.046>

<https://doi.org/10.1016/j.ad.2024.05.009>

0001-7310/© 2024 AEDV. Published by Elsevier España, S.L.U. This is an open access article under the CC BY-NC-ND license (<http://creativecommons.org/licenses/by-nc-nd/4.0/>).

Please cite this article as: Á. Ayén-Rodríguez, A. Gil-Villalba, R. Ruiz-Villaverde et al., [Translated article] Methotrexate Toxicity in Dermatological Patients, ACTAS Dermo-Sifiliográficas, <https://doi.org/10.1016/j.ad.2024.05.009>

Table 1 Risk factors, warning signs, and treatment of methotrexate toxicity.

Risk factors for methotrexate toxicity	Warning signs	Treatment
A. Clinical and/or analytical characteristics		
<i>Advanced age</i>	Headache	Discontinue the drug
<i>Alcoholism</i>	Stomatitis (oral and/or genital) → severe mucositis	Patient monitoring
<i>Renal failure</i>	Fatigue	Reverse isolation
<i>Daily intake</i>	Nausea	Additional tests ^a
<i>Folic acid deficiency</i>	Myelosuppression	IV folinic acid 10–25 mg/m ² every 6 h ^b
<i>Hypoalbuminemia</i>	Hepatopathy	Vigorous IV hydration and electrolyte balance control
<i>Recent initiation of methotrexate</i>	Pulmonary fibrosis	Urine alkalization with 1 M sodium bicarbonate: 2–5 mmol/kg administered as infusion over 4–8 h until urine pH of 7
<i>Dose escalation</i>	Renal fibrosis	Filgrastim (Neupogen®, G-CSF) 0.5 MU (5 µg)/kg/day
<i>Reintroduction of treatment after discontinuation</i>	Stevens–Johnson syndrome	Cholestyramine resin 4 g (1 sachet) 3–4 times daily (if orally) Hemodialysis
B. Drugs that modify plasma concentration		
<i>Decrease in renal elimination</i>		
Aminoglycosides		
Cyclosporine		
NSAIDs		
Sulfonamides		
Probenecid		
Salicylates		
Penicillin		
Colchicine		
<i>Increase plasma concentration by displacement of protein binding</i>		
Salicylates		
Probenecid		
Sulfonamides		
Barbiturates		
Phenytoin		
Retinoids		
Sulfonyleureas		
Tetracyclines		

^a Additional tests: creatinine, AST, GPT, GGT, ALP, proteins, albumin, complete blood count, thoracic X-ray, plasma levels of methotrexate.

^b Folinic acid administration should be continued until normalization of blood count parameters and complete healing of cutaneous erosions/ulcerations.

acid until normalization of the blood count and the resolution of skin lesions is key to the patient's prognosis. Marrow toxicity can be treated with filgrastim (Neupogen®, G-CSF), a granulocyte colony-stimulating factor that acts on hematopoietic cells by stimulating proliferation and differentiation, thereby accelerating myeloid recovery.⁷ Urine alkalization (pH > 7.5) increases drug excretion. The use of cholestyramine resin decreases GI absorption by inhibiting

the enterohepatic circulation of methotrexate. In case #2, where the patient remained on hemodialysis, the outcome was favorable, suggesting that it should be considered in cases associated with methotrexate toxicity.

In conclusion, methotrexate toxicity is an event of low incidence but of a severe nature, where suspicion and early initiation of treatment will eventually favor the patient's prognosis.



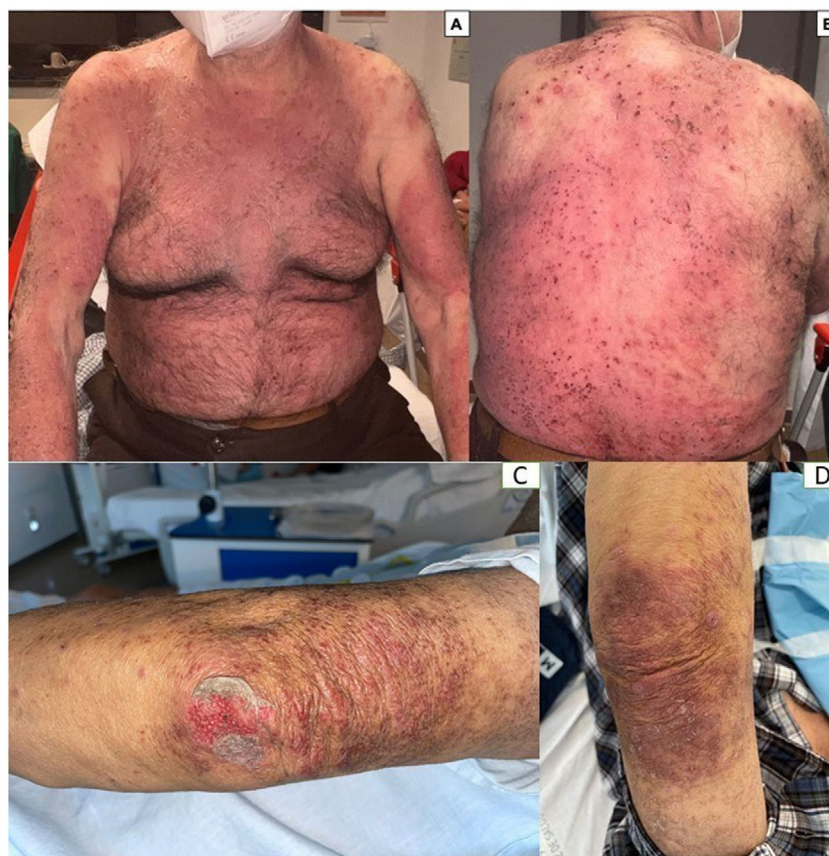

Figure 1 Case #1. Inflammatory violaceous plaques on the trunk with erosions and ulcerations (A, B); Case #2. Purplish discoloration and ulceration on psoriatic plaques located on both elbows (C, D).

Funding

None declared.

Conflicts of interest

None declared.

References

1. Bangert CA, Costner MI. Methotrexate in dermatology. *Dermatol Ther.* 2007;20:216–28, <http://dx.doi.org/10.1111/j.1529-8019.2007.00135.x>.
2. Puig L. Methotrexate: new therapeutic approaches. *Actas Dermosifiliogr.* 2014;105:583–9, <http://dx.doi.org/10.1016/j.ad.2012.11.017>.
3. Jariwala P, Kumar V, Kothari K, Thakkar S, Umrigar DD. Acute methotrexate toxicity: a fatal condition in two cases of psoriasis. *Case Rep Dermatol Med.* 2014;2014:946716, <http://dx.doi.org/10.1155/2014/946716>.
4. Pannu AK. Methotrexate overdose in clinical practice. *Curr Drug Metab.* 2019;20:714–9, <http://dx.doi.org/10.2174/1389200220666190806140844>.
5. Dalkilic E, Coskun BN, Yağız B, Tufan AN, Ermurat S, Pehlivan Y. Methotrexate intoxication: beyond the adverse events.

Int J Rheum Dis. 2018;21:1557–62, <http://dx.doi.org/10.1111/1756-185X.13339>.

6. Chen T-J, Chung W-H, Chen C-B, Hui RC-Y, Huang Y-H, Lu Y-T, et al. Methotrexate-induced epidermal necrosis: a case series of 24 patients. *J Am Acad Dermatol.* 2017;77:247–55.e2, <http://dx.doi.org/10.1016/j.jaad.2017.02.021>.
7. Uce Ozkol H, Toptas T, Calka O, Akdeniz N. The efficiency of granulocyte colony-stimulating factor in hemorrhagic mucositis and febrile neutropenia resulted from methotrexate toxicity. *Cutan Ocul Toxicol.* 2015;34:173–5, <http://dx.doi.org/10.3109/15569527.2014.918139>.

Á. Ayén-Rodríguez^a, A. Gil-Villalba^a, R. Ruiz-Villaverde^a, F.J. Navarro-Triviño^{b,*}

^a *Servicio de Dermatología, Hospital Universitario San Cecilio, Granada, Spain*

^b *Servicio de Dermatología, Dermatología, Hospital Universitario San Cecilio, Unidad de Eczema de Contacto e Inmunología, Granada, Spain*

* Corresponding author.

E-mail address: fntmed@gmail.com (F.J. Navarro-Triviño).