Journal Pre-proof

TOXIC EPIDERMAL NECROLYSIS DUE TO PEMBROLIZUMAB-ASSOCIATED CHEMOTHERAPY

L. Bernal Masferrer B. Aldea Manrique M. Claudia Matei T. Gracia Cazaña



PII: S0001-7310(25)00846-4

DOI: <https://doi.org/doi:10.1016/j.ad.2025.104570>

Reference: AD 104570

To appear in: *Actas dermosifiliograficas*

Received Date: 8 March 2023

Accepted Date: 12 March 2024

Please cite this article as: Bernal Masferrer L, Aldea Manrique B, Claudia Matei M, Gracia Cazaña T, TOXIC EPIDERMAL NECROLYSIS DUE TO PEMBROLIZUMAB-ASSOCIATED CHEMOTHERAPY, *Actas dermosifiliograficas* (2025), doi: <https://doi.org/10.1016/j.ad.2025.104570>

This is a PDF of an article that has undergone enhancements after acceptance, such as the addition of a cover page and metadata, and formatting for readability. This version will undergo additional copyediting, typesetting and review before it is published in its final form. As such, this version is no longer the Accepted Manuscript, but it is not yet the definitive Version of Record; we are providing this early version to give early visibility of the article. Please note that Elsevier's sharing policy for the Published Journal Article applies to this version, see: <https://www.elsevier.com/about/policies-and-standards/sharing#4-published-journal-article>. Please also note that, during the production process, errors may be discovered which could affect the content, and all legal disclaimers that apply to the journal pertain.

© 2025 AEDV. Published by Elsevier España, S.L.U.

Sección. Research Letters

TOXIC EPIDERMAL NECROLYSIS DUE TO PEMBROLIZUMAB-ASSOCIATED CHEMOTHERAPY

L. Bernal Masferrer¹, B. Aldea Manrique¹, M. Claudia Matei¹, and T. Gracia Cazaña¹

¹. Servicio de Dermatología, Hospital Universitario Miguel Servet, Zaragoza, Spain

Corresponding author: Laura Bernal Masferrer,

E-mail address: laurabermas@gmail.com

To the Editor,

A 72-year-old man was evaluated in the emergency department of a different center for the development of generalized, confluent erythematous macules and papules on the extremities, with a morbilliform appearance, marked pruritus, and occasional blisters. The mucosae were spared, and no other systemic signs were present. The lesions had progressed gradually over approximately 10 days. The patient was on chemotherapy (carboplatin and paclitaxel) and pembrolizumab for stage IV squamous non-small cell lung cancer with PD-L1 expression < 1%. Pembrolizumab (200 mg) had been introduced 10 days earlier during the 3rd chemotherapy cycle, with no other changes in medication.

The patient was diagnosed with Stevens-Johnson syndrome (SJS), underwent skin biopsy, and was started on prednisone 1 mg/kg/d with an initially favorable response and clinical improvement the next week. However, 19 into chemotherapy, he started experiencing clinical deterioration, with involvement of 60% of the body surface area, a SCORTEN score of 4 (estimated mortality 62.25%), bullae appeared, along with painful epidermal detachment, hemorrhagic crusts, hematuria, and significant oral mucositis (Figures 1 and 2).

Given the poor clinical progression, a 2nd skin biopsy was performed due to suspicion of toxic epidermal necrolysis (TEN). Since the patient had not experienced any adverse effects with the first 2 chemotherapy cycles, pembrolizumab was suspected as the causative agent.

Methylprednisolone was increased to 1.5 mg/kg/d for 3 days in pulses, and a single dose of etanercept 50 mg was administered. Wound care every 48 hours included aqueous chlorhexidine, paraffin gauze dressings, clobetasol, and topical gentamicin to prevent secondary infection. Histopathology was consistent with the presumed diagnosis, revealing complete epithelial denudation, vacuolar interface damage in the residual follicular adnexa, and absence of immune deposits on direct immunofluorescence in both biopsies.

On day 26 following pembrolizumab administration, the patient again worsened, with 80% total body surface area detachment; cyclosporine 3 mg/kg/d was added. Over the next 3 weeks, the cutaneous lesions re-epithelialized progressively until achieving near-complete resolution (Figure 3), allowing gradual tapering of immunosuppression. One month after discharge from our service, the patient died due to complications related to his malignancy.

Immune checkpoint inhibitors (ICIs) are a novel class of anticancer agents that modulate T-cell activation. Under physiologic conditions, programmed cell death protein 1 (PD-1), its ligand PD-L1, and cytotoxic T-lymphocyte-associated antigen 4 (CTLA-4) attenuate T-cell activation, supporting tolerance and homeostasis—mechanisms exploited by tumor cells to evade immune surveillance.¹ In contrast, inhibition of these pathways triggers chronic inflammation that may result in immune-related adverse events (irAEs),¹ which can affect any organ system and involve the skin in up to 40% of patients.²

To classify reaction severity, the U.S. National Cancer Institute developed the Common Terminology Criteria for Adverse Events (CTCAE),³ in which differentiation between grade 3 and grade 4 is essential because grade 4 requires permanent discontinuation of the offending agent—this includes TEN.⁴ The mechanism by which anti-PD-1 agents may induce SJS/TEN appears to involve cytotoxicity with keratinocyte apoptosis and CD8+ lymphocytic infiltration at the dermoepidermal junction.⁵

Morbilloform eruptions are a common finding during anti-PD-1 therapy, occurring in approximately 16.7% of patients treated with pembrolizumab and 14.3% with nivolumab,⁵ but < 1% progress to TEN.⁴ Clinical presentation resembles classic TEN, with a prodrome of fever, constitutional symptoms, and generalized eruption progressing to blistering, mucosal involvement, and a positive Nikolsky sign,⁴ though often with a slower course. The longer latency between drug administration and symptom onset is believed to relate to pembrolizumab prolonged half-life and delayed attainment of steady-state levels vs conventional drugs.^{1,6} Reported cases in the literature describe a median latency of 11 weeks, ranging from 2 to 28 weeks after drug initiation.^{1,6}

In patients on ICIs who develop a slowly progressive exanthem unresponsive to topical or systemic corticosteroids, the possibility of progression to SJS/TEN should be considered because early treatment—such as plasmapheresis—may be beneficial.¹ Although the use of corticosteroids and immunosuppressants in classic TEN remains controversial,⁷ IV corticosteroids are strongly recommended in cases associated with ICIs, having been used in all published cases, often in combination with cyclosporine or intravenous immunoglobulin.^{6,8,9} Moreover, anti-TNF- α inhibitors such as etanercept may reduce the required corticosteroid dose and thereby minimize adverse effects.¹⁰

References

1. Maloney, N.J.; Ravi, V.; Cheng, K.; Bach, D.Q.; Worswick, S. Stevens-Johnson Syndrome and Toxic Epidermal Necrolysis-like Reactions to Checkpoint Inhibitors: A Systematic Review. *Int J Dermatol* 2020; 59: 183–188. doi:10.1111/IJD.14811.
2. Sibaud, V. Dermatologic Reactions to Immune Checkpoint Inhibitors. *American Journal of Clinical Dermatology* 2017; 19: 345–361. doi:10.1007/S40257-017-0336-3.
3. Common Terminology Criteria for Adverse Events (CTCAE) | Protocol Development | CTEP Available online: https://ctep.cancer.gov/protocoldevelopment/electronic_applications/ctc.htm (accessed on 17 February 2023).

4. Coleman, E.L.; Olamiju, B.; Leventhal, J.S. The Life-Threatening Eruptions of Immune Checkpoint Inhibitor Therapy. *Clin Dermatol* 2020; 38: 94–104. doi:<https://doi.org/10.1016/j.clindermatol.2019.10.015>.
5. Yusuf, N. Immunomodulation of Skin Cancer. *Int J Mol Sci* 2023; 24. doi:10.3390/IJMS241310462.
6. Chow, K.V.C.; O’Leary, C.; Paxton-Hall, F.; Lambie, D.; O’Byrne, K. Pembrolizumab-Induced Toxic Epidermal Necrolysis: Case Report. *Oxf Med Case Reports* 2022; 112–114. doi:10.1093/OMCR/OMAC025.
7. Charlton, O.A.; Harris, V.; Phan, K.; Mewton, E.; Jackson, C.; Cooper, A. Toxic Epidermal Necrolysis and Steven–Johnson Syndrome: A Comprehensive Review. *Adv Wound Care (New Rochelle)* 2020; 9: 426. doi:10.1089/WOUND.2019.0977.
8. Brahmer, J.R.; Lacchetti, C.; Thompson, J.A. Management of Immune-Related Adverse Events in Patients Treated With Immune Checkpoint Inhibitor Therapy: American Society of Clinical Oncology Clinical Practice Guideline Summary. *J Oncol Pract* 2018; 14: 247–249. doi:10.1200/JOP.18.00005.
9. Gallo Marin, B.; Oliva, R.; Kahn, B.; Borgovan, T.; Elizabeth Brooks, B.; Massoud, C.M.; Author, C. Pembrolizumab-Induced Toxic Epidermal Necrolysis in a Patient with metastatic Esophageal Adenocarcinoma. *R I Med J (2013)* 2022; 105: 34.
10. Zhang, J.; Lu, C.W.; Chen, C.B.; Wang, C.W.; Chen, W.T.; Cheng, B.; Ji, C.; Chung, W.H. Evaluation of Combination Therapy With Etanercept and Systemic Corticosteroids for Stevens-Johnson Syndrome and Toxic Epidermal Necrolysis: A Multicenter Observational Study. *Journal of Allergy and Clinical Immunology: In Practice* 2022; 10: 1295-1304. doi:10.1016/j.jaip.2022.01.038.

Figures 1 and 2. Extensive epidermal detachment involving the trunk, upper and lower extremities, and back (BSA 60%) 26 days after pembrolizumab administration.



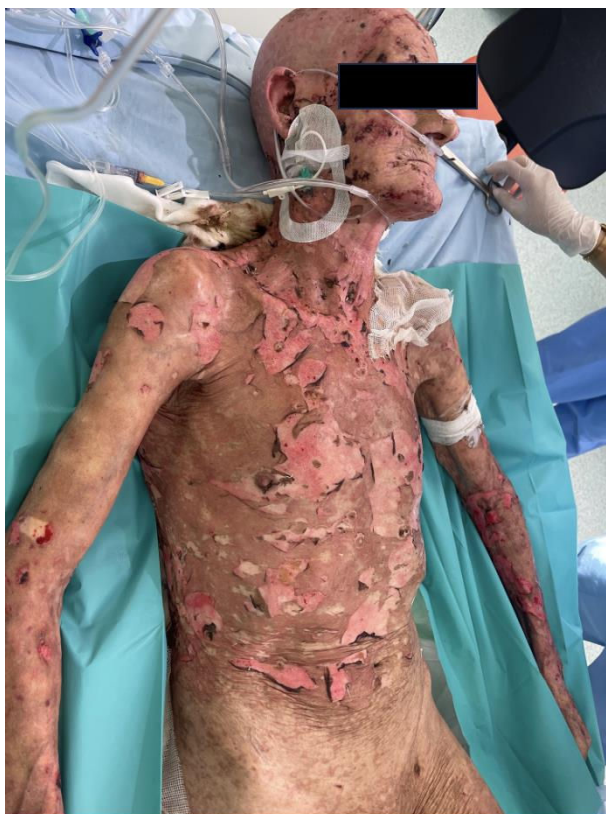

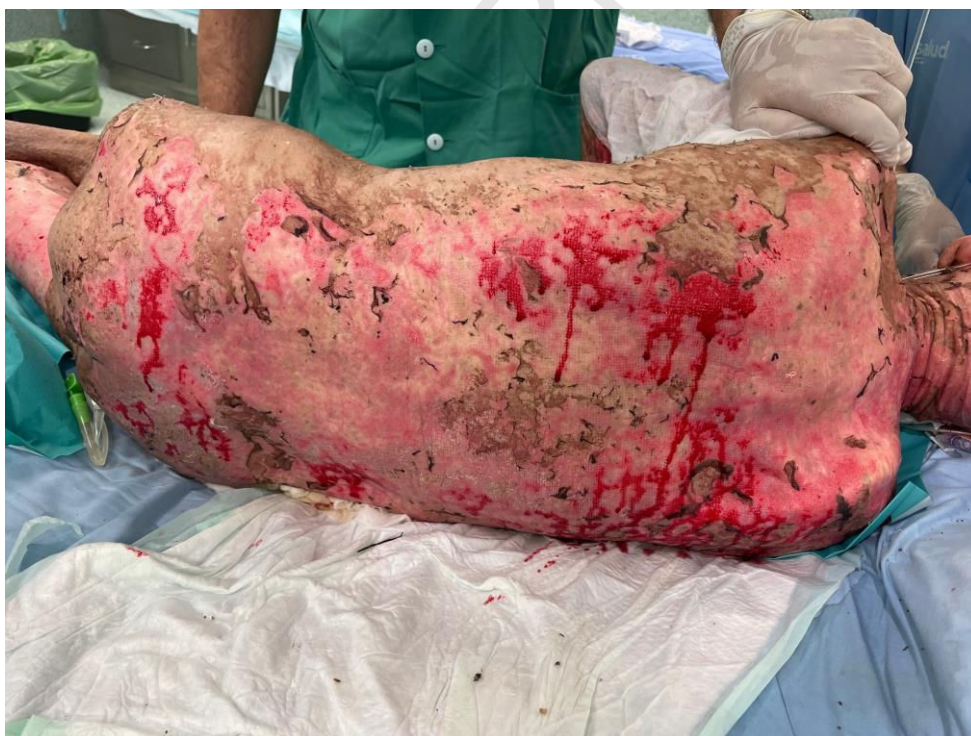

Figure 3. Near-complete re-epithelialization with marked clinical improvement 16 days after initiation of cyclosporine.

