

ACTASDermo-Sifiliográficas

Full English text available at www.actasdermo.org



ORIGINAL

Experience With Vismodegib in the Treatment of Advanced Basal Cell Carcinoma at a Cancer Center



E. Bernia,* B. Llombart, C. Serra-Guillén, B. Bancalari, E. Nagore, C. Requena, L. Calomarde, A. Diago, J. Lavernia, V. Traves, C. Guillén, O. Sanmartín

Servicio de Dermatología, Instituto Valenciano de Oncología (IVO), Valencia, España

Received 9 February 2018; accepted 5 June 2018 Available online 5 October 2018

KEYWORDS

Basal cell carcinoma; Squamous cell carcinoma; Vismodegib; Treatment; Side effects

Abstract

Introduction and objectives: Vismodegib is the first selective Hedgehog inhibitor approved for the treatment of locally advanced and metastatic basal cell carcinoma (BCC). In this article, we describe our experience with the use of this drug to treat advanced and/or multiple BCCs at a cancer center over 5 years.

Material and methods: We analyzed the following variables: patient age and sex; tumor location, size, type, and characteristics; time since onset; primary or recurrent status; duration of treatment; response to treatment (complete, partial, stabilization, or absence of response); adverse effects; and recurrences.

Results: We treated 22 patients, of whom 20 had locally advanced BCCs and 2 had metastatic BCCs with lymph node involvement. The treatment was administered over a mean of 11.8 months. Nine patients (41%) achieved complete response and 10 (45%) partial response. The disease was stabilized in 3 (14%). Two patients relapsed after a median of 21 months. The main adverse effects were dysgeusia, alopecia, and muscle cramps, all of which were mild. None of the patients developed squamous cell carcinoma in an area treated with vismodegib, although metatypical changes were observed after treatment.

Conclusions: With a response rate of 96%, vismodegib is a safe and effective treatment for locally advanced BCC. Adverse effects are generally mild but they need to be taken into account owing to their high frequency.

© 2018 Elsevier España, S.L.U. and AEDV. Published by Elsevier España, S.L.U. All rights reserved.

^{*} Please cite this article as: Bernia E, Llombart B, Serra-Guillén C, Bancalari B, Nagore E, Requena C, et al. Experiencia con vismodegib en carcinoma basocelular avanzado en un centro oncológico. Actas Dermosifiliogr. 2018;109:813–820.

^{*} Corresponding author.

E-mail address: eduardobernia@gmail.com (E. Bernia).

PALABRAS CLAVE

Carcinoma

basocelular; Carcinoma epidermoide; Vismodegib; Tratamiento; Efectos secundarios

Experiencia con vismodegib en carcinoma basocelular avanzado en un centro oncológico

Resumen

Introducción y objetivos: Vismodegib es el primer inhibidor selectivo de la vía de la señalización Hedgehog aprobado para el tratamiento del carcinoma basocelular (CBC) localmente avanzado y metastásico. Describimos nuestra experiencia en un centro oncológico con el vismodegib en el tratamiento de pacientes con CBC avanzados y/o múltiples durante un periodo de 5 años. Material y métodos: Analizamos variables como la edad y el sexo del paciente, la localización, el tamaño, el tipo y las características del tumor, el tiempo de evolución, si son tumores primarios o recidivas, la duración del tratamiento, la respuesta a este (completa, parcial, estabilización o ausencia de respuesta), los efectos secundarios observados y las recidivas. Resultados: Un total de 22 pacientes fueron tratados, 20 con CBC localmente avanzados y 2 con CBC metastásicos con afectación ganglionar. El tratamiento fue administrado durante 11,8 meses de media. El 41% (9) de los pacientes obtuvieron una respuesta completa al tratamiento, un 45% (10) respuesta parcial y en el 14% (3) de los pacientes el tratamiento consiguió estabilizar la enfermedad. Tras una mediana de 21 meses, 2 casos recidivaron. Los principales efectos secundarios observados fueron disgeusia, alopecia y calambres musculares, todos ellos de carácter leve. Ningún paciente desarrolló un carcinoma epidermoide sobre el área tratada con vismodegib, aunque sí cambios metatípicos tras el tratamiento.

Conclusiones: El vismodegib es un fármaco seguro y eficaz para el tratamiento del CBC localmente avanzado, con un porcentaje de respuesta del 86%. Los efectos adversos deben tenerse en cuenta por su alta frecuencia, aunque estos suelen ser de carácter leve.

© 2018 Elsevier España, S.L.U. y AEDV. Publicado por Elsevier España, S.L.U. Todos los derechos reservados.

Introduction

Basal cell carcinoma (BCC) is the most common skin tumor. Approximately 80% of nonmelanoma skin tumors are BCCs,¹ that is, an incidence of 113-253 cases/100 000 person-years in Spain.² Within this group of tumors, the incidence of advanced BCC is estimated to be 0.6%-0.8%,³ or approximately 300-900 cases per year. We can differentiate between 2 types of BCCs: locally advanced BCCs, which include those with lesions for which current treatment modalities, such as surgery and radiotherapy, are considered potentially contraindicated owing to tumor- or patient-related factors⁴; and metastatic BCCs, which can disseminate to lymph nodes or spread to distant organs, although this is very uncommon (0.003%-0.1% of BCCs).^{5,6}

Various genetic studies reveal alterations in the Hedgehog signaling pathway in the vast majority of BCCs. This was the setting that witnessed the appearance of vismodegib, the first selective Hedgehog inhibitor approved for the treatment of advanced and metastatic BCC. The drug acts by specifically binding to and inactivating the receptor of the G protein Smoothend, thus stopping activation of the transcription factor family of the glioma-associated oncogene and suppressing proliferation and growth of the tumor. 8

Vismodegib was approved for the treatment of advanced BCC in January 2012 in the United States of America and in July 2013 in Europe. In June 2016, the Spanish Ministry of Health authorized funding for the drug through the National Health System for use in adults with advanced BCC or with symptoms of metastatic disease in whom the physician considered that other treatments would be inappropriate.

Objectives

In the present study, we describe our experience with vismodegib for the treatment of advanced and/or multiple BCCs over a 5-year period at a cancer center.

Material and Methods

We performed a retrospective observational study of 22 patients with BCC treated in the Dermatology Department of Fundación Instituto Valenciano de Oncología, Valencia, Spain between June 2012 and October 2017.

The patients selected to receive vismodegib had advanced and/or multiple BCCs. The nonmelanoma skin cancer tumor board considered that for these patients, treatments such as surgery and radiotherapy were inappropriate owing to the patient's profile, the invasiveness of the technique, or the likelihood of a successful outcome.

All of the patients received oral vismodegib 150 mg per day until the disease progressed or they developed unacceptable toxicity. Some patients also interrupted treatment because the disease had completely resolved. Patients were followed up at monthly visits, where the progress of the lesion, tolerance, and adverse effects were recorded.

The variables analyzed for each of the patients were as follows: age and sex; location, size, type, and characteristics of the tumor; time since onset; primary or recurrent status; duration of treatment; response to treatment (complete, partial, stabilization, or none); adverse effects; and recurrences after treatment. A complete response was

Table 1 Data on Patients and Tumors Included in the Series.

Patient	Sex	Age, y	Location	Size, cm	Type of Tumor	Years Since Onset	Primary or Recurrent	Months of Treatment	Response
1	Male	73	Nasal dorsum and 4 on the trunk	From 0.5 to 5	NA	NA	Primary	5	CR
2	Female	70	Nasal dorsum	4.5 × 3.5	Infiltrating BCC	20	Primary	7	PR
3	Male	68	Scalp	14 × 11	Ulcerated infiltrating BCC	25	Recurrent	12	PR
4	Female	41	Cheek and 4 more (Gorlin syndrome)	From 2 to 20	NA	NA	Primary	18	PR
5	Female	97	Vulva	13.5×9.5	Infiltrating BCC	10	Primary	4	CR
6	Male	73	Medial canthus right eye and right cheek	From 1.5 to 3	NA	NA	Primary	6	PR
7	Male	71	Cheek and 9 more	From 1 to 7	NA	NA	Primary	15	PR
8	Male	66	Medial canthus with extension to orbit	3.5 × 2	Infiltrating BCC	15	Primary	9	CR
9	Male	84	Medial canthus with extension to orbit and eyebrow	5 × 9	Sclerodermiform BCC	>3	Primary	5	St
10	Female	93	Medial canthus and extension to orbit	3 × 3	Infiltrating BCC	24	Recurrent	14	PR
11	Male	53	Right temporal area and right orbit + lymph node infiltration	14 × 10	Ulcerating infiltrating BCC	10	Primary	8	PR
12	Female	90	Medial canthus and nose with bone involvement	9 × 3	Infiltrating BCC	20	Recurrent	17	PR
13	Male	50	Scalp with exposure of bone	8 × 8	Infiltrating BCC	15	Primary	15	CR
14	Female	59	Medial canthus	3.5×2.5	Basosquamous BCC	14	Recurrent	22	St
15	Female	50	Scalp	10 × 10	Solid and sclerodermiform BCC	11	Recurrent	12	CR
16	Male	51	Multiple BCC (more than 30) (Gorlin syndrome)	From 0.5 to 5.2	NA	NA	Primary	12	PR
17	Male	86	BCC in right preauricular area	3.5 × 2	Infiltrative BCC	6	Recurrent	7	CR
18	Male	54	Medial canthus	2 × 1.5	Adenoid BCC	4	Primary	19	CR
19	Male	76	Forehead with bone involvement and lymph node infiltration	2 × 2	Nodulocystic BCC	17	Recurrent	10	CR
20	Male	64	Medial canthus and 4 more affecting lateral canthus	From 1 to 3	NA	NA	Recurrent	18	PR
21	Female	59	Nose and left temple (4)	From 0.5 to 3	NA	NA	Primary	6	CR
22	Female	72	Medial canthus	1.5×1.4	Infiltrative BCC	14	Recurrent	17	St

Abbreviations: BCC, basal cell carcinoma; CR, complete response (all tumors in patients with multiple BCC); NA, not assessed; PR, partial response; St, stabilization.

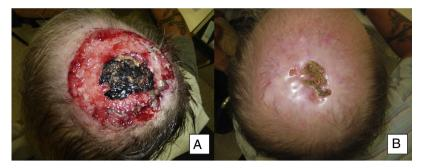

Figure 1 Man aged 50 years with infiltrating basal cell carcinoma measuring 8×8 cm on the scalp with exposed bone (A). Treatment with vismodegib led to a response during the first month. The maximum response was observed at 8 months (B). The patient has been disease-free for 13 months (patient 13 in Table 1).

defined as absence of tumor based on clinical, radiological, and/or histologic evidence. A partial response was defined as a 30% reduction in the diameter of the tumor (based on clinical or radiological findings). Stabilization was defined as not fulfilling the criteria for partial response, complete response, or progression. We defined progression as a \geq 20% increase in the initial size of the tumor.

In order to determine the time to response to vismodegib, we recorded the time of onset of the response, that is, the time between initiation of therapy and the first signs of response. We also recorded the time to maximum response, that is, the time until maximum reduction in the size of the tumor.

All data were recorded from the clinical history, biopsy bank of the pathology department, and the photographic archive of our department.

Results

We treated 22 patients: 20 with locally advanced basal cell carcinoma, and 2 with metastatic disease and lymph node involvement. The characteristics of these patients are summarized in Table 1.

The median age at initiation of treatment was 69 years; 13 patients were men and 9 women. Thirteen of the tumors evaluated were primary and 9 recurrent, with a median of 13 years (1-25 years) since onset.

Most tumors were located around the eye (12 cases). Other frequently affected sites were the scalp (5 cases), nose (3 cases), forehead (2 cases), cheek (2 cases), and vulva

(1 case). Two of the patients included in the present series were diagnosed with Gorlin syndrome (patients 4 and 16). The size of the tumors ranged from 1.5 cm to 20 cm, with a median size of 4 cm.

Treatment was administered for a mean of 11.8 months. A complete response was recorded in 9 patients (41%) (Fig. 1A and B), and a partial response was recorded in 10 patients (45%) (Fig. 2A and B, Figs. 3 and 4A-D). The disease stabilized with vismodegib in 3 cases (14%).

The median time to onset of response was 1 month (1-5 months). The median time to maximum response was 5 months (1-15 months).

Histologically, complete response was characterized by replacement of tumor tissue by dermis with abundant hyaline stroma, which was sometimes accompanied by a mild inflammatory infiltrate. Partial response was characterized by 2 tendencies: one in which the size and ulceration of the tumor was reduced, with the morphology of BCC maintained; and another, in which the tumor became metatypical, with larger and eosinophilic cells with large and pleomorphic nuclei, that is, more undifferentiated. Furthermore, in 1 case the subtype of the tumor changed from infiltrating BCC to basosquamous cell carcinoma.

Patients were followed for a mean of 38 months and a median of 21 months (3-59 months). Of the patients who achieved a complete response (9 cases), 2 (22%) experienced a recurrence (based on clinical, histological, and/or radiological findings), with a time to recurrence of 2 and 10 months (Fig. 5A and B). In our series, no patients developed squamous cell cancer on an area treated with vismodegib. Nevertheless, squamous cell cancer was observed at a site

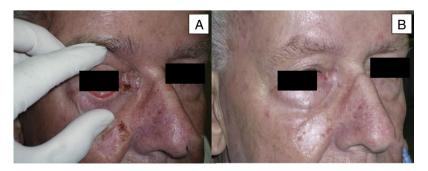

Figure 2 Man aged 73 years with sclerodermiform basal cell carcinoma measuring 3×3 cm on the medial canthus (A). A partial response was observed after 6 months of treatment (B) (patient 6 in Table 1).

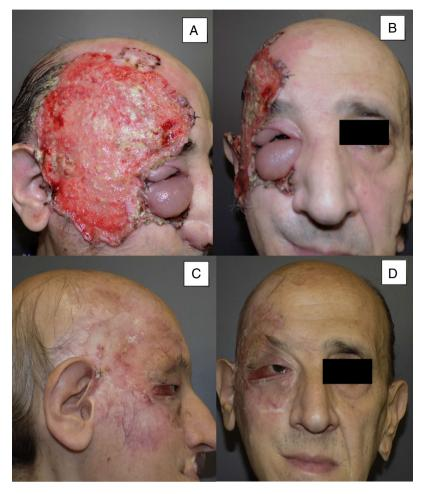

Figure 3 Man aged 53 years with an ulcerated infiltrating basal cell carcinoma measuring $14 \times 10 \, \text{cm}$ on the right temporal area and right orbit with associated palpebral edema and infiltration of lymph nodes (A and B). Clinical signs of a complete response are observed after 8 months of treatment (C and D). Nevertheless, a follow-up biopsy revealed residual tumor, and the response was classified as partial (patient 11 in Table 1).

other than that treated 3 years after completion of treatment.

As for patients with metastatic BCC, one (patient 11) achieved a partial response, with a reduction in the size of a cervical lymph node affected by the tumor, as seen on a magnetic resonance image taken 3 months after initiation of the drug. Another patient with metastatic BCC (patient 19) achieved a complete response with no new lymph node involvement according to the imaging tests ordered during follow-up (the lymph node affected in the parotid region was removed before initiation of vismodegib).

All of the patients experienced adverse effects, mainly dysgeusia, alopecia, and muscle cramps. Although these were all mild, they led to temporary interruption of treatment due to intolerance in 5 cases.

Discussion

Despite the lack of an established definition for locally advanced BCC, this is the term proposed for BCC classed as stage II by the American Joint Committee on Cancer (tumors > 2 cm and with at least 2 high-risk factors, such

as depth of invasion >2 mm, Clark level IV, perineural invasion, location in the H-zone of the face, and poor tumor differentiation). Subsequent publications, such as that of a British multidisciplinary group, support this definition and add a series of tumor-dependent factors (giant tumor size, location in the H-zone of the face, high number of tumors, histologic subtype, and possibility of curative treatment) and patient-dependent factors (age, patient's general status, diminished quality of life as a consequence of treatment, patient's opinion, and the presence of genodermatosis or major comorbidities).

This is the setting in which vismodegib appeared as a targeted therapy with the ability to selectively inhibit the molecular signaling pathway of BCC, thus offering an alternative approach to surgery or radiotherapy for the treatment of advanced BCCs.

In their pivotal ERIVANCE study, Sekulic et al. analyzed 104 patients (71 with locally advanced BCC and 33 with metastatic BCC) who received vismodegib at 150 mg per day. In this first trial, they obtained responses of 48.5% for metastatic BCC and 60.3% for locally advanced BCC. Subsequent trials were designed, such as STEVIE, with a total of 1232 patients and the main objective of monitoring drug

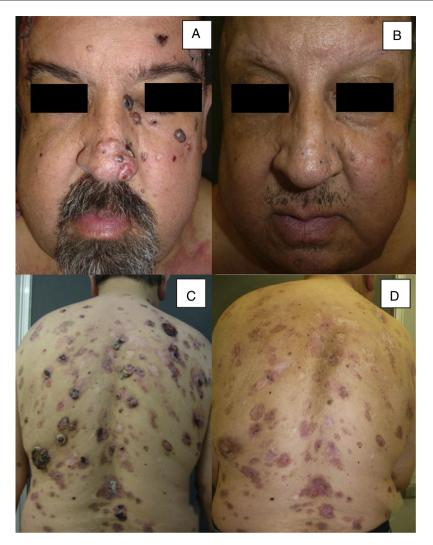

Figure 4 Man aged 51 years affected by Gorlin syndrome with multiple basal cell carcinomas (more than 30) (A and C). A partial response was achieved after 12 months of treatment (B and D) (patient 16 in Table 1).

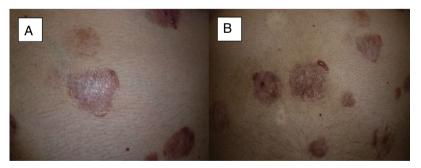

Figure 5 Recurrence at 4 months after completion of treatment. We can see that in 2 of the tumors located on the abdomen, local recurrence begins from the periphery of the tumor (A and B) (patient 16 in Table 1).

safety, and MIKIE, which included patients with multiple BCCs. The response rate in STEVIE was 68.5%, 11 and that of MIKIE ranged from 54% to 62%. 12

The rate of response to vismodegib in our series was 41% for complete response and 45% for partial response, that is, a joint response rate of 86%, which is considerably higher than that of *ERIVANCE* (60.3%), *STEVIE*

(68.5%), and MIKIE (54%-62%). Furthermore, the drug stabilized the disease in 14% of cases. We believe that this difference in response rates between our series and published trials could be due to the small number of patients in our series (n=22), compared with the 104 patients in ERIVANCE, 229 in MIKIE, and 1232 in STE-VIE.

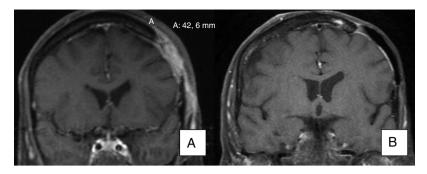

Figure 6 A) Magnetic resonance image showing invasion of bone by the tumor. B) Evidence of radiological resolution after 12 months of treatment (patient 15 in Table 1).

With respect to the time until the drug achieved its initial results, we must remember that the analysis of time to response yielded a median time to onset of response of 5 months (1-5 months) and a median time to maximum response of 5 months (1-15 months). In this case, our results are similar to those of *ERIVANCE*, in which the time to maximum reduction of the tumor was 5.5-6.7 months. Therefore, with vismodegib, our results were clearly visible at the first check-ups, and the maximum response was often reached within a few months of initiation of therapy. Such was the of case of patient 1, a 73-year-old man with multiple BCCs in whom, at his first follow-up visit (first month), all of the lesions were healing, with almost no clinical evidence of residual tumor (Table 1, patient 1).

Vismodegib is taken as a tablet at a daily dose of 150 mg. Since pregnancy is contraindicated, it is important to implement a prevention program for both men and women. Pregnancy should be avoided during treatment and for 2 months after completion of treatment in men and up to 2 years in women. Where possible, a biopsy should be performed to confirm the diagnosis, and magnetic resonance imaging should be performed to measure the subsequent radiological response. Similarly, the patient should be followed up monthly with laboratory assessment including liver and muscle function.

As for adding vismodegib to existing therapy, our experience indicates that concurrent administration reveals a synergetic effect with radiotherapy, possibly owing to its radiosensitizing effect on the tumor. Patient 15 in the present series was a 50-year-old woman with sclerodermiform BCC on the scalp measuring 10×10 cm who underwent surgery on 15 occasions because of multiple recurrences. She even underwent craniotomy with subsequent radiotherapy. She achieved a complete response after 12 months of therapy with vismodegib (Fig. 6A and B) and remains recurrence-free (disease-free interval, 17 months). The literature contains reports of similar experience with the combination of vismodegib and radiotherapy showing an excellent response with no additional adverse effects other than those of the drug itself and good tolerance by the patient. 13

Vismodegib has been reported to increase the risk of transformation to squamous cell carcinoma in BCC treated with the drug and to lead to the development of squamous cell carcinoma at other sites. Mohan et al.¹⁴ reported an increase in the risk of tumors other than BCC after

treatment with vismodegib (hazard ratio of 6.37) and in the case of squamous cell carcinoma (hazard ratio of 8.12). However, the study was widely criticized by authors such as Puig et al., 15 mainly because of its poor design (retrospective cohort study, as opposed to a case-control study, as stated in the article). Furthermore, the study included all tumors that appeared, some of which were diagnosed only 15 days after initiation of treatment. 15 As mentioned above, no patients in the present series developed squamous cell carcinoma on the area treated with vismodegib, although one did 3 years later and at another site. The most recently published articles report similar experience. In 2017, Bhutani et al. 16 reported the results of a retrospective study of 1675 patients treated with vismodegib in the STEVIE and ERIVANCE trials and concluded that treatment was not associated with development of squamous cell carcinoma. Nevertheless, during treatment, a histological change can be observed to metatypical basal cell carcinoma or even basosquamous cell carcinoma.

As for the safety and tolerability profile, many adverse events were associated with the mechanism of action of the drug. Most were grade 1 or 2.¹⁷ Almost all of the patients in the present study experienced adverse effects, the most frequent being dysgeusia, alopecia, and muscle cramps, all of which were mild. Other adverse effects observed were asthenia, anorexia, and weight loss. In 5 patients (22.7%), the adverse effects led treatment to be interrupted temporarily, since they were disabling, especially dysgeusia and ageusia. This percentage is similar to that reported in the ERIVANCE trial, in which 21.2% of patients had to interrupt treatment. 18 An important observation associated with the findings reported above is that interrupting treatment does not seem to compromise efficacy¹¹; in fact, the ERIVANCE trial allowed interruptions of up to 8 weeks, without these having any effect on the response to therapy.¹

Conclusions

Vismodegib is a safe and effective drug for the treatment of advanced BCCs, with response rates of 54%-86%. The response to vismodegib is fast (median of 1 month), and the maximum response is achieved in under 6 months (median of 5 months). None of our patients developed squamous cell cancer on the area treated with vismodegib. However, given the possibility of metatypical changes in histology, it

is advisable to follow patients carefully and to biopsy areas that seem to resist treatment. Given their high frequency, adverse effects should be taken into account, although these are usually mild.

Conflicts of Interest

B. Llombart, C. Serra-Guillén, and O. Sanmartín have been paid for talks by Hoffmann-La Roche. The remaining authors declare that they have no conflicts of interest.

References

- Sekulic A, Migden MR, Oro AE, Dirix L, Lewis KD, Hainsworth JD, et al. Efficacy and safety of vismodegib in advanced basal-cell carcinoma. N Engl J Med. 2012;366:2171-9, http://dx.doi.org/10.1056/NEJMoa1113713.
- Tejera-Vaquerizo A, Descalzo-Gallego MA, Otero-Rivas MM, Posada-García C, Rodríguez-Pazos L, Pastushenko I, et al. Incidencia y mortalidad del cáncer cutáneo en España: revisión sistemática y metaanálisis. Actas Dermosifiliogr. 2016;107:318–28, http://dx.doi.org/10.1016/j.ad.2015.12.008.
- Goldenberg G, Karagiannis T, Palmer JB, Lotya J, O'Neill C, Kisa R, et al. Incidence and prevalence of basal cell carcinoma (BCC) and locally advanced BCC (LABCC) in a large commercially insured population in the United States: A retrospective cohort study. J Am Acad Dermatol. 2016;75:957–66.e2, http://dx.doi.org/10.1016/j.jaad.2016.06.020.
- 4. Warner CL, Cockerell CJ. The new seventh edition American Joint Committee on Cancer staging of cutaneous non-melanoma skin cancer. Am J Clin Dermatol. 2011;12:147–54, http://dx.doi.org/10.2165/11539420-000000000-00000.
- McCusker M, Basset-Seguin N, Dummer R, Lewis K, Schadendorf D, Sekulic A, et al. Metastatic basal cell carcinoma: Prognosis dependent on anatomic site and spread of disease. Eur J Cancer. 2014;50:774–83, http://dx.doi.org/10.1016/j.ejca.2013.12.013.
- Ting PT, Kasper R, Arlette JP. Metastatic basal cell carcinoma: Report of two cases and literature review.
 J Cutan Med Surg. 2005;9:10–5, http://dx.doi.org/10.1177/120347540500900104.
- Tang N, Ratner D. Implementation of systemic Hedge-hog inhibitors in daily practice as neoadjuvant therapy. J Natl Compr Canc Netw. 2017;15:537-43 [accessed 21 Dec 2017]. Available at: http://www.ncbi.nlm.nih.gov/pubmed/28404762

- Ruiz-Salas V, Alegre M, López-Ferrer A, Garcés JR. Vismodegib: revisión. Actas Dermosifiliogr. 2014;105:744–51, http://dx.doi.org/10.1016/j.ad.2013.09.012.
- Lear JT, Corner C, Dziewulski P, Fife K, Ross GL, Varma S, et al. Challenges and new horizons in the management of advanced basal cell carcinoma: a UK perspective. Br J Cancer. 2014;111:1476-81, http://dx.doi.org/10.1038/bjc.2014.270.
- Khoo ABS, Ali FR, Lear JT. Defining locally advanced basal cell carcinoma and integrating smoothened inhibitors into clinical practice. Curr Opin Oncol. 2016;28:180-4, http://dx.doi.org/10.1097/CCO.00000000000000259.
- 11. Dummer R, Basset-Seguin N, Hansson J, Grob JJ, Kunstfeld R, Dréno B, et al. Impact of treatment breaks on vismodegib patient outcomes: Exploratory analysis of the STEVIE study. J Clin Oncol. 2015;33 15_suppl:9024, http://dx.doi.org/10.1200/jco.2015.33.15_suppl.9024.
- Dréno B, Kunstfeld R, Hauschild A, Fosko S, Zloty D, Labeille B, et al. Two intermittent vismodegib dosing regimens in patients with multiple basal-cell carcinomas (MIKIE): A randomised, regimen-controlled, double-blind, phase 2 trial. Lancet Oncol. 2017;18:404–12, http://dx.doi.org/10.1016/S1470-2045(17)30072-4.
- Pollom EL, Bui TT, Chang ALS, Colevas AD, Hara WY. Concurrent vismodegib and radiotherapy for recurrent, advanced basal cell carcinoma. JAMA Dermatol. 2015;151:998–1001, http://dx.doi.org/10.1001/jamadermatol.2015.0326.
- 14. Mohan SV, Chang J, Li S, Henry AS, Wood DJ, Chang ALS. Increased risk of cutaneous squamous cell carcinoma after vismodegib therapy for basal cell carcinoma. JAMA Dermatol. 2016;152:527, http://dx.doi.org/10.1001/jamadermatol.2015.4330.
- 15. Puig S, Sampogna F, Tejera-Vaquerizo A. Study on the risk of cutaneous squamous cell carcinoma after vismodegib therapy for basal cell carcinoma. JAMA Dermatol. 2016;152:1172–3, http://dx.doi.org/10.1001/jamadermatol.2016.2428.
- Bhutani T, Abrouk M, Sima CS, Sadetsky N, Hou J, Caro I, et al. Risk of cutaneous squamous cell carcinoma after treatment of basal cell carcinoma with vismodegib. J Am Acad Dermatol. 2017;77:713-8, http://dx.doi.org/10.1016/j.jaad.2017.03.038.
- 17. Basset-Séguin N, Hauschild A, Kunstfeld R, Grob J, Dréno B, Mortier L, et al. Vismodegib in patients with advanced basal cell carcinoma: Primary analysis of STEVIE, an international, open-label trial. Eur J Cancer. 2017;86:334–48, http://dx.doi.org/10.1016/j.ejca.2017.08.022.
- Sekulic A, Migden MR, Basset-Seguin N, Garbe C, Gesierich A, Lao CD, et al. Long-term safety and efficacy of vismodegib in patients with advanced basal cell carcinoma: Final update of the pivotal ERIVANCE BCC study. BMC Cancer. 2017;17:332, http://dx.doi.org/10.1186/s12885-017-3286-5.