CASE AND RESEARCH LETTERS 657

- histiocytosis syndrome (Faisalaba histiocytosis) and familial Rosai-Dorfman disease. PLoS Genet. 2010;6:e1000833.
- Liu P, Wang P, Du J, Zhang J. Successful treatment of refractory cutaneous Rosai-Dorfman disease with vincristine. J Dermatol. 2015;42:97–8.
- Kutlubay Z, Bairamov O, Sevim A, Demirkesen C, Mat MC. Rosai-Dorfman disease: A case report with nodal and cutaneous involvement and rehe literature. Am J Dermatopathol. 2014;36:353-7.
- Colmenero I, Molho-Pessach V, Torrelo A, Ziotogorski A, Requena L. Emperipolesis: An additional common histopathologic finding in H syndrome and Rosai-Dorfman disease. Am J Dermatopathol. 2012;34:315–20.
- Molho-Pessach V, Lerer I, Abeliovich D, Agha Z, Libdeh AA, Brohtilova V, et al. The H Syndrome Is Caused by Mutations in the Nucleoside Transporter hENT3. Am J Hum Genet. 2008:86:529–34.
- Wang KH, Chen WY, Liu HN, Huang CC, Lee WR, Hu CH. Cutaneous Rosai-Dorfman disease: Clinicopathological profiles,

spectrum and evolution of 21 lesions in six patients. Br J Dermatol. 2006;154:277–86.

J.M. Conde, a,* A.Y. Kim, B. R. de Miguel, C.H. Nousaria

- ^a Dermatology, Broward Health Medical Center/Nova Southeastern University College of Osteopathic Medicine, Fort Lauderdale, FL, EE.UU.
- ^b Nova Southeastern University College of Osteopathic Medicine, Fort Lauderdale, FL, EE.UU.
- ^c Celimar Central Clinic, West Bay, Islas Caimán
- * Corresponding author.

E-mail address: docmoscoso@gmail.com (J.M. Conde). 1578-2190/

© 2017 Elsevier España, S.L.U. and AEDV. Published by Elsevier España, S.L.U. All rights reserved.

Kikuchi-Fujimoto Disease with Scalp Involvement☆



Enfermedad de Kikuchi-Fujimoto con compromiso de cuero cabelludo

Dear Editor,

We report the case of a 49-year-old Peruvian woman who presented with a 5-month history of cervical lymphadenopathy and neck pain. Social, family and medical past history were noncontributory. Physical examination revealed bilateral cervical lymphadenopathy, and a 3-cm-diameter erythematous plaque on her scalp (Figure 1a). Blood tests showed neutropenia (2.2 x $10^9/L$) and positive serum antinuclear antibodies (titers 1:160). Computed tomographic scan (CTS) and 18-fluorodeoxyglucose positron emission tomography (PET) disclosed bilateral cervical lymphadenopathy with up to 2-cm enlarged lymph nodes.

Skin biopsy showed mild vacuolar change in epidermal basal cells as well as perifollicular lymphohistiocytic infiltration and caryorrhexis in the reticular dermis (Figure 1b, 1c). Immunochemical analysis revealed that the lymphoid infiltrate was predominantly CD3+, with CD8 positive cells predominating over CD4 (Figure 1d). By the other side CD68, CD163 and myeloperoxidase (MPO) immunostaining disclosed the presence of many histiocytes, and CD123 revealed that there were some plasmacytoid monocytes. Neutrophils and eosinophils were absent, and no granulomas were evidenced. Vasculitis was not a feature. Lymph node biopsy showed paracortical hyperplasia, patchy necrosis with abundant cellular debris

and profuse peripheral histiocytic cells. She was diagnosed with Kikuchi-Fujimoto disease (KFD) with cutaneous involvement.

KFD, also known as histiocytic necrotizing lymphadenitis, was first described by Kikuchi¹ and Fujimoto² in 1972. It is a benign and self-limiting disorder characterized by lymphadenopathy associated with low-grade fever and flulike symptoms. Unilateral and posterior cervical nodes are the commonest to be involved although it can present as generalized lymphadenopathy.³

The female to male ratio is more than 4:1. The predominance of reports from Japan, and the fact that many of the patients reported in Europe and the USA have been of Asian descent, may point to a racial or genetic susceptibility. Its etiology remains uncertain. A viral origin has long been suspected; however, the clinical course of the disease, the disappearance of lesions without any specific treatment, and some similarity with features of systemic lupus erythematosus (SLE) suggests the involvement of autoimmune mechanisms.³

The diagnosis is confirmed by lymph node biopsy.⁵ Involved lymph nodes characteristically demonstrate architecture partially effaced by confluent paracortical necrotic foci with abundant karyorrhectic debris, surrounded by CD68+ and MPO+ histiocytes, immunoblasts, CD8+ T-cells and CD123+ plasmacytoid dendritic cells.⁶ Neutrophils and eosinophils are absent. KFD has been classified into three histological subtypes, and is thought to progress from the proliferative type (expanded paracortex with an increase in histiocytes and plasmacytoid dendritic cells and karyorrhectic nuclear debris) to the necrotizing type (predominance of necrosis), and finally resolve into the xanthomatous type (predominance of foamy histiocytes).⁶

The skin is the most frequently affected extranodal organ, as cutaneous involvement has been reported in 16-40% of patients. Although some cases of KFD cutaneous lesions mimicking urticarial, morbilliform, rubella-like or drug-eruption-like rashes have been described, cutaneous KFD usually presents as erythematous papules and plaques, predominantly on the face, arms and upper neck. The

^{**}Please cite this article as: Combalia A, Fustà-Novell X, García-Herrera A, Ferrando J. Enfermedad de Kikuchi-Fujimoto con compromiso de cuero cabelludo. Actas Dermosifiliogr. 2018;109:657–659.

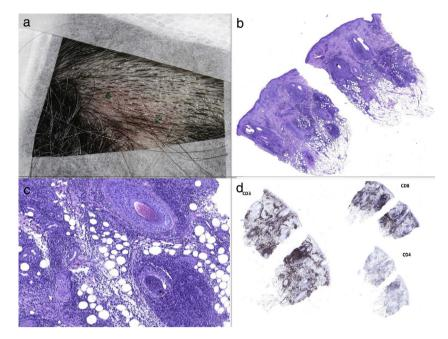

Figure 1 a) The 3-cm-diameter erythematous plaque on the scalp. b) Haematoxylin and eosin staining showed mild vacuolar change in epidermal basal cells as well as perifollicular lymphohistiocytic infiltration and caryorrhexis in the reticular dermis (40x). c) The perifollicular lymphohistiocytic infiltration in haematoxylin and eosin staining (200x). d) Immunochemical analysis revealed that the lymphoid infiltrate was predominantly CD3+, with CD8 positive cells predominating over CD4.

histopathological findings of skin biopsies might mimic those of discoid lupus erythematosus; however, karyorrhectic debris without neutrophils, and the presence of CD68 and MPO positive cells are characteristic of KFD.⁷ The skin lesions of KFD resolve after several weeks to months along with the resolution of lymphadenopathy.

Misdiagnosing KFD as lymphoma or SLE is not uncommon due to the similarity of clinical and histopathological features of these diseases. Identification of the characteristic histiocytes and abundant karyorrhectic debris instead of malignant lymphoma cells or SLE-pathognomonic haematoxylin bodies would provide the clue for the diagnosis.

As the evidence suggests, it seems that individuals with KFD are more susceptible to SLE⁸; in particular, KFD can precede, postdate or coincide with the diagnosis of SLE.⁹ Although, the relationship between SLE and KFD remains a matter of debate, regular follow-up is required because SLE may develop several years after the onset of KFD.⁸

KDF is typically self-limiting, resolving within 1 to 4 months, though a possible recurrence rate of 3 to 4% has been reported. There is no specific treatment for KFD, although analgesics, antipyretics and nonsteroidal anti-inflammatory drugs may be used to alleviate lymph node tenderness and fever. The use of corticosteroids has been recommended in severe extranodal or generalized KFD, ¹⁰ and if symptoms persist, intravenous immunoglobulins can be prescribed.

Our patient presented with leukopenia and positive antinuclear antibodies, however, she did not fulfill the American College of Rheumatology criteria for the diagnosis of SLE. She was given oral ibuprofen daily for three months, lymphadenopathies gradually diminished and the scalp plaque disappeared. After one-year follow up, only few, small and non-specific lymph nodes remain in CTS.

Kikuchi-Fujimoto disease is rare. Clinicians should be aware of this condition as early diagnosis of the disease will avoid unnecessary medical tests and will lessen concerns of the patient and their relatives.

Conflicts of Interest

The authors declare that they have no conflicts of interest.

Bibliografía

- Kikuchi M. Lymphadenitis showing focal reticulum cell hyperplasia with nuclear debris and phagocytosis: a clinicopathological study. Acta Hematol Jpn. 1972;35:379–80.
- Fujimoto Y, Kojima Y, Yamaguchi K. Cervical subacute necrotizing lymphadenitis. A new clinicopathological entity. Naika. 1972:920-7.
- Dorfman, R.F., Bery, G.J., Dorfman RF, Bery GJ. Kikuchi's histiocytic necrotizing lymphadenitis: an analysis of 108 cases with emphasis on differential diagnosis. Semin Diagn Pathol 5: 329-345.
- 4. Bosch X, Guilabert A, Miquel R, Campo E. Enigmatic Kikuchi-Fujimoto disease: A comprehensive review. Am J Clin Pathol. 2004;122:141–52.
- Kikuchi M, Takeshita M, Eimoto T, Iwasaki H, Minamishima Y, Maedo Y. Histiocytic necrotizing lymphadenitis: clinicopathologic immunologic and HLA typing study. In: Hanoaka M, Kadin ME, Mikata A, editors. Lymphoid malignancy: immunocytologic and cytogenetics. New York: Fields and Wood; 1990. p. 251–7.
- Kuo TT. Kikuchi's disease (histiocytic necrotizing lymphadenitis). A clinicopathologic study of 79 cases with an analysis of histologic subtypes, immunohistology, and DNA ploisy. Am J Surg Pathol. 1995;19:798–809.
- 7. Kim JH, Kim YB, In SI, Kim YC, Han JH. The cutaneous lesions of Kikuchi's disease; a comprehensive analysis of 16 cases based on

CASE AND RESEARCH LETTERS 659

- the clinicopathologic, immunohistochemical, and immunofluorescence studies with an emphasis on the differential diagnosis. Hum Pathol. 2010;41:1245–54.
- Kucukardali Y, Solmazgul E, Kunter E, Oncul O, Yildirim S, Kaplan M. Kikuchi-Fujimoto disease: Analysis of 244 cases. Clin Rheumatol. 2007;26:50–4.
- Santana A, Lessa B, Garlao L, Lima I, Santiago M. Kikuchi-Fujimoto's disease associated with systemic lupus erythematosus: case report and review of the literature. Clin Rheumatol. 2005;24:60-3.
- 10. Yoshioka K, Miyashita T, Nakamura T, Inoue T, Yamagami K. Treatment of histiocytic necrotizing lymphadenitis (Kikuchi's disease) with prolonged fever by a single course of methylprednisolone pulse therapy without maintenance therapy: experience with 13 cases. Intern Med. 2010;49:2267–70.

- A. Combalia, ^{a,*} X. Fustà-Novell, ^a A. García-Herrera, ^b J. Ferrando ^a
- ^a Unidad de Dermatología, Hospital Clinic de Barcelona, Barcelona, España
- ^b Unidad de Patología, Hospital Clinic de Barcelona, Barcelona, España
- * Corresponding author.

E-mail address: andreacombalia@gmail.com (A. Combalia).

1578-2190/

© 2017 Elsevier España, S.L.U. and AEDV. Published by Elsevier España, S.L.U. All rights reserved.

Facial Cutaneous Larva Migrans Acquired in Spain[☆]



Larva *migrans* cutánea facial de origen autóctono en España

To the Editor:

Cutaneous larva migrans is a parasitic disease caused by the penetration of hookworms that migrate across the epidermis. It usually occurs when the skin comes into contact with soil contaminated with animal feces containing these worms. The vast majority of larva migrans cases are imported from tropical or subtropical countries, and very few autochthonous cases have been reported in Europe. Six recent cases have been reported in Spain (in Burgos, Gipuzkoa, and Asturias). We describe what we believe is the first case of autochthonous larva migrans in the autonomous community of Cantabria in northern Spain.

A 4-year-old girl presented in early summer with a 5-day history of a pruritic, migratory cutaneous lesion in the nasal region. The girl's mother confirmed that they had not travelled outside Cantabria in the past few months but mentioned that her daughter had been in contact with sand at a local beach on several sunny days. The skin examination showed an erythematous, slightly raised, serpiginous lesion on the nasal dorsum extending into the left paranasal region (Fig. 1). In view of these characteristic findings, we established a diagnosis of larva migrans and started treatment with albendazole 400 mg/d for 3 days. The

Ancylostoma braziliense is the main parasite responsible for cutaneous larva migrans. Most hookworm species live in warm, wet climates and are therefore found more often in the digestive system of animals (mainly dogs and cats) living close to the equator.¹

Diagnosis is essentially clinical and is based on the detection of pruritic, serpiginous lesions that creep forward at one end. The larva is located approximately 1 or 2 cm ahead of the advancing lesion and biopsy samples are therefore unlikely to show parasite structures. Cutaneous larva migrans mainly affects the lower extremities and is generally more common in children than in adults. There have been very few reports of lesions involving the face.

The current case prompted us to review the literature, dating mainly from the past decade, in search of other autochthonous cases. We identified 15 cases (Table 1), none involving the face. One interesting observation is that all the recent cases were from the north of Spain.^{3,4} It is also noteworthy that over 20 autochthonous cases of larva migrans have been reported in Europe in recent years,² suggesting that the temperate ocean climate might be conducive to the biological cycle of these nematodes.

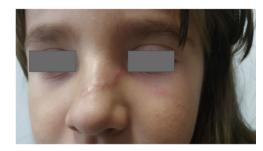

Figure 1 Erythematous, serpiginous trail caused by cutaneous larva migrans involving the nasal dorsum and left paranasal region.

lesion improved gradually and cleared completely within a week

^{*} Please cite this article as: Durán-Vian C, Vilanova-Udaniz I, Castro-Gutierrez B, González-López MA. Larva *migrans* cutánea facial de origen autóctono en España. Actas Dermosifiliogr. 2018;109:659–660.