

ACTASDermo-Sifiliográficas

Full English text available at www.actasdermo.org



CASE FOR DIAGNOSIS

Patchy Facial Hyperpigmentation*



Hiperpigmentación facial parcheada

Medical History

The patient was a 62-year-old Brazilian woman who had been resident in Spain for 3 years. She consulted for pigmented facial spots that had developed progressively over the previous 2 years. She had no past medical history of interest and stated she was not taking any medication. The lesions were asymptomatic and did not give rise to pruritus or pain.

Physical Examination

The patient's skin was phototype V of the Fitzpatrick classification. Physical examination revealed poorly defined patches of hyperpigmentation formed of palpable minute grayish papules on a brownish base bilaterally in the malar, zygomatic, temporal, and supraciliary regions. No signs of

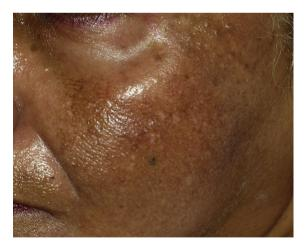

Figure 1 Clinical photograph of the patchy, granular hyperpigmentation present in the left temporal region.

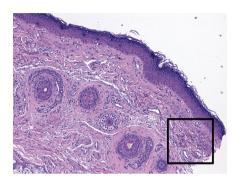

Figure 2 Hematoxylin and eosin, original magnification \times 20.

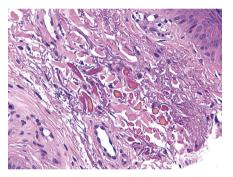

Figure 3 Hematoxylin and eosin, original magnification \times 40.

inflammation or superficial flaking were observed (Fig. 1) and no similar lesions were detected at other sites.

Histopathology

Histology of one of the lesions showed an intact epidermis and the deposition of a dark-yellow material between the collagen fibers in the superficial dermis; the accumulations of this material showed a variable morphology. The adnexa were not affected and there was no inflammatory infiltrate. No signs of melanocyte proliferation or increased melanic pigment in the basement membrane were observed and no melanophages were present in the superficial dermis (Figs. 2 and 3).

No other additional tests were requested.

What Is Your Diagnosis?

[†] Please cite this article as: Kindem S, Serra-Guillén C, Guillén C. Hiperpigmentación facial parcheada. Actas Dermosifiliogr. 2015;106:317–318.

318 CASE FOR DIAGNOSIS

Diagnosis

Hydroquinone-induced exogenous ochronosis.

Clinical course

During the diagnostic workup, the patient revealed that for more than 20 years she had been applying a hydroquinone-containing product topically to the facial area to reduce her pigmentation. She was instructed to discontinue using the product and treatment was started with topical retinoids.

Comment

The term "cutaneous ochronosis" was first used by Virchow in 1866 to describe the accumulation of homogentisic acid in the papillary dermis. However, the term was being used in reference to ochronosis secondary to an endogenous pathogenic mechanism in a hereditary disease known as alcaptonuria, in which there is an alteration of the enzyme homogentisate 1,2-dioxygenase. It was not until 1975 that Findlay described a form of ochronosis caused by the prolonged use of skin-bleaching creams containing hydroquinone; by the 1980s, this had become the main worldwide cause of exogenous ochronosis. 2

Hydroquinone-induced exogenous ochronosis develops due to the prolonged topical application of hydroquinone; onset of the condition is more closely related to the duration of administration than to the concentration of the agent. It most commonly affects phototypes IV and V, which are those in which skin-bleaching treatments are typically used. This prolonged use produces an inhibition of the enzyme homogentisate 1,2-dioxygenase, leading to an accumulation of homogentisic acid in the dermis. Clinically, patients present patches of hyperpigmented papules that resemble caviar eggs; these papules block the follicular openings. The changes are most evident in the area of the zygomatic arches and in the supraciliary region.² Early stages may only present minimal erythema with mild inflammation. The differential diagnosis should include melasma, which is much more common but does not have papular lesions or follicular plugs, and hyperpigmentation secondary to metal accumulation (pseudo-ochronosis), in which the hyperpigmentation is typically widespread and affects the sclera and mucosas.

The definitive diagnosis is made on histology, confirming the presence of ochre-colored bodies in the superficial dermis, between the collagen bundles; the epidermis and adnexa are not affected. These ochre-colored bodies can adopt different shapes, the most typical being bananashaped, as can be observed in Figure 3 in a biopsy from our patient.³ It is important to remember that these bodies are not arranged around the excretory ducts of the eccrine glands, a feature characteristic of other diseases that are associated with hyperpigmentation but that are not due to the accumulation of homogentisic acid, such as silver accumulation, known as argyria. Pseudo-ochronosis is a more common condition.⁴

Therapeutically, the first measure is to discontinue the use of hydroquinone. Numerous treatments have been described, including topical retinoids, chemical peeling with glycolic acid, and carbon dioxide laser. ⁵ Currently, the best results are achieved by treatment with the neodymium-doped yttrium aluminium garnet (Nd:YAG) laser, which fragments the ochre bodies and facilitates their phagocytosis. ⁶

Conflicts of Interest

The authors declare that they have no conflicts of interest.

References

- Díaz-Ramón JL, Aseguinolaza B, González-Hermosa MR, González-Pérez R, Catón B, Soloeta R. [Endogenous ochronosis: A case description]. Actas Dermosifiliogr. 2005;96:525–8.
- Charlín R, Barcaui CB, Kac BK, Soares DB, Rabello-Fonseca R, Azulay-Abulafia L. Hydroquinone-induced exogenous ochronosis: A report of four cases and usefulness of dermoscopy. Int J Dermatol. 2008;47:19–23.
- Martins VM, Sousa AR, Portela N de C, Tigre CA, Gonçalves LM, Castro Filho RJ. Exogenous ochronosis: Case report and literature review. An Bras Dermatol. 2012;87:633-6.
- 4. McClain CM, Kantrow SM, Abraham JL, Price J, Parker ER, Robbins JB. Localized cutaneous argyria: Two case reports and clinicopathologic review. Am J Dermatopathol. 2013;35:e115–8.
- Kanechorn-Na-Ayuthaya P, Niumphradit N, Aunhachoke K, Nakakes A, Sittiwangkul R, Srisuttiyakorn C. Effect of combination of 1064 nm Q-switched Nd: YAG and fractional carbon dioxide lasers for treating exogenous ochronosis. J Cosmet Laser Ther. 2013:15:42-5.
- Tan SK. Exogenous ochronosis successful outcome after treatment with Q-switched Nd:YAG laser. J Cosmet Laser Ther. 2013;15:274–8.
- S. Kindem,* C. Serra-Guillén, C. Guillén

Servicio de Dermatología, Instituto Valenciano de Oncología, Valencia, Spain

* Corresponding author.

E-mail address: sabrinakindemgomez@gmail.com (S. Kindem).