

ACTASDermo-Sifiliográficas

Full English text available at www.elsevier.es/ad



CASE REPORT

Disseminated Juvenile Xanthogranuloma Associated With Follicular Lymphoma in an Adult: Successful Treatment With Chemotherapy and Rituximab. A Review of the Literature*

B. Narváez-Moreno, a,* Á. Pulpillo-Ruiz, T. De Zulueta-Dorado, J. Conejo-Mira

Received 17 July 2011; accepted 10 February 2012

KEYWORDS

Juvenile xanthogranuloma; Lymphoma follicular; Non-Langerhans-cell histiocytosis Abstract Juvenile xanthogranuloma is a non-Langerhans cell histiocytosis that typically affects children, but several cases have been reported in adults, some in connection with hematologic malignancies. We present the case of a 61-year-old woman with multiple xanthogranulomas who developed a follicular lymphoma after 4 years of follow-up. After 6 months of treatment with chemotherapy and rituximab, the cutaneous lesions disappeared and the patient achieved remission from lymphoma. We highlight this case because xanthogranuloma is a rare disorder that is difficult to diagnose in adults and also because this is the first report of an association between xanthogranuloma and follicular lymphoma. Excellent response was achieved with chemotherapy and rituximab. Finally, given the possible association between xanthogranulomas and hematologic diseases, these lesions may be a cutaneous manifestation of an occult malignancy.

© 2011 Elsevier España, S.L. and AEDV. All rights reserved.

PALABRAS CLAVE

Xantogranuloma juvenil; Linfoma folicular; Histiocitosis de células no; Langerhans Xantogranuloma juvenil diseminado del adulto asociado a linfoma folicular, respuesta completa a quimioterapia y rituximab. Revisión de la literatura

Resumen El xantogranuloma juvenil (XGJ) es una histiocitosis de células no Langerhans que acontece en la edad infantil, sin embargo, se han descrito varios casos en el adulto, algunos de ellos en relación con hemopatías malignas. Presentamos el caso de una mujer de 61 años de edad con lesiones diseminadas de XGJ que a los 4 años de seguimiento desarrolló un linfoma de tipo folicular. Tras 6 meses de tratamiento con quimioterapia y rituximab se consiguió remisión del linfoma y la involución de las lesiones cutáneas. Destacamos este caso por tratarse de una entidad poco frecuente y de difícil diagnóstico en el adulto, así como por ser el primer caso asociado con linfoma folicular y que ha presentado una excelente respuesta con quimioterapia y

E-mail address: basnarmor@hotmail.com (B. Narváez-Moreno).

a Servicio de Gestión Clínica Dermatología, Hospitales Universitarios Virgen del Rocío, Seville, Spain

^b Servicio de Anatomía Patológica, Hospitales Universitarios Virgen del Rocío, Sevilla, Spain

^{*} Please cite this article as: Narváez-Moreno B, et al. Xantogranuloma juvenil diseminado del adulto asociado a lin-foma folicular, respuesta completa a quimioterapia y rituximab. Revisión de la literatura. Actas Dermosifiliogr. 2013;104:242-6

^{*} Corresponding author.

rituximab. Además, dada su posible asociación con enfermedades hematológicas, el XGJ podría representar una manifestación de una neoplasia oculta.

© 2011 Elsevier España, S.L. y AEDV. Todos los derechos reservados.

Introduction

Juvenile xanthogranuloma (JXG) is a non-Langerhans cell histiocytosis that typically affects young children. It is characterized by multiple yellowish-brown papulonodular lesions that resolve spontaneously. Histologically, these lesions are characterized by histiocytes and Touton-type multinucleated giant cells. Most of the few cases of JXG that have been reported in adults consist of solitary lesions that do not regress spontaneously. JXG has gained interest because of its possible association with oncohematologic diseases.

Case Description

The patient was a 61-year-old woman (occasional smoker) diagnosed 30 years earlier with latent tuberculosis. She had undergone curettage of the uterus to treat a uterine fibroid and had required a blood transfusion. In 2004, yellowish-brown papular lesions 3 to 5 mm in diameter began to appear on the patient's trunk. The lesions increased in number, gradually spreading across the abdomen and the proximal areas of the limbs (Fig. 1, A and B).

Histologic examination of one of the lesions revealed a diffuse infiltrate located mainly in the mid dermis that dissected collagen bundles and formed aggregates in the deep dermis. The infiltrate was composed primarily of cells with abundant cytoplasm and a histiocytic appearance, as well as multinucleated giant cells, some of which were Toutontype, mixed with occasional lymphocytes with no atypia and a few eosinophils (Figs. 2 and 3). Immunohistochemistry was positive for cells of monocyte-macrophage lineage (CD68) and negative for Langerhans cells (s-100 protein and

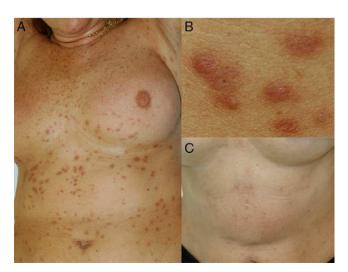

Figure 1 A, Multiple yellowish-brown papular lesions on the patient's trunk. B, Detail of the lesions. C, Hyperpigmented scars after completion of the treatment.

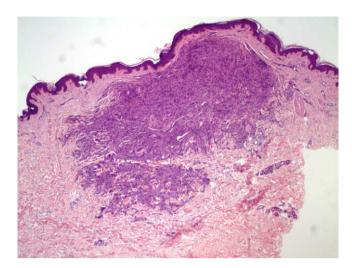

Figure 2 Diffuse infiltrate located mainly in the mid dermis that dissects collagen bundles and that forms aggregates in the deep dermis, shown at high magnification (hematoxylin-eosin, original magnification × 40).

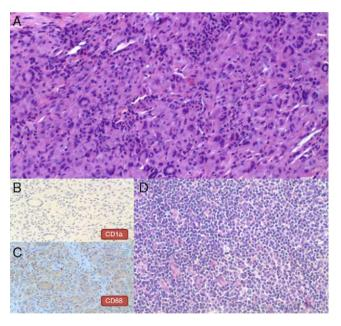

Figure 3 A, Infiltrate composed of cells with abundant cytoplasm and a histiocytic appearance, some multinucleated giant cells, lymphocytes with no atypia, and a few eosinophils (hematoxylin-eosin, original magnification \times 100). B, Immunohistochemistry showing a negative result for CD1a (original magnification \times 200). C, Immunohistochemistry showing granular positivity for CD68 in the cellular cytoplasm (original magnification \times 200). D, Histology of inguinal lymph node showing a lymphoid proliferation of centrocytes (small cleaved cells) (original magnification \times 100).

244 B. Narváez-Moreno et al.

CD1a). A diagnosis of adult-onset JXG was established. The patient began outpatient follow-up care and continued to develop clinically similar lesions. After 4 years of followup, the patient was found to have an enlarged left inguinal lymph node that was growing rapidly, with no other associated symptoms. The lymph node was excised and histology revealed a nodular lymphoproliferative process consisting of centrocytes with a germinal center phenotype (immunohistochemistry was positive for CD20, CD23, and CD10 in follicular areas, with diffuse expression of Bcl-2 and selective expression of Bcl-6 in the follicles), which indicated clonal IGH gene rearrangement (Fig. 3). The staging study revealed enlarged retroperitoneal and perivascular lymph nodes, adequate differentiation of the 3 hematopoietic cell lines, and an absence of neoplastic infiltration in the bone-marrow biopsy specimen. These findings led to a final diagnosis of well-differentiated, low-grade, stage IIIA follicular B-cell lymphoma.

The findings of a new histologic examination of a different skin lesion, performed after the lesions had increased in number, were similar to those of the first biopsy; *IGH* gene rearrangement was not detected, however, due to insufficient genetic material. The patient began treatment with monthly cycles of fludarabine (40 mg/d) and cyclophosphamide (250 mg/d) for 3 days each month followed by a single dose of rituximab (375 mg/m²); she was administered 4 cycles. She was then administered 4 cycles of a single weekly dose of rituximab (375 mg/m²). Six months after completing the treatment regimen, the patient had achieved complete remission of the malignancy and the skin

lesions had regressed, leaving depressed, hyperpigmented scars (Fig. 1C). After 2 years of follow-up, no new skin lesions have appeared and there is no evidence of hematologic recurrence.

Discussion

Adult-onset JXG was first described in 1963, since which time 125 cases have been reported, most consisting of solitary lesions. 1,2 Nevertheless, in the literature we have identified 21 cases with more than 10 disseminated lesions, with histologic findings similar to those seen in children with JXG. 1-6 Seven of the reviewed cases of adult-onset JXG were associated with hematologic malignancies³⁻⁷ (Table 1), most frequently leukemias (3 cases), 3-5 followed by lymphomas (2 cases), 3,5 monoclonal gammopathy (1 case), 6 and essential thrombocytosis (1 case).7 We did not find any cases of JXG associated with follicular lymphoma. The present case is therefore the first report of this association. In all cases in which JXG was associated with a blood dyscrasia, the patients presented multiple lesions with purely cutaneous involvement, with the exception of 1 case with periocular involvement.3 JXG developed before, concomitantly with. or after diagnosis of the hematologic malignancy, with intervals that ranged from 5 months to 9 years.

The response of the JXG and the tumor to treatment targeting the hematologic neoplasm was variable. Remission of the tumor and regression of the skin lesions occurred in only 2 cases. 6,7

Table 1 Cases of Adult-Onset Juvenile Xanthogranuloma Associated with Hematologic Malignancy.

Bibliographic Reference	Age, y/Sex	Clinical Presentation	Hematologic Disease	Temporal Relationship Between Hematologic Malignancy and JXG	Treatment	Response to Treatment
Case Presented	61/F	Multiple, disseminated	Follicular lymphoma	4 y later	Fludarabine, cyclophos- phamide, rituximab	Both
Biswas et al. ³	43/M	Ocular	B-CLL	4 y before	None	JXG, spontaneous resolution after 2
Shoo et al. ⁴	45/M	Multiple, disseminated	B-ALL	Simultaneous	No data available	No data available
Shoo et al. ⁴	74/F	Multiple, disseminated	Large B-cell lymphoma	9 y later	No data available	JXG, no response; lymphoma, remission
Larson et al. ⁶	69/M	Multiple, disseminated	CLL	3 mo before	No data available	Both
Larson et al. ⁶	76/M	Multiple, disseminated	Monoclonal gammopathy	5 mo before	No data available	No data available
Pino et al. ⁷	79/M	Multiple, disseminated	Essential thrombocytosis	1 y later	Hydroxyurea	Both
Chiou et al. ⁵	68/F	Multiple, disseminated	Adult T-cell leukemia/lymphoma	3 y later	Prednisone, chlorambucil	No response

Source: Adapted from Shoo et al.⁴ Abbreviations: B-ALL, B-cell acute lymphoblastic leukemia; B-CLL, B-cell chronic lymphocytic leukemia; F, female; JXG, juvenile xanthogranuloma; M, male.

Some studies have reported that children who have JXG and neurofibromatosis have an increased risk of developing leukemia, but doubts about this association have subsequently been raised.³ Two cases have been reported in children of JXG with disseminated cutaneous involvement associated with myeloproliferative diseases. One report described a 3-year-old boy who was diagnosed with JXG and 6 months later developed B-cell acute lymphoblastic leukemia (B-ALL).8 The patient failed to achieve remission with chemotherapy, although the skin lesions did flatten slightly. The other case was a newborn with JXG and hemophagocytic lymphohistiocytosis who developed chronic juvenile myelomonocytic leukemia. 9 Castro et al. 10 described the cases of 3 children between the ages of 8 and 13 years who presented JXG lesions in unusual locations-lymph nodes, bones, and lungs-in association with ALL. The intervals between the appearance of JXG and the onset of ALL ranged from 1 to 12 years. However, given the higher incidence of this disease in children, its self-resolving course, and reports of atypical forms of presentation, we believe that the association between JXG and blood neoplasms is weaker in children.

Regarding the etiology and pathogenesis, it has been speculated that histiocytoses develop as a result of the proliferation of a common CD34⁺ precursor cell in the bone marrow. The abnormal multiplication of these cells is caused by the action of various stimuli, including cytokines or gamma globulins produced by an underlying malignancy. 11 Moreover, it has been suggested that some cases of Langerhans cell histiocytosis associated with myeloproliferative or lymphoproliferative diseases may have a common origin in a hematopoietic precursor cell capable of dedifferentiating both into tumor cells, which leads to the neoplasm, and into cells of monocyte-dendritic lineage, which leads to histiocytosis. 12 A recent study described a case of JXG with visceral involvement (liver and spleen) in a child aged 5 years. 13 Three months after the patient was diagnosed with T-ALL, clonal biallelic rearrangement of TCR_{γ} in blasts and histiocytes was detected. In our patient, we were unable to establish a clonal relationship between the lymphoproliferative cells and the histiocytes that formed part of the skin lesions because the skin biopsy specimen contained insufficient genetic material. In the literature, we found no other cases of JXG with clonal rearrangement among either the hematologic tumor cell population or the histiocytosis. It would therefore be interesting, in future studies, to demonstrate this association in patients with both diseases. This research could be extended to other cases of blood dyscrasias associated with various types of non-Langerhans cell histiocytosis, such as xanthoma disseminatum and necrobiotic xanthogranuloma.

No treatment regimen has been shown to cure disseminated adult-onset JXG. Patients with JXG and neoplastic disease whose skin lesions improved did so in response to antineoplastic therapy. Our patient received chemotherapy with fludarabine and cyclophosphamide in combination with rituximab (an anti-CD20 monoclonal antibody that inhibits CD20+ lymphocytes). The cytostatic treatment induced apoptosis in the neoplastic cells, thereby inhibiting the production of various cytokines and other mediators that might otherwise have participated in histiocytic proliferation. Various mechanisms by which rituximab may inhibit

lymphocytes have been proposed, including modulation through the macrophage-histiocyte system, ¹⁴ which could have contributed to the resolution of JXG in our patient. Our review of the literature has revealed no previous reports of disseminated JXG being treated with rituximab, although there has been a description of complete resolution of a necrobiotic xanthogranuloma associated with lymphocytic lymphoma in a patient who followed the same treatment regimen as our patient.¹⁵

Conclusion

This is the first report in an adult of disseminated JXG associated with follicular lymphoma with an excellent response to cytostatic treatment and rituximab. This result supports the hypothesis that JXG is associated with hematologic malignancies. Not enough cases have been reported for this entity to be considered a true paraneoplastic syndrome. Nevertheless, it is advisable to follow up these patients using general physical examination and additional tests to screen for tumors—especially hematologic ones—in those patients who have numerous lesions that have appeared progressively.

Conflicts of Interest

The authors declare that they have no conflicts of interest.

References

- Navajas B, Eguino P, Trébol I, Lasa O, Gardeazábal J, Díaz-Pérez JL. Multiple adult xanthogranuloma. Actas Dermosifiliogr. 2005;96:171-4.
- Achar A, Naskar B, Mondal PC, Pal M. Multiple generalized xanthogranuloma in adult: case report and treatment. Indian J Dermatol. 2011;56:197–9.
- 3. Biswas A, Hamid B, Coupland SE, Franks A, Leonard N. Multiple periocular adult onset xanthogranulomas in a patient with chronic lymphocytic leukaemia. Eur J Dermatol. 2010;20:211–3.
- Shoo BA, Shinkai K, McCalmont TH, Fox LP. Xanthogranulomas associated with hematologic malignancy in adulthood. J Am Acad Dermatol. 2008;59:488–93.
- Chiou CC, Wang PN, Yang LC, Kuo TT, Hong HS. Disseminated xanthogranulomas associated with adult T-cell leukaemia/lymphoma: a case report and review the association of haematologic malignancies. J Eur Acad Dermatol Venereol. 2007;21:532–5.
- Larson MJ, Bandel C, Eichhorn PJ, Cruz Jr PD. Concurrent development of eruptive xanthogranulomas and hematologic malignancy: two case reports. J Am Acad Dermatol. 2004;50:976–8.
- Pino GM, Miquel FJ, Velasco M, Vilata JJ, Aliaga A. Multiple xanthogranulomas in an adult, associated with essential thrombocytosis. Br J Dermatol. 1995;132:1018–21.
- Aparicio G, Mollet J, Bartralot R, Bodet D, Heras C, Bassas P, et al. Eruptive juvenile xanthogranuloma associated with relapsing acute lymphoblastic leukemia. Pediatr Dermatol. 2008:25:487–8.
- Arachchillage DR, Carr TF, Kerr B, Hawkins K, Kelsey A, Judge M, et al. Juvenile myelomonocytic leukemia presenting with features of neonatal hemophagocytic lymphohistiocytosis and cutaneous juvenile xanthogranulomata and successfully treated

246 B. Narváez-Moreno et al.

with allogeneic hemopoietic stem cell transplant. J Pediatr Hematol Oncol. 2010;32:152-5.

- Castro EC, Blazquez C, Boyd J, Correa H, de Chadarevian JP, Felgar RE, et al. Clinicopathologic features of histiocytic lesions following ALL, with a review of the literature. Pediatr Dev Pathol. 2010;13:225–37.
- Pérez-Gala S, Torrelo A, Colmenero I, Contra T, Madero L, Zambrano A. Juvenile multiple xanthogranuloma in a patient with Langerhans cell histiocytosis. Actas Dermosifiliogr. 2006;97:594–8.
- 12. Feldman AL, Berthold F, Arceci RJ, Abramowsky C, Shehata BM, Mann KP, et al. Clonal relationship between precursor T-lymphoblastic leukaemia/lymphoma and Langerhans-cell histiocytosis. Lancet Oncol. 2005;6:435–7.
- Perez-Becker R, Szczepanowski M, Leuschner I, Janka G, Gokel M, Imschweiler T, et al. An aggressive systemic juvenile xanthogranuloma clonally related to a preceding T-cell acute lymphoblastic leukemia. Pediatr Blood Cancer. 2011;56: 859-62.
- Bezombes C, Fournié JJ, Laurent G. Direct effect of rituximab in B-cell-derived lymphoid neoplasias: mechanism, regulation, and perspectives. Mol Cancer Res. 2011; 9: 1435-42.
- 15. Naghashpour M, Setoodeh R, Moscinski L, Bergier G, McCardle T, Glass F, et al. Nonnecrobiotic necrobiotic xanthogranuloma as an initial manifestation of paraproteinemia and small lymphocytic lymphoma in a patient with Sjögren syndrome. Am J Dermatopathol. 2011; 33:855-7.