ALA patch tests were positive in only 3 of the 10 cases in which they were performed, so there is no evidence of cross-reactivity between the 2 agents despite their structural similarity.

Korshøj et al.  $^5$  determined that the frequency of sensitization to MAL in a group of 20 patients treated with at least 5 sessions of PDT was 35% compared with 1.7% in the control group (P < .0001).

A skin safety test performed in the United States showed that 52% of a group of 58 healthy volunteers became sensitized after exposure to MAL cream applied to the back under occlusion.<sup>7</sup>

The use of PDT in patients with nonsegmental Darier disease has been reported in 3 cases. 8-10 Exadaktylou et al. 8 reported 5 cases treated with ALA-PDT. All 5 developed erythema and exudation, which were interpreted as an inflammatory response to treatment. Van't Vesteinde et al. 9 described a patient treated with ALA-PDT who developed erythema, edema, and papules in areas previously unaffected by Darier disease. Avery et al. 10 reported a patient treated with MAL-PDT who showed a mild, self-limiting inflammatory response. Patch testing was not performed in any of the above cases.

The risk of sensitization to MAL may have been underestimated. Intense inflammatory reactions after PDT, commonly observed in clinical practice, are usually attributed to the mechanism of action of the drug and no patch tests are performed. It is likely that many of these reactions reflect genuine contact dermatitis, so it is advisable to perform patch testing in these cases.

In conclusion, we describe the first case of contact dermatitis to Metvix in which patch tests were performed with pure MAL. For the first time the sensitization can be unequivocally attributed to the active ingredient.

## **Acknowledgments**

Laboratorios Galderma S.A. are thanked for supplying samples of the vehicle and components of MAL cream for the patch tests.

## Papular Acantholytic Dermatosis in the Genito-Crural Region: A Localized Form of Darier Disease or Hailey-Hailey Disease?\*

Dermatosis acantolítica papular del área genitocrural: ¿forma localizada de Darier o Hailey-Hailey?

To the Editor:

Papular acantholytic dyskeratosis (PAD) is a skin condition that typically presents as multiple, small whitish papu-

## References

- Wulf HC, Philipsen P. Allergic contact dermatitis to 5aminolaevulinic acid methylester but not to 5-aminolaevulinic acid after photodynamic therapy. Br J Dermatol. 2004;150:143-5.
- Harries MJ, Street G, Gilmour E, Rhodes LE, Beck MH. Allergic contact dermatitis to methyl aminolevulinate (Metvix) cream used in photodynamic therapy. Photodermatol Photoimmunol Photomed. 2007;23:35–6.
- 3. Hohwy T, Andersen KE, Sølvsten H, Sommerlund M. Allergic contact dermatitis to methyl aminolevulinate after photodynamic therapy in 9 patients. Contact Dermatitis. 2007;57:321–3.
- 4. Jungersted JM, Dam TN, Bryld LE, Agner T. Allergic reactions to Metvix (ALA-ME). Contact Dermatitis. 2008;58:184–6.
- 5. Korshøj S, Sølvsten H, Erlandsen M, Sommerlund M. Frequency of sensitization to methyl aminolaevulinate after photodynamic therapy. Contact Dermatitis. 2009;60:320–4.
- Pastor-Nieto MA, Olivares M, Sánchez-Herreros C, Belmar P, de Eusebio E. Occupational allergic contact dermatitis from methyl aminolevulinate. Dermatitis. 2011;22:216–9.
- Prescribing information for Metvixia, adverse reactions, dermal safety Studies. 2008 [consultado 16 Sep 2011]. Available from: http://www.accessdata.fda.gov/drugsatfda\_docs/label/2008/ 021415s003lbl.pdf
- 8. Exadaktylou D, Kurwa HA, Calonje E, Barlow RJ. Treatment of Darier's disease with photodynamic therapy. Br J Dermatol. 2003;149:606–10.
- 9. Van't Westeinde SC, Sanders CJ, van Weelden H. Photodynamic therapy in a patient with Darier's disease. J Eur Acad Dermatol Venereol. 2006;20:870–2.
- Avery HL, Hughes BR, Coley C, Cooper HL. Clinical improvement in Darier's disease with photodynamic therapy. Australas J Dermatol. 2010;51:32-5.

M.A. Pastor-Nieto,\* E. Jiménez-Blázquez, C. Sánchez-Herreros, P. Belmar-Flores

Servicio de Dermatología, Hospital Universitario de Guadalajara, Guadalajara, Spain

\* Corresponding author. E-mail address: mapastornieto@gmail.com (M.A. Pastor-Nieto).

lar lesions that may coalesce into plaques; more rarely it is seen as solitary papules. Involvement of the vulva was first described by Chorzelski et al.<sup>1</sup> in 1984; this form is most frequently observed on the labia majora of middle-aged women with no familial history of the disease. Cases of PAD of the penis, anal canal, and inguinal skin folds have also been reported.<sup>2-4</sup> The condition is usually asymptomatic, although intense pruritus may develop. Histopathological changes include acantholysis with variable degrees of dyskeratosis, and direct and indirect immunofluorescence have been negative in almost all cases studied.<sup>5</sup>

We present a 58-year-old woman with no past medical history or family history of interest. She was referred to the dermatology department for pruritic lesions that had developed 2 months earlier in the genital region. She did not report any contact allergies or at-risk sexual activities. Physical examination revealed multiple, shiny whitish papules of 2 to 3 mm in diameter in a cobblestone pattern on the

<sup>†</sup> Please cite this article as: Montis-Palos MC, et al. Dermatosis acantolítica papular del área genitocrural: ¿forma localizada de Darier o Hailey-Hailey? Actas Dermosifiliogr. 2013;104:170-2.

CASE AND RESEARCH LETTERS 171

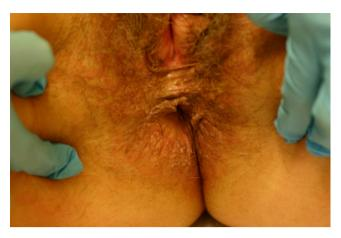

**Figure 1** Multiple, shiny whitish papules of 2 to 3 mm in diameter in a cobblestone pattern on the medial aspect of the thigh, on the labia majora, on the perineum, and in the perianal region.

medial aspect of the thigh, on the labia majora, on the perineum, and in the perianal region (Fig. 1). There were no similar lesions on other areas of the skin or mucosas and no nail changes. Laboratory tests (routine blood tests; serology for hepatitis B and C viruses, human immunodeficiency virus, and antinuclear, antibasement membrane, and antidesmoglein 1 and 3 antibodies; and cultures for bacteria and fungi) were normal or negative. Biopsy findings included mild epidermal hyperplasia with hyperkeratosis, parakeratosis, acanthosis, focal acantholysis with suprabasal clefts (Fig. 2), and dyskeratosis with corps ronds and grains (Fig. 3); a mild perivascular mononuclear inflammatory infiltrate was present in the papillary dermis. Direct immunofluorescence with immunoglobulin (Ig) M, IgG, IgA, complement components C3 and C1q, and fibrinogen antisera was negative. With a diagnosis of PAD of the genitocrural region, treatment was started with topical clobetasol, which produced an improvement in the pruritus, though the lesions persisted.

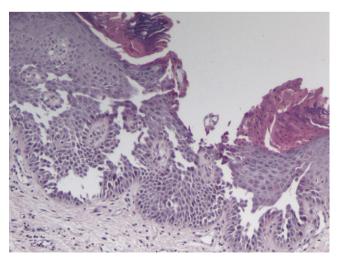

**Figure 2** Mild epidermal hyperplasia with hyperkeratosis, parakeratosis, acanthosis, and focal acantholysis with suprabasal clefts. Hematoxylin-eosin, original magnification  $\times$  40.

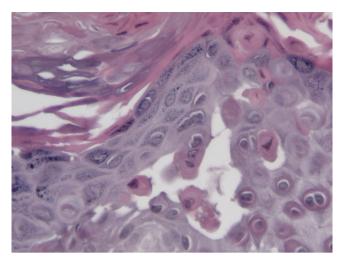

**Figure 3** Dyskeratosis with corps ronds and grains. Hematoxylin-eosin, original magnification ×63.

The main differential diagnosis of PAD is with Hailey-Hailey disease and Darier disease, which are hereditary genodermatoses in which loss of function mutations of the ATP2C1 and ATP2A2 calcium pump genes, respectively, have been reported in peripheral blood DNA samples. Darier disease, with very similar histopathological findings to those observed in our patient, usually develops in adolescence and is characterized by verrucous papules and plaques in seborrheic regions, with punctate palmoplantar keratoderma, verrucous papules on the dorsum of the hands and the feet, and characteristic nail changes. Hailey-Hailey disease can also show histological similarities with reported cases of PAD but, in contrast to Darier disease, there is a predominance of acantholysis and the dyskeratosis is very mild or absent; the disease typically presents in young adults, with painful erosions in the skin folds. Transient acantholytic dermatosis (Grover disease) should also be included in the differential diagnosis because of its histopathological similarities with PAD, although it typically presents in adults as transient confluent pruritic papules on the trunk.

The individual responses of patients with PAD to treatment with corticosteroids, topical retinoids, cryotherapy, electrocoagulation, or surgery have been reported as variable. In a recent study, laser therapy achieved lasting symptomatic improvement.

The issues we have discussed regarding the classification of PAD as a separate entity from Darier or Hailey-Hailey disease arise because there have been reports of cases of Darier and Hailey-Hailey disease localized to the genitocrural region that have been histologically similar to PAD. <sup>8,9</sup> The fact that Hailey-Hailey disease can show a variable degree of penetration and can present at different ages leads to even greater confusion. Two recent publications have reported a mutation in *ATP2C1* in 3 cases of PAD of the genitocrural area, suggesting that at least some cases of PAD could be localized variants of Hailey-Hailey disease. <sup>4,10</sup> It was not possible to perform a genetic study in our patient.

In conclusion, we believe that PAD has not yet been fully defined, and that its final characterization will require genetic study to exclude localized Darier or Hailey-Hailey 172 CASE AND RESEARCH LETTERS

disease, as there may be clinical and histopathological overlap.

## References

- Chorzelski TP, Kudejko J, Jablonska S. Is papular acantholytic dyskeratosis of the vulva a new entity? Am J Dermatopathol. 1984;6:557–60.
- 2. Van der Putte SCJ, Oey HB. Papular acantholytic dyskeratosis of the penis. Am J Dermatopathol. 1986;8:365–6.
- 3. Wakel RL, Jager RM. Focal acantholytic dyskeratosis of the anal canal. Am J Dermatopathol. 1986;4:362–3.
- Lipoff JB, Mudgil AV, Young S, Chu P, Cohen SR. Acantholytic dermatosis of the crural folds with ATP2C1 mutation is a possible variant of Hailey-Hailey disease. J Cutan Med Surg. 2009;13:151-4.
- Cooper PH. Acantholytic dermatosis localized to the vulvocrural area. J Cut Pathol. 1989;16:81–4.
- 6. Bell HK, Farrar CW, Curley RK. Papular acantholytic dyskeratosis of the vulva. Clin Exp Dermatol. 2001;26:386–8.
- 7. Dittmer CJ, Hornemann A, Rose C, Diedrich K, Thill M. Successful laser therapy of a papular acantholytic dyskeratosis of the

- vulva: case report and review of the literature. Arch Gynecol Obstet. 2010;281:723–5.
- 8. Chavarria E, Hernaz JM. Placas erosivas y verrugosas en pliegues inguinales. Actas Dermosifiliogr. 2005;96:703–5.
- Langenberg A, Berger TG, Cardelli M, Rodman OG, Estes S, Barron DR. Genital benign chronic pemphigus (Hailey-Hailey disease) presenting as condylomas. J Am Acad Dermatol. 1992;26:951-5.
- 10. Pernet C, Bessis D, Savignac M, Tron E, Guillot B, Hovnanian A. Genitoperineal popular acantholytic dyskeratosis is allelic to Hailey-Hailey disease. Br J Dermatol. 2012;167:210–2.

M.C. Montis-Palos, a.\* E. Acebo-Mariñas, B. Catón-Santarén, B. R. Soloeta-Arechavala

<sup>a</sup> Servicio de Dermatología, Hospital Santiago, Vitoria, Spain

<sup>b</sup> Servicio de Anatomía Patológica, Hospital Santiago, Vitoria, Spain

\* Corresponding author.

E-mail address: mmontis@aedv.es (M.C. Montis-Palos).