References

- Cerroni L, Wiesner T. Cutaneous lymphomas: from morphology to chip technology. Actas Dermosifiliogr. 2009;100S1: 3-17.
- Cerroni L, Gatter K, Kerl H. Skin lymphoma: the illustrated guide. 3rd ed. Wiley-Blackwell: Chichester; 2009.
- Zinzani PL, Ferreri AJ, Cerroni L. Mycosis fungoides. Crit Rev Oncol Hematol. 2008;65:172–82.
- Berti E, Alessi E, Caputo R, Gianotti R, Delia D, Vezzoni P. Reticulohistiocytoma of the dorsum. J Am Acad Dermatol. 1988;19:259-72.
- Ziemer M, Bauer H, Fluhr WJ, Kaatz M, Elsner P. Primary cutaneous follicle center lymphoma –Crosti lymphoma. Am J Clin Dermatol. 2008;9:133–6.
- Gallardo F, Pujol RM. Diagnóstico y tratamiento de los linfomas cutáneos primarios de células B. Actas Dermosifiliogr. 2004;95:537–47.

- 7. Senff NJ, Noordijk EM, Kim YH, Bagot M, Berti E, Cerroni L, et al., European Organization for Research and Treatment of Cancer; International Society for Cutaneous Lymphoma. European Organization for Research and Treatment of Cancer and International Society for Cutaneous Lymphoma consensus recommendations for the management of cutaneous B-cell lymphomas. Blood. 2008;112:1600-9.
- L. Morell, a,* J. Bassas-Vila, J.L. Mate, b I. Bielsaa
- ^a Servicio de Dermatología, Hospital Universitari Germans Trias i Pujol, Badalona, Barcelona, Spain
- ^b Servicio de Anatomía Patológica, Hospital Universitari Germans Trias i Pujol, Badalona, Barcelona, Spain
- * Corresponding author.

E-mail address: laiamorell@hotmail.com (L. Morell).

http://dx.doi.org/10.1016/j.adengl.2012.09.006

The Perimeter Technique in the Surgical Treatment of Lentigo Maligna and Lentigo Maligna Melanoma*

Técnica de delimitación del perímetro en el tratamiento quirúrgico del lentigo maligno y el lentigo maligno melanoma

To the Editor:

The treatment of choice for lentigo maligna (LM) and for lentigo maligna melanoma (LMM) is still complete excision of the tumor with adequate surgical margins. Conventionally, surgical margins of 0.5 cm for LM and of 1 cm for thin LMM with a Breslow depth < 1 mm have been recommended. However, numerous reports have demonstrated the need for wider margins, as the subclinical extension of the melanocytic dysplasia in LM can be greater than predicted. Techniques with 3-dimensional histological control of the margins have been found to be better than conventional surgery as they are followed by fewer recurrences. Since 2008, the National Comprehensive Cancer Network recommends the use of these techniques whenever possible.

Our first patient was an 84-year-old woman who presented an irregularly pigmented lesion of 2.5 cm that had been present for 4 years on her left cheek; biopsy confirmed LM. The so-called spaghetti technique (initial delimitation of the perimeter of the lesion) (Fig. 1) was chosen. This technique consists of the excision of a strip of tissue with a breadth of about 3 mm around the perimeter of the lesion; the wound is then sutured and the patient can go home with a closed wound to await the histology report (Fig. 2). The specimen is fixed in formol by sectors and marked so that

the pathologist can process it as usual and take vertical sections after embedding the tissue in paraffin. If necessary, based on findings, the surgical margins can be enlarged until free margins are achieved. Complete excision of the lesion is then performed, with closure of the defect using a flap if indicated. In this patient, free margins were achieved with excision of the first strip of tissue and complete excision of the lesion could be performed the following week.

Our second patient was a 69-year-old man with a 2-cm LM on the forehead. In this case, a polygonal excision was designed to match the outline of the lesion and the skinfolds of the forehead (Fig. 3). It was necessary to extend the margin in the superior zone in a second operation (Fig. 3B). Complete excision of the lesion and closure of the defect was performed 20 days after the first operation.

The spaghetti technique is not new, but rather the further development of an idea proposed by Johnson in 1997 and that envisaged a different strategy in the treatment of LM. First the surgical margins of the LM are established, as if the lesion was a picture and we are drawing its frame. Next,

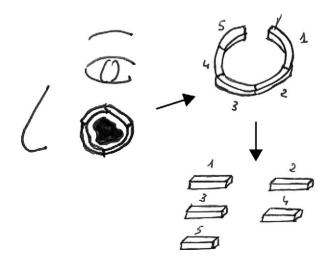

Figure 1 Technique to establish the perimeter of the lesion and allow histological study of the specimen by sectors.

^{*} Please cite this article as: García Bracamonte B, Palencia-Pérez SI, Petiti G, Vanaclocha-Sebastián F. Técnica de delimitación del perímetro en el tratamiento quirúrgico del lentigo maligno y el lentigo maligno melanoma. Actas Dermosifiliogr.2012;103:748-750.

CASES AND RESEARCH LETTERS 749

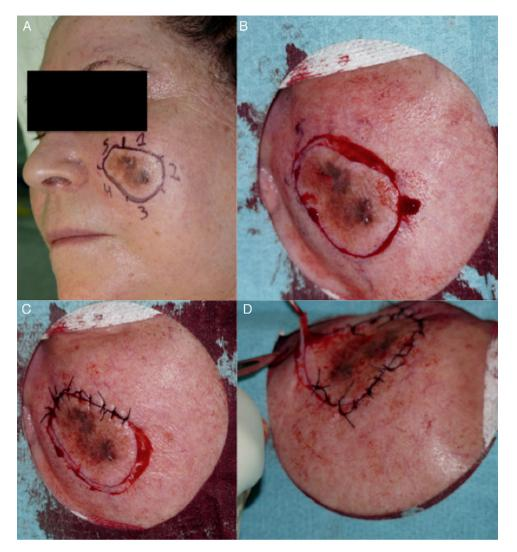

Figure 2 A-D, Excision of a strip of skin around the lesion, by sectors, and suture of the defect.

the lesion is then removed with full assurance that excision is complete. The initial proposal involved a square or polygonal excision to facilitate the cutting and orientation of the surgical specimen, but depending on the site of the lesion, rounded or polygonal forms are now possible with the use of photographs or marker sutures to indicate the orienta-

tion of the specimen.⁷⁻⁹ It is a simple technique that can be performed by any dermatologist.

Mohs micrographic surgery and other techniques of sequential (stepped) excision with the examination of sections taken from the fresh or paraffin-embedded specimen are of proven efficacy^{1,3,4,10} but are only performed in

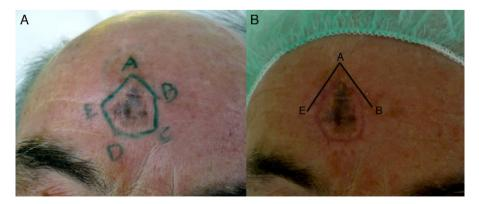

Figure 3 A, Design of a pentagonal strip of skin to be excised and analyzed. B, Appearance of the lesion at 10 days, prior to a second operation to locate the superior margin of the lesion.

specialized centers. In Mohs micrographic surgery, the interpretation of the frozen sections by the pathologist can be very difficult and occasionally the wound must be left open while waiting for the results of examining paraffinembedded sections.

The technique described in this paper, in which the initial step is to locate the margins, can be very useful in treatment centers where Mohs micrographic surgery is not available or in certain circumstances, such as recurrent tumors with poorly defined borders, older patients or patients living at a distance from the hospital, and lesions whose size means that a flap will be required to close the defect, thereby distorting the margins. The spaghetti technique has several advantages. Routine pathology processing systems can be used and the dermatologist needs no special training. No wounds are left open (meaning that the patient can be discharged without the need for special measures), and there is time to design the reconstruction technique according to the histological findings and the size of the defect, both of which will be known before the final procedure. One of the limitations of this technique is that foci of invasive malignant melanoma cells may be present within the LM, and the excision must therefore reach a deep plane. Another problem is that the complete excision of the lesion will be delayed by days or weeks, and the reason for this must be explained to the patient.

References

- Bosbous MW, Dzwierzynski WW, Neuburg M. Staged excision of lentigo maligna and lentigo maligna melanoma: a 10-year experience. Plast Reconstr Surg. 2009;124:1947–55.
- Huilgol SC, Selva D, Chen C, Hill DC, James CL, Gramp A, et al. Surgical margins for lentigo maligna and lentigo maligna melanoma. The technique of mapped serial excision. Arch Dermatol. 2004;140:1087–92.
- Hazan C, Dusza SW, Delgado R, Busam KJ, Halpern AC, Nehal KS. Staged excision for lentigo maligna and lentigo maligna

- melanoma: A retrospective analysis of 117 cases. J Am Acad Dermatol. 2008;58:142–8.
- Bub JL, Berg D, Slee A, Odland PB. Management of lentigo maligna and lentigo maligna melanoma with staged excision. A 5-year follow-up. Arch Dermatol. 2004;140: 552-8.
- Moehrle M, Dietz K, Garbe C, Breuninger H. Conventional histology vs. three-dimensional histology in lentigo maligna melanoma. BJM. 2006;154:453-9.
- Johnson TM, Headington JT, Baker SR, Lowe L. Usefulness of the staged excisión for lentigo maligna and lentigo maligna melanoma: the Square procedure. J Am Acad Dermatol. 1997;37:758-64.
- 7. Mahoney MH, Joseph M, Temple CLF. The perimeter technique for lentigo maligna: an alternative to mohs micrographic surgery. J Surg Oncol. 2005;91:120–5.
- Möller MG, Pappas-Politis E, Zager JS, Santiago LA, Yu D, Prakash A, et al. Surgical management of melanoma-in situ using a staged marginal and central excision technique. Ann Surg Oncol. 2009:152:1526–36.
- Gaudy-Marqueste C, Perchenet AS, Taséi AM, Madjlessi N, Magalon G, Richard MA, et al. The spaghetti technique: an alternative to mohs surgery or staged surgery for problematic lentiginous melanoma (lentigo maligna and acral lentiginous melanoma). J Am Acad Dermatol. 2011;64:113–8.
- Temple CLF, Arlette JP. Mohs micrographic surgery in the treatment of lentigo maligna and melanoma. J Surg Oncol. 2006:94:287–92.
- B. García Bracamonte,* S.I. Palencia-Pérez, G. Petiti, F. Vanaclocha-Sebastián

Servicio de Dermatología, Hospital Universitario 12 de Octubre, Madrid, Spain

* Corresponding author. *E-mail address*: beagarcia50@hotmail.com (B. García Bracamonte).

http://dx.doi.org/10.1016/j.adengl.2012.09.012

Contact Urticaria Induced by Hydrolyzed Wheat Protein in Cosmetic Cream*

Urticaria de contacto a proteína hidrolizada de trigo contenida en crema cosmética

To the Editor:

Wheat flour proteins are composed of a complex mix of soluble proteins (albumin and globulin) and insoluble structural proteins. The latter are divided into gliadins, which are monomeric, and glutenins, which are polymeric. Gluten is composed of both these types of protein and is widely used in both modified and unmodified forms in industry. The most important modification of gluten is hydrolysis.¹

Hydrolyzed wheat protein is used in cosmetic products for its hydrating properties.² Cosmetics containing this protein can lead to infrequent—but occasionally severe—allergic reactions, and both urticaria^{1,3-7} and allergic contact eczema^{2,8-10} have been reported.

Cutaneous contact reactions to proteins are clinically relevant disorders of which the dermatologist should be aware, since, in some cases, they can indicate occupational disease, especially in individuals who handle food.¹¹

A 23-year-old man with no history of atopy was referred from the allergology department with a rash that started immediately after application of Contrôle-Jeunesse face cream (Kiotis). The rash involved highly pruritic wheals affecting the face and neck accompanied by bilateral palpebral edema (Fig. 1). Labial edema and systemic symptoms did not develop. He attended the emergency department, where he was prescribed oral cetirizine (10 mg); symptoms resolved completely in 24 hours. The patient reported having experienced a similar reaction the previous summer after using a house brand sunscreen, although he did not

^{*} Please cite this article as: Barrientos N, Vázquez S, Domínguez JD. Urticaria de contacto a protein hidrolizada de trigo contenida en crema cosmética. Actas Dermosifiliogr.2012;103:750-752.