treatment. The effect of PDL could be explained by its selective action on the telangiectatic component of the lesion, leading to destruction of the vessels that nourish the sebaceous hyperplasia. This treatment was recently described with in vivo confocal microscopy imaging before and after treatment with PDL, showing that a few minutes after application of the beam the vessels surrounding the sebaceous duct were replaced by amorphous and coagulated material.⁷

In conclusion, PDL is a fast, painless, well-tolerated, and safe therapeutic option for the treatment of MSH.

References

- Engel F, Ellero B, Woehl-Jaegle ML, Cribier B. Diffuse sebaceous hyperplasia of the face induced by cyclosporine. Ann Dermatol Venereol. 2005;132:342–5.
- Richey DF. Aminolevulinic acid photodynamic therapy for sebaceous gland hyperplasia. Dermatol Clin. 2007;25: 59–65.
- 3. Perret CM, McGregor J, Barlow RJ, Karran P, Proby C, Harwood CA. Topical Photodynamic Therapy with Methyl Aminolevunilate

to treat sebaceous hyperplasia in an organ transplant recipient. Arch Dermatol. 2006;142:781–2.

- Boixeda P, Calvo M, Bagazgoitia L. Recientes avances en láser y otras tecnologías. Actas Dermatosifiliogr. 2008;99:262–8.
- Schönermark MP, Schmidt C, Raulin C. Treatment of sebaceous gland hyperplasia with the pulsed dye laser. Lasers Surg Med. 1997;21:313–6.
- Schönermark MP, Rauling C. Treatment of xanthelasma palpebrarum with the pulsed dye laser. Lasers Surg Med. 1996;19:336–9.
- Aghassi D, González E, Anderson R, Rajadhyaksha M, González S. Elucidating the pulsed dye laser treatment of sebaceous hyperplasia in vivo with real time confocal scanning laser microscopy. J Am Acad Dermatol. 2000;43:49–53.

M.T. Truchuelo,* I. Allende, F.M. Almazán-Fernández, P. Boixeda

Departamento de Dermatología, Hospital Universitario Ramón y Cajal, Madrid, Spain

* Corresponding author.

E-mail address: maytetd@yahoo.es (M.T. Truchuelo).

Concomitant Dermatitis Herpetiformis and Plaque Psoriasis: Possible Skin Manifestations of Celiac disease*

Coexistencia de dermatitis herpetiforme y psoriasis en placas, ¿dos manifestaciones cutáneas de la enfermedad celiaca?

To the Editor:

Immune-mediated skin diseases are triggered by a complex interaction between individual genetic susceptibility and environmental factors. Genetic and epidemiologic data from numerous sources suggest a link between diseases that appear to have little in common, such as Crohn disease, ulcerative colitis, lichen planus, dermatitis herpetiformis, and psoriasis. One possible association that has been identified is that between psoriasis and dermatitis herpetiformis. The association is supported by the fact that both diseases share genetic polymorphisms in several immunoregulatory genes, and that patients with psoriasis have a higher prevalence of celiac disease than the general population (4.34% vs 1%-2%).¹

A 50-year-old man, with mild plaque psoriasis on his elbows and knees for over 20 years but no other relevant past medical history, consulted for the progressive appearance of intensely pruritic bullous lesions around the psoriatic plaques on the extensor surfaces of his arms and legs in the previous months. Examination revealed small, symmetrically distributed, morphologically identical blisters on an erythematous base; the blisters measured 3 to 7 mm in diameter and contained a clear fluid (Fig. 1). The patient reported no other symptoms related to other body systems. The rest of the skin examination was unremarkable. Hematoxylin-eosin staining of a biopsy specimen from 1 of the blisters showed numerous neutrophilic infiltrates in the dermal papillae and a blister at the dermoepidermal junction. Direct immunofluorescence study of healthy perilesional skin revealed granular deposits of immunoglobulin (Ig) A in the papillary dermis (Fig. 2), and biopsy of a plaque from 1 of the elbows confirmed the diagnosis of psoriasis (Fig. 3). Laboratory tests detected anti-tissue transglutaminase antibodies at a titer of over 100; the results were negative for antiendomysial and anti-gliadin antibodies. The rest of the results, including glucose-6phosphate dehydrogenase levels, were normal or negative. The patient was diagnosed with concomitant dermatitis herpetiformis and plaque psoriasis. Biopsy of the small intestine confirmed the diagnosis of celiac disease. The patient was started on a gluten-free diet and oral sulfone at a dose of 100 mg/day. Three months later, the bullous lesions had disappeared completely and the psoriasis score, assessed using the Psoriasis Area and Severity Index, had improved from 3 to 1.

The coexistence of plaque psoriasis lesions and dermatitis herpetiformis is rare and has only been described in anecdotal reports. Numerous authors, however, believe that there is an association between psoriasis and celiac disease. It has been observed, for example, that over 16% of patients with psoriasis have IgG and IgA anti-gliadin antibodies, IgA antitransglutaminase antibodies, and IgA antiendomysial antibodies.² Other studies have demonstrated improvements in psoriatic lesions in patients who followed a

^{*} Please cite this article as: Agusti-Mejias A, et al. Coexistencia de dermatitis herpetiforme y psoriasis en placas, ¿dos manifestaciones cutáneas de la enfermedad celiaca? Actas Dermosifiliogr.2011;102:471-473.

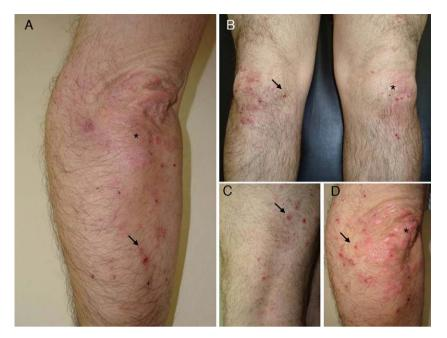

Figure 1 Psoriatic plaques (asterisks) and multiple excoriated vesicles (arrows). The lesions are spread over the extensor surfaces of the legs and arms. A, Right elbow. B, Knees. C, Detail of right knee. D, Detail of right elbow.

gluten-free diet, with no additional pharmacologic treatment, for 3 to 6 months.³ The same patients experienced flare-ups when gluten was reintroduced to their diet. It is noteworthy that in the same study, there was no improvement in psoriasis in patients who followed the gluten-free diet but who did not have celiac disease-associated antibodies. Based on these observations,² several authors recommend screening for celiac disease in patients with psoriasis.⁴ Psoriasis has also been associated with other IgA-mediated autoimmune diseases, namely, linear IgA pemphigus, IgA necrotic renal glomerular vasculitis, and IgA nephropathy.⁵ One of the most interesting recent genetic findings is the increased frequency of the Igheavy-chain HS1,2-A enhancer *2 allele in patients with dermatitis herpetiformis, plaque psoriasis, and psoriatic arthritis, suggesting a differential immune response induction in patients with psoriasis compared to the general population.⁶ There have also been reports of other common genetic factors (polymorphisms in the interleukin-23 receptor gene and class II human leukocyte antigen haplotypes) that

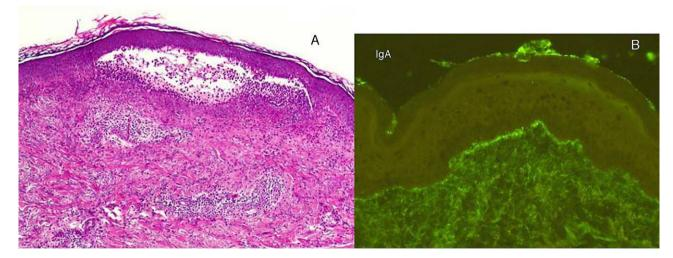

Figure 2 A, Histology of a bullous lesion showing numerous neutrophilic infiltrates in the dermal papillae and a blister at the dermoepidermal junction (hematoxylin-eosin, original magnification x20); these 2 findings are suggestive of dermatitis herpetiformis. B, Direct immunofluorescence study of healthy perilesional skin showing granular immunoglobulin A deposits in the papillary dermis; this finding is also characteristic of dermatitis herpetiformis.

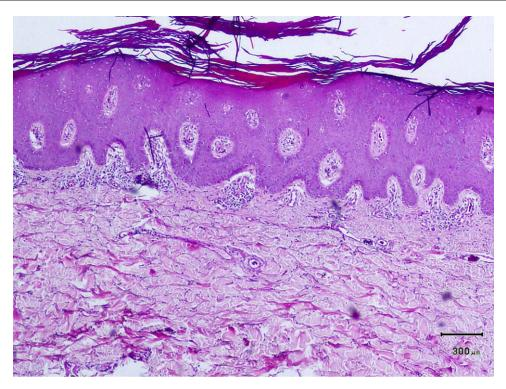

Figure 3 Histology of a biopsy specimen from a psoriatic plaque on 1 of the elbows shows epidermal acanthosis, hyperkeratosis with parakeratosis, and perivascular and interstitial inflammatory infiltrates (hematoxylin-eosin, original magnification x10).

are thought to predispose to an excessive or poorly regulated immune response and a chronic proinflammatory state.⁷⁻⁹

Taken together, the above data support the existence of a common underlying immune disorder involving IgA dysregulation in these skin diseases. The mechanisms involved, however, are not clear.

According to several authors, however, the concomitant presence of psoriasis and celiac disease (and hence dermatitis herpetiformis) is probably fortuitous due to the high prevalence of both diseases in the general population. Because most of the data supporting a possible association between celiac disease and psoriasis are derived from isolated cases, it is not possible to claim a conclusive association between the diseases. Nonetheless, the improvement seen in our patient, and in similar patients, following the adequate management of celiac disease suggests that controlled studies should be performed to investigate the true nature of the association between celiac disease and psoriasis.

References

- Ojetti V, Aguilar-Sánchez J, Guerriero C, Fossati B, Capizzi R, De Simone C, et al. High prevalence of celiac disease in psoriasis. Am J Gastroenterol. 2003;98:2574–5.
- Woo WK, McMillan SA, Watson RG, McCluggage WG, Sloan JM, Mc Millan JC. Coeliac disease-associated antibodies correlate with psoriasis activity. Br J Dermatol. 2004;151:891–4.
- Michaelsson G, Ahs S, Hammarstrom I, Lundin IP, Hagforsen E. Gluten-free diet in psoriasis patients with antibodies to gliadin results in decreased expression of tissue transglutami-

nase and fewer Ki67+ cells in the dermis. Acta Derm Venereol. 2003;83:425–9.

- Abenavoli L, Leggio L, Gasbarrini G, Addolorato G. Celiac disease and skin: psoriasis association. World J Gastroenterol. 2007;13:2138–9.
- Lapeyre H, Courville P, Francois A, Musette P, Le Roy F, Joly P. IgA necrotic renal glomerular vasculitis in pustular psoriasis. Ann Dermatol Venereol. 2006;133:472–3.
- Cianci R, Giambra V, Mattioli C, Esposito M, Cammarota G, Scibilia G, et al. Increased frequency of Ig heavy-chain HS1,2-A enhancer *2 allele in dermatitis herpetiformis, plaque psoriasis, and psoriatic arthritis. J Invest Dermatol. 2008;128:1920–4.
- Einarsdottir E, Koskinen LL, Dukes E, Kainu K, Suomela S, Lappalainen M, et al. IL23R in the Swedish, Finnish, Hungarian and Italian populations: association with IBD and psoriasis, and linkage to celiac disease. BMC Med Genet. 2009;10:8.
- Wandstrat A, Wakeland E. The genetics of complex autoimmune diseases: non-MHC susceptibility genes. Nat Immunol. 2001;2:802–9.
- 9. Puig-Sanz L. Psoriasis, a systemic disease? Actas Dermosifiliogr. 2007;98:396–402.
- A. Agusti-Mejias,^{a,*} F. Messeguer,^b R. García-Ruiz,^a
- B. de Unamuno,^a A. Pérez-Ferriols,^a J.L. Sánchez-Carazo,^a V. Alegre de Miguel^a

 ^a Servicio de Dermatología, Consorcio Hospital General Universitario de Valencia, Valencia, Spain
^b Servicio de Dermatología, Instituto Valenciano de Oncología, Valencia, Spain

* Corresponding author.

E-mail address: annaagusti@comv.es (A. Agusti-Mejias).