CASE AND RESEARCH LETTERS

- Makker R, Ramesh V. On the diagnosis of facial granulomatous dermatoses of obscure origin. International Journal of Dermatology. 2005;44:606-9.
- Helm KF, Menz J, Gibson LE, Dicken CH. A clinical and histopathologic study of granulomatous rosacea. J Am Acad Dermatol. 1991;25:1038-43.
- Cribier B, Lieber-Mbomeyo A, Lipsker D. Clinical and histological study of a case of facial Afro-Caribbean childhood eruption (FACE). Ann Dermatol Venereol. 2008;125:663-7.
- 11. Misago N, Nakafusa J, Narisawa Y. Childhood granulomatous periorificial dermatitis: lupus miliaris disseminatus faciei in children? J Eur Acad Dermatol. 2005;19:470-3.
- Marchell R, Thiers B, Judson M. Sarcoidosis. In: Wolff K, Godsmith L, Katz S, Gilchrest B, Paller A, Leffell D.

Fitzpatrick's Dermatology in general medicine. McGraw Hill; 2008. p. 1484-92.

V. Monsálvez, a,* R. Chico, a A. Ballen, b and C. Postigoa

^aServicio de Dermatología, Hospital 12 de Octubre, Madrid, Spain

^bServicio de Anatomía Patológica, Hospital 12 de Octubre, Madrid, Spain

*Corresponding author.

E-mail address: monsalvezhonrubia@hotmail.com (V. Monsálvez).

Linear Basal Cell Carcinoma Carcinoma basocelular lineal

To the Editor:

Linear basal cell carcinoma was first described by Lewis¹ in 1985 as a rare morphological variant of basal cell carcinoma. Since that time, 35 cases have been reported in the literature. The most common site is the periocular region.^{2,3}

We report a new case of linear basal cell carcinoma, in which the clinical diagnosis was based on physical examination and dermoscopy and was confirmed by histological study. We review the current literature on linear basal cell carcinoma and discuss its principal features.

The patient, a 42-year-old woman, came to our department for a slowly enlarging, linear pigmented lesion that had appeared one year earlier on the right lower eyelid. She had skin phototype IV. There was no history of trauma or of a previous lesion at that site.

On physical examination there was a linear pigmented lesion measuring 1.5×0.4 cm. The lesions had a pearly border and central scarring (Figure 1).

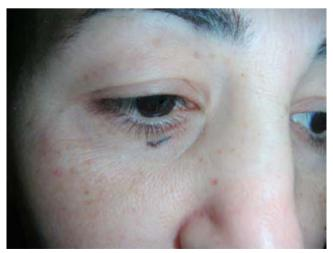

Figure 1 Linear pigmented lesion on the right lower eyelid.

Dermoscopy revealed the absence of a pigmented network pattern and the presence of a specific BCC dermoscopy pattern: multiple blue-gray ovoid nests, arborizing telangiectatic vessels with a feathery appearance, and slight ulceration (Figure 2). The diagnosis of BCC was confirmed by histological study of a punch biopsy (Figure 3A).

The lesion was removed by simple excision, with primary closure of the wound. The surgical margins were free of tumor cells (Figure 3B). Pigmentation was present in the tumor and in the stroma (Figure 3C). After 4 years of follow-up there has been no recurrence.

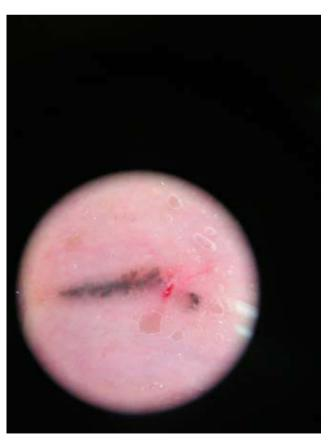

Figure 2 Dermoscopic aspect.

CASE AND RESEARCH LETTERS 649

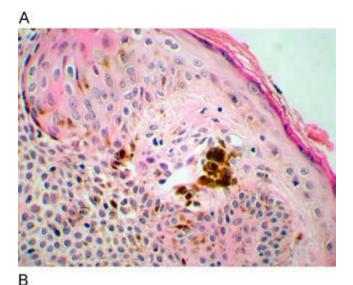

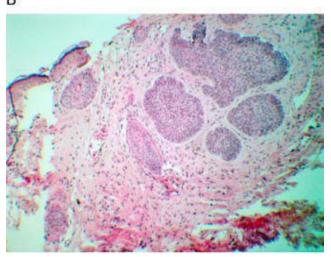

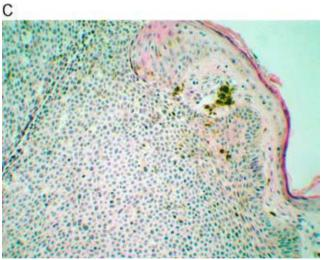

Figure 3 A, Superficial and pigmented basal cell carcinoma (hematoxylin-eosin, original magnification ×400). B, Nodular basal cell carcinoma (hematoxylin-eosin, original magnification ×250). C, Pigmentation in the tumor and in the stoma of the basal cell carcinoma (hematoxylin-eosin, original magnification ×400).

In 1985, Lewis¹ reported a new clinical subtype of basal cell carcinoma in a patient with a 20 mm linear pigmented lesion on the left cheek. Five years later he reported a further 4 cases.⁴ Since then, 33 cases of linear basal cell carcinoma have been reported as a distinct morphological entity.³,⁵ In 2007, Pardavilla et al.³ reported 2 more patients with this lesion, bringing the total to 35. We report a new case of linear basal cell carcinoma.

Some authors believe that linear basal cell carcinoma has specific clinical and histological features and can be regarded as a distinct entity. Mavrikakis et al.⁵ more objectively define linear BCC as a lesion that appears to extend preferentially in one direction, resulting in a lesion with relatively straight borders and with a length much greater than the width (ratio of 3:1). Histologically, it may vary from a predominantly nodular to an aggressive subtype.

Linear basal cell carcinoma occurs in equal proportions in men and women, in an age range from 40 to 87 years, though more than 92% of patients were aged over 60 years. The periocular area was the site most commonly affected (17 of the 35 cases), with the majority occurring on the cheek or lower eyelid (as in our case). The second most common site was the neck, followed by the trunk, lower face, and inguinal skin fold. 2.5

Some of the mechanisms that have been suggested to explain this mode of growth include limitation of lateral spread of the lesion by dermal fibrosis or interactions of the stroma with the Langer lines.³ Other authors have speculated on the possibility of a Koebner phenomenon, based on its linear patterns and the fact that these tumors are oriented along the tension lines of the skin. However, there were only 3 patients with a history of trauma among the 35 cases reported. The Koebner phenomenon cannot be implicated in our case as there was no history of trauma.

Scott and Menzies⁷ described the dermoscopic features of pigmented basal cell carcinoma. They stated that the diagnosis of a pigmented BCC required absence of the negative feature of a pigmented network and the presence of one or more of the following 6 positive features: large, blue-gray ovoid nests; multiple blue-gray globules; maple leaf-like areas; spoke wheel areas; ulceration; and arborizing "tree-like" vessels. In our case there were 3 positive features and the negative element was absent. The feather-like images were a new finding in this linear basal cell carcinoma and we would suggest that this could be included in the dermoscopic diagnosis of linear BCC.

The most common histological subtype among the 35 reported cases was nodular basal cell carcinoma, followed by the pigmented subtype. Of the 17 cases in the periocular region, only 2 cases were pigmented. Pigmented BCCs are common in individuals with skin phototype IV, which was also our patient's skin type. Tunisia has a climate that predisposes to prolonged exposure to the sun, and this could therefore also have played a role.

Linear BCC can also be seen in linear unilateral basalcell nevus syndrome with comedones. This extremely rare disease, which is characterized by the unilateral distribution of basal-cell carcinomas, comedones, epidermoid cysts, and areas of stria-like atrophy, is believed to be distinct from the nevoid basal-cell carcinoma syndrome.⁸ 650 CASE AND RESEARCH LETTERS

Orientation along the tension lines of the skin allows technically simple excision (as in this case), and the healing and cosmetic results are good. The presence of the tumor along the relaxed tension lines, subclinical spread, and aggressive tumor behavior have been reported, and it is therefore suggested that margin-controlled excision should be considered for linear BCC.

In some cases, Mohs surgery is the second surgical option. However, some authors consider this technique to be the treatment of choice.^{5,6}

Linear basal cell carcinoma is an uncommon morphological variant that requires clinical recognition and adequate treatment. Our patient is particularly interesting due to her relatively young age, the pigmented lesion, feather-like dermoscopic images, and good healing without recurrence.

References

- Lewis JE. Linear basal cell carcinoma. Int J Dermatol. 1985;24:124-5.
- Mavrikakis I, Malhotra R, Selva D, Huilgol SC, Barlow R. Linear basal cell carcinoma: a distinct entity. J Plast Reconstr Aesthet Surg. 2006;59:419-23.
- 3. Pardavila R, Rosón E, de la Torre C, González B, Posada C, Feal C, et al. Linear basal cell carcinoma. Report of two cases. Actas Dermosifiliogr. 2007;98:291-5.

- Lewis JE. Linear basal cell epithelioma. Int J Dermatol. 1989;28:682-4.
- 5. Mavrikakis I, Malhotra R, Barlow R, Huilgol SC, Selva D. Linear basal cell carcinoma: a distinct clinical entity in the periocular region. Ophthalmology. 2006;113:338-42.
- Lim KK, Randle HW, Roenigk RK, Brodland DG, Bernstein SC, Marcil I. Linear basal cell carcinoma: report of seventeen cases and review of the presentation and treatment. Dermatol Surg. 1999;25:63-7.
- 7. Menzies SW. Dermoscopy of pigmented basal cell carcinoma. Clin Dermatol. 2002;20:268-9.
- Menzies SW. Dermoscopy of pigmented basal cell carcinoma. Review. 2002;20:268-9.
- 8. Jih MH. Linear unilateral basal-cell nevus syndrome with comedones. Dermatol Online J. 2002;8:12.

A. Jellouli, a,* S. Triki, b M. Zghal, b I. Chedly, c and I. Mokhtarb

- ^aDepartment of Internal Medicine, Hôpital des FSI, La Marsa, Tunisia
- ^bDepartment of Dermatology, EPS Habib Thameur, Tunis, Tunisia
- ^eDepartment of Anatomopathology, EPS Habib Thameur, Tunis, Tunisia
- *Corresponding author.

 E-mail address: amel.jellouli@laposte.net
 (A. Jellouli).

Perifollicular Palpable Purpura as the Initial Manifestation of HIV Infection

Púrpura palpable perifolicular como manifestación inicial de infección por VIH

To the Editor:

Leukocytoclastic vasculitis is a disease associated with many causes. It presents with palpable purpuric lesions on the lower limbs. In patients with human immunodeficiency virus (HIV) infection it has been reported that these lesions tend to have a perifollicular localization. 2-4

Case 1. A 28-year-old homosexual man with no relevant history presented to the emergency department with intermittent pruritic lesions on the legs that had started 2 months earlier and were associated with arthralgia in the knees and ankles. Physical examination showed predominantly perifollicular purpuric papules on the anterior aspect of both legs (Figure 1). No symptoms suggestive of scurvy, such as gingival bleeding, hyperkeratotic papules, or hair changes, were observed. A skin biopsy showed leukocytoclastic vasculitis (Figure 2). Additional tests detected positive serology for HIV type 1. The total CD4 count was $120/\mu L$ with a CD4:CD8 ratio of 0.13. Immunoglobulin (Ig) G and IgA levels were increased, with values of 2120 mg/dL and 1130 mg/dL, respectively. Other

additional tests (chest radiograph, Mantoux, complete blood count, biochemistry, urinalysis, complement levels, vitamin C levels, autoantibodies, rheumatoid factor, IgM, IgE, cold agglutinins, and serology for syphilis, hepatitis B and C virus, cytomegalovirus, toxoplasma, herpes simplex virus, and varicella-zoster virus) were normal.

Case 2. A 21-year-old homosexual man with no relevant history presented to the emergency department with asymptomatic lesions on the feet and legs that had

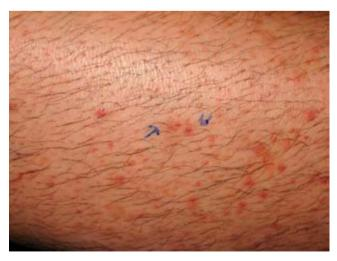

Figure 1 Perifollicular purpuric lesions on the legs in case 1.