CASE AND RESEARCH LETTER 179

Lichen Nitidus: Favorable Response of 2 Cases to Narrow-Band UV-B Phototherapy

Liquen *Nitidus*: Respuesta Favorable a Fototerapia UVB de Banda Estrecha. Presentación de Dos Casos

To the Editor:

Lichen nitidus (LN) is a rare, chronic, and usually asymptomatic inflammatory disease characterized by numerous small, well-defined, flesh-colored papules. The lesions tend to be localized, and most commonly affect the abdomen, chest, genitalia, flexor areas of the arms, or backs of the hands, but can become generalized in rare cases.

As LN is usually asymptomatic and tends to resolve spontaneously in 1 or more years, it rarely requires treatment. However, generalized LN presents a much more unpredictable clinical course and is more frequently associated with itching²; it therefore requires treatment.

We describe 2 patients with generalized LN whose lesions responded rapidly to phototherapy with narrow-band UV-B.

Two women aged 48 and 22 presented a pruritic rash from 7 years and 10 months previously, respectively, consisting of small, shiny, flesh-colored papules with a generalized distribution affecting the breasts, neck, trunk, back, upper limbs, and thighs (Figure 1). The patients had been clinically diagnosed with eczema and unsuccessfully treated with topical corticosteroids. In both cases, the biopsies showed identical findings consisting of a well-circumscribed subepidermal granulomatous infiltrate composed of lymphocytes and epithelioid cells, delimited by 2 elongated papillary ridges (Figure 2). Once lichen nitidus was diagnosed, narrow-band UV-B phototherapy consisting of 3 sessions per week was initiated. In both patients, the initial dose was 0.15 J/cm², and a favorable response was observed after only 4 and 5 sessions, respectively. The lesions resolved almost entirely after 18 and 12 sessions (Figure 3) and a cumulative dose of 4.41 J/cm² and 3.59 J/cm², respectively. Both patients remained lesion-free after a follow-up of 6 months and 1 year, respectively.

Treatment for LN is indicated in persistent, generalized cases when the lesions are cosmetically unacceptable or accompanied by symptoms, such as itching.³ Various treatments have been used for the condition: topical and oral corticosteroids, antihistamines (astemizole),⁴ acitretin,⁵ low-dose ciclosporin,⁶ itraconazole,⁷ isoniazid,⁸ dinitrochlorobenzene immunotherapy,⁹ and ultraviolet phototherapy.

In the case of LN treatment with ultraviolet radiation, there are isolated case reports of a favorable response to oral psoralen-UV-A (PUVA),³ UV-B/UV-A phototherapy associated with low-dose corticosteroids,¹⁰ and intense exposure to solar UV radiation.²

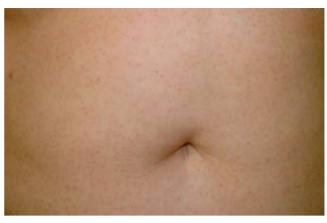

Figure 1 Patient 1: Typical lichen nitidus lesions (small fleshy papules on the abdomen) before treatment.

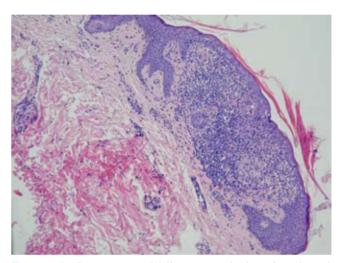

Figure 2 Patient 1: Well-circumscribed subepidermal granulomatous infiltrate, delimited by 2 elongated papillary ridges and composed of lymphocytes and epithelioid cells (hematoxylin-eosin, ×20).

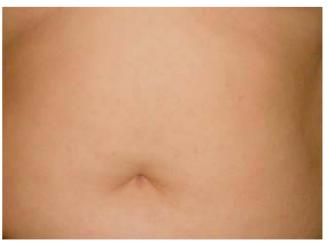

Figure 3 Patient 1: Lesion resolution after 18 sessions of narrow-band UV-B phototherapy.

Narrow-band UV-B phototherapy (311 nm, TL-01) appears to have fewer side effects, less carcinogenic potential, and lower costs compared with PUVA and broad-band UV-B treatment.¹¹ Furthermore, the therapy has been used to treat psoriasis and other diseases that respond to PUVA: vitiligo, atopic dermatitis, cutaneous T-cell lymphoma, polymorphic light eruption, ^{12,13} and more recently, lichen planus.¹⁴

LN is more common in young adults and children. In children, however, PUVA treatment is contraindicated. Because narrow-band UV-B phototherapy requires lower cumulative radiation doses than PUVA to obtain remission of the treated disease, it can be safely used in children and pregnant women. In recent years, cases of generalized LN that responded favorably to narrow-band UV-B have been reported.¹⁵⁻¹⁷ Although the precise mechanism of narrowband UV-B therapy in LN is unknown, it is believed that lymphocyte apoptosis and its effects on cellular immunity modulation play a key role in the success of the treatment.¹⁶ Narrow-band UV-B therapy has an inhibitory effect on antigen presentation because it depletes the number of Langerhans cells, which act as antigen-presenting cells in LN and trigger the cellular immune response. In addition, it induces the production of immunoregulatory substances, such as interleukin-10, α -melanocyte-stimulating hormone (MSH), and prostaglandin E2, and downregulates the expression of intercellular adhesion molecules (ICAM) such as ICAM-1.12

However, the efficacy of phototherapy treatments in LN is hard to evaluate because of the low incidence of the disease, the absence of controlled clinical studies, and the tendency toward spontaneous resolution. In our 2 patients, the rapid improvement of the lesions after a few sessions (in the first case, the lesions had been present for 7 years) supports the therapeutic effect of UV-B therapy. Also, in the second patient, the lesions on the legs, which receive a lower dose of UV-B radiation due to the booth design, required more sessions to obtain a favorable response.

We consider that narrow-band UV-B therapy may be an effective alternative treatment in cases of generalized LN and can be used in children. However, although narrow-band UV-B therapy appears to show a lower carcinogenic potential compared with other types of phototherapy, it should be used with care in children with LN.

Conflicts of Interest

The authors declare no conflicts of interest.

References

1. Lapins NA, Willoughby C, Helwig EB. Lichen nitidus: A study of forty-three cases. Cutis. 1978:21:634-7.

- 2. Arizaga AT, Gaughan MD, Bang RH. Generalized lichen nitidus. Clin Exp Dermatol. 2002;27:115-7.
- 3. Randle HW, Sander HM. Treatment of generalized lichen nitidus with PUVA. Int J Dermatol. 1986;25:330-1.
- Ocampo J, Torné R. Generalized lichen nitidus. Report of two cases treated with astemizol. Int J Dermatol. 1989;28:49-51.
- Lucker GPH, Koopman RJJ, Steiljen PM. Treatment of palmoplantar lichen nitidus with acitretin. Br J Dermatol. 1994;130:791-3.
- Lestringant GG, Piletta P, Feldmann R, Galadari I, Frossard PM, Saurat JH. Coexistence of atopic dermatitis and lichen nitidus in three patients. Dermatology. 1996;192:171-3.
- Libow LF, Coots NV. Treatment of lichen planus and lichen nitidus with itraconazole: reports of six cases. Cutis. 1998;62:247-8.
- 8. Kubota Y, Kiryu H, Nakayama J. Generalized lichen nitidus successfully treated with an antituberculous agent. Br J Dermatol. 2002;146:1081-3.
- Kano Y, Otake Y, Shiohara T. Improvement of lichen nitidus after topical dinitrochlorobenzene application. J Am Acad Dermatol. 1998;39:305-8.
- 10. Chen W, Scramm M, Zouboulis CC. Generalized lichen nitidus. J Am Acad Dermatol. 1997;36:630-1.
- El-Ghorr AA, Norval M. Biological effects of narrow-band (311nm TL01) UVB irradiation: a review. J Photochem Photobiol. 1997;38:96-106.
- 12. Carrascosa JM. Realidades, perspectivas e incertidumbres de la terapia ultravioleta B de banda estrecha en la psoriasis. Actas Dermosifiliogr. 2009;100:3-6.
- Documento de consenso sobre fototerapia: terapias PUVA y UVB de banda estrecha. Actas Dermosifiliogr. 2005; 96:635-58.
- 14. Pavlotsky F, Nathansohn N, Kriger G, Shpiro D, Trau H. Ultraviolet-B treatment for cutaneous lichen planus: our experience with 50 patients. Photodermatol Photoimmunol Photomed. 2008;24:83-6.
- 15. Kim YC, Shim SD. Two cases of generalized lichen nitidus treated successfully with narrow-band UV-B phototherapy. Int J Dermatol. 2006;45:615-7.
- Do MO, Kim MJ, Kim SH, Myung KB, Choi YW. Generalized lichen nitidus treated with narrow-band UVB phototherapy: two cases report. J Korean Med Sci. 2007;22:163-6.
- 17. Park JH, Choi JL, Kim WS, Lee Dy, Yang JM, Leee ES, et al. Treatment of generalized lichen nitidus with narrow band ultraviolet. B. J Am Acad Dermatol. 2006;54:545-6.
- S. Aboín-González, M. Fernández-Guarino, C. González-García, and M.T. Gárate-Ayastuy
- ^aServicio de Dermatología, Hospital Pamón y Cajal, Universidad de Alcalá de Henares, Madrid, Spain ^bServicio de Anatomía Patológica, Hospital Pamón y Cajal,
- Universidad de Alcalá de Henares, Madrid, Spain

*Corresponding author. E-mail address: asonsoles@hotmail.com (S. Aboín-González).