# **Acknowledgments**

To Milagros Cabrera García and Milagrosa López Benítez, nurses in the Servicio de Dermatología del Hospital Universitario Insular de Gran Canaria, Spain, for their invaluable help in establishing this technique within our Service. It would not have been possible without them.

# References

- Rietschel RL, Fowler JF. The role of patch testing. Fisher's Contact Dermatitis. 4th ed. Baltimore (USA): Lippincott Williams & Wilkins; 1995. p. 11-32.
- Le Coz C, Muller B, Donnay C. Marking patch test sites: description of a practical, clean, durable and
- inexpensive method. Contact Dermatitis. 2004;49: 284-6.
- . Hagdrup H, Egsgaard H, Carlsen L, Andersen KE. Contact allergy to 2hydroxy-5-tert-butyl benzylalcohol and 2,6-bis(hydroxymethyl)-4-tertbutylphenol, components of a phenolic resin used in marking pens. Contact Dermatitis. 1994;31:154-6.

# The Legacy of José Eugenio Olavide in the United States

#### N.M. Curcio, a F. Heras, b and L. Conde-Salazar Gómez b

<sup>a</sup>Division of Dermatology, Department of Medicine, Vanderbilt University Medical Center, Nashville, TN, USA <sup>b</sup>Servicio de Dermatología Laboral, Escuela Nacional de Medicina del Trabajo, Instituto de Salud Carlos III, Madrid, Spain

To the Editor:

After doing extensive research on Alibert and the Hôpital Saint Louis in Paris, I thought I knew a great deal of the history of French dermatology, but the neighboring tradition of Spanish dermatology, so much influenced by it, was completely unknown to me.

When I typed the words "Spanish dermatology" and "father of Spanish dermatology" into a variety of Internet search engines, José Eugenio Olavide and the Olavide Museum came up. I was intrigued, and contacted Drs. Conde-Salazar and Heras to request more information about Spanish dermatology in the late 19th and early 20th centuries. I also made 2 trips to Spain to collect information and to see the wax figures Olavide had commissioned.

Don José Eugenio Olavide is known as the father of dermatology in Spain. He was born in Madrid on September 6, 1836, and died on March 2, 1901. He graduated with a degree in medicine and surgery in June 1859. After completing his studies, he went to Paris to work with 2 surgeons, Velpeau and Maisonneuve, and also attended the grand rounds presentations of the famous dermatologists of the time at the Hôpital Saint-Louis, among them Bazin and Hardy. After spending 2 years in Paris, he returned to Madrid in 1861 to take up a position as a staff physician in the Hospital San Juan de Dios in Madrid.1-6

There he introduced numerous innovations. One of the most interesting of these occurred in 1864, when he and his colleagues established grand rounds presentations. Between 1871 and 1881, Olavide published his most important work, Dermatología general y atlas de la clínica iconográfica de enfermedades de la piel o dermatosis (General Dermatology and Atlas of Clinical Illustrations of Skin

Diseases or Dermatoses). The atlas contained 168 large plates complete with explanations, and the list of illustrations contained 9 figures. This work was comparable to that of Alibert in France (1806). Until 1896 he continued to publish other works including books, manuals, and numerous medical articles. Olavide was the driving force behind the creation of

Table 1. World Cat and Index Cat book search

Olavide as first author	Dermatología general y clínica iconográfica de enfermedades de la piel o dermatosisª (General Dermatology and Atlas of Clinical Illustrations of Skin Diseases or Dermatoses). 1871 (2 volumes: the book and illustrated atlas) (E)
	De la sarna y su tratamiento (On Scabies and Its Treatment). 1874 (E)
	Aforismos de dermatología práctica <sup>b</sup> (Aphorisms of Practical Dermatology). 1880 (E)
	Lecciones sobre las dermatosis herpéticas (Lectures on Herpetic Dermatoses). 1881 (E)
	De las enfermedades cutáneas producidas por vegetales parásitos (Skin Diseases Caused by Fungal Parasites). 1878 (NE)
	Leçons professées à l'Hôpital de St. Jean-de-Dieu de Madrid. Du rhumatisme et des dermatoses rhumatismales (Lectures delivered at the Hospital San Juan de Dios, Madrid. On Rheumatism and Rheumatic Dermatoses). 1888 (NE)
Prologue by Olavide	Lecciones clínicas sobre las enfermedades de la piel, dadas en el Hospital de San Luis, de Paris (Clinical Lectures on Skin Diseases Delivered in the Hôpital St. Louis, Paris). 1878 (by Eugène Guibout) (E)
Olavide as subject of book	Un maestro de la dermatología española, José Eugenio Olavide (José Eugenio Olavide: A Leading Figure in Spanish Dermatology). 1996 (by Joaquín Calap)

<sup>a</sup>There is a second copy at the University of Oxford, Oxford, United Kingdom <sup>b</sup>There is a second copy at the Countway Library, Harvard Medical School, Boston, Massachusetts, USA.; (E) books of which there is also a copy in the National Library of Medicine (NLM) in Bethesda, Maryland, USA.; (NE) books of which there are no other copies.

Table 2. Articles by Olavide in Index Cat

Cómo deben prevenirse las hemorragias en los actos quirúrgicos (The Prevention of Blood Loss During Surgical Procedures). 1875

Del hipnotismo (On Hypnotism). 1860

Herpetismo y enfermedades que deben considerarse como de naturaleza herpética (Herpes and Diseases That Should Be Considered of a Herpetic Nature). 1870

El parasitismo o morbidismo vegetal ante la razón y ante los hechos (Parasitic or Fungal Diseases: Causes and Facts). 1872, 1875

Sinopsis de un curso de dermatología especial o estudio analítico de las afecciones cutáneas (Synopsis of a Course in Specialized Dermatology, or the Analytic Study of Skin Disorders). 1879-80

#### Table 3. Articles by Olavide in Index Medicus

Aforismos de dermatología práctica (Aphorisms of Practical Dermatology). 1879 "Pensieri sull' infermita della pelle o aforismi di dermatologia practica 1879 (Italian translation)

Afecciones cutáneas de naturaleza herpética (Herpetic Skin Disorders). 1880

El herpetismo (Herpes).1880

De la pellagra (On Pellagra). 1881

<sup>a</sup>Lecciones sobre la pellagra (Lectures on Pellagra). 1881

<sup>a</sup>Eccema agudo simple ó pseudo-exantemático en declinación del brazo y mano (Acute Simple or Pseudo-Exanthematous Eczema in Process of Resolving on the Arm and Hand). 1881

<sup>a</sup>Elefantiasis de los árabes de la pierna y pie izquierdos de un hombre, consecutiva a una escrofúlide exudativa de todo el miembro; esclerosis del tejido conjuntivo (Elephantiasis Arabicum of the Left Foot and Hand of a Man, Consequent to Exudative Scrofula of the Entire Limb; Sclerosis of Connective Tissue). 1881

Del reumatismo y de las dermatosis reumáticas (On Rheumatism and Rheumatic Dermatoses). 1881

<sup>a</sup>Escrofúlide exudativa de la cara y cuello de una niña (Exudative Scrofula of the Face and Neck in a Female Child). 1881

El reino intermedio (The Middle Kingdom). 1881-2

<sup>a</sup>Nevus vascularis; úlcera varicosa y callosa de la pierna izquierda (Vascular Nevus: A Callous and Varicose Ulcer on the Left Leg). 1882

<sup>a</sup>Eritema elefantiásico del brazo derecho de una mujer (Elephantiasic Erythema of the Left Arm in a Woman). 1882

Influencia de las enfermedades de la piel en las perturbaciones mentales (The Influence of Skin Diseases on Mental Disorders). 1888

Consejos para el mejor tratamiento de ciertas dermatosis (Suggestions for the Improved Treatment of Certain Dermatoses). 1889

Sur le traitement comparatif du lupus. 1890 (French translation)

<sup>a</sup>Tratamiento comparativo del lupus (Comparison of Treatments for Lupus). 1890

<sup>a</sup>Programa de un nuevo curso de dermatología (Syllabus for a New Course in Dermatology). 1890

<sup>a</sup>Sur la contagion de la lèpre et le nombre probable de lépreux qui existent en Espagne (en dehors des Antilles, Philippines et Canaries) (On Contagion in Leprosy and the Probable Number of Leprous Patients in Spain, Excepting the Antilles, Philippines, and Canary Islands). 1890

Aforismos de dermatología práctica (Aphorisms of Practical Dermatology). 1895-1896

<sup>a</sup>Articles found only in Index Medicus.

wax models (*moulages*) principally by E. Zofío, a painter and sculptor who belonged to the Army Medical Corps. His figures formed the basis of the collection of the Olavide Museum, which was opened in 1882 as part of the Hospital San Juan de Dios.<sup>7</sup>

The aim of this study was to determine which of Olavide's books and articles can be found today in the United States. World Cat (Table 1) was used to search for Olavide's books; Index Cat (Tables 1 and 2) (Index Catalogue of the Library of the Surgeon-General's Office) was used to locate all books and articles written by Olavide; and finally Index Medicus (Table 3) was consulted to find Olavide's medical articles.

Copies of each article were requested from the National Library of Medicine (NLM) through interlibrary loan in order to confirm their existence and the correctness of the citation. Many articles were published several times in different journals, which can be a source of confusion.

A century after his death, the legacy of José Eugenio Olavide survives in his books and articles, and in his museum. Although he never crossed the Atlantic, Olavide's ideas, knowledge, and writings brought his scientific achievements and



Figure 1.



Figura 2.

passion for dermatology to the New World. Who could have imagined that in the 21st century the United States, a country unknown to Olavide, would possess copies of the majority of his books and articles?

One of the interesting aspects of this project is that, in addition to learning more about the father of Spanish dermatology, the NLM provided an opportunity to take photographs (thanks to Light, Inc. and the photographer Jeff Knab). In this way it was possible to document some of the covers of Olavide's works (Figures 1 and 2).

# **Acknowledgments**

To Mary Teloh, Special Collections Librarian, Eskind Biomedical Library, Vanderbilt University, for her valuable assistance in my literary research over the past few years, and for teaching me how to do a historical book search.

To Crystal Smith, History of Medicine Reference Librarian, National Library of Medicine, for her help in locating historical works during my visits to the NLM, and for her longdistance support between visits.

To Jeff Knab of Light Incorporated, for the magnificent photographs of Olavide's books in the NLM.

# References

- Padrón Lleó JJ. Contribución al estudio de don José Eugenio de Olavide y su obra. Doctoral thesis. Cádiz, Spain: Universidad de Cádiz; 1990.
- Calap Calatayud J, Padrón Lleó JJ, Castilla Romero MA. Un maestro de la dermatología española: José Eugenio de Olavide. Cádiz, Spain: Servicio de publicaciones Universidad de Cádiz; 1996.
- Del Río de la Torre E, García Pérez A. José Eugenio de Olavide: Bibliografía, actividad asistencial, docente y académica. Actas Dermosifiliogr. 1998; 89: 495-503.
- Del Río de la Torre E, García Pérez A. José Eugenio de Olavide. Su teoría dermatológica. Actas Dermosifiliogr. 1999; 90:638-45.
- Del Río de la Torre E, García Pérez A. José Eugenio de Olavide: publicaciones y colaboraciones en revistas periódicas. Actas Dermosifiliogr. 2001;92:127-37.
- Cubillana García J. Aportaciones al estudio de la personalidad del doctor José Eugenio de Olavide (1836-1901) y su reconocimiento público por la municipalidad de Madrid. Doctoral thesis. Cádiz, Spain: Universidad de Cádiz; 2006.
- Conde-Salazar L, del Río de la Torre E, Díaz Díaz R, Sierra Valentí X, Heras Mendaza F. Piel de cera (Olavide, San Juan de Dios y el Museo). Madrid, Spain: Luzán; 2006.

# Proximal White Subungual Onychomycosis Due to *Fusarium* Species

# S. Mallo-García, P. Coto-Segura, and J. Santos-Juanes-Jiménez

Servicio de Dermatología, Hospital Universitario Central de Asturias, Oviedo, Asturias, Spain

To the Editor:

Proximal white subungual onychomycosis (PWSO) is the most unusual presentation of onychomycosis.

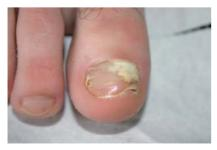

Figure 1. Whitish color on the proximal third of the nail plate and matrix.

Trichophyton rubrum is the most common causative agent, although other species such as Trichophyton megninii, Trichophyton schoenleinii, Trichophyton tonsurans, Trichophyton mentagrophytes, and Epidermophyton floccosum have also been implicated.

The condition has traditionally been reported in immunodepressed patients, above all those with human immunodeficiency virus (HIV) and in other immunodeficiencies. In recent years cases of PWSO have also been diagnosed in immunocompetent patients, and we report a new case of this.

The patient was a 19-year-old man receiving treatment for nodulocystic acne with oral isotretinoin and no other relevant history, who presented an abnormal toenail with onset several months previously. There had been no known previous trauma and the infection did not respond to the application of a topical antifungal agent prescribed by his family physician.

On examination, the nail plate on the right great toe revealed discreet subungual hyperkeratosis together with a creamy-white color on the proximal third of the nail with involvement of the nail matrix (Figure). There was no