may not be satisfactory and repair of this artery may be necessary.

References

- Avilés-Izquierdo JA, Lecona-Echeverría M, Lázaro-Ochaita P. Nódulo en el pabellón auricular. Actas Dermosifiliogr. 2005;96:626-7.
- González Hermosa MR, Aseguinolaza Zabaleta B, Lozano Valero M, González Pérez R, González Güemes M, Soloeta Arechavala R. Leiomioma escrotal pediculado. Actas Dermosifiliogr. 2002;93:522-3.
- 3. Requena L, Baran R. Digital angioleiomyoma: an uncommon

- neoplasm. J Am Acad Dermatol. 1993;29:1043-4.
- Domínguez-Cherit J, Brandariz A. Distal digital angioleiomyoma: a case report and review of the literature. Int J Dermatol. 2003;42:141-3.
- 5. Calle SC, Eaton RG, Littler JW. Vascular leiomyomas in the hand. J Hand Surg. 1994;19:281-6.
- 6. Duhig JT, Ayer JP. Vascular leiomyoma: a study of sixty-one cases. Arch Pathol Lab Med. 1959;79:32-41.
- 7. Magner D, Hill DP. Encapsulated angiomyoma of the skin and subcutaneous tissue. Am J Clin Pathol. 1961;35:137-41.
- 8. Hachisuga T, Hashimoto H, Enjoji M. Angioleiomyoma: a clinicopathologic

- reappraisal of 562 cases. Cancer. 1984;54:126-30.
- 9. Holst VA, Junkins-Hopkins JM, Elenitsas R. Cutaneous smooth muscle neoplasms: clinical features, histologic findings, and treatment options. J Am Acad Dermatol. 2002;46:477-90.
- 10. Wang CP, Chang YL, Sheen TS. Vascular leiomyoma of the head and neck. Laryngoscope. 2004;114:661-5.
- Toida M, Koizumi H, Shimokawa K. Painful angiomyoma of the oral cavity: report of a case and review of the literature. J Oral Maxillofac Surg. 2000; 58:450-3.
- Sardanelli F, Renzetti P, Nardi F, Cittadini G, Tanara G, Simoni G. Imaging of angioleiomyoma. J Clin Ultrasound. 1996;24:268-71.

Cutaneous Chloromas as the Presenting Feature of Acute Myeloid Leukemia in a Child

E Roche-Gamón, a I Febrer-Bosch, a A Verdeguer, b and V Alegre de Miquela

^aDepartamento de Dermatología, Hospital General Universitario de Valencia, Spain ^bOncología Pediátrica, Hospital Universitario La Fe, Valencia, Spain

To the Editor:

We describe the case of a 10-monthold boy, born to healthy parents after a dichorionic-diamniotic twin pregnancy. He was referred to our service because, from 1 week earlier, he had developed multiple papules and erythematous nodules that converged, forming asymptomatic infiltrated plaques of several centimeters. The lesions had started on the head (forehead, cheeks, and retroauricular area) (Figure 1), and rapidly spread to the trunk and limbs (Figure 2). According to the mother, some days earlier, he had presented a large plaque on the scalp that had disappeared spontaneously in a few days, without leaving any sequelae. In addition, there were enlarged laterocervical and inguinal lymph nodes, measuring 1 cm, in the surrounding area, but no constitutional symptoms.

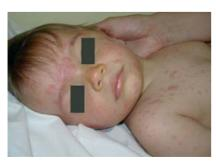

Figure 1. Initial facial lesions.

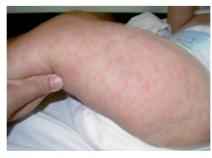

Figure 2. Generalized erythematous nodules and papules.

Five days later, the head and trunk lesions had diminished notably without treatment, although numerous papules had appeared on the limbs. Initially and during follow-up, various laboratory tests, a chest x-ray, and an abdominal ultrasound were done, but all findings were normal or within normal limits. A deep punch biopsy was taken, with histopathological study showing a predominantly vascular superficial and deep dermal infiltrate, arranged linearly and dissecting the collagen bundles (Figure 3). The epidermis was intact; the dermis showed a tumor-free, grenz zone. The infiltrate was formed by cells of undifferentiated appearance, with large hyperchromatic nuclei and numerous atypical mitoses. Immunohistochemically, the cells were positive for myeloperoxidase, lysozyme, CD43, and CD68, but were negative for CD56, tumor cell labeling index, CD123, terminal deoxynucleotidyl

transferase, CD30, CD3, CD20, serum protein S-100, CD119, and CD34. Based on these findings, the patient was diagnosed with leukemia cutis (LC). Specifically, the diagnosis was chloroma, or infiltration by myeloid or granulocytic sarcoma.

The patient was referred to the reference hospital for pediatric oncology, Hospital La Fe de Valencia, Spain, where a bone marrow biopsy was taken, showing 60% blasts. Bone marrow immunophenotyping showed that the infiltrate was composed of 54% myeloid cells (CD33+ in 100%, CD13+ in 42%) and 19% neutrophils, and the final diagnosis was established as acute myelomonocytic leukemia (M4). A spinal tap ruled out the presence of blasts in the cerebrospinal fluid, and all other examinations were normal or negative (echocardiogram, electrocardiogram, cerebral ultrasound, bone scan, and infectious serology (hepatitis B and C virus, human immunodeficiency virus, herpes simplex virus, varicella-zoster virus, and toxoplasmosis).

He received induction chemotherapy under the SHOP-LANL 2001 protocol and required 2 cycles to obtain complete remission. After the consolidation cycle, the patient underwent a transplant of hematopoietic stem cells from his HLA identical donor twin brother.

Specific leukemic infiltrates may present in various morphological forms such as papules, nodules, purpura, ulcerations, and more rarely, blisters. They may found at any site, including in areas of trauma or scars, but are more common on the head, neck, or trunk.¹

LC is uncommon in childhood, with only a few cases published in children.²⁻⁶ It appears more often in congenital leukemia (25%-30% of cases).^{2,3} As in adults, it is associated with acute myeloid leukemia,⁴ particularly in carriers of the monocyte markers M3 and M5 (10%-30%).

There is a strong association between specific cutaneous infiltration and the presence of leukemia in other extramedullary sites (cerebrospinal fluid, spleen, liver, lymph nodes, and gums). Unlike adults, in whom LC is associated with a severe prognosis, in children it does not alter the natural progression of the disease.

References

- Blázquez N, Fernández I, Cardeñoso E. Leucemia cutánea. Piel. 2002;17:310-5.
- McCune A, Cohen BA. Urticarial skin eruption in a child. Leukemia cutis. Arch Dermatol. 1990;126:1499-502.
- Resnik KS, Brod BB. Leukemia cutis in congenital leukemia. Arch Dermatol. 1993;129:1301-6.

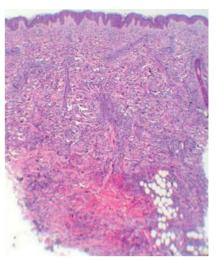

Figure 3. Dense cellular infiltration of the dermis and subcutaneous cell tissue. (Hematoxylin-eosin, ×4).

- Zhang IH, Zane LT, Braun BS, Maize J, Zoger S, Loh ML. Congenital leukemia cutis with subsequent development of leukemia. J Am Acad Dermatol. 2006;54:S22-7.
- Yen A, Sanchez R, Oblender M, Raimer S. Leukemia cutis: Darier's sign in a neonate with acute lymphoblastic leukemia. J Am Acad Dermatol. 1996; 34:375-8.
- Koga M, Furukawa S. Leukemia cutis in three children: clinical and immunohistochemical studies. Pediatric Dermatol. 1996;13:200-6.

Effectiveness of Topical Application of Nitroglycerin Spray to Increase Survival of Cutaneous Flaps and Grafts

P Coto-Segura, J Ingelmo, T Alonso, P Sánchez-Sambucety, and MA Rodríguez-Prieto Servicio de Dermatología, Hospital de León, León, Spain

To the Editor:

Necrosis of surgical sites is a common complication in dermatological surgery that can lead to clearly obvious cosmetic blemishes, an increased risk of infection, and further surgery on occasions. Various factors are implicated in its

development,¹ but the main one is insufficient blood flow resulting from arterial insufficiency. Trials have been conducted with different systemic treatments, such as nifedipine,² pentoxyphylline, and allopurinol, as well as topical treatments such as

prostaglandins,³ minoxidil,⁴ and nitroglycerin,⁵⁻⁷ in order to enhance the survival of flaps and grafts, with conflicting results found in the dermatological literature.⁸

Nitroglycerin is a potent arterial and venous vasodilator that enhances local